

Raport Radiologie

Nume Pacient: pacien pacient

Sex: Feminin

Vârsta: 22

CNP: 1111111111111

Nume Radiolog: Cosma Florin

Nume Medic: Pop Lavinia

Rezultat

tumora prezenta - 35.5 mm

Radiologie:

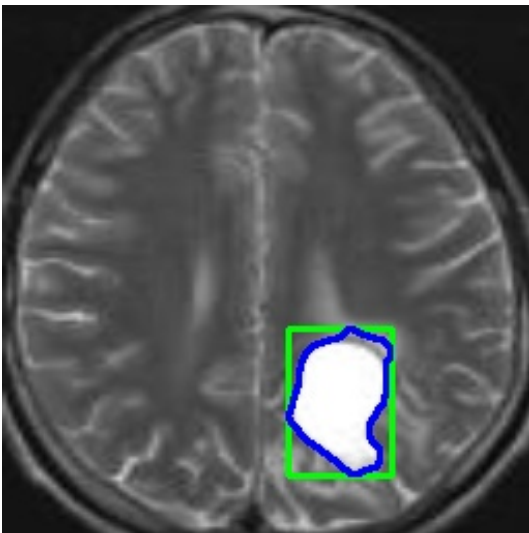

Dr. Pop Lavinia
0564700