



Overview



Ordering
Team



Exam

CT Scans Ordered Between 8PM - 8AM

Total Scans

246

Nil Acute **216 87.80%**
Positive Findings **30 12.20%**
ED **219 89.02%**
Medical **22 8.94%**
Surgical **5 2.03%**
8PM - 2AM **141 57.32%**
2AM - 8AM **59 23.98%**
Outside Timeslot **46 18.70%**

Total PTS

143

MEDICAL ADMISSION **45 31.47%**
DISCHARGE **80 55.94%**
SURGICAL ADMISSION **12 8.39%**
TRANSFERRED OUT **3 2.10%**
INTERDEPARTMENTAL TRANSFER **2 1.40%**
PAEDS ADMISSION **1 0.70%**

CT SCANS

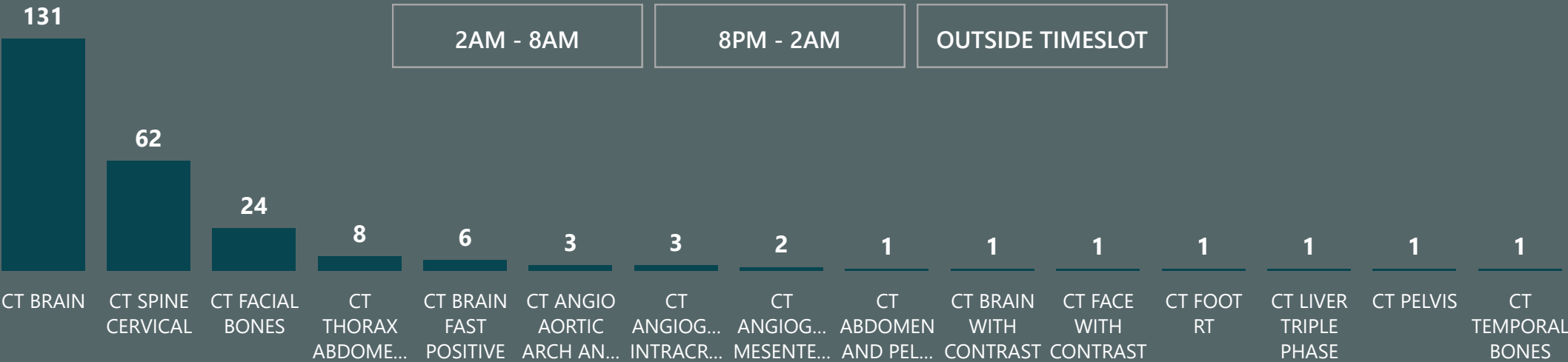



Overview



Ordering Team



Exam

CT Scans Ordered Between 8PM - 8AM

2AM - 8AM

8PM - 2AM

OUTSIDE TIMES...

Indication by Ordering Team

ED MEDICAL SURGICAL Total Scans

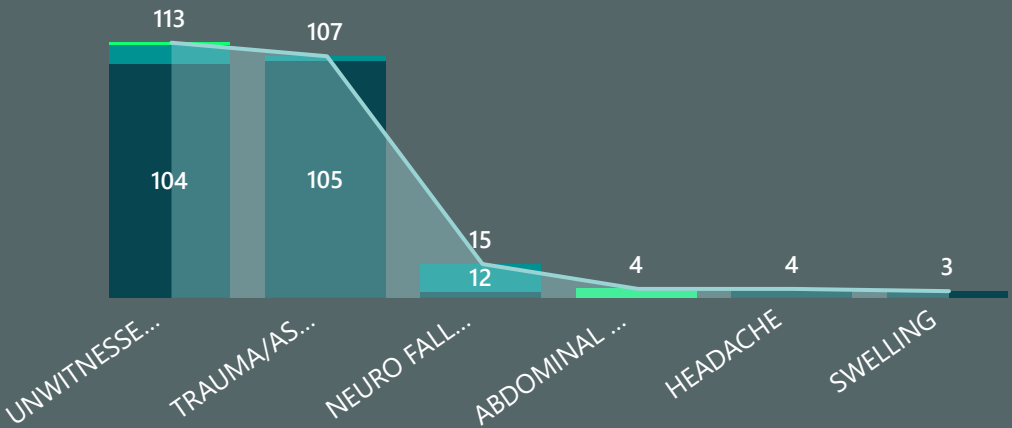

ED



MEDICAL

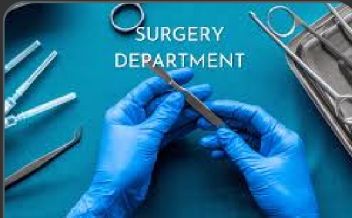

SURGICAL

Total Scans

246

ED

219 89.02%

Medical

22 8.94%

Surgical

5 2.03%

ORDERED SCANS

ED MEDICAL SURGICAL



Disposition

ED MEDICAL SURGICAL





Overview



Ordering
Team



Exam

CT Scans Ordered Between 8PM - 8AM

2AM - 8AM

8PM - 2AM

OUTSIDE TIMES...

CT SCANS WITH FINDINGS
Total Scans With Findings = 30

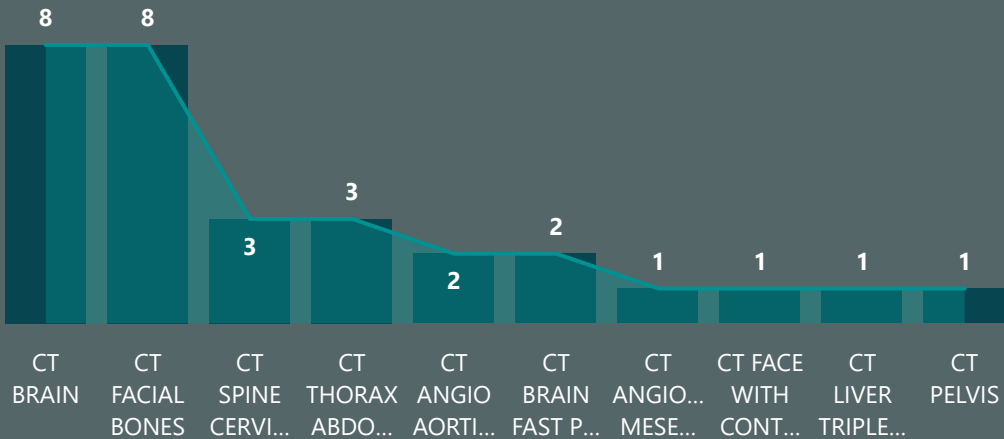

Total Scans

246

Positive Findings **30 12.20%**

Nil Acute Findings **216 87.80%**

TOTAL ADMITTED PTS RESULTS WITH FINDINGS

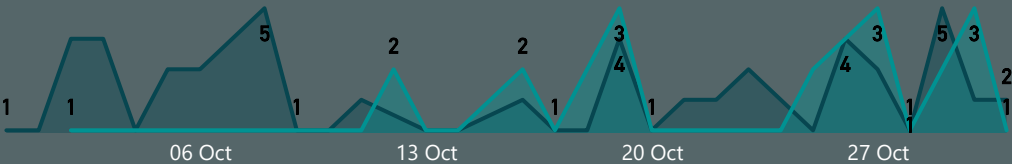

FINDINGS
Total Scans With Findings = 30

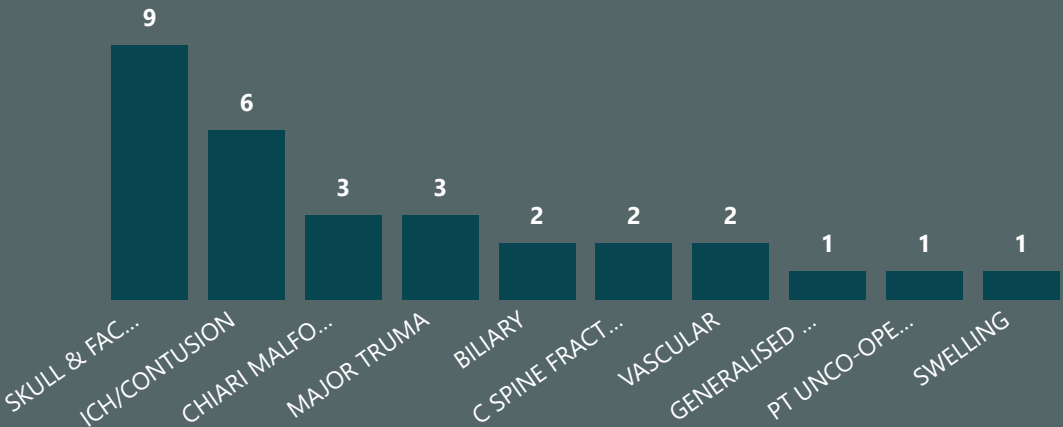

Grouped Finding	Finding
ICH/CONTUSION	SUBGALEAL HAEMATOMA
CHIARI MALFORMATION	SLIGHT DESCENT LEFT CEREBELLAR TONSIL: QUEF MALFORMATION.
ICH/CONTUSION	SDH. SAH. CORTICAL CONTUSION
ICH/CONTUSION	SAH INTRACRANIAL BLEED
MAJOR TRUMA	R & L PNEUMOTHORAX. BILATERAL PLEURAL EFFUSION/HAEMOTHORAX. BILATERAL RIB #. MU PELVIC HAEMATOMA
PT UNCO-OPERATIVE	PT UNCO-OPERATIVE