AI Decision-Support Report

Case: e9954e6e3b2d0c5bf990a519c0ba5abe

Chest X-ray



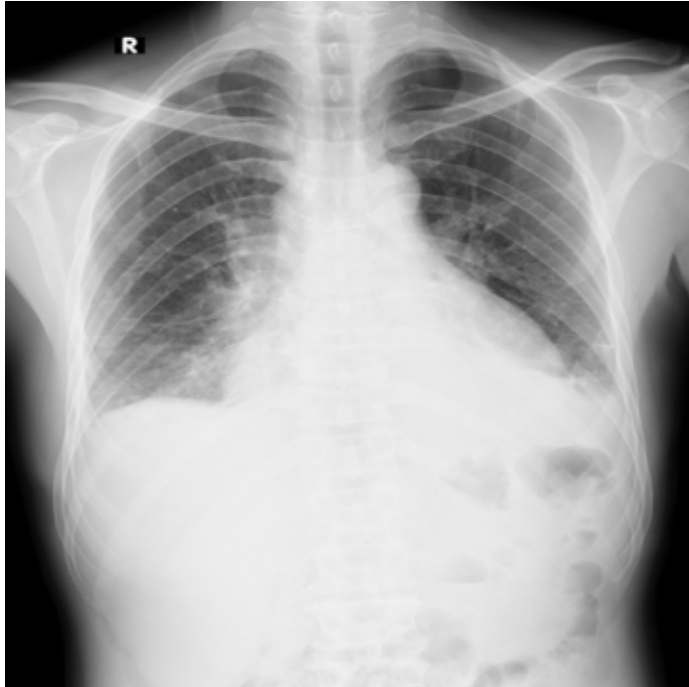

Recommendation: needs_human_review
Confidence: moderate

Supported findings:
Cardiomegaly, Pleural effusion, Pleural thickening, Lung Opacity, Pulmonary fibrosis

Uncertain findings:
Aortic enlargement

Supported global buckets:
Cardiomediastinal abnormality, Pleural abnormality, Airspace or infectious-inflammatory pattern, Chronic interstitial or fibrotic pattern, Possible urgent thoracic abnormality

Localization support:
Cardiomegaly

AI Decision-Support Report

- Case Summary
- Recommendation: needs_human_review
 - Confidence: moderate
 - Final labels: Cardiomegaly, Pleural effusion, Pleural thickening, Lung Opacity, Pulmonary fibrosis
 - Supported findings: Cardiomegaly, Pleural effusion, Pleural thickening, Lung Opacity, Pulmonary fibrosis
 - Uncertain findings: Aortic enlargement
 - Localization support: Cardiomegaly

Rendered Report

AI Decision-Support Report

Case Summary

- Recommendation: needs_human_review
- Confidence: moderate
- Final labels: Cardiomegaly, Pleural effusion, Pleural thickening, Lung Opacity, Pulmonary fibrosis
- Supported findings: Cardiomegaly, Pleural effusion, Pleural thickening, Lung Opacity, Pulmonary fibrosis
- Uncertain findings: Aortic enlargement
- Localization support: Cardiomegaly
- Supported global buckets: Cardiomediastinal abnormality, Pleural abnormality, Airspace or infectious-inflammatory pattern, Chronic interstitial or fibrotic pattern, Possible urgent thoracic abnormality
- Uncertain global buckets: None
- Model disagreements:
- Aortic enlargement detected by YOLO but not strongly supported by Swin classifier

Findings

Primary supported findings: Cardiomegaly (high (Swin 0.94, YOLO 0.79)); Pleural effusion (high (Swin 0.99)); Pleural thickening (high (Swin 0.88)); Lung Opacity (moderate (Swin 0.61)); Pulmonary fibrosis (moderate (Swin 0.66)). Additional uncertain findings: Aortic enlargement (low (Swin 0.43, YOLO 0.38)). Localized YOLO support is present for: Cardiomegaly. Overall supported pattern summary: Cardiomediastinal abnormality, Pleural abnormality, Airspace or infectious-inflammatory pattern, Chronic interstitial or fibrotic pattern, Possible urgent thoracic abnormality.

Impression

Decision-support summary favors: Cardiomegaly, Pleural effusion, Pleural thickening, Lung Opacity, Pulmonary fibrosis. Uncertain findings requiring correlation: Aortic enlargement.

Rendered Report (cont.)

Support Summary

Supported Findings

- Cardiomegaly: high (Swin 0.94, YOLO 0.79); YOLO boxes: [157.8, 227.4, 423.6, 319.1]
- Pleural effusion: high (Swin 0.99); YOLO boxes: none (localization optional)
- Pleural thickening: high (Swin 0.88); YOLO boxes: none (localization optional)
- Lung Opacity: moderate (Swin 0.61); YOLO boxes: none (localization optional)
- Pulmonary fibrosis: moderate (Swin 0.66); YOLO boxes: none (localization optional)

Uncertain Findings

- Aortic enlargement: low (Swin 0.43, YOLO 0.38); YOLO boxes: [254.9, 119.7, 312.3, 165.7]

Top Swin Probabilities

- Pleural effusion: 0.99
- Cardiomegaly: 0.94
- Pleural thickening: 0.88
- Pulmonary fibrosis: 0.66
- Lung Opacity: 0.61

YOLO Detections

- Cardiomegaly: 0.79 @ [157.8, 227.4, 423.6, 319.1]
- Aortic enlargement: 0.38 @ [254.9, 119.7, 312.3, 165.7]

Safety

This is an AI-generated decision-support summary that requires human radiologist review for clinical use. The findings represent computational analysis and must be interpreted in clinical context by qualified medical professionals.

Model Evidence Summary

Top Swin probabilities:

- Pleural effusion: 0.986
- Cardiomegaly: 0.936
- Pleural thickening: 0.883
- Pulmonary fibrosis: 0.664
- Lung Opacity: 0.614
- Other lesion: 0.466
- Aortic enlargement: 0.430
- Infiltration: 0.261

Top YOLO detections:

- Cardiomegaly: 0.790 @ [157.8, 227.4, 423.6, 319.1]
- Aortic enlargement: 0.380 @ [254.9, 119.7, 312.3, 165.7]

Conflicts:

- Aortic enlargement detected by YOLO but not strongly supported by Swin classifier