

AI Decision-Support Report

Case: a8750c349b5dac834473304bad0f2877

Source image: a8750c349b5dac834473304bad0f2877.png

AI-generated decision-support summary; human review required for clinical use.

Images

Original CXR



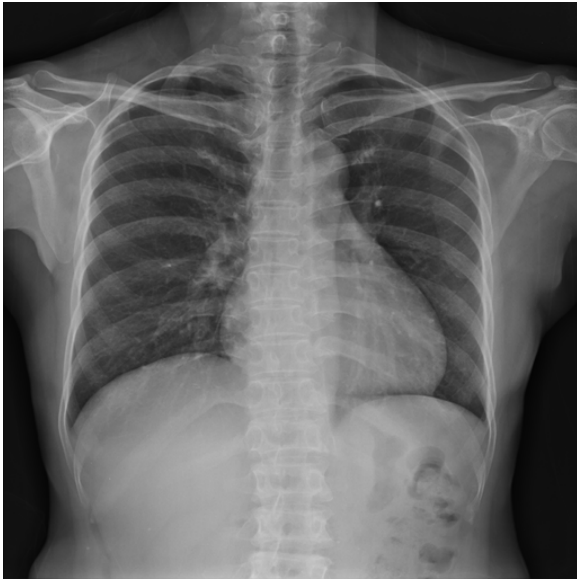

YOLO Support Overlay



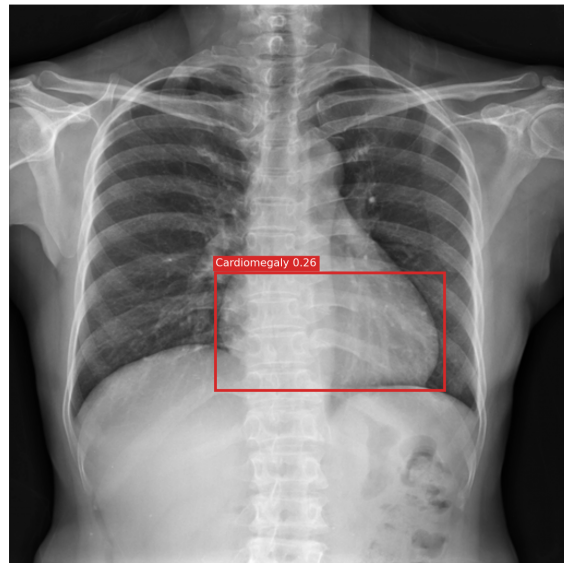

Clinical Summary

- Review status: uncertain
- Confidence: moderate
- Key findings: No finding
- Needs confirmation: Cardiomegaly
- YOLO localized: None
- Pattern summary: No acute abnormality
- Model disagreement: Swin classifier predicts No finding (98.9% confidence) while YOLO detector identifies Cardiomegaly with localization

Findings

The Swin classifier indicates no acute findings with high confidence (98.9%). However, the YOLO detector identifies a potential cardiomegaly in the lower mediastinal region with low confidence (26.5%). Visual inspection of the chest X-ray shows the cardiac silhouette, though assessment of cardiac size requires careful evaluation of technical factors and patient positioning. The lung fields appear clear without obvious consolidation, effusion, or pneumothorax. No focal lesions or masses are clearly evident.

Impression

Discordant AI model outputs regarding cardiac size assessment. While the image-level classifier strongly favors no acute abnormality, the object detection model suggests possible cardiomegaly with localization but low confidence. The chest X-ray appears technically adequate for interpretation. No other acute thoracic abnormalities are identified by either model.

Safety Note

This is an AI-generated decision-support summary that requires human radiologist review for clinical use. The conflicting model outputs regarding cardiac size assessment necessitate expert interpretation, particularly given the clinical importance of cardiomegaly detection and the technical factors that can affect cardiac silhouette assessment on chest radiography.

Supporting Evidence

YOLO Detections

- Cardiomegaly (0.26) @ [189.0, 244.9, 398.9, 352.8]

Supported Findings

- No finding: 0.99

Uncertain Findings

- Cardiomegaly: 0.01

Top Swin Probabilities

- No finding: 0.989
- Cardiomegaly: 0.010
- Pleural thickening: 0.003
- Other lesion: 0.002
- Pulmonary fibrosis: 0.001
- Aortic enlargement: 0.001
- Pleural effusion: 0.001
- Lung Opacity: 0.001