A A PRISM report (synthetic example)

SCAN

This scan was taken 8 weeks after the end of radiotherapy, early after radiotherapy.

cites: scan.phase

The automatic segmentation gives indicative volumes of 6.0 cc enhancing tumour and 31.0 cc FLAIR hyperintensity.

cites: meas.label, meas.enhancing_cc, …

Enhancing tumour is 2.0 cc larger than at the previous scan.

cites: meas.enhancing_change_…

PATHWAYS

The timeline pathway is based on clinical data and the position in treatment: timeline score 0.21, below the median of its scores in the MU-Glioma-Post evaluation scans (0.38).

cites: pathway.timeline.*

The image pathway is based on the segmented tumour and its change: image score 0.64, above the median of its scores in the MU-Glioma-Post evaluation scans (0.45).

cites: pathway.images.*

The two pathways disagree: the timeline score is below its median and the image score is above its median.

cites: pathways.agreement_statement

COMBINED

The combined score, based on the inputs of both pathways, is 0.33.

cites: pathway.combined.*

The 80% conformal set holds both outcomes.

cites: conformal.combined.80.statement

TRUST

This situation, early after radiotherapy with enhancing tumour increased, has few cases: 1 of 9 scans was progression.

cites: card.situation, card.tier_statement

The pathways disagree flag is raised: the timeline score is below its median and the image score is above its median.

cites: flags.disagreement.*

Fixed limitations section (excerpt): the scores rank scans; they are not a diagnosis and the report gives no recommendation or decision. No clinician has evaluated this report.

B Reports passing the check, by local model (of 406)

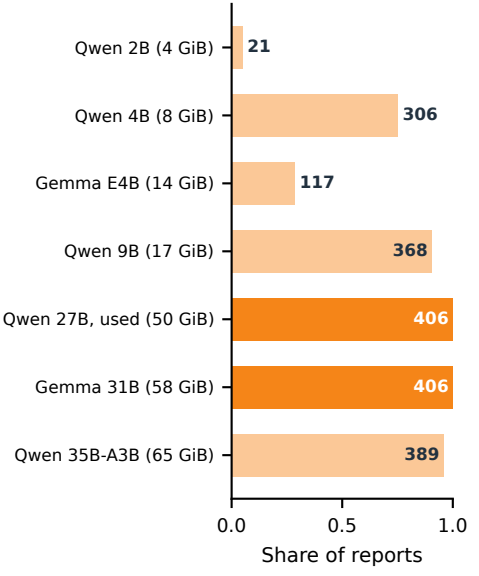

Dark: passed in every cohort (≥ 95%).
Same prompt for every model.