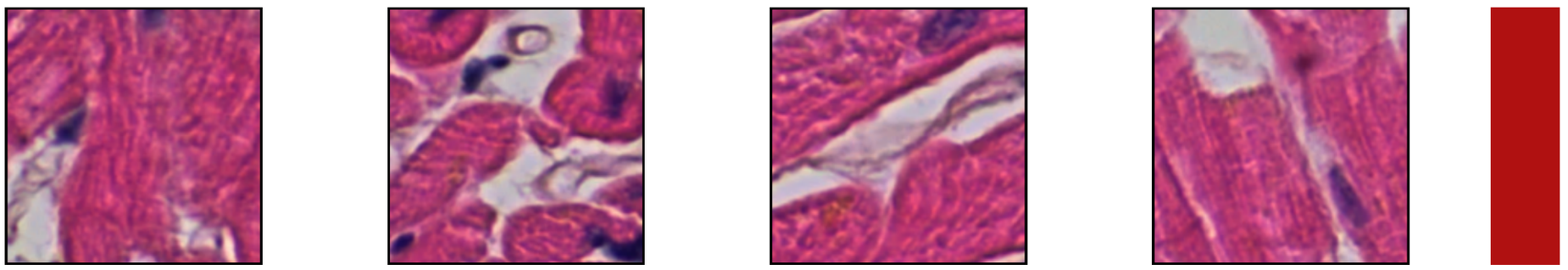
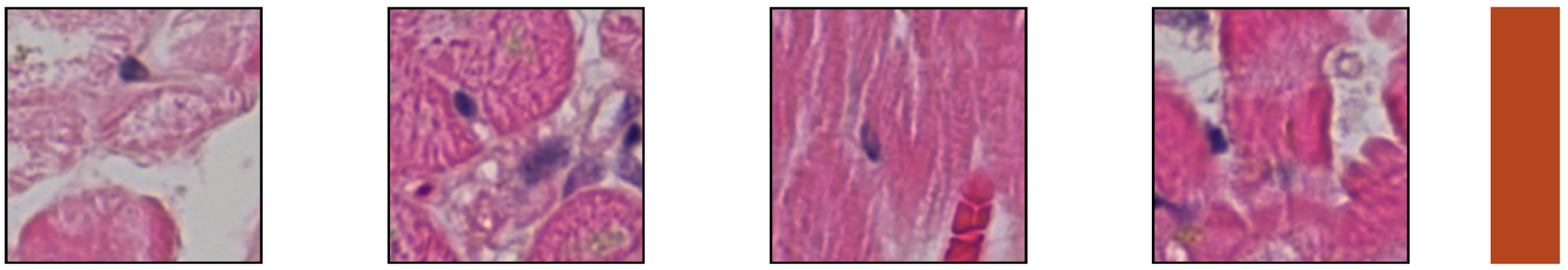
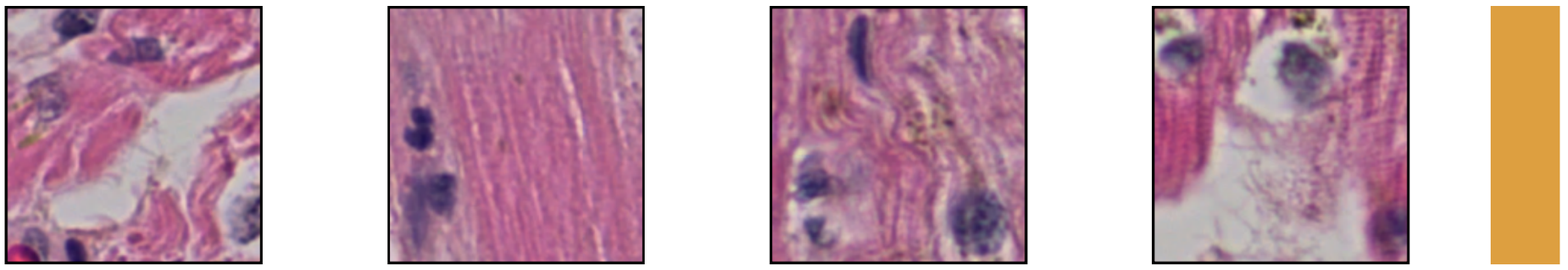
myocardium



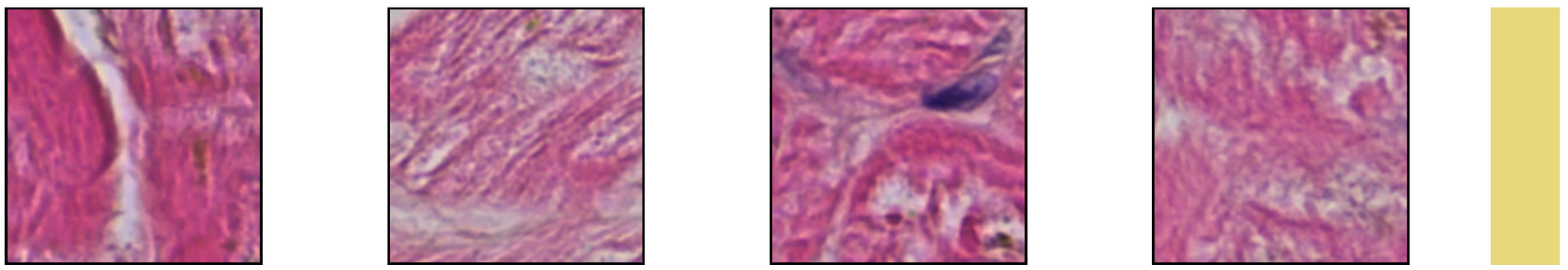
damaged myocardium 1



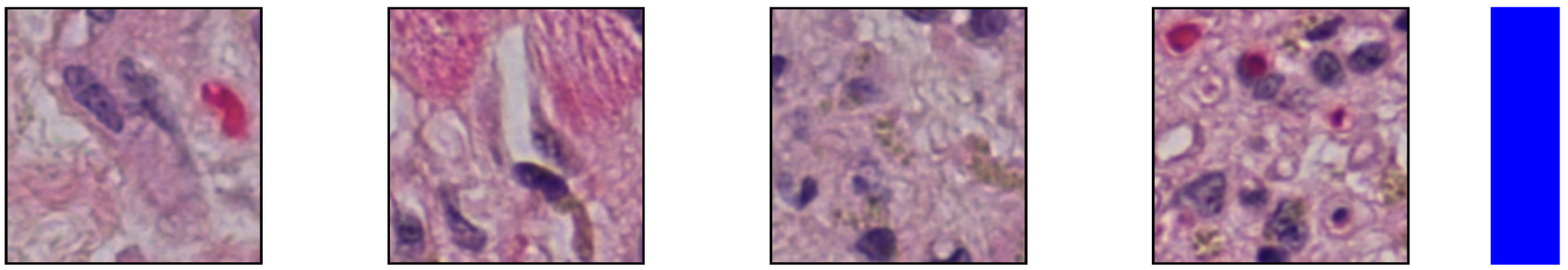
damaged myocardium 2



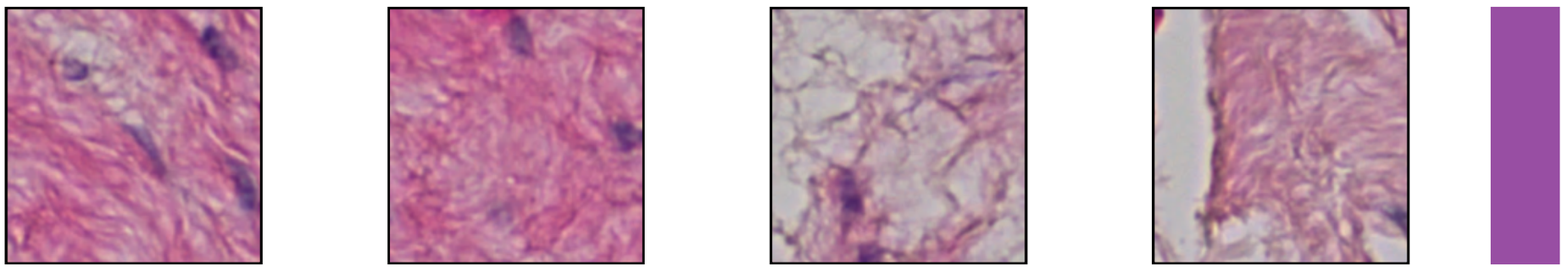
damaged myocardium 3



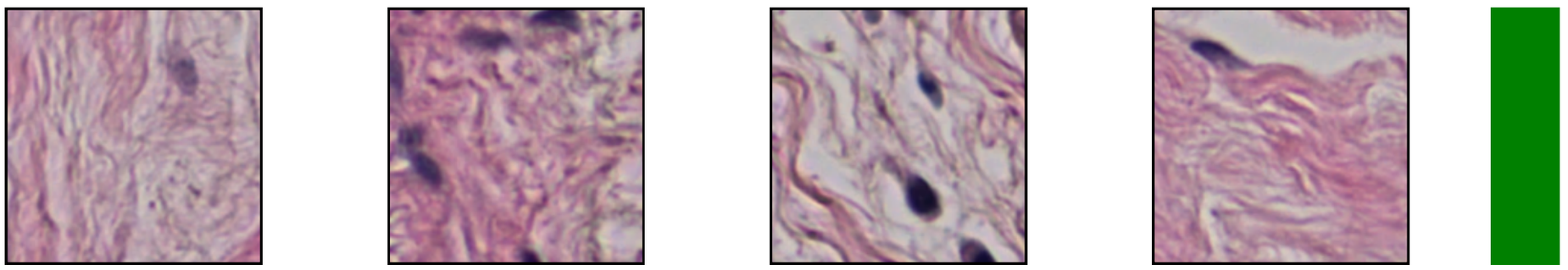
fresh infarct with demarcation, early granulation



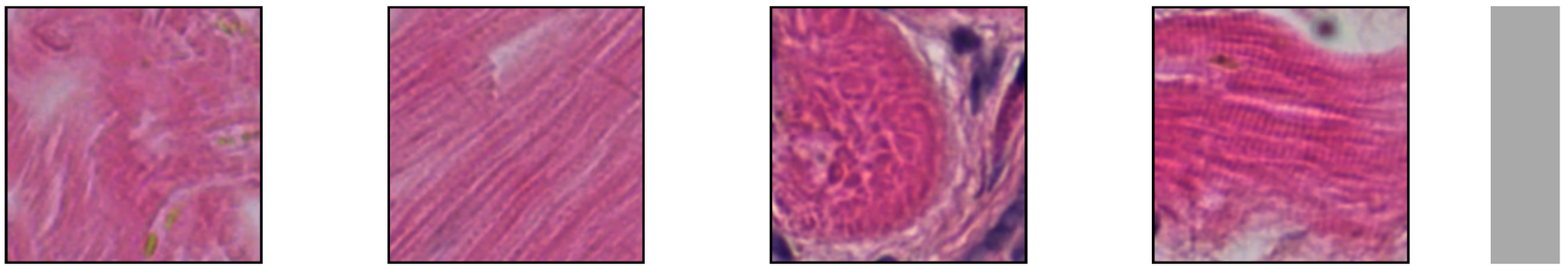
granulation tissue, perivascular scar with immune cells (older)



fibrotic tissue, scar tissue



necrotic tissue



fat tissue, adipose tissue

