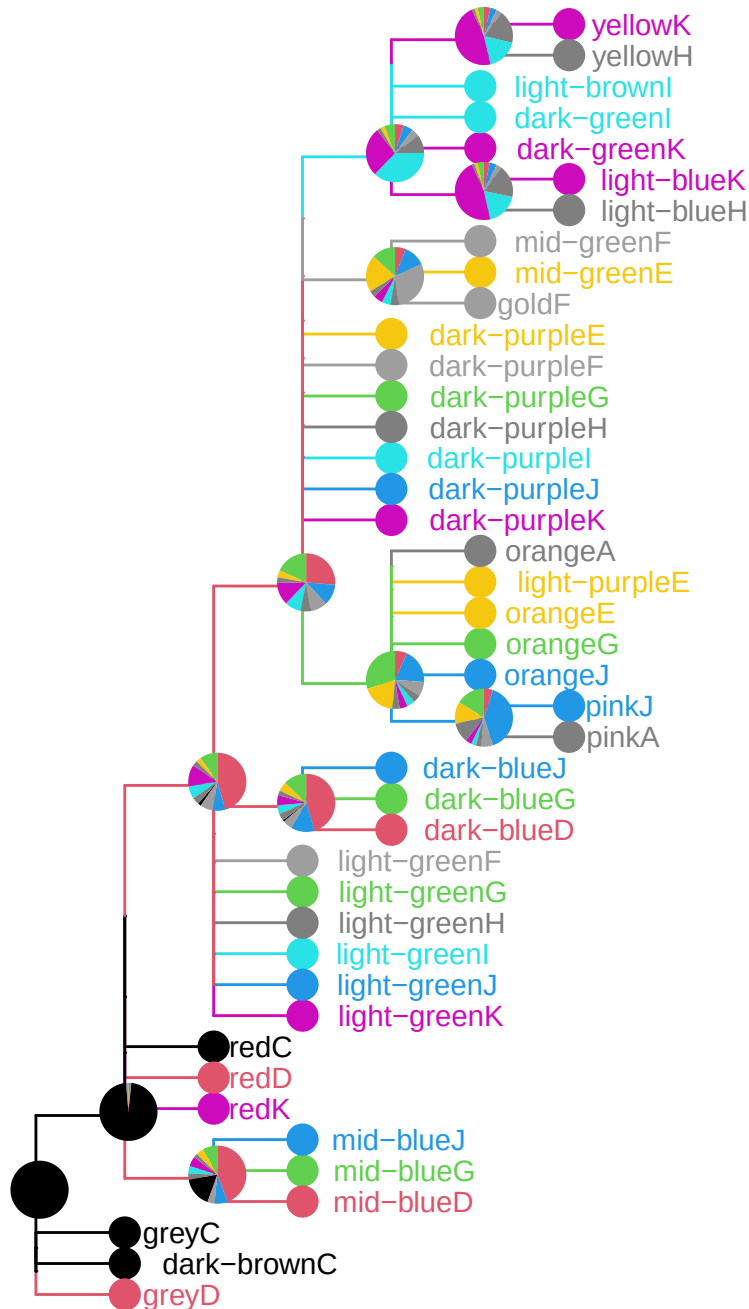




Tissue

- prostate
- seminal-vesicle
- bladder
- right-pelvic-lymph-node-12
- left-pelvic-lymph-node-8
- left-pelvic-lymph-node-5
- left-adrenal-gland
- right-adrenal-gland
- pelvic-lymph-node-7
- left-humerus-bone-marrow