

MY SKIN

Doctor Case Report

Generated at 11 Jun 2026, 16.12

REPORT SUMMARY

Case ID	SCN-1781169060255
Status	Approved
Received At	11 Jun 2026, 16.12
Reviewed At	11 Jun 2026, 16.12
Doctor	Dr. Elena Aris
Clinic	Kosambi Dermatology Clinic

PATIENT INFORMATION

Patient Name	irham kurnia putra
Patient Email	kurniaputra.irham@gmail.com
Gender	-
Age	-
Date of Birth	-

CLINICAL SCAN

Scan ID	SCN-1781169060255
Body Site	titit
Complaint	borok berdarah keluar mani
Patient Notes	-
Image URL	/uploads/scan_1781169060254_w9hahmx1o.jpeg
Uploaded At	11 Jun 2026, 16.11

Image Report

Scan Image



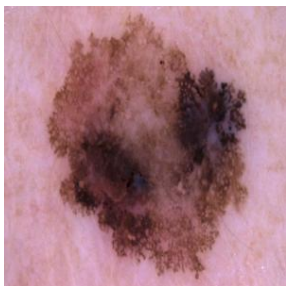

Grad-CAM



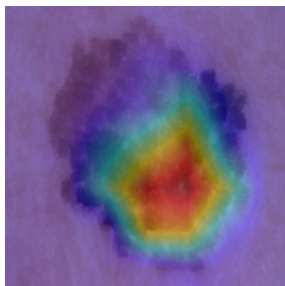

Annotation



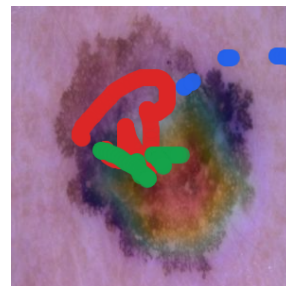

Scan: /uploads/scan_1781169060254_w9hahmx1o.jpeg

Grad-CAM: /uploads/gradcam/gradcam_1781169073243_eb8bc38d-c687-4939-be80-e5158cad27a9.jpg

Annotation: /uploads/annotations/annotation_1781169133118_5y4hhv3kn.png

AI ANALYSIS

AI Prediction	Malignant
AI Confidence	100%
Analyzed At	11 Jun 2026, 16.11

AI Details

{ "prediction": "Malignant", "confidence": 0.9967, "probabilities": [0.003296440001577139, 0.996703565120697], "status": "success" }

DOCTOR REVIEW

Final Diagnosis	Approved
Review Status	Approved
Zoom	4.0x
Light	Polarized
Physician Observation	
titit nya borok banget	

OBSERVATION TIMELINE

Timeline
No additional doctor observations recorded.

CLINICAL RECOMMENDATION

Recommendation
Continue patient monitoring according to the final clinical diagnosis. Escalate to in-person evaluation if lesion size, color, border, or symptoms change.