

Date: 04 dec,2020

Patient info.

Firstname : XXXXXXXXXXXX

Lastname : XXXXXXXXXXXX

Age : XX

Sex : XXXX

Mobile no. : XXXXXXXXXXXX

Registration no. : XXXX

Patient History

Lorem ipsum dolor sit amet consectetur adipisicing elit. Accusantium, fugiat. Est, consectetur excepturi? Ut rem provident quas nam explicabo sed!

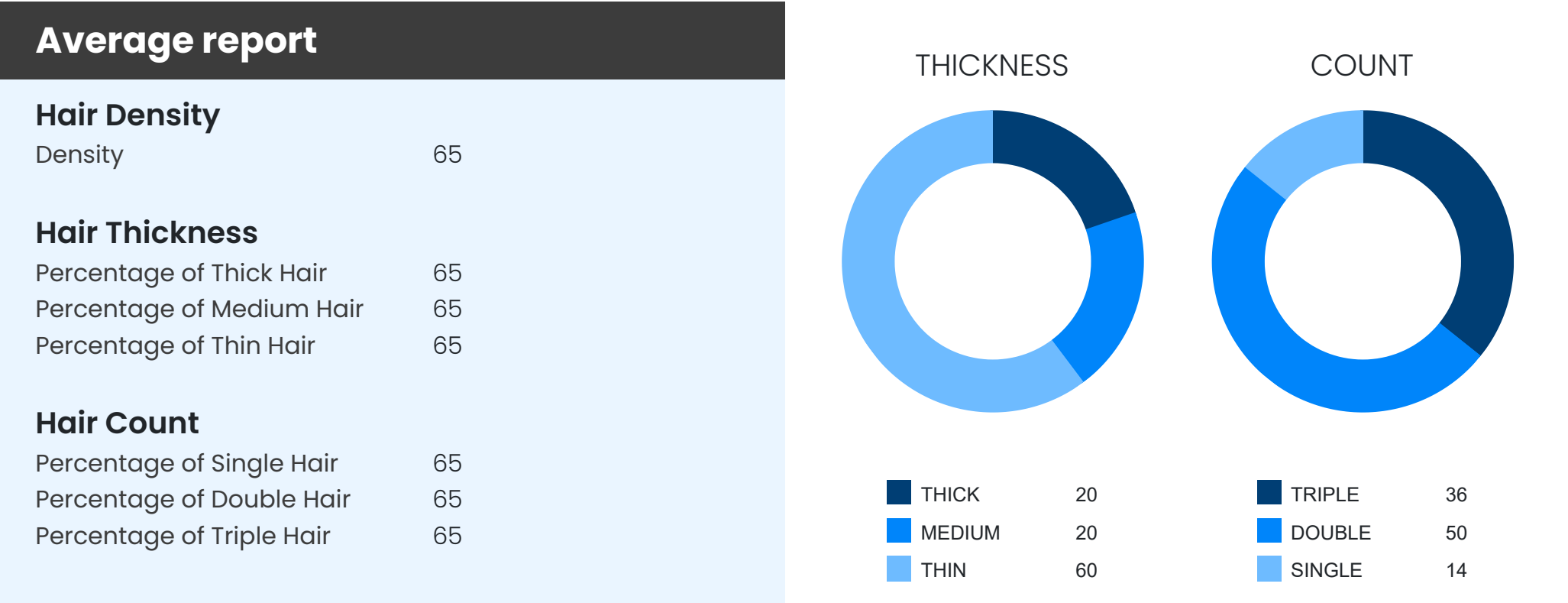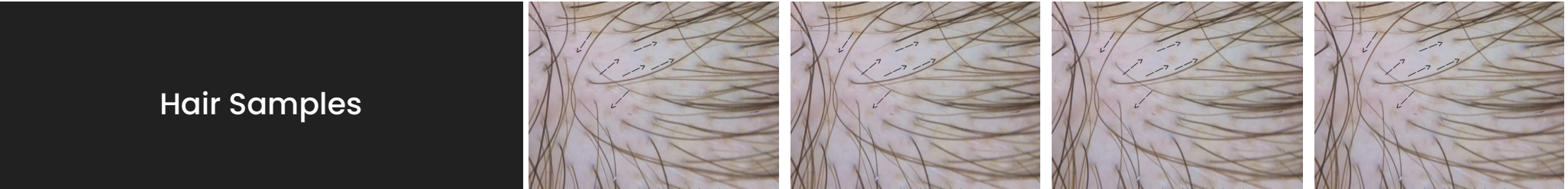

SCALP AREA	Frontal	Vertex	Occipital	Temporoparietal
Hair density (hairs/cm2)	154.3 ± 12.8	162.9 ± 15.7	160.2 ± 15.3	133.7 ± 14.6
Variation as compared to standard { % }	62	54	77	56
Hair diameter (µm)	81.1 ± 6.9	80.8 ± 5.9	80.3 ± 5.1	80.1 ± 4.5
Variation as compared to standard { % }	XXX XXX	XXX XXX	XXX XXX	XXX XXX
Thin hair (<30 µm) { % }	XXX XXX	XXX XXX	XXX XXX	XXX XXX
Medium hair (30–50µm) { % }	XXX XXX	XXX XXX	XXX XXX	XXX XXX
Thick hair (>50 µm) { % }	XXX XXX	XXX XXX	XXX XXX	XXX XXX
Variation in hair density	XXX XXX	XXX XXX	XXX XXX	XXX XXX
Single follicular units { % }	XXX XXX	XXX XXX	XXX XXX	XXX XXX
Double follicular units { % }	XXX XXX	XXX XXX	XXX XXX	XXX XXX
Triple or more follicular units { % }	XXX XXX	XXX XXX	XXX XXX	XXX XXX

Comments

Lorem ipsum dolor sit amet consectetur adipisicing elit. Accusantium, fugiat. Est, consectetur excepturi? Ut rem provident quas nam explicabo sed!

Lorem ipsum dolor sit amet consectetur adipisicing elit. Accusantium, fugiat. Est, consectetur excepturi? Ut rem provident quas nam explicabo sed!

Lorem ipsum dolor sit amet consectetur adipisicing elit. Accusantium, fugiat. Est, consectetur excepturi? Ut rem provident quas nam explicabo sed!

Lorem ipsum dolor sit amet consectetur adipisicing elit. Accusantium, fugiat. Est, consectetur excepturi? Ut rem provident quas nam explicabo sed!

Lorem ipsum dolor sit amet consectetur adipisicing elit. Accusantium, fugiat. Est, consectetur excepturi? Ut rem provident quas nam explicabo sed!

Learn more about us at [LOGY.AI](#)

Doctor's Signature