

ECG Report

DECK MOUNT

Patient Details

Name:	Yash	Age:	39	Gender:	Male
Date:	2025-12-03	Time:	17:36:28		

Report Overview

Maximum Heart Rate:	0 bpm
Minimum Heart Rate:	0 bpm
Average Heart Rate:	131 bpm

OBSERVATION

Interval Names	Observed Values	Standard Range
Heart Rate	131 bpm	60-100
PR Interval	159 ms	120 ms - 200 ms
QRS Complex	76 ms	70 ms - 120 ms
QT Interval	472 ms	300 ms - 450 ms
QTc Interval	492 ms	300 ms - 450 ms
QRS Axis	--°	Normal
ST Segment	-2 mV	-0.5 mV to +1.0 mV

ECG Report Conclusion

S.No.	Conclusion
1	Tachycardia detected
2	Normal PR interval
3	Normal QRS duration
4	Low HRV
5	---
6	---
7	---
8	---

Name: Yash

HR : 131 bpm

P/QRS/T : --°/26°/-°

Age: 39

PR : 159 ms

RV5/SV1 : 1.41/0.48 mV

Gender: Male

QRS : 76 ms

SV1+RV5 : 1.89 mV

Date: 2025-12-03

RR : 458 ms

Time: 17:36:28

QT : 472 ms

ST : -2 mV

QTc : 492 ms

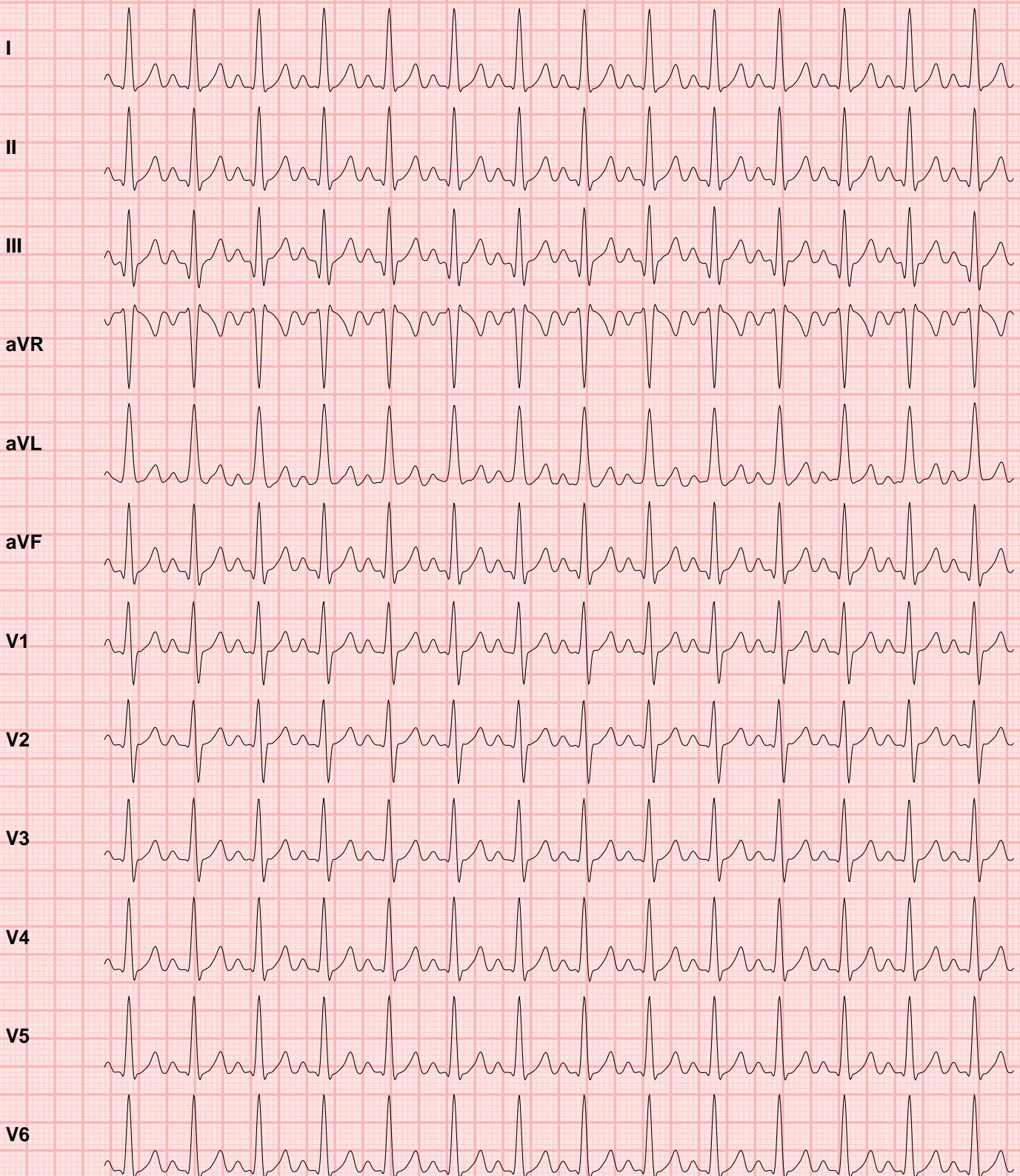

**◆ CONCLUSION ◆**

- | | |
|-------------------------|-----------------------|
| 1. Tachycardia detected | 2. Normal PR interval |
| 3. Normal QRS duration | 4. Low HRV |
| 5. --- | 6. --- |
| 7. --- | 8. --- |

Doctor Name: Divyansh

Doctor Sign: