

Patient Details

Name:	Ankur	Age:	39	Gender:	Male
Date:	2025-12-03	Time:	17:19:03		

Report Overview

Maximum Heart Rate:	0 bpm
Minimum Heart Rate:	0 bpm
Average Heart Rate:	141 bpm

OBSERVATION

Interval Names	Observed Values	Standard Range
Heart Rate	141 bpm	60-100
PR Interval	150 ms	120 ms - 200 ms
QRS Complex	72 ms	70 ms - 120 ms
QT Interval	413 ms	300 ms - 450 ms
QTC Interval	433 ms	300 ms - 450 ms
QTCF Interval	433 ms	300 ms - 450 ms
QRS Axis	--°	Normal
ST Segment	-2 mV	-0.5 mV to +1.0 mV

ECG Report Conclusion

S.No.	Conclusion
1	Tachycardia detected
2	Normal PR interval
3	Normal QRS duration
4	Low HRV
5	---
6	---
7	---

Name: Ankur	8	---	HR : 141 bpm	P/QRS/T : --°/26°/--°
Age: 39			PR : 150 ms	RV5/SV1 : 1.45/0.55 mV
Gender: Male			QRS : 72 ms	SV1+RV5 : 2.01 mV
			RR : 425 ms	
			QT : 413 ms	ST : -2 mV
			QTc : 433 ms	

Date: 2025-12-03
Time: 17:19:03



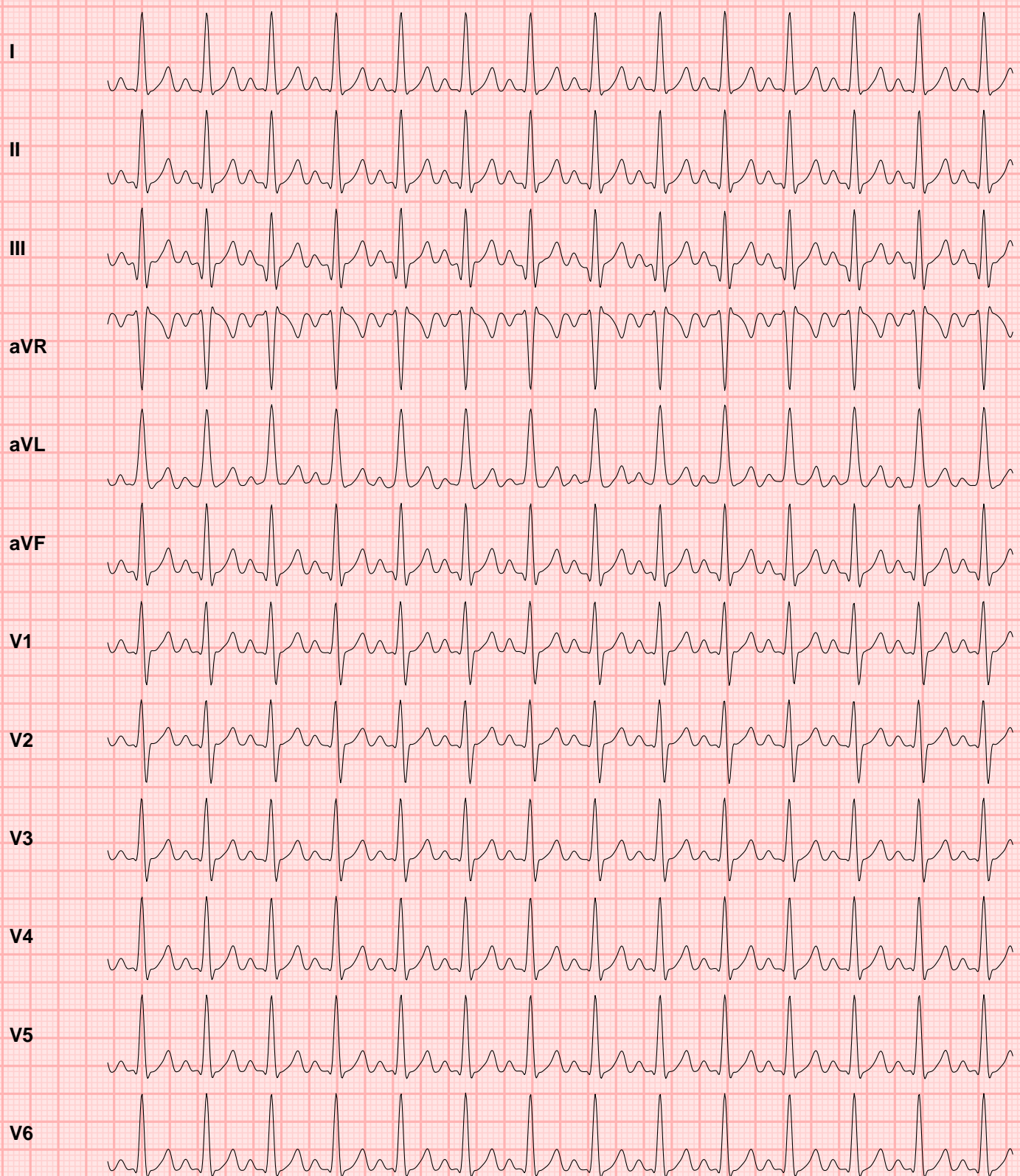

◆ CONCLUSION ◆

- | | |
|-------------------------|-----------------------|
| 1. Tachycardia detected | 2. Normal PR interval |
| 3. Normal QRS duration | 4. Low HRV |

Doctor Name: Divyansh

Doctor Sign: