

Patient Details

| | | | | | |
|-------|----------------------|-------|----------|---------|------|
| Name: | indresh virkam singh | Age: | 22 | Gender: | Male |
| Date: | 2025-11-19 | Time: | 14:33:22 | | |

Report Overview

| | |
|---------------------|--------|
| Maximum Heart Rate: | 0 bpm |
| Minimum Heart Rate: | 0 bpm |
| Average Heart Rate: | 70 bpm |

OBSERVATION

| Interval Names | Observed Values | Standard Range |
|----------------|-----------------|-----------------|
| Heart Rate | 70 bpm | 60-100 |
| PR Interval | 157 ms | 120 ms - 200 ms |
| QRS Complex | 63 ms | 70 ms - 120 ms |
| QRS Axis | --° | Normal |
| QT Interval | 270 ms | 300 ms - 450 ms |
| QTC Interval | 290 ms | 300 ms - 450 ms |
| ST Interval | -2 ms | 80 ms - 120 ms |

ECG Report Conclusion

| S.No. | Conclusion |
|-------|---------------------|
| 1 | Normal heart rate |
| 2 | Normal PR interval |
| 3 | Normal QRS duration |
| 4 | Low HRV |

Name: indresh virkam singh HR : 70 bpm P/QRS/T : ---°
Age: 22 PR : 157 ms RV5/SV1 : 1.736/0.923
Gender: Male QRS : 63 ms RV5+SV1 : 2.659
 RR : 857 ms QTCF : 0.049
 QT : 270 ms ST : -2 ms
 QTc : 290 ms 12.5 mm/s 0.5~35Hz AC : 50Hz 10 mm/mV

DECK MOUNT

Date: 2025-11-19
Time: 14:33:22



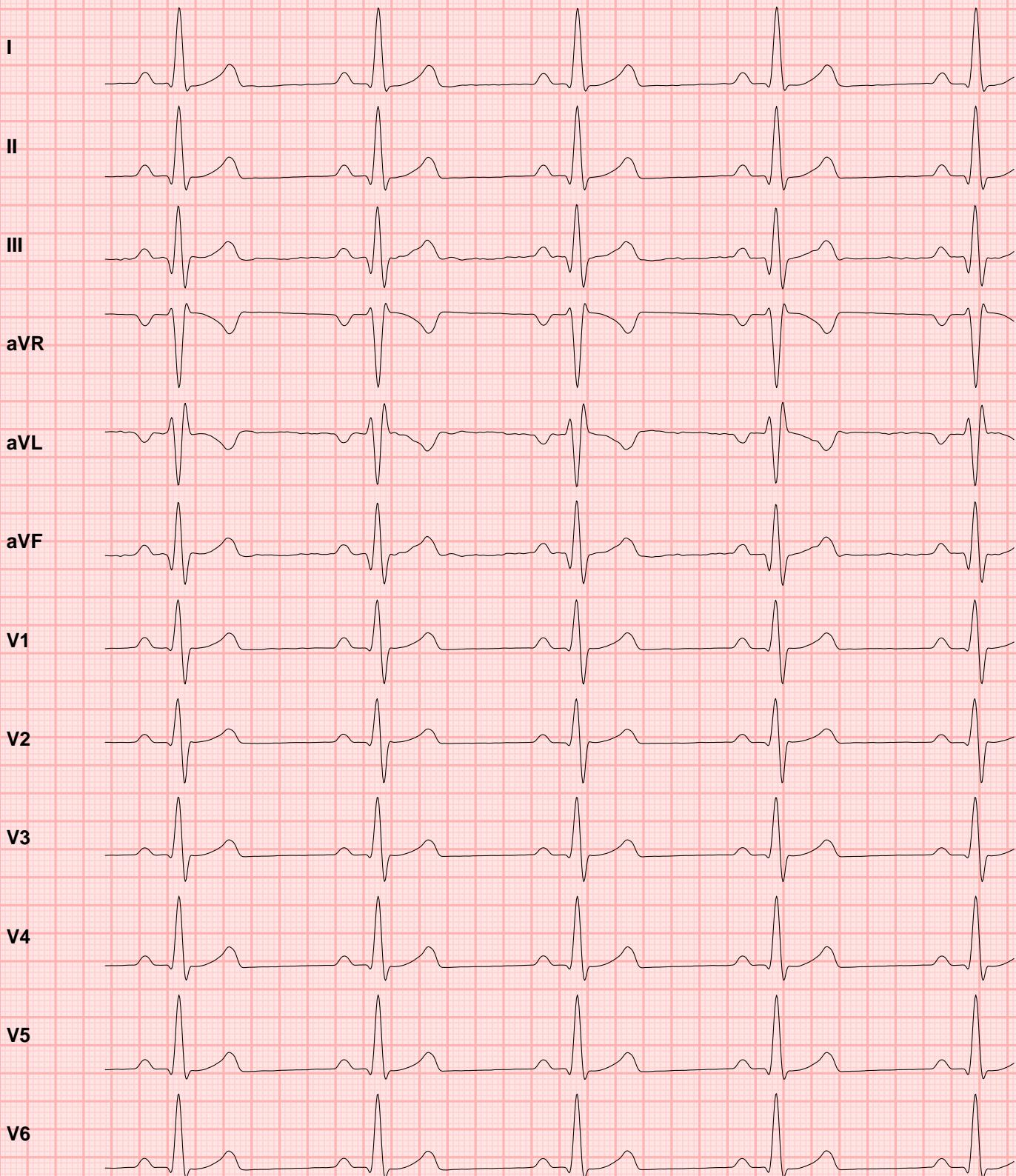

◆ CONCLUSION ◆

- | | |
|------------------------|-----------------------|
| 1. Normal heart rate | 2. Normal PR interval |
| 3. Normal QRS duration | 4. Low HRV |

Doctor Name: rajeev sir
Doctor Sign: