

Patient Details

Name:	indresh virkam singh	Age:	22	Gender:	Male
Date:	2025-11-19	Time:	15:07:13		

Report Overview

Maximum Heart Rate:	0 bpm
Minimum Heart Rate:	0 bpm
Average Heart Rate:	150 bpm

OBSERVATION

Interval Names	Observed Values	Standard Range
Heart Rate	150 bpm	60-100
PR Interval	143 ms	120 ms - 200 ms
QRS Complex	64 ms	70 ms - 120 ms
QRS Axis	--°	Normal
QT Interval	466 ms	300 ms - 450 ms
QTC Interval	486 ms	300 ms - 450 ms
ST Interval	-1 ms	80 ms - 120 ms

ECG Report Conclusion

S.No.	Conclusion
1	Tachycardia detected
2	Normal PR interval
3	Normal QRS duration
4	Moderate HRV

Name: indresh virkam singh HR : 150 bpm P/QRS/T : 171/-2/50°
Age: 22 PR : 143 ms RV5/SV1 : 1.743/0.885
Gender: Male QRS : 64 ms RV5+SV1 : 2.628
 RR : 400 ms QTcF : 0.049
 QT : 466 ms ST : -1 ms
 QTc : 486 ms 50 mm/s 0.5–35Hz AC : 50Hz 10 mm/mV

DECK MOUNT

Date: 2025-11-19
Time: 15:07:13



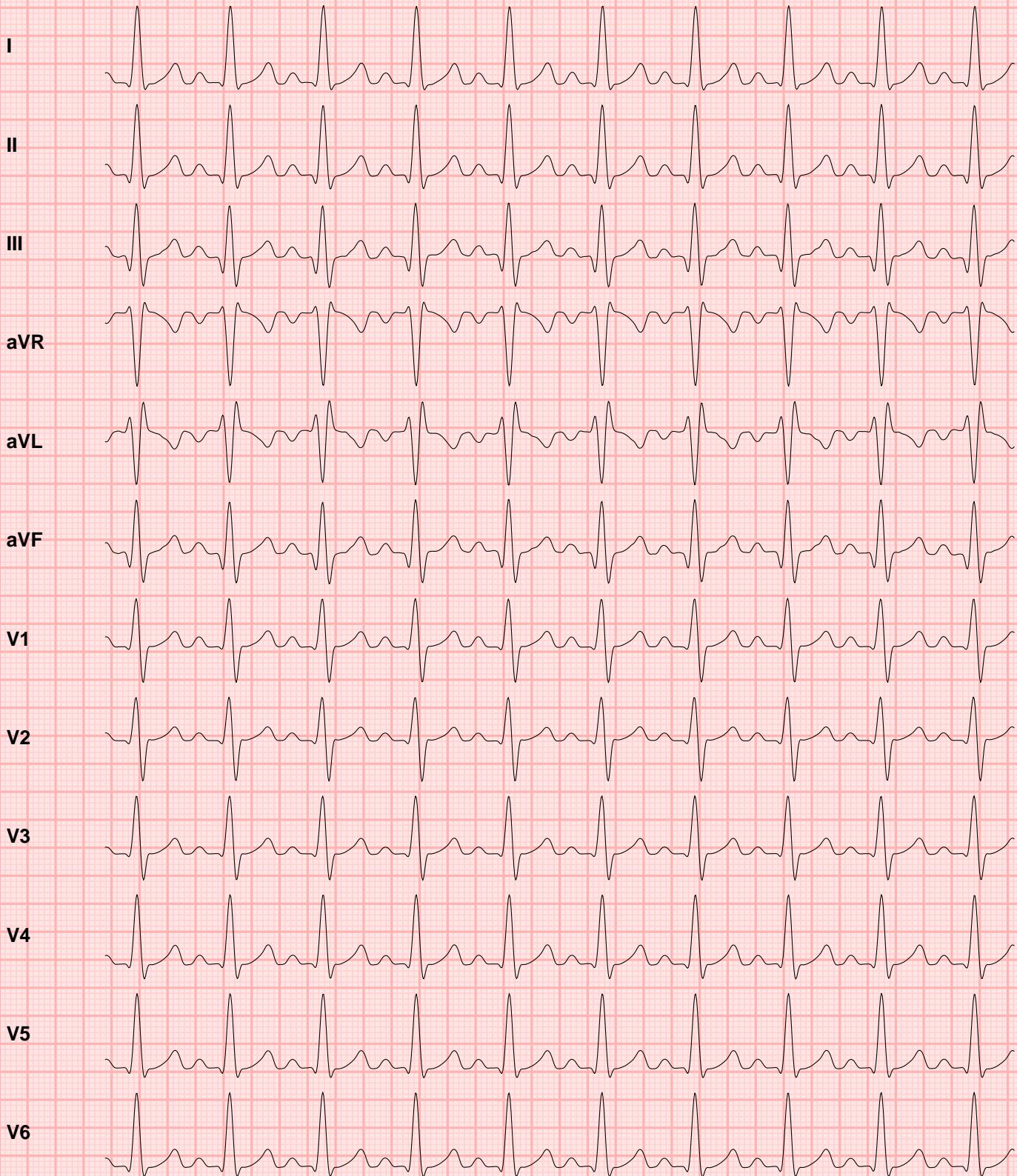

Doctor Name: rajeev sir
Doctor Sign:

◆ CONCLUSION ◆

1. Tachycardia detected
2. Normal PR interval
3. Normal QRS duration
4. Moderate HRV