

Patient Details

Name:	indresh virkam singh	Age:	22	Gender:	Male
Date:	2025-11-19	Time:	15:10:17		

Report Overview

Maximum Heart Rate:	0 bpm
Minimum Heart Rate:	0 bpm
Average Heart Rate:	150 bpm

OBSERVATION

Interval Names	Observed Values	Standard Range
Heart Rate	150 bpm	60-100
PR Interval	141 ms	120 ms - 200 ms
QRS Complex	63 ms	70 ms - 120 ms
QRS Axis	--°	Normal
QT Interval	456 ms	300 ms - 450 ms
QTC Interval	476 ms	300 ms - 450 ms
ST Interval	-1 ms	80 ms - 120 ms

ECG Report Conclusion

S.No.	Conclusion
1	Tachycardia detected
2	Normal PR interval
3	Normal QRS duration

Name: indresh virkam singh HR : 150 bpm P/QRS/T : 178/-2/84°
Age: 22 PR : 141 ms RV5/SV1 : 1.744/0.911
Gender: Male QRS : 63 ms RV5+SV1 : 2.656
 RR : 400 ms QTCF : 0.049
 QT : 456 ms ST : -1 ms
 QTc : 476 ms 50 mm/s 0.5–35Hz AC : 50Hz 10 mm/mV

DECK MOUNT

Date: 2025-11-19
Time: 15:10:17



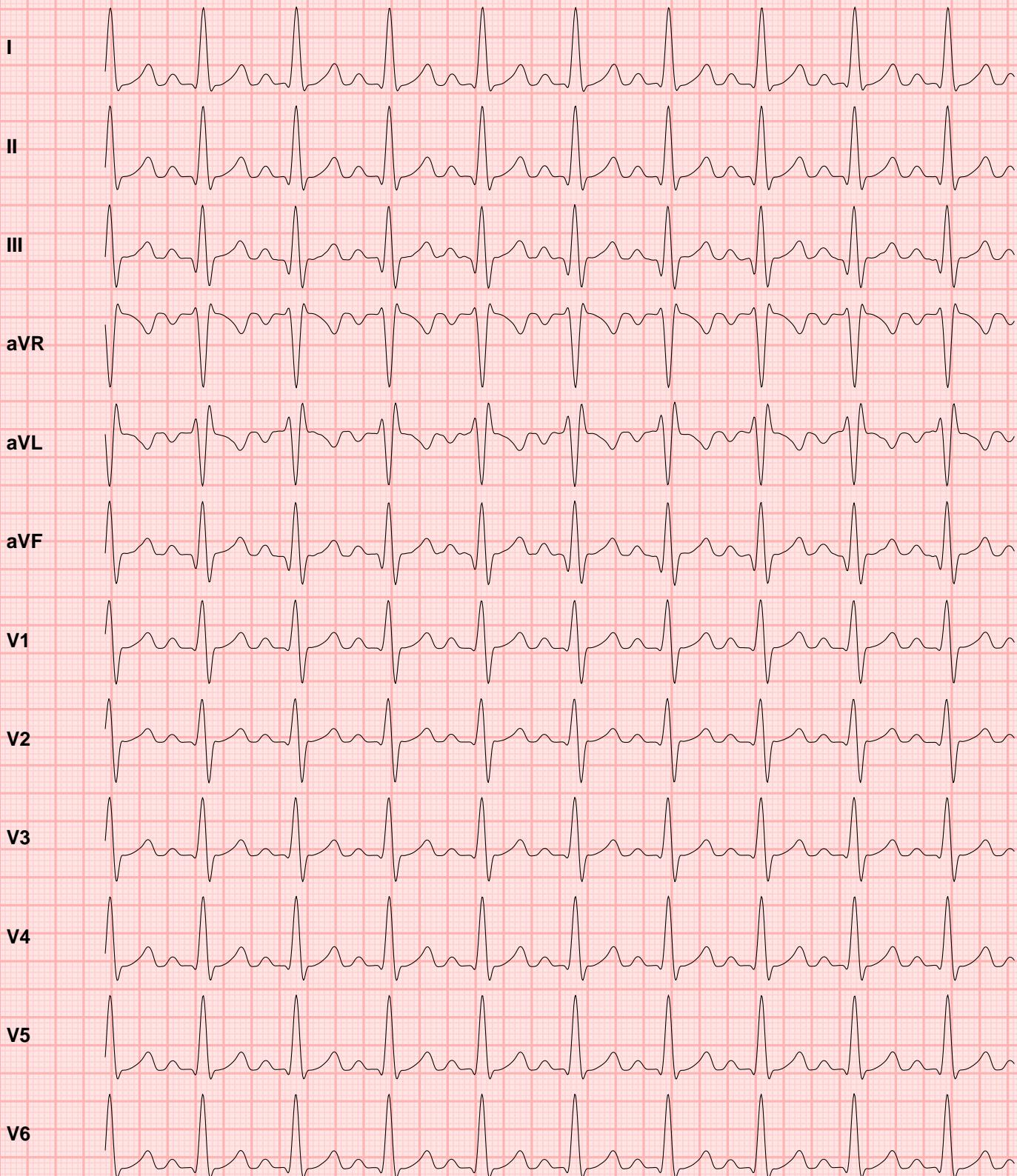

◆ CONCLUSION ◆

- | | |
|-------------------------|-----------------------|
| 1. Tachycardia detected | 2. Normal PR interval |
| 3. Normal QRS duration | |

Doctor Name: rajeev sir
Doctor Sign: