

Patient Details

| | | | | | |
|-------|----------------------|-------|----------|---------|------|
| Name: | indresh virkam singh | Age: | 22 | Gender: | Male |
| Date: | 2025-11-20 | Time: | 15:09:21 | | |

Report Overview

| | |
|---------------------|--------|
| Maximum Heart Rate: | 0 bpm |
| Minimum Heart Rate: | 0 bpm |
| Average Heart Rate: | 60 bpm |

OBSERVATION

| Interval Names | Observed Values | Standard Range |
|----------------|-----------------|-----------------|
| Heart Rate | 60 bpm | 60-100 |
| PR Interval | 160 ms | 120 ms - 200 ms |
| QRS Complex | 85 ms | 70 ms - 120 ms |
| QRS Axis | --° | Normal |
| QT Interval | 360 ms | 300 ms - 450 ms |
| QTC Interval | 380 ms | 300 ms - 450 ms |
| ST Interval | 90 ms | 80 ms - 120 ms |

ECG Report Conclusion

| S.No. | Conclusion |
|-------|-----------------------------|
| 1 | Normal heart rate |
| 2 | Normal PR interval |
| 3 | Normal QRS duration |
| 4 | Good heart rate variability |

Name: indresh virkam singh

HR : 60 bpm

P/QRS/T : 186/5/36°

DECK MOUNT

Age: 22

PR : 160 ms

RV5/SV1 : 1.752/1.167

Date: 2025-11-20

Gender: Male

QRS : 85 ms

RV5+SV1 : 2.919

Time: 15:09:21

RR : 1000 ms

QTCF : 0.049

QT : 360 ms

ST : 90 mv

QTc : 380 ms

12.5 mm/s 0.5~35Hz AC : 50Hz 10 mm/mV



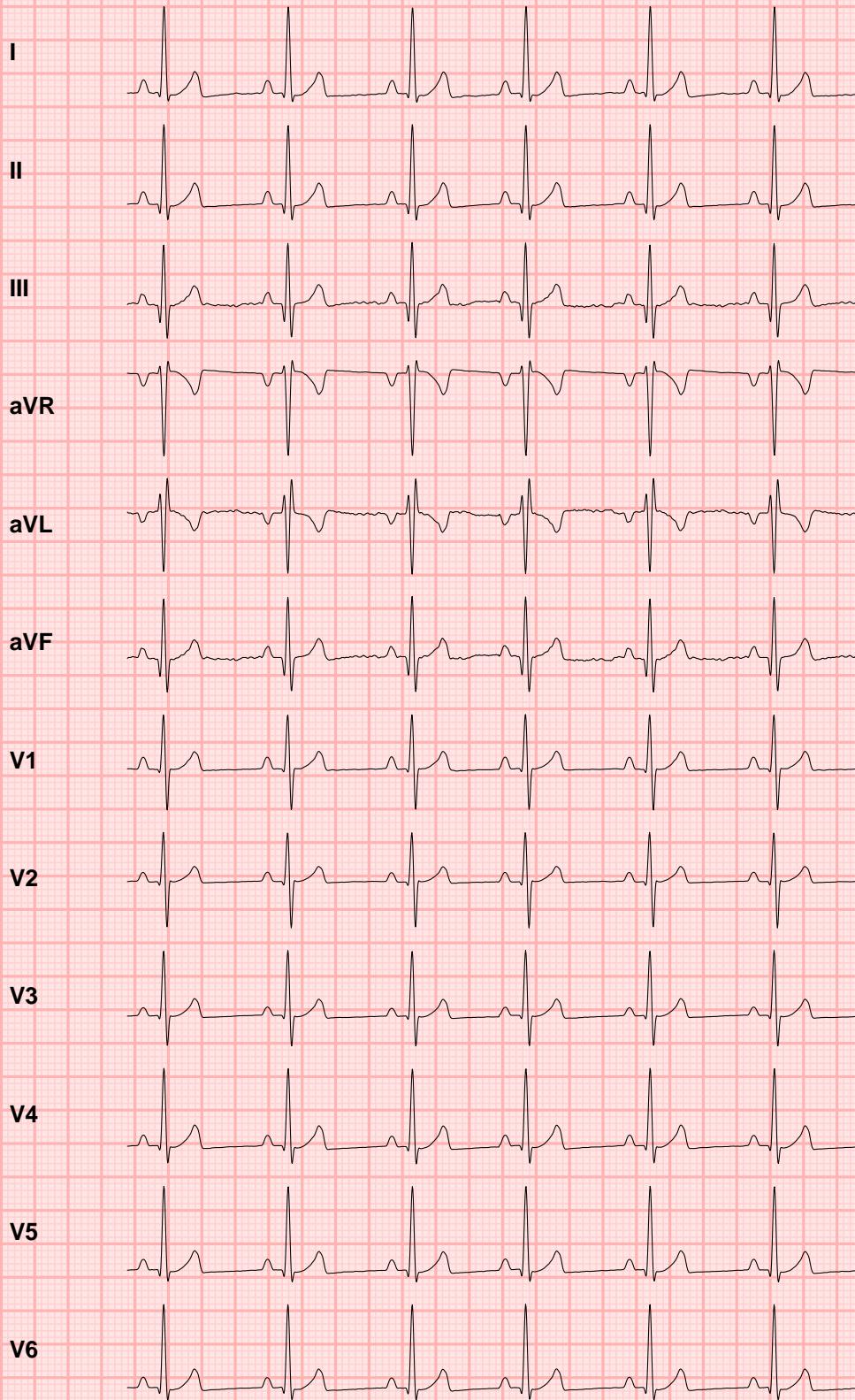

Doctor Name: rajeev sir

Doctor Sign:

◆ CONCLUSION ◆

1. Normal heart rate
3. Normal QRS duration

2. Normal PR interval
4. Good heart rate variability