

Patient Details

| | | | | | |
|-------|----------------------|-------|----------|---------|------|
| Name: | indresh virkam singh | Age: | 22 | Gender: | Male |
| Date: | 2025-11-21 | Time: | 10:22:01 | | |

Report Overview

| | |
|---------------------|--------|
| Maximum Heart Rate: | 0 bpm |
| Minimum Heart Rate: | 0 bpm |
| Average Heart Rate: | 91 bpm |

OBSERVATION

| Interval Names | Observed Values | Standard Range |
|----------------|-----------------|-----------------|
| Heart Rate | 91 bpm | 60-100 |
| PR Interval | 161 ms | 120 ms - 200 ms |
| QRS Complex | 81 ms | 70 ms - 120 ms |
| QRS Axis | --° | Normal |
| QT Interval | 446 ms | 300 ms - 450 ms |
| QTC Interval | 466 ms | 300 ms - 450 ms |
| ST Interval | -4 ms | 80 ms - 120 ms |

ECG Report Conclusion

| S.No. | Conclusion |
|-------|---------------------|
| 1 | Normal heart rate |
| 2 | Normal PR interval |
| 3 | Normal QRS duration |
| 4 | Low HRV |



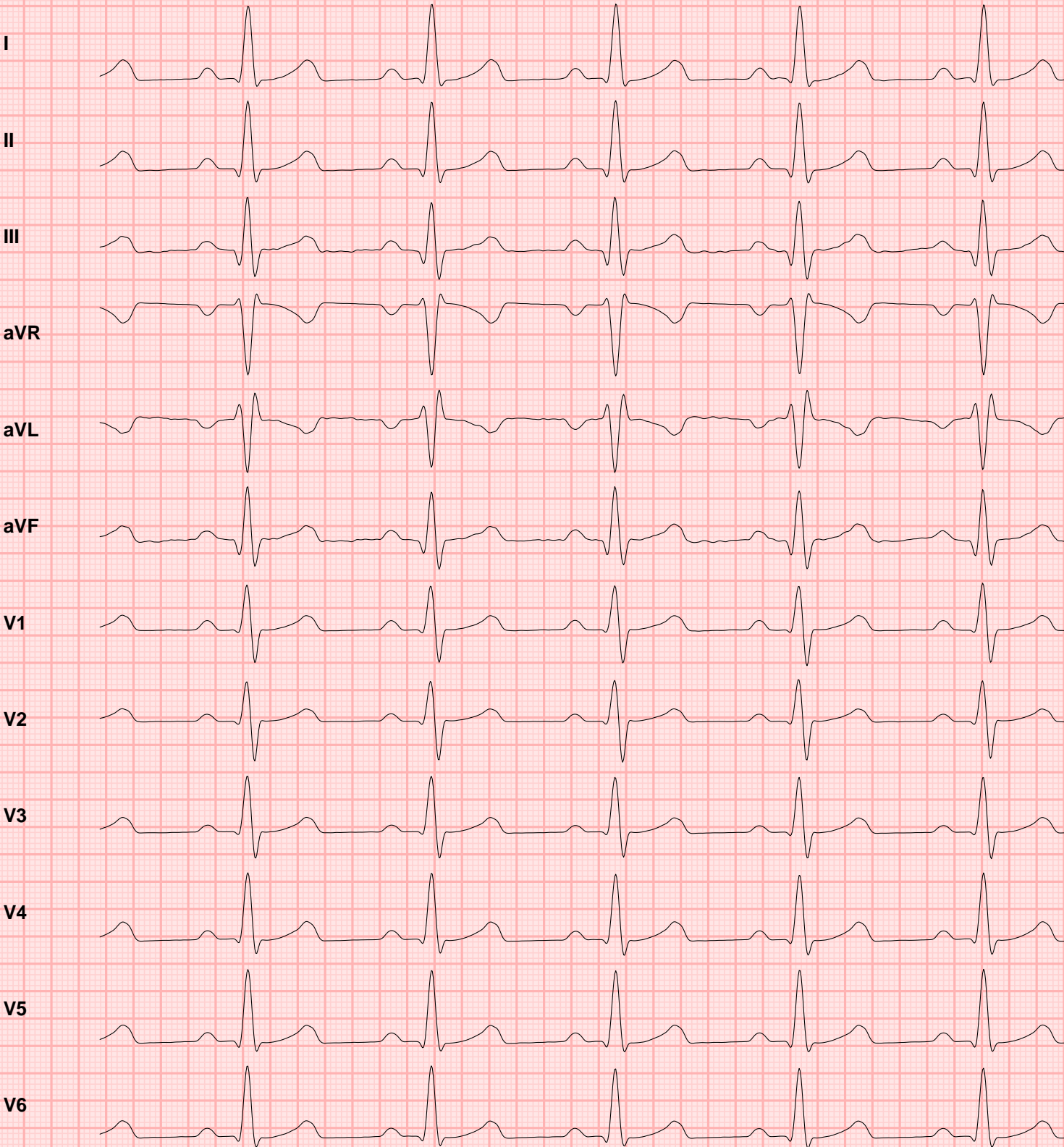

Doctor Name: rajeev sir
Doctor Sign:

◆ CONCLUSION ◆

1. Normal heart rate

2. Normal PR interval

3. Normal QRS duration

4. Low HRV