

Patient Details

Name:	indresh virkam singh	Age:	22	Gender:	Male
Date:	2025-11-24	Time:	10:36:28		

Report Overview

Maximum Heart Rate:	0 bpm
Minimum Heart Rate:	0 bpm
Average Heart Rate:	90 bpm

OBSERVATION

Interval Names	Observed Values	Standard Range
Heart Rate	90 bpm	60-100
PR Interval	159 ms	120 ms - 200 ms
QRS Complex	62 ms	70 ms - 120 ms
QRS Axis	--°	Normal
QT Interval	459 ms	300 ms - 450 ms
QTC Interval	479 ms	300 ms - 450 ms
ST Interval	-2 ms	80 ms - 120 ms

ECG Report Conclusion

S.No.	Conclusion
1	Normal heart rate
2	Normal PR interval
3	Normal QRS duration
4	Low HRV

Name: indresh virkam singh HR : 90 bpm P/QRS/T : 45/1/21°
Age: 22 PR : 159 ms RV5/SV1 : 1.772/0.953
Gender: Male QRS : 62 ms RV5+SV1 : 2.726
 RR : 666 ms QTCF : 0.049
 QT : 459 ms ST : -2 ms
 QTc : 479 ms 25.0 mm/s 0.5~35Hz AC : 50Hz 10.0 mm/mV

DECK MOUNT

Date: 2025-11-24
Time: 10:36:28



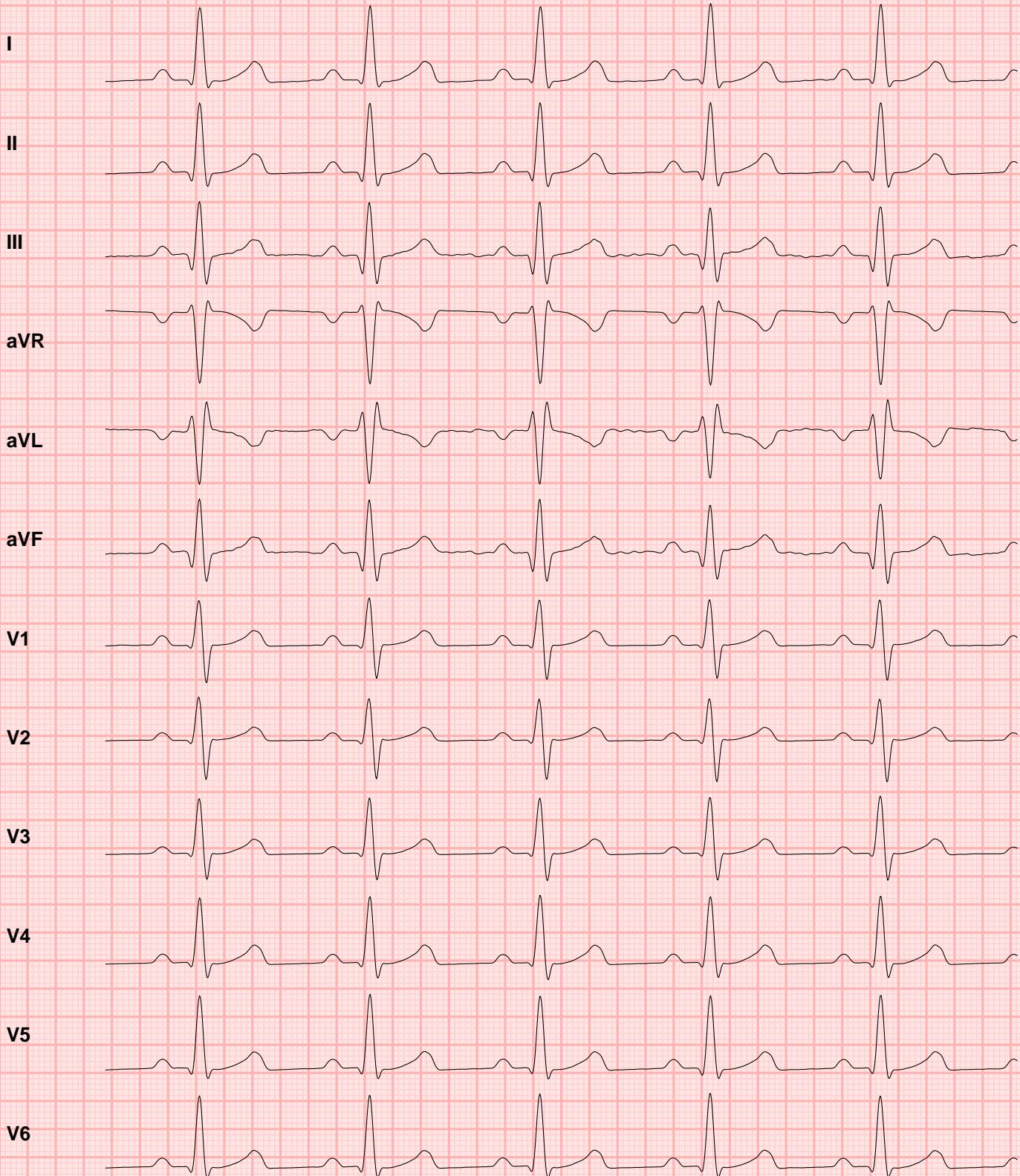

◆ CONCLUSION ◆

- | | |
|------------------------|-----------------------|
| 1. Normal heart rate | 2. Normal PR interval |
| 3. Normal QRS duration | 4. Low HRV |

Doctor Name: rajeev sir
Doctor Sign: