

Patient Details

Name:	indresh virkam singh	Age:	22	Gender:	Male
Date:	2025-11-24	Time:	11:01:20		

Report Overview

Maximum Heart Rate:	0 bpm
Minimum Heart Rate:	0 bpm
Average Heart Rate:	121 bpm

OBSERVATION

Interval Names	Observed Values	Standard Range
Heart Rate	121 bpm	60-100
PR Interval	175 ms	120 ms - 200 ms
QRS Complex	64 ms	70 ms - 120 ms
QRS Axis	--°	Normal
QT Interval	473 ms	300 ms - 450 ms
QTC Interval	493 ms	300 ms - 450 ms
ST Interval	-1 ms	80 ms - 120 ms

ECG Report Conclusion

S.No.	Conclusion
1	Tachycardia detected
2	Normal PR interval
3	Normal QRS duration
4	Low HRV

Name: indresh virkam singh HR : 121 bpm P/QRS/T : 169/0/22°
Age: 22 PR : 175 ms RV5/SV1 : 1.790/0.975
Gender: Male QRS : 64 ms RV5+SV1 : 2.765
 RR : 495 ms QTcf : 0.049
 QT : 473 ms ST : -1 ms
 QTc : 493 ms 25.0 mm/s 0.5~35Hz AC : 50Hz 10.0 mm/mV

DECK MOUNT

Date: 2025-11-24
Time: 11:01:20



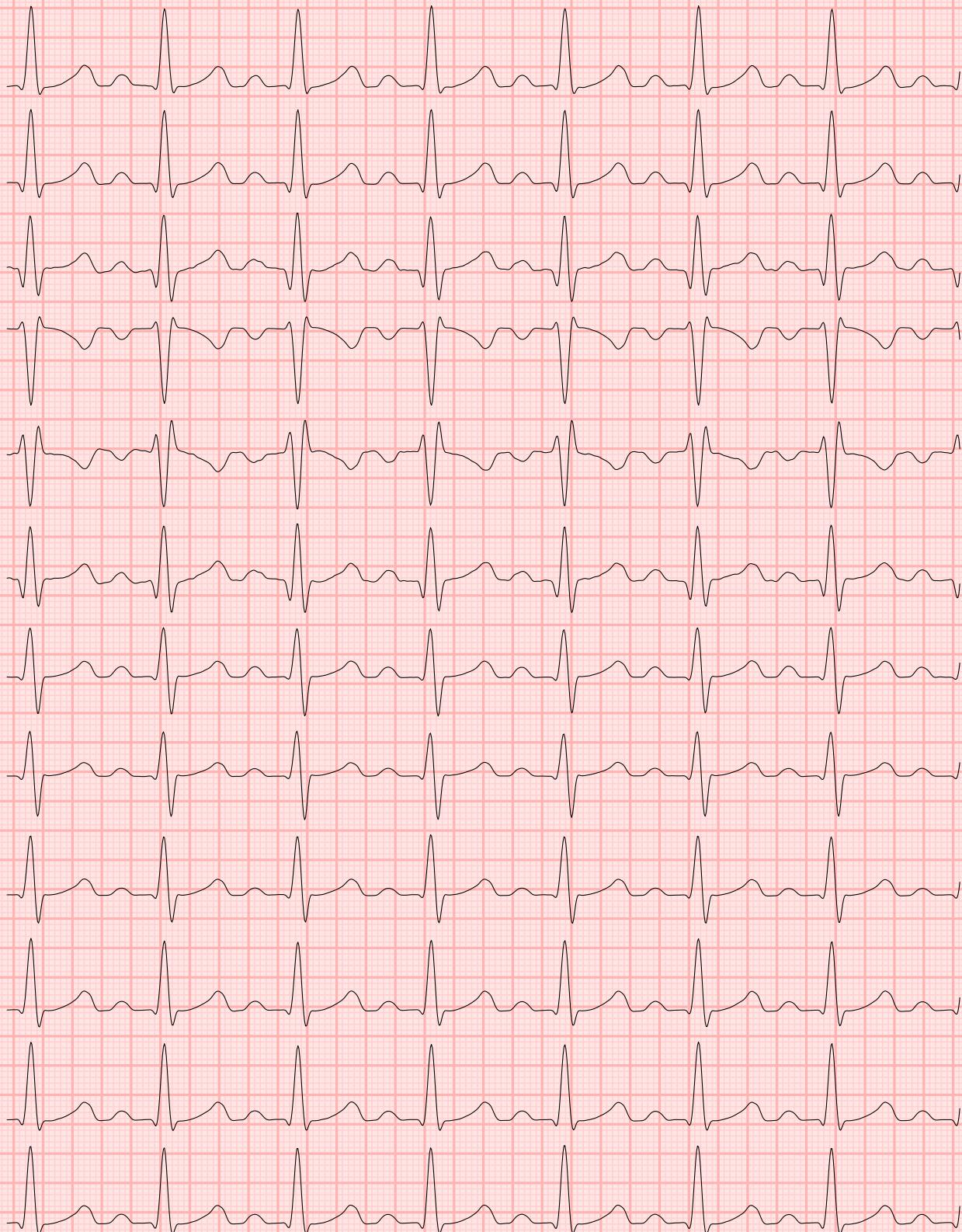

◆ CONCLUSION ◆

- | | |
|-------------------------|-----------------------|
| 1. Tachycardia detected | 2. Normal PR interval |
| 3. Normal QRS duration | 4. Low HRV |

Doctor Name: rajeev sir
Doctor Sign: