

## Patient Details

Name:	indresh	Age:	22	Gender:	Male
Date:	2025-11-24	Time:	13:01:33		

## Report Overview

Maximum Heart Rate:	0 bpm
Minimum Heart Rate:	0 bpm
Average Heart Rate:	144 bpm

## OBSERVATION

Interval Names	Observed Values	Standard Range
Heart Rate	144 bpm	60-100
PR Interval	157 ms	120 ms - 200 ms
QRS Complex	69 ms	70 ms - 120 ms
QRS Axis	--°	Normal
QT Interval	460 ms	300 ms - 450 ms
QTC Interval	480 ms	300 ms - 450 ms
ST Interval	-2 ms	80 ms - 120 ms

## ECG Report Conclusion

S.No.	Conclusion
1	Tachycardia detected
2	Normal PR interval
3	Normal QRS duration
4	Good heart rate variability

Name: indresh HR : 144 bpm P/QRS/T : 180/1/63°  
Age: 22 PR : 157 ms RV5/SV1 : 1.799/1.001  
Gender: Male QRS : 69 ms RV5+SV1 : 2.800  
RR : 416 ms QTc : 480 ms Date: 2025-11-24  
QT : 460 ms ST : -2 ms Time: 13:01:33  
QTc : 480 ms 12.5 mm/s 0.5~35Hz AC : 50Hz 10.0 mm/mV

**DECK MOUNT**

Date: 2025-11-24  
Time: 13:01:33



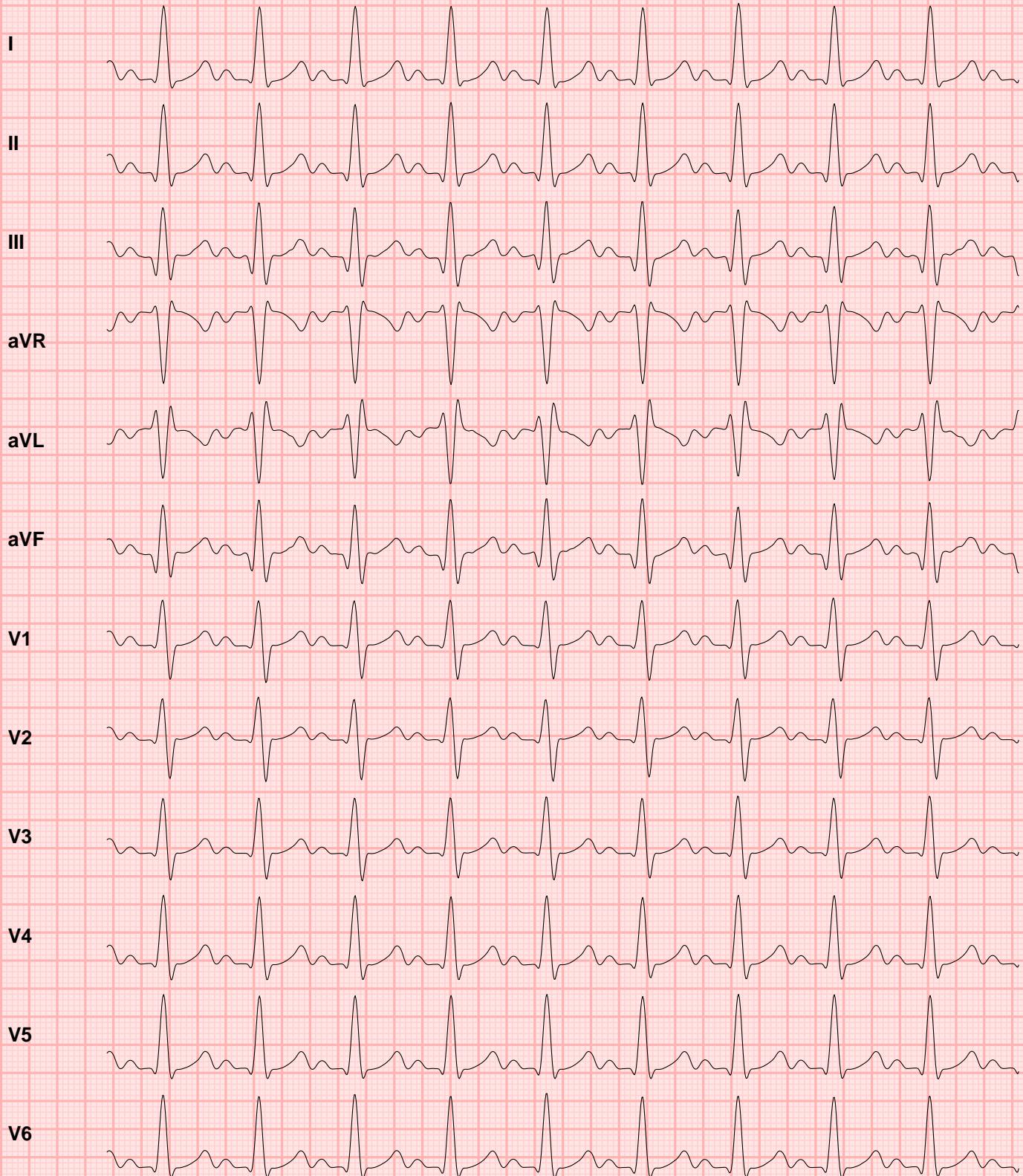

◆ CONCLUSION ◆

- |                         |                                |
|-------------------------|--------------------------------|
| 1. Tachycardia detected | 2. Normal PR interval          |
| 3. Normal QRS duration  | 4. Good heart rate variability |

Doctor Name: rajeev sir  
Doctor Sign: