

Patient Details

| | | | | | |
|-------|------------|-------|----------|---------|------|
| Name: | indresh | Age: | 22 | Gender: | Male |
| Date: | 2025-11-25 | Time: | 09:55:08 | | |

Report Overview

| | |
|---------------------|--------|
| Maximum Heart Rate: | 0 bpm |
| Minimum Heart Rate: | 0 bpm |
| Average Heart Rate: | 70 bpm |

OBSERVATION

| Interval Names | Observed Values | Standard Range |
|----------------|-----------------|-----------------|
| Heart Rate | 70 bpm | 60-100 |
| PR Interval | 155 ms | 120 ms - 200 ms |
| QRS Complex | 62 ms | 70 ms - 120 ms |
| QRS Axis | --° | Normal |
| QT Interval | 279 ms | 300 ms - 450 ms |
| QTC Interval | 299 ms | 300 ms - 450 ms |
| ST Interval | -4 ms | 80 ms - 120 ms |

ECG Report Conclusion

| S.No. | Conclusion |
|-------|---------------------|
| 1 | Normal heart rate |
| 2 | Normal PR interval |
| 3 | Normal QRS duration |
| 4 | Moderate HRV |

Name: indresh HR : 70 bpm P/QRS/T : 17/2/16°
Age: 22 PR : 155 ms RV5/SV1 : 1.780/0.962
Gender: Male QRS : 62 ms RV5+SV1 : 2.741
RR : 857 ms QTCF : 0.049
QT : 279 ms ST : -4 ms
QTc : 299 ms 12.5 mm/s 0.5~35Hz AC : 50Hz 10.0 mm/mV

DECK MOUNT

Date: 2025-11-25

Time: 09:55:08



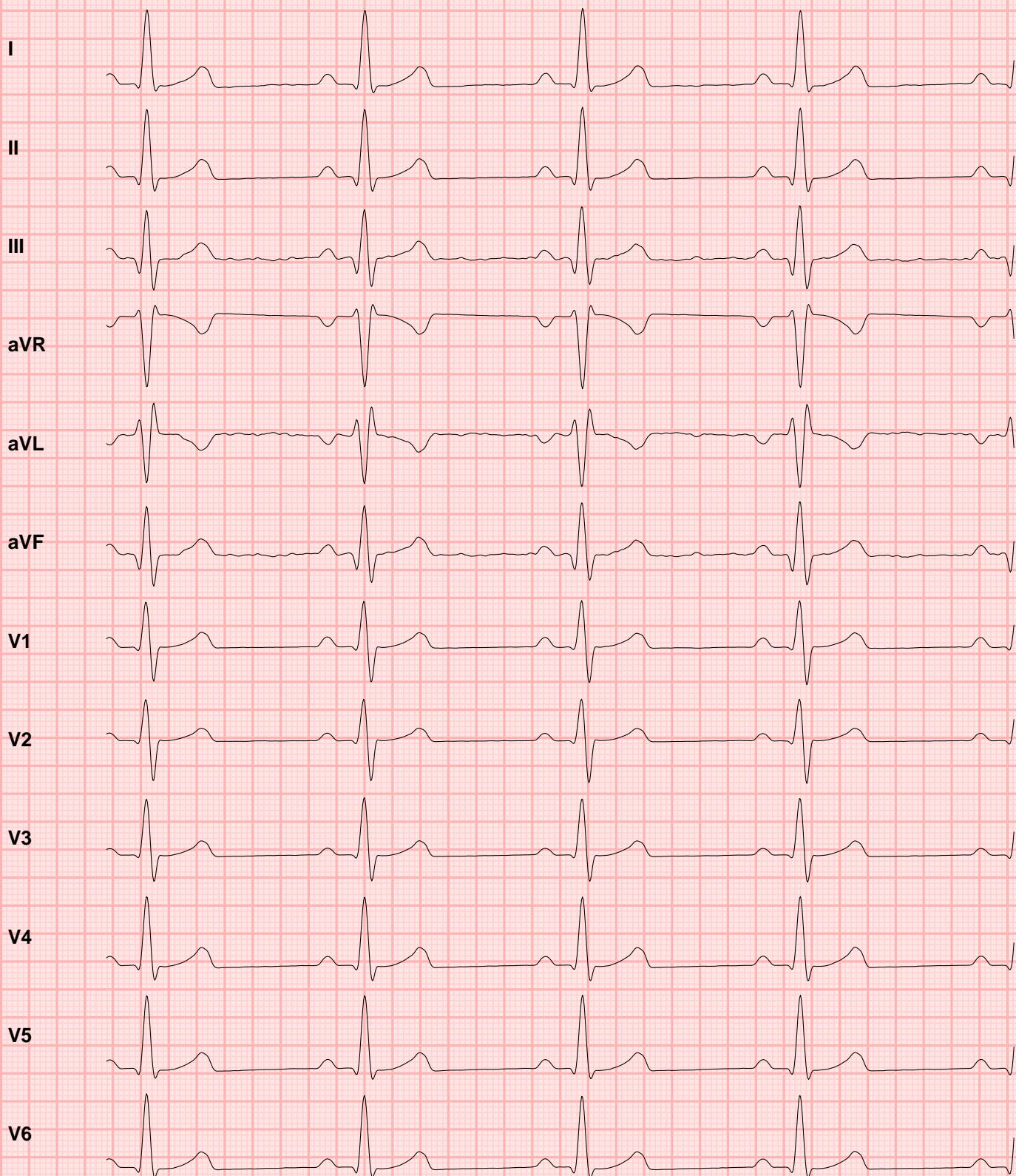

◆ CONCLUSION ◆

- | | |
|------------------------|-----------------------|
| 1. Normal heart rate | 2. Normal PR interval |
| 3. Normal QRS duration | 4. Moderate HRV |

Doctor Name: rajeev sir
Doctor Sign: