

Patient Details

Name:	indresh	Age:	22	Gender:	Male
Date:	2025-11-26	Time:	12:08:39		

Report Overview

Maximum Heart Rate:	0 bpm
Minimum Heart Rate:	0 bpm
Average Heart Rate:	60 bpm

OBSERVATION

Interval Names	Observed Values	Standard Range
Heart Rate	60 bpm	60-100
PR Interval	160 ms	120 ms - 200 ms
QRS Complex	85 ms	70 ms - 120 ms
QRS Axis	--°	Normal
QT Interval	360 ms	300 ms - 450 ms
QTC Interval	380 ms	300 ms - 450 ms
ST Interval	0 ms	80 ms - 120 ms

ECG Report Conclusion

S.No.	Conclusion
1	Normal heart rate
2	Normal PR interval
3	Normal QRS duration
4	Good heart rate variability

Name: indresh HR : 60 bpm P/QRS/T : 186/5/36°
Age: 22 PR : 160 ms RV5/SV1 : 1.752/1.167
Gender: Male QRS : 85 ms RV5+SV1 : 2.919
RR : 1000 ms QT : 360 ms QTCF : 0.049
QTc : 380 ms ST : 0 ms
50.0 mm/s 0.5~35Hz AC : 50Hz 10.0 mm/mV

DECK MOUNT

Date: 2025-11-26

Time: 12:08:39



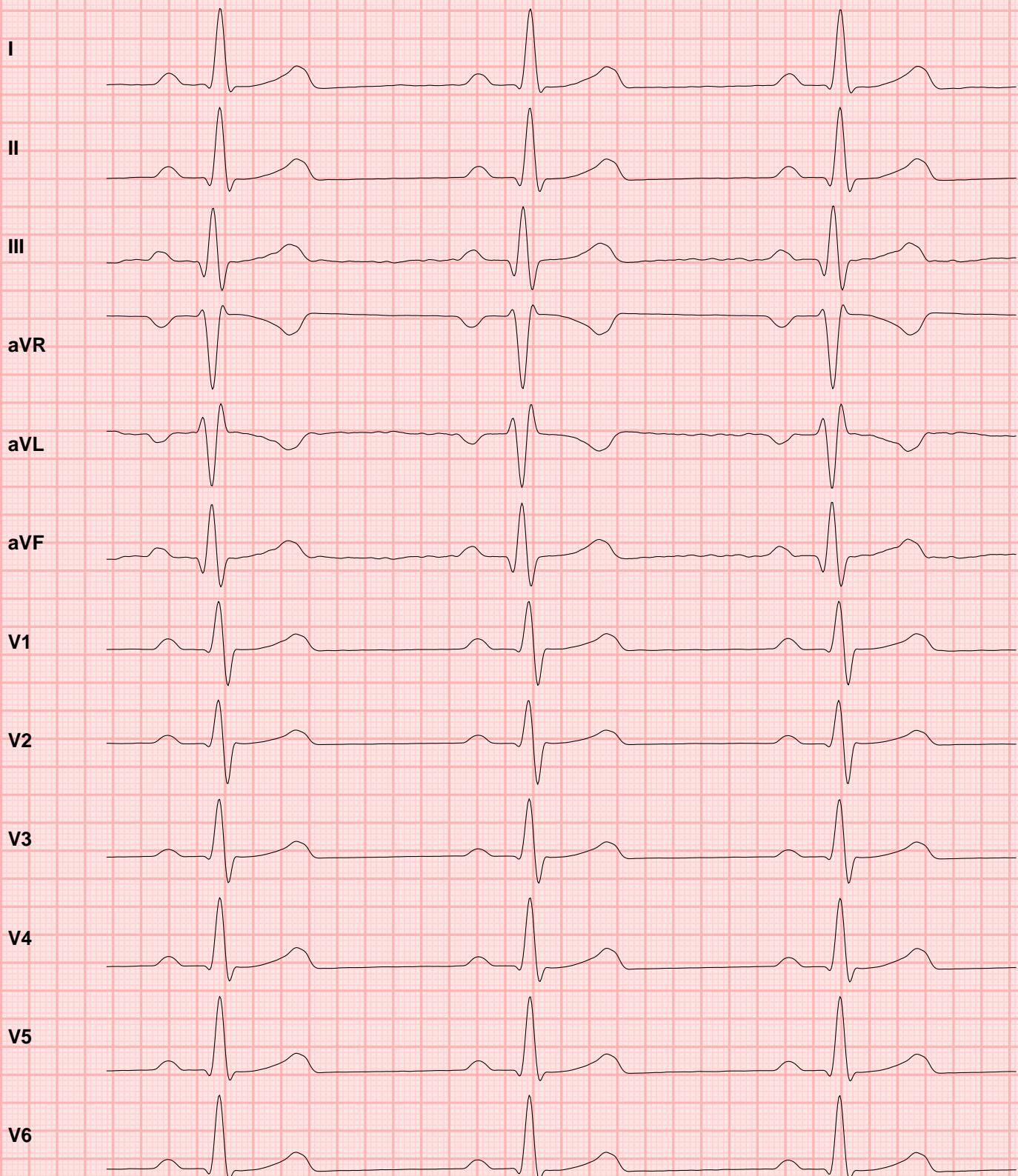

◆ CONCLUSION ◆

- | | |
|------------------------|--------------------------------|
| 1. Normal heart rate | 2. Normal PR interval |
| 3. Normal QRS duration | 4. Good heart rate variability |

Doctor Name: rajeev sir

Doctor Sign: