

**Patient Details**

Name:	HARSH THAKUR	Age:	22	Gender:	Male
Date:	2025-11-28	Time:	09:51:34		

**Report Overview**

Maximum Heart Rate:	0 bpm
Minimum Heart Rate:	0 bpm
Average Heart Rate:	60 bpm

**OBSERVATION**

Interval Names	Observed Values	Standard Range
Heart Rate	60 bpm	60-100
PR Interval	179 ms	120 ms - 200 ms
QRS Complex	63 ms	70 ms - 120 ms
QRS Axis	--°	Normal
QT Interval	351 ms	300 ms - 450 ms
QTC Interval	371 ms	300 ms - 450 ms
ST Interval	-4 ms	80 ms - 120 ms

**ECG Report Conclusion**

S.No.	Conclusion
1	Normal heart rate
2	Normal PR interval
3	Normal QRS duration
4	Good heart rate variability

Name: HARSH THAKUR      HR : 60 bpm      P/QRS/T : 17/3/16°  
Age: 22                    PR : 179 ms      RV5/SV1 : 1.794/0.879  
Gender: Male                QRS : 63 ms      RV5+SV1 : 2.673  
                              RR : 1000 ms      QTcf : 0.049  
                              QT : 351 ms      ST : -4 ms  
                              QTc : 371 ms      25.0 mm/s 0.5~35Hz AC : 50Hz 10.0 mm/mV

**DECK MOUNT**

Date: 2025-11-28  
Time: 09:51:34



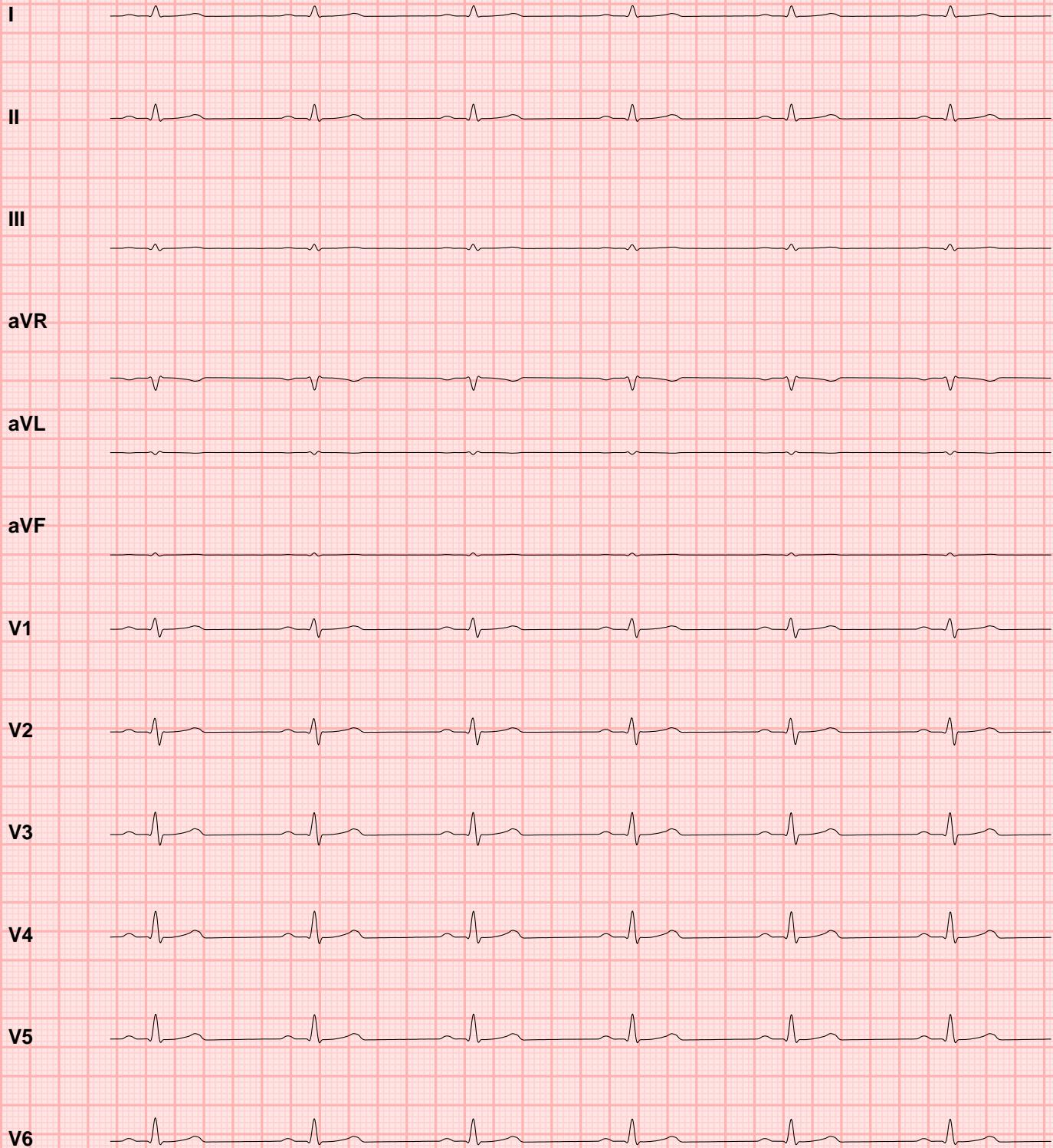

Doctor Name: RAJIV SIR  
Doctor Sign:

◆ CONCLUSION ◆

- |  |   |
|--|---|
| 1. Normal heart rate<br>3. Normal QRS duration | 2. Normal PR interval<br>4. Good heart rate variability |
|--|---|