

**Patient Details**

Name:	HARSH THAKUR	Age:	22	Gender:	Male
Date:	2025-11-28	Time:	09:54:20		

**Report Overview**

Maximum Heart Rate:	0 bpm
Minimum Heart Rate:	0 bpm
Average Heart Rate:	61 bpm

**OBSERVATION**

Interval Names	Observed Values	Standard Range
Heart Rate	61 bpm	60-100
PR Interval	179 ms	120 ms - 200 ms
QRS Complex	61 ms	70 ms - 120 ms
QRS Axis	--°	Normal
QT Interval	315 ms	300 ms - 450 ms
QTC Interval	335 ms	300 ms - 450 ms
ST Interval	-2 ms	80 ms - 120 ms

**ECG Report Conclusion**

S.No.	Conclusion
1	Normal heart rate
2	Normal PR interval
3	Normal QRS duration
4	Good heart rate variability

Name: HARSH THAKUR      HR : 61 bpm      P/QRS/T : 22/1/15°  
Age: 22      PR : 179 ms      RV5/SV1 : 1.780/0.954  
Gender: Male      QRS : 61 ms      RV5+SV1 : 2.734  
      RR : 983 ms      QTCF : 0.049  
      QT : 315 ms      ST : -2 ms  
      QTc : 335 ms      25.0 mm/s 0.5~35Hz AC : 50Hz 10.0 mm/mV

**DECK MOUNT**

Date: 2025-11-28

Time: 09:54:20



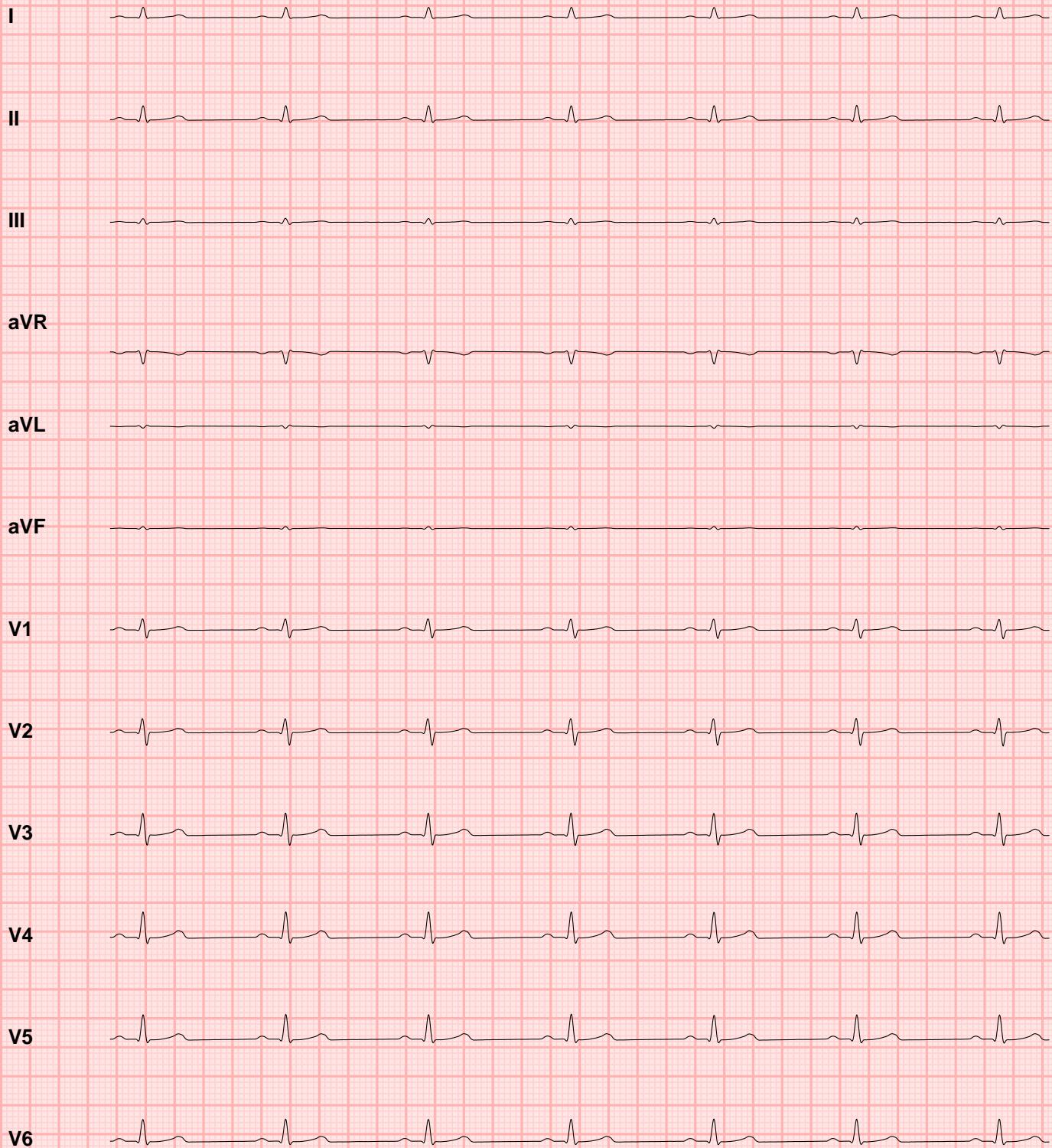

◆ CONCLUSION ◆

- |  |   |
|--|---|
| 1. Normal heart rate<br>3. Normal QRS duration | 2. Normal PR interval<br>4. Good heart rate variability |
|--|---|

Doctor Name: RAJIV SIR  
Doctor Sign: