

Patient Details

Name:	HARSH THAKUR	Age:	22	Gender:	Male
Date:	2025-11-28	Time:	11:19:12		

Report Overview

Maximum Heart Rate:	0 bpm
Minimum Heart Rate:	0 bpm
Average Heart Rate:	101 bpm

OBSERVATION

Interval Names	Observed Values	Standard Range
Heart Rate	101 bpm	60-100
PR Interval	170 ms	120 ms - 200 ms
QRS Complex	61 ms	70 ms - 120 ms
QRS Axis	--°	Normal
QT Interval	499 ms	300 ms - 450 ms
QTC Interval	519 ms	300 ms - 450 ms
ST Interval	-3 ms	80 ms - 120 ms

ECG Report Conclusion

S.No.	Conclusion
1	Tachycardia detected
2	Normal PR interval
3	Normal QRS duration
4	Low HRV

Name: HARSH THAKUR HR : 101 bpm P/QRS/T : 111/2/22°
Age: 22 PR : 170 ms RV5/SV1 : 1.781/0.972
Gender: Male QRS : 61 ms RV5+SV1 : 2.753
 RR : 594 ms QTcF : 0.049
 QT : 499 ms ST : -3 ms
 QTc : 519 ms 25.0 mm/s 0.5~35Hz AC : 50Hz 10.0 mm/mV

DECK MOUNT

Date: 2025-11-28

Time: 11:19:12 1 BOX = 14.173228340

Calc: 1.1

1 box = 15.



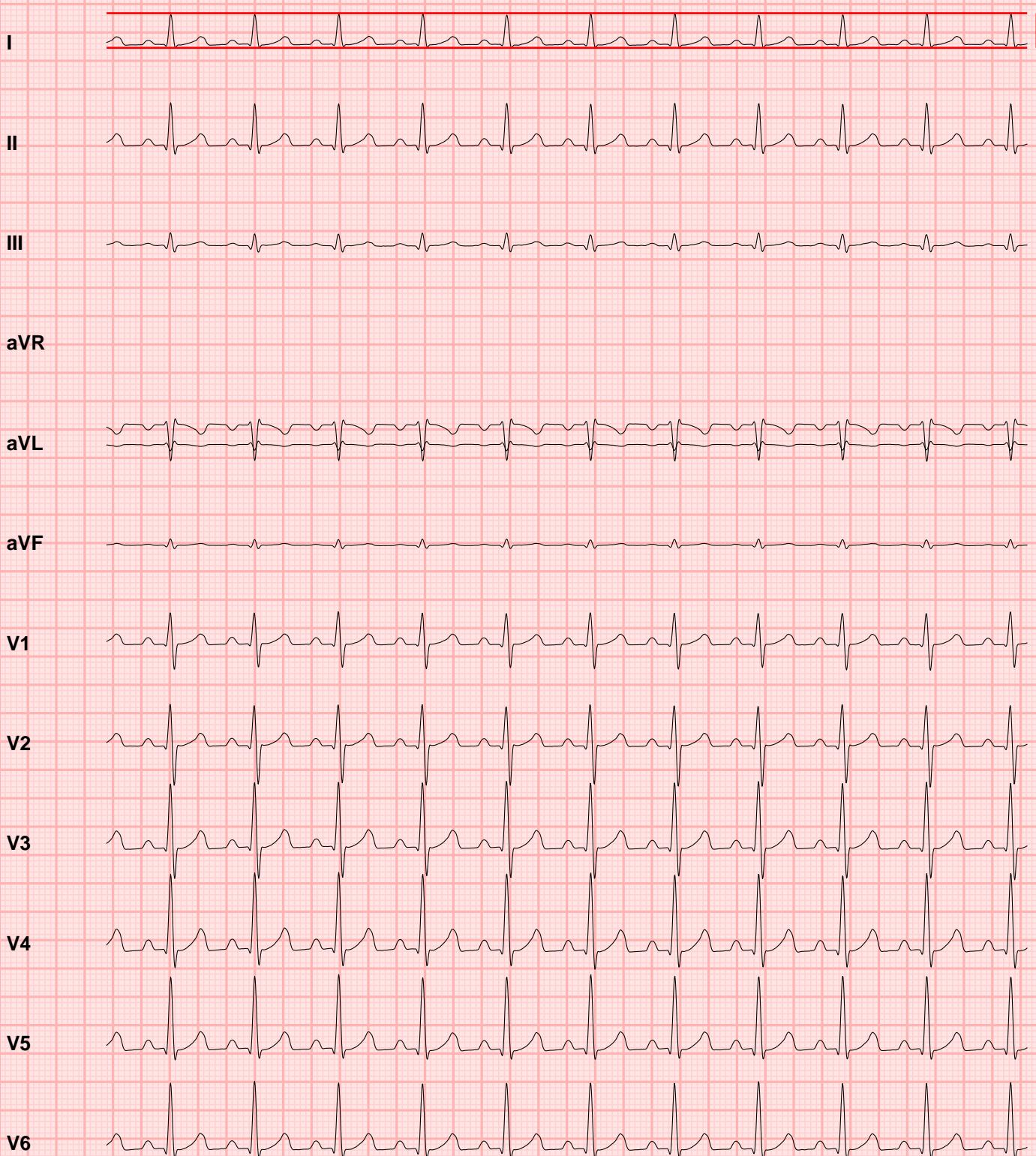

Doctor Name: RAJIV SIR
Doctor Sign:

◆ CONCLUSION ◆

1. Tachycardia detected
2. Normal PR interval
3. Normal QRS duration
4. Low HRV