

Patient Details

Name:	HARSH THAKUR	Age:	22	Gender:	Male
Date:	2025-11-28	Time:	12:59:14		

Report Overview

Maximum Heart Rate:	0 bpm
Minimum Heart Rate:	0 bpm
Average Heart Rate:	196 bpm

OBSERVATION

Interval Names	Observed Values	Standard Range
Heart Rate	196 bpm	60-100
PR Interval	202 ms	120 ms - 200 ms
QRS Complex	74 ms	70 ms - 120 ms
QRS Axis	--°	Normal
QT Interval	388 ms	300 ms - 450 ms
QTC Interval	408 ms	300 ms - 450 ms
ST Interval	-5 ms	80 ms - 120 ms

ECG Report Conclusion

S.No.	Conclusion
1	Bradycardia detected
2	Normal PR interval
3	Normal QRS duration
4	Low HRV

Name: HARSH THAKUR HR : 196 bpm P/QRS/T : 27/1/-°
Age: 22 PR : 202 ms RV5/SV1 : 1.760/0.918
Gender: Male QRS : 74 ms RV5+SV1 : 2.678
 RR : 306 ms QTCF : 0.049
 QT : 388 ms ST : -5 ms
 QTc : 408 ms 25.0 mm/s 0.5~35Hz AC : 50Hz 10.0 mm/mV

DECK MOUNT

Date: 2025-11-28
Time: 12:59:14



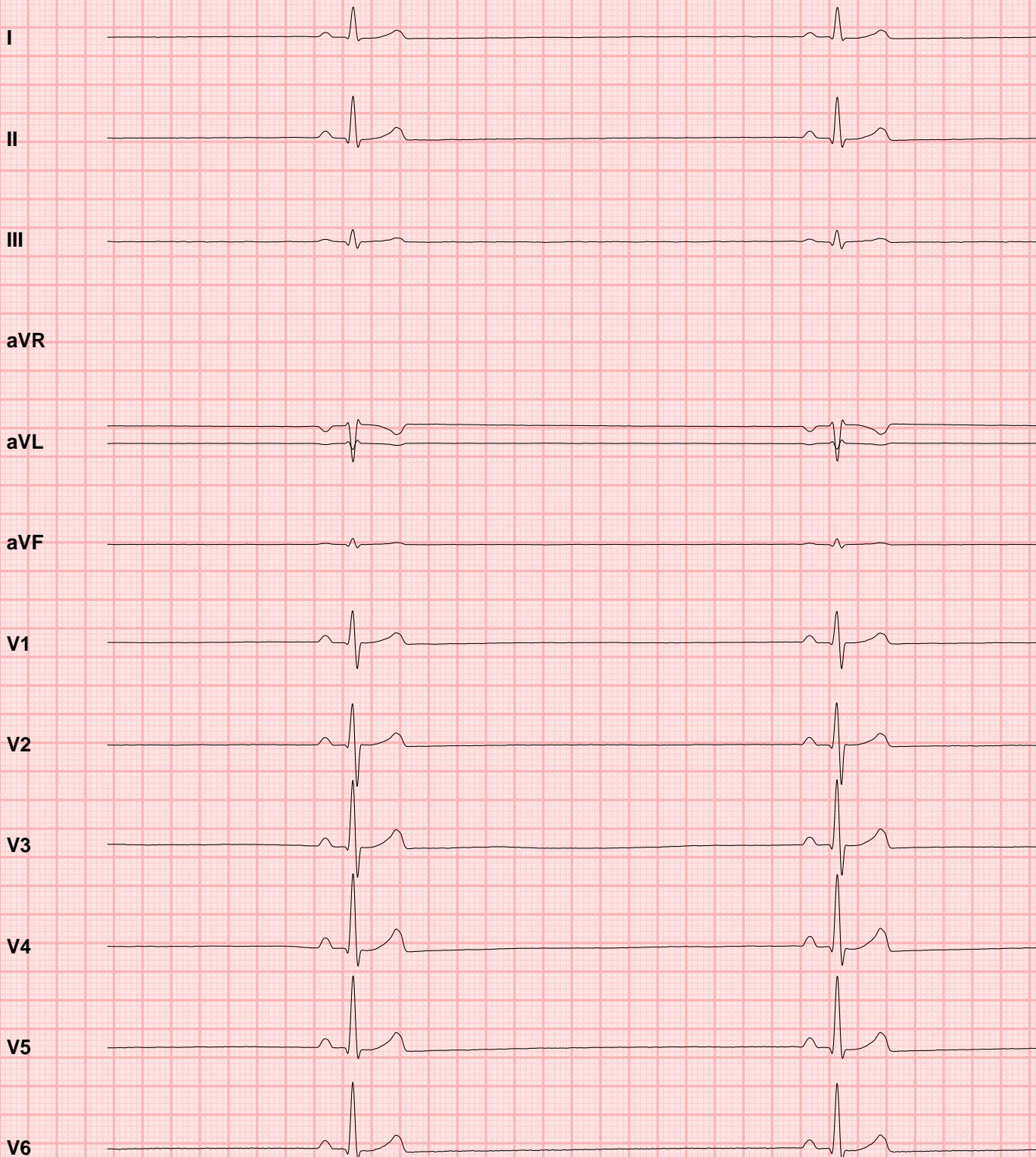

Doctor Name: RAJIV SIR
Doctor Sign:

◆ CONCLUSION ◆

- | | |
|---|-------------------------------------|
| 1. Bradycardia detected
3. Normal QRS duration | 2. Normal PR interval
4. Low HRV |
|---|-------------------------------------|