

Patient Details

|       |               |       |          |         |       |
|-------|---------------|-------|----------|---------|-------|
| Name: | HARSH THAKURR | Age:  | 25       | Gender: | Other |
| Date: | 2025-12-12    | Time: | 17:00:01 |         |       |

Report Overview

|                     |        |
|---------------------|--------|
| Maximum Heart Rate: | 0 bpm  |
| Minimum Heart Rate: | 0 bpm  |
| Average Heart Rate: | 60 bpm |

OBSERVATION

| Interval Names | Observed Values | Standard Range  |
|----------------|-----------------|-----------------|
| Heart Rate     | 60 bpm          | 60-100          |
| PR Interval    | 182 ms          | 120 ms - 200 ms |
| QRS Complex    | 88 ms           | 70 ms - 120 ms  |
| QRS Axis       | --°             | Normal          |
| QT Interval    | 311 ms          | 300 ms - 450 ms |
| QTC Interval   | 331 ms          | 300 ms - 450 ms |
| ST Interval    | -2 ms           | 80 ms - 120 ms  |

ECG Report Conclusion

| S.No. | Conclusion                  |
|-------|-----------------------------|
| 1     | Normal heart rate           |
| 2     | Normal PR interval          |
| 3     | Normal QRS duration         |
| 4     | Good heart rate variability |



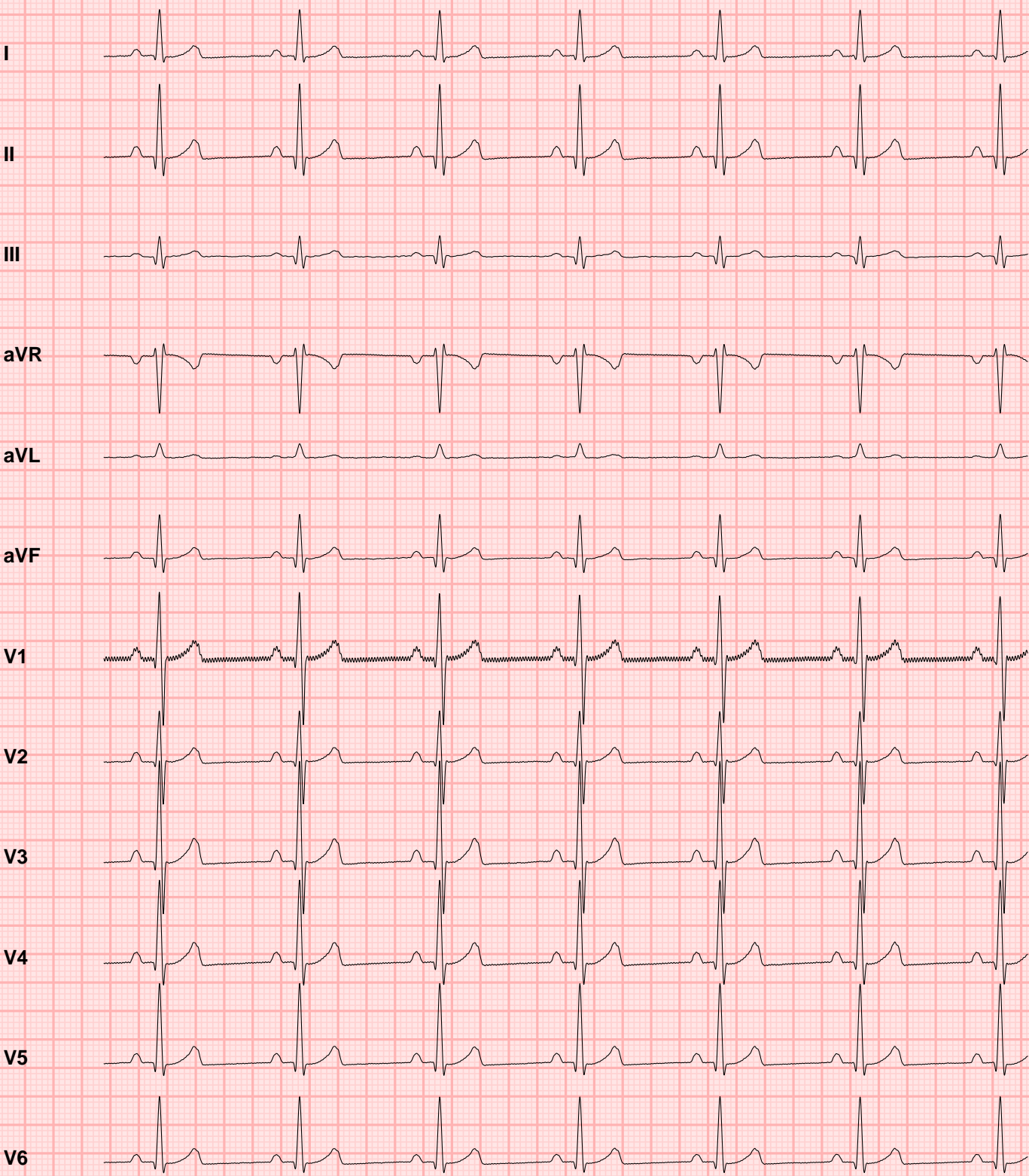

Doctor Name: ptrrrrrrrrrr  
Doctor Sign:

◆ CONCLUSION ◆

1. Normal heart rate

2. Normal PR interval

3. Normal QRS duration

4. Good heart rate variability