



جوستاف روسي انترناشيونال - مصر (EPE) * طلب علاج أول مرة / متردد

إسم المريض رباعياً : فاطمه حسن توفيق عبد الرحمن
المحافظة : القاهرة الحي / المدينة : الجمالية
رقم البطاقة : 27303251401009 رقم التليفون : 01008903536
العمر (تاريخ الميلاد) : 25-03-1973 المهنة : ربه منزل
العنوان : الجمالية
تاريخ تسجيل الإستمارة : 29-09-2026

الإقرار

أقر انا الموقع أدناه انني لا اتمتع باي نظام علاج مثل :-التأمين الصحي-القوات المسلحة-الشرطة-الهيئات-المؤسسات او اي نظام يتعارض مع نظام العلاج علي نفقة الدولة- وسوف اتحمل كافة نفقات العلاج في حالة ثبوت غير ذلك
الإخصائي الاجتماعي :
التوقيع: (-----) المقر بما فيه
التوقيع: (-----)

التشخيص الإكلينيكي : سرطان بالثدي (مبادرة)

نتائج الأبحاث : (مرفق)

التشخيص النهائي : سرطان بالثدي (مبادرة)

خطة العلاج : أبحاث أورام تصوير مقطعي للرقبة والصدر والبطن والحوض
بالصبغة [11128]

التعليق على التشخيص : -----

تقرير اللجنة الثلاثية المتخصصة

الاسم : د/محمد كيلاني
الاسم : د/ندى حسن
الاسم : د/نرمين رمضان
الوظيفة :
الوظيفة :
الوظيفة :
التوقيع :
التوقيع :
التوقيع :
أطلعت اللجنة علي لائحة العلاج الخاصة بالمجالس وتلتزم جهة العلاج بلائحة المجالس الطبية. كما تقرر اللجنة بأن البيانات المدونة فى هذا النموذج صحيحة.
تعتمد صحة البيانات المرفقة
رئيس اللجنة ومدير
المستشفى.

تتعهد المستشفى أن لا يتم تنفيذ القرار إلا بعد مراجعة الملف الطبي للمريض وإعادة مناظرة المريض بالمستشفى قبل الصرف.

أعضاء اللجنة

أ.د. / د. / د. / د. / د. / د. / د. / د. / د. / د.

قرار اللجنة

التشخيص النهائي :
خطة العلاج :
المستشفى :
قسم :
جهة العلاج :
نفقات :
ملاحظات :

ختم
شعار الجمهورية

مدير عام
مديرية الشؤون الصحية

رئيس
المجلس الطبي المتخصص

Name: فاطمه حسن توفيق عبد الرحمن
National ID: 27303251401009



تقرير طبي

السيد

تحية طيبة وبعد,,

بشأن تقرير طبي للمريض

إيماء للطلب المقدم من

رقم طبي:

بقسم:

نتشرف بأن نوضح فيما يلي تقريراً عن حالته

تاريخ وساعة الخروج :
PM 01:17 05-07-2026

تاريخ وساعة الدخول :
-- --:-- yyyy-mm-dd

وبعد الكشف والفحوصات والمتابعة وجد أنه

المریضة تعاني من ورم غير حميد بالثدي و تحتاج الي Contrast-enhanced CT of neck, chest, abdomen and pelvis.

الوقت :

-- --:--

التاريخ :

05-07-2026

الطبيب المعالج :
د/شيماء لاشين



جمهورية مصر العربية
بطاقة تحقيق الشخصية

فاطمة
حسن توفيق عبدالرحمن
١٠ ح الجندي - الدراملي
الجمالية - القاهرة



JB6409630

٢٧٣.٣٢٥١٤.١٠.٠٩



٢٠٢١/١٠ ٢٧٣.٣٢٥١٤.١٠.٠٩
رية منزل

مسلمة
التي

البطاقة سارية حتى ٢٠٢٨/١٠/١٢





Patient Name : الأستاذة / فاطمة حسن توفيق عبدالرحمن	Request No. : 13001475
Patient No. : 27303251401009	Request Date : 18/09/2024
Path No. : 3509/24	Verification Date : 09/10/2024
Sex : Female	Financial Category : نفقة الدولة - اوزام دار السلام
Age : 51 Y	Department : Out Patient
Referring Doc :	Registered by : Mrs.Mayada Hegazy

Pathology Report

Clinical Data: Right breast cancer, Up-Front

Nature Specimen: Right breast conservative surgery, sentinel lymph node biopsy and left breast mammoplasty.

Gross Examination:

Right breast:

1- Right BCS specimen measured 13x10 cm, with no covering skin.

* Tumor extent: An ill defined firm grayish white mass

- Size: 1.3x1.1 cm

* Distance from margins: 1 cm from the least inferior margin.

2- Right SLNs: Fibrofatty tissue piece measured 4x3 cm, entangling 4 lymph nodes up to 1x1 cm.

3- Axillary completion lymph nodes: A fibro fatty tissue piece measured 3x3 cm entangling 4 nodule up to 1x1 cm.

4- Extra inferior margin: A fibro fatty tissue piece measured 4x4x1 cm free of gross induration.

Left breast:

5- Medial excess breast tissue: A fibro fatty tissue piece measured 10x8 cm with skin covering ellipse 9x4 cm free of gross induration.

6- Superolateral excess breast tissue: Multiple fibro fatty tissue pieces measured up to 7x6 cm with skin covering ellipse 6x3 cm free of gross induration.

Microscopic Examination:

* Right breast, BCS and SLNs biopsy:

* Histological Type: Invasive duct carcinoma, with prominent tubular differentiation.

* Grade (differentiation+ nuclear pleomorphism+ mitosis): (2+2+2) Grade II.

* Ductal carcinoma in situ: Focal positivity of intermediate grade (15%).

Verified by :





Patient Name	: الأستاذة / فاطمة حسن توفيق عبدالرحمن	Request No.	: 13001475
Patient No.	: 27303251401009	Request Date	: 18/09/2024
Path No.	: 3509/24	Verification Date	: 09/10/2024
Sex	: Female	Financial Category	: أورام دار السلام - نفقة الدولة
Age	: 51 Y	Department	: Out Patient
Referring Doc	:	Registered by	: Mrs.Mayada Hegazy

Pathology Report

- * Lymph node involvement: - SLNs: Positive (3/4) lymph nodes.
- Axillary completion LNs: (0/4) lymph nodes.
- Total nodal status: Positive in (3/8) lymph nodes.
- * Resection Margins: Free margins, inferior margin positive for DCIS with free extramammary margin.
- * Frozen section results:
- SLNs: Positive (2/4) lymph nodes.
- Suspicious inferior margin for DCIS.
- Free extramammary margin.
- * Left breast:
- Unremarkable breast tissue.
- Unremarkable covering skin.

Diagnosis:

Right breast cancer, BCS, SLNs Biopsy and left breast mastectomy:

- * Right breast:
- Invasive duct carcinoma, with prominent tubular differentiation, grade II, with focal intermediate grade DCIS (15%).
- Free resection margins and free extramammary margin.
- Lymph nodes are metastatic in 3/8 lymph nodes.
- Stage: pT1b, pN1.
- * Left breast:
- Unremarkable breast tissue.
- Unremarkable covering skin.

Signature

Verified by :

Printing Date : 30/01/2025 10:12:50

Page 2 of 3

Printing By : Mrs.Mayada Hegazy



غرفة رقم (4) - الدور الأول - مبنى رقم (987) - كورنيش النيل - مصر القديمة - القاهرة - مصر
Room No. (4) - First Floor-Building No. 987- Nile Corniche - Misr El Qadima - Cairo, Egypt



Patient Name: Fatma Hassan Tawfik Abd El Rahman	Date : 24/06/2024
Exam : ultrasound BREAST (BOTH SIDE)	Age : 51 Year(s)
Medical ID: 1791/2024	Pat. ID: 65021

**DIGITAL BILATERAL SOFT TISSUE MAMMOGRAPHY AND
COMPLEMENTARY ULTRASOUND**

Indication:

Right breast palpable mass

Technique

- Bilateral MLO and CC views
- Bilateral 3D MLO DBT (Digital Breast tomosynthesis)
- Bilateral breast ultrasound

Report:

- Right Breast:
 - predominantly fatty (ACR A)
 - Right UOQ area of focal asymmetry with adjacent spicules and skin dimpling covering an area measures 72 X 51 mm in CC view seen by U/S at 10 o'clock measuring about 2.1 X 1.7 cm seen about 10 mm from the skin and more than 50 mm from the nipple.
 - No pathological axillary LNs.
 - No pathological enlarged infra or supraclavicular lymph nodes.
- left Breast:
 - predominantly fatty (ACR A)
 - No suspicious micro calcifications or architectural distortion detected.
 - Complementary ultrasound no cystic or solid mass lesions.
 - Normal skin thickness, and nipple-areola complex with average caliber of the retro-areolar central ducts.
 - Nonspecific axillary LN.

Opinion:

- Right breast malignant mass (BIRADS 6)
- Normal sonomammography of left breast (BIRADS 1)

Signature Dr. Mohamed Mohsen

24/06/2024 4:44 PM

Patient Name :	الاستاذة / فاطمة حسين توفيق عبدالرحمن	Request No. :	13008464
Patient No. :	27303251401009	Request Date :	15/05/2024
Path No. :	1601/24	Verification Date :	26/05/2024
Sex :	Female	Financial Category :	أورثام دار السلام - نفقة الدولة
Age :	51 Y	Department :	Out Patient
Referring Doc. :		IHC No. :	
		Registered by :	marwa mohamed youss

IMMUNOHISTOCHEMISTRY REPORT

Clinical Data: Right breast mass.

Nature of Specimen: Tru-cut biopsy, collected at 12/5/2024

Technique:

- Sections were prepared from the paraffin block, processed in Bench Mark ULTRA machine (Ventana) stained by rabbit monoclonal antibodies using Ultraview HRP DAB as chromogen and hematoxylin as counter-stain. The sections were treated against: ER clone (1E2), PR clone (SP1), Her2 clone (4B5) and Ki67 clone (30-9).

Results:

- * IPT (Positive control showed appropriate reactivity):
- ER: Strong nuclear reaction in 90% of tumor cells (Allred score 8/8).
- PR: Strong nuclear reaction in 30 % tumor cells (Allred score 6/8).
- Her2: No membrane reaction in tumor cells (score 0).
- Ki67: 5% nuclear reaction of tumor cells.

Conclusion:

Right breast cancer, Tru-cut biopsy:
Invasive tubular carcinoma, Grade I
IPT:

- ER: Positive (score 8/8)
- PR: Positive (score 6/8).
- Her2: Negative (score 0).
- Ki67: Positive in 5% of tumor cells.

Signature

Initialed by

Printing Date : 24/05/2024 13:07:53

Page 1 of 2

Printed By : marwa mohamed youss

Fatima hassan Tawfik

Bilateral Digital soft tissue mammography with high resolution breast sonography revealed:

Clinical summary: Post right CBS, left reduction mammoplasty

Left breast

- Scattered fibroglandular densities. (ACR b)
- Thickened skin and coarsen trabeculae.
- Upper central dense mass is seen with clustered microcalcifications
- Lower central architectural distortion owing toto the prior surgery
- Ultrasound demonstrated hypoechoic ill defined lesion at 12 o'clock zone b measuring 2.5 x 1.4 cm
- Lower central area of parenchymal disruption underneath the operative scar with no solid, cystic lesions or fluid collections.
- Normal nipple/areola complex.
- Few benign looking axillary lymph nodes with preserved oval shape and central echogenic hilum

Right breast

- Scattered fibroglandular densities. (ACR b)
- Lower central architectural distortion with no speculations, masses, asymmetry, or suspicious microcalcifications.
- Ultrasound demonstrated lower central area of parenchymal disruption underneath the operative scar with no solid, cystic lesions or fluid collections.
- Normal skin/nipple/areola complex.
- Non-specific left axillary LNs.

Conclusion:-

Left breast (BIRADS 4c): an ill defined mass for histopathological correlation

Right breast (BIRADS 2) : Post-operative sequelae.

Dr farah elshobaky

Presidential Initiative for Women's Health - Pathology Lab
مبادرة صحة المرأة - مختبر الأمراض

Request No.	13001475
Request Date	18/09/2024
Verification Date	09/10/2024
Financial Category	مختبر - مختبر
Department	Out Patient
Registered by	Mrs. Mayada Hegazy

Pathology Report

* Lymph node involvement - SLNs: Positive (3/4) lymph nodes.
- Axillary completion LNs: (0/4) lymph nodes.
- Total nodal status: Positive in (3/8) lymph nodes.
* Resection Margins: Free margins, inferior margin positive for DCIS with free extralimbar margin.
* Frozen section results:
- SLNs: Positive (2/4) lymph nodes.
- Suspicious anterior margin for DCIS.
- Free extralimbar margin.
* Left breast:
- Unremarkable breast tissue.
- Unremarkable covering skin.

Diagnosis:
Right breast cancer, BCS, SLNs Biopsy and left breast mammoplasty.
* Right breast:
- Invasive duct carcinoma, with prominent tubular differentiation, grade II, with focal intermediate grade DCIS (15%).
- Free resection margins and free extralimbar margin.
- Lymph nodes are metastatic in 3/8 lymph nodes.
* Stage: pT1b, pN1.
* Left breast:
- Unremarkable breast tissue.
- Unremarkable covering skin.

Signature

Verified by :
DR. Menna Nabil

Printing Date : 15/10/2024 09:43:53

Page 2 of 3

Printing By : manya mohamed youssef



Room No. (4) - First Floor - Building No. 987 - Nile Corniche - Helwan - Cairo, Egypt
مختبر الأمراض - طابق الأول - مبنى رقم 987 - نيل كورنيش - هليوان - القاهرة، مصر

جمهورية مصر العربية
وزارة الداخلية
إدارة الأحوال المدنية



فلسطين

حسن توفيق عبدالرحمن

١٠ ح الجدي - الدائري

الجمالية - الدخري

٢٧٣.٣٢٥١٤.١٠.٠٩

٢٧٣.٣٢٥

JB6409630

٢٠٢١/١٠ ٢٧٣.٣٢٥١٤.١٠.٠٩

رعاية منزل

مستعدة

أش

الخطبة ملوية حفر ١٠.٢٨/١٠.٠٩





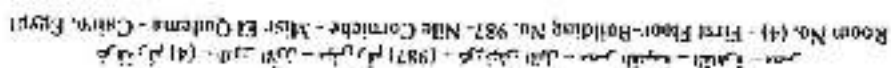

Verified by : DR. Manna Nabil

Request No.	13001475
Request Date	18/09/2024
Verification Date	09/10/2024
Financial Category	المرضى - Patients
Department	Out Patient
Registered by	Mrs. Mayada Hegazy

Presidential Initiative for Women's Health - Pathology Lab
 1000 15th St. N.W. - 10th Floor - Washington, D.C. 20004



Signature Dr. Mohamed Mohsen
24/06/2024 4:44 PM

- Right breast intelligent mass (BIRADS 6)
- Normal sonomammography of left breast (BIRADS 1)

Opinion:

- Left Breast:
 - predominantly fatty (ACR A)
 - No suspicious micro calcifications or architectural distortion detected.
 - Complementary ultrasound no cystic or solid mass lesions.
 - Normal skin thickness, and nipple-areola complex with average caliber of the retro-areolar central ducts.
 - No suspicious axillary LN.
- Right Breast:
 - predominantly fatty (ACR A)
 - Right UOQ area of focal asymmetry with adjacent spicules and skin dimpling covering an area measures 72 X 51 mm in CC view seen by U/S at 10 o'clock measuring about 2.1 X 1.7 cm seen about 10 mm from the skin and more than 50 mm from the nipple.
 - No pathological axillary LNs.
 - No pathological enlarged infra or supraclavicular lymph nodes.

Report:

- Bilateral MLO and CC views
- Bilateral 3D MLO DBT (Digital Breast tomosynthesis)
- Bilateral breast ultrasound

Technique

Right breast palpable mass

Indication:

DIGITAL BILATERAL SOFT TISSUE MAMMOGRAPHY AND COMPLEMENTARY ULTRASOUND

Patient Name: Fatma Hassan Tawfik Abd El Rahman	Exam : ultrasound BREAST (BOTH SIDE)	Pat. ID: 65021
Date : 24/06/2024	Age : 51 Year(s)	Medical ID: 1791/2024

وزارة الصحة والسكان
مركز التصوير الطبي
مركز التصوير الطبي
مركز التصوير الطبي



Ministry Of Health
Specialized Medical Centers
Dar El Saloun Cancer Hospital
Radiology Department

Page 1 of 2

Printed by : Mrs. Maybelle Hargazy

Verified by:

Signature _____

conclusion:
Right breast cancer, Tru-cut biopsy;
Invasive tubular carcinoma, Grade I
IPt:
- ER: Positive (score 8/8)
- PR: Positive (score 6/8)
- Her2: Negative (score 0)
- Ki67: Positive in 5% of tumor cells.

Results:

- IP1 (Positive control) showed appropriate reactivity;
- ER: Strong nuclear reaction in 50% of tumor cells (Allred score 8/8).
- PR: Strong nuclear reaction in 30% tumor cells (Allred score 6/8).
- Her2: No membrane reaction in tumor cells (score 0).
- Ki-67: 5% nuclear reaction of tumor cells

- Sections were prepared from the paraffin block, processed in Bench Mark ULTRA machine (Ventana) stained by rabbit monoclonal antibodies using Ultraview HRP DAB as chromogen and hematoxylin as counter-stain. The sections were treated against: ER clone (1E2), PR clone (SP1), Her2 clone (4B5) and K157 clone (30-9).

Clinical Data: Right breast mass.
Nature of specimen: Tru-cut biopsy, collected at 12/5/2024

IMMUNOISTOCHEMISTRY REPORT

13008464	Request No.	27303251401009	Request Date	15/05/2024	Verification Date	26/05/2024	Financial Category	المرضى - Patients	المرضى في العيادة	Out Patient	IHC No.	Registered by	marwa mohamed yousef
Patient Name : Dr. Hoda Mohamed Elmaghrabi / د. هoda محمد الماغرabi Patient No. : 27303251401009 Path No. : 1601124 Sex : Female Age : 51 Y Referring Doc. :													

Presidential Initiative for Women's Health - Perinatology Lab
 and the National Cancer Institute

30/01/2025 2:59 PM

Signature Dr. Engy Abdallah

- Targeted right breast US revealed normal parenchyma, no collections or masses
- No pathologically enlarged right axillary LNs
- Free supra and infra clavicular regions.
- BIRADS 2

Report:

- Patient with right CBS and bilateral mammopexy, with recent right breast redness for assessment.

Indication:

Targeted ultrasound on right breast

Patient Name: Fatma Hassan Tawfik Abd El Rahman	Medical ID: 1791/2024
Exam : ultrasound BREAST (BOTH SIDES)	Pat ID: 65021
Date : 30/01/2025	Age : 52 Year(s)

وزارة الصحة والسكان
مركز التصوير الطبي
مستشفى اورشليم
القاهرة



Ministry Of Health
Specialized Medical Centers
Dar El Salam Cancer Hospital
Radiology Department



Ministry of Health
Kingdom of Saudi Arabia
Jeddah

Echo report

MR: 1991

Name:
Date: 7/19/2024

EF	69%	55-75%	PWT	0.8	0.8-1.1cm
LVEDD	4.5	3.5-5.8cm	AO.R	2.3	2-3.7cm
LVEDS		2-4cm	LA	3	2-4cm
FS		25-45%	RV		0.7-2.3cm(supine)
SWT	11	0.6-1.1cm	AO.CUSP		1.5-2.6cm

LVDimensions

LV wall thickness

LV diastolic function

SWMA

LA and Aortic root dimensions

Mitral Valve T:LA TR

Aortic valve

Tricuspid valve

Pulmonary valve

Right side and systolic function

Intracardiac masses and effusion

D/Msc cardiology

Abulhasan



Patient Name: Fatma Hassan Tawfik, Abd El Rahman	Date : 30/01/2025
Exam : ultrasound BREAST (BOTH SIDE)	Age : 52 Year(s)
Medical ID: 1791/2024	Pat. ID: 65021

Targeted ultrasound on right breast

Indication:

- Patient with right CBS and bilateral mammopexy, with recent right breast redness for assessment.

Report:

- Targeted right breast US revealed normal parenchyma, no collections or masses
- No pathologically enlarged right axillary LNs
- Free supra and infra clavicular regions.
- BIRADS 2

Signature Dr. Engy Abdallah

30/01/2025 2:59 PM