



جوستاف روسي انترناشيونال - مصر (EPE) * طلب علاج أول مرة / متردد

إسم المريض رباعياً : كريمه جلال محمد نصير
المحافظة : القاهرة
الحى / المدينة : مدينة السلام
رقم البطاقة : 26303010100802 رقم التليفون : 01123769806
العنوان : مساكن الدلتا
العمر (تاريخ الميلاد) : 01-03-1963 المهنة : ربه منزل
تاريخ تسجيل الإستمارة : 03-10-2026

الإقرار

أقر انا الموقع أدناه انني لا اتمتع باي نظام علاج مثل :- التأمين الصحي-القوات المسلحة-الشرطة-الهيئات-المؤسسات او اي نظام يتعارض مع نظام العلاج علي نفقة الدولة- وسوف اتحمل كافة نفقات العلاج في حالة ثبوت غير ذلك
الإحصائي الاجتماعي
التوقيع: (-----)
المقرر بما فيه
التوقيع: (-----)

التشخيص الإكلينيكي : سرطان بالثدي (مبادرة)

نتائج الأبحاث : (مرفق)

التشخيص النهائي : سرطان بالثدي (مبادرة)

خطة العلاج : أبحاث أورام مزيد من الابحاث و الاشعات [7954] قسم العلاج : الاورام

التعليق على التشخيص : -----

تقرير اللجنة الثلاثية المتخصصة

الاسم: د/محمد كيلاني
الاسم: د/ندى حسن
الاسم: د/نرمين رمضان
الوظيفة: -----
الوظيفة: -----
الوظيفة: -----
التوقيع: -----
التوقيع: -----
التوقيع: -----
أطلعت اللجنة علي لائحة العلاج الخاصة بالمجالس وتلتزم جهة العلاج بلائحة المجالس الطبية. كما تقرر اللجنة بان البيانات المدونة فى هذا النموذج صحيحة.
تعتمد صحة البيانات المرفقة
رئيس اللجنة ومدير
المستشفى.

تعهد المستشفى أن لا يتم تنفيذ القرار إلا بعد مراجعة الملف الطبي للمريض وإعادة مناظرة المريض بالمستشفى قبل الصرف.

أعضاء اللجنة

د. / ----- د. / ----- د. / -----

قرار اللجنة

التشخيص النهائي : -----
خطة العلاج : -----
المستشفى : -----
قسم : -----
جهة العلاج : -----
نفقات : -----
ملاحظات : -----

ختم
شعار الجمهورية

مدير عام
مديرية الشؤون الصحية

رئيس
المجلس الطبي المتخصص

--

Name: كريمه جلال محمد نصي National ID: 26303010100802	

--	---

تقرير طبي

السيد
تحية طبية وبعد,,

إيماء للطلب المقدم من	بشأن تقرير طبي للمريض
بقسم:	رقم طبي:

نتشرف بان نوضح فيما يلي تقريرنا عن حالته
--

تاريخ وساعة الدخول : -- --:-- yyyy-mm-dd	تاريخ وساعة الخروج : PM 01:17 05-07-2026
---	---

وبعد الكشف والفحوصات والمتابعة وجد انه
--

المریضة تعاني من ورم غير حميد بالثدى و تحتاج الي Further investigations and imaging

التاريخ : 05-07-2026	الوقت : -- --:--
	الطبيب المعالج : د/شيماء لاشين

٢٠٢٤/٠٥
٢٢٣٠٣٠١٠١٠٠٨٠٢
رَبِّهِ مَنَزَل
أَنْشَى
عِدَالَمَل يَكْرِى عِيَدَهُ سَعِيد
مُسْتَقِيمَةً
مُتَوَجِّهَةً
الْبَيْتَانَةَ سَائِرِيَّةً حَتَّى ٢٠٢٣/٠٥/١٨





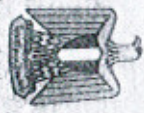

جَمَاهِيرِيَّةُ كُرْدِيَسْتَانِ
بَلَدَاتُهُ عَمَلِيَّةُ الشَّهَادَةِ
كُرْدِيَّة
جَلَالُ مُحَمَّدٍ نَصِير
١٤٠٠ مَسَلَقُ الْاَلْتَا ٢ بُولوك ١٤٠٠
أَوَّلُ السَّلَامِ - الْقَاهِرَة
٢ ٢٢٣٠٣٠١٠١٠٠٨٠٢
K02920621






Presidential Program for Women's Health
Ministry of Health and Population

البرنامج الرئاسي لصحة المرأة
وزارة الصحة والسكان



MDT form

3- Medical number:
Female

83142932
Old Med :

Old Hist :
1787-2023

Sex:

Patient Age : 61 Y

number: 26303010100802



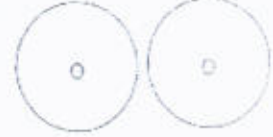

Family history

Family History

Phone

Phone

01123951567

BMI

BMI

26

REASON OF MDT

REASON OF MDT
POST OPERATIVE

marital status

Marital Status

NRS Score

NRS Score

2

GROUP

GROUP

C

Date of MDT

Date of MDT

03/02/2024

Co morbidity

Co Morbidity

Menopausal
status

Menopausal Status
POSTMENOPAUSAL

Initial STAGE

Initial STAGE
Actual

Clinical data

Breast Imaging :

Mets Workup :
FREE

BX
IDC

BX COMMENT:
i

ER
8/8

ER COMMENT:

PR
7/8

PR COMMENT:

Her 2 Neu
0

Her 2 Neu COMMENT:
-VE

SISH

SISH COMMENT:

Ki67
15

T
YP2

N
YP1

M
0

Sonomammography

RT UOQ 1.8 x 3.8 cm

PATIENT HISTORY

pt received 4AC , 4 taxotere last 4/12/2023 with good response
HAD RT BCS IDC GII YPT2 YP N1

MDT OUTCOME & PLAN

MDT OUTCOME & PLAN

FOR PORT, AI 5 YS AND CONSIDER ESTENDED
ZOMETA L 6MNS FOR 3 YS AFTER DENTAL

SIGNATURE

MEDICAL ONCOLOGY

MEDICAL ONCOLOGY

د. محمد القزوي

RADIOLOGY

RADIOLOGY

د. محمد القزوي

SURGERY

SURGERY

PATHOLOGY

PATHOLOGY

Psychiatric

Psychiatric

Nutrition

Nutrition



Patient Name	: الأستاذة / كريمه جلال محمد نصير	Request No.	: 13002673
Patient No.	: 26303010100802	Request Date	: 08/05/2023
Path No.	: 1330/23	Verification Date	: 16/05/2023
Sex	: Female	Financial Category	: اورام دار السلام - مبادره
Age	: 60 Y	Department	: Out Patient
Referreing Doc :		Registered by	: Ali mostafa

Pathology Report

CLINICAL DATA

Right breast mass

NATURE OF SPECIMEN

Tru cut biopsy, collected at 7/5/2023, 10:30 am

GROSS EXAMINATION

Multiple grayish white tissue cores up to 1 cm, totally submitted.

IHC technique: Sections prepared from paraffin block for immune-staining using Bench

Mark ULTRA system for ER, PR, HER2, ER clone (1E2), PR clone (SP1), HER-2 clone (4B5), & Ki67 clone (30-9).

MICROSCOPIC EXAMINATION

- * Histological type: Invasive duct carcinoma
- * Grade (differentiation +nuclear pleomorphism+ mitosis): (1+2+1) Grade I
- * DCIS: focal
- * Angioinvasion: Couldn't be detected in the received biopsy
- * Perineural invasion: No
- * IPT (Positive control showed appropriate reactivity) :
- * ER: Strong positive nuclear reaction in 90% of tumor cells (score 8/8)
- * PR: Strong positive nuclear reaction in 40% of tumor cells (score 7/8)
- * HER2: No membrane reaction in of tumor cells (score 0)
- * Ki 67: 15% nuclear reaction of tumor cells

DIAGNOSIS

Right breast mass, Tru cut biopsy:

Invasive duct carcinoma, Grade I with atypical medullary features.

اذن فتح ملف
دا مريم الف

Verified by :

Dr.Hebatallah Mostafa



Patient Name : الأستاذ / كريمه جلال محمد نصير	Request No. : 13002673
Patient No. : 26303010100802	Request Date : 08/05/2023
Path No. : 1330/23	Verification Date : 16/05/2023
Sex : Female	Financial Category : اورام ناز السلام - مبادره
Age : 60 Y	Department : Out Patient
Referreing Doc :	Registered by : Ali mostafa

Pathology Report

IPT:

- * ER: Positive (score 8/8).
- * PR: Positive (score 7/8).
- * HER2: Negative (score 0).
- * Ki67: Positive in 15% of tumor cells.

Signature

Prof. Dr. Iman Gouda
Dr. Heba Hassan

Verified by :

Dr. Hebatallah Mostafa

Printing Date : 22/05/2023 09:48:01

Page 2 of 2

Printing By : .marwa mohamed youss

Patient Name : الأستاذ / كريمه جلال محمد نصير

Request No. : 13003485

Patient No. : 26303010100802

Request Date : 23/12/2023

Path No. : 4526/23

Verification Date : 08/01/2024

Sex : Female

Financial Category : أورام دار السلام - مبانره

Age : 60 Y

Department : Out Patient

Referring Doc :

Registered by : marwa mohamed youss

Pathology Report

Clinical Data: Right breast cancer, post NACT.

Nature Specimen: Right breast conservative surgery and axillary lymph node dissection.

Gross Examination:

- * Procedure: Right breast conservative surgery specimen measured 14x6 cm with covering skin ellipse measured 12x5 cm.
- * Tumor extent: A greyish white tumor bed site.
- * Size: 4.5x4 cm
- * Distance from margins: 0.5 cm away from deep margin
- * Skin involvement: Unremarkable grossly
- * Lymph nodes number and size: Fibrofatty tissue piece measured 9x8 cm entangling 15 L.Ns up to 1x1 cm.
- * Frozen section: - Free margins.

Microscopic Examination:

- * Histological type: Invasive duct carcinoma
- (Actual tumor size 4.5x4 cm), (Cellularity 40%).
- * Grade (differentiation+ nuclear pleomorphism+ mitosis): Grade II (3+2+1)
- * Angioinvasion: No
- * Ductal carcinoma in situ: 2%
- * Skin involvement: Free skin
- * Resection Margins: Free margins
- * Lymph node involvement: Positive lymph nodes (3/15).
- * Histologic response to therapy: Partial pathologic response

Diagnosis:

Right breast cancer (Post NACT), BCS and ALND:
Invasive duct carcinoma, Grade II.

Verified by :

Dr.Marwa mahmoud

Printing Date : 11/09/2024 08:28:29

Page 1 of 2

Printing By : marwa mohamed youss

CAD

غرفة رقم (4) - الدور الأول - مبنى رقم (987) - كورنيش النيل - مصر القديمة - القاهرة - مصر
Room No. (4) - First Floor-Building No. 987- Nile Corniche - Misr El Qadema - Cairo, Egypt

Patient Name : الأستاذة / كريمة جلال محمد نصير

Patient No. : 26303010100802

Path No. : 4526/23

Sex : Female

Age : 60 Y

Referring Doc :

Request No. : 13003485

Request Date : 23/12/2023

Verification Date : 08/01/2024

Financial Category : مائتة - مائة

Department : Out Patient

Registered by : marwa mohamed youss

Pathology Report

- (Actual tumor size 4.5x4 cm), (Cellularity 40%).
- DCIS (2%).
- Free margins
- Free skin.
- Positive L.Ns (3/15).
- Partial pathologic response.
- Stage: ypT2, ypN1
- RCB: 3.774, RCB class III.

Signature

Dr. Rana Fathy

Dr. Heba Hasan

Verified by :

Dr.Marwa mahmoud

Printing Date : 11/09/2024 08:28:29

Page 2 of 2

Printing By : marwa mohamed youss

Patient ID: 123016592 DOB: 01-Mar-1963 Date: 14-Aug-2023

Patient Lastname: Galal
Patient Firstname: Kareem
MIS Patient ID: 123016592
RIS Patient ID: 334338
Date of Birth: 01/03/1963

Referring Doctor: Dr. Samir
Referring Hospital:
Clinical Comment:

===== REPORT TEXT =====

99mTc MDP Bone Scan Report (14-08-2023)

* Whole Body Anterior and Posterior Planar Views Acquired 2Hrs. Post I.V Injection of 20mCi of 99mTc MDP

- " No definite evidence of active osseous deposits could be seen over the surveyed skeleton.
- " Degenerative changes are noted over the dorso-lumbar vertebrae.
- " Arthritic changes are noted over both shoulder and both knee joints.
- " Both kidneys are visualized with relatively smaller Rt kidney showing mild-moderate tracer stasis, for clinical correlation.
- " No definite evidence of active metastatic osseous deposits could be seen all over the surveyed skeleton.

Much Obligated
Ruwan Mohamed
Dina Thabet
Dr. Nada Fadl, MSc

===== REPORT TEXT ENDE =====

Patient Name: Karima Galal Mohamed Nosair	Date : 03/05/2023
Exam : ultrasound BREAST (BOTH SIDE)	Age : 60 Year(s)
Medical ID: 617	Pat. ID: 33171

Combined bilateral breast mammography and complementary ultrasound

Indication:

Right breast palpable lump.

Technique:

- Bilateral MLO and CC views
- Bilateral breast ultrasound

Report:

- Scattered fibro glandular density (ACR B)
- Right breast shows UOQ spiculated irregular mass lesion, of high density at zone C.
- Complementary ultrasound revealed right breast two adjacent irregular spiculated hypoechoic mass lesions, , seen at 10 o'clock position, 0.7cm from the overlying skin, measuring collectively 1.8 x 3.8 cm, consistent to the palpable lump with subtle skin dimpling.
- Normal skin thickness, and nipple-areola complex of the left breast.
- Nonspecific both axillary LN.
- No pathological enlarged right supraclavicular lymph nodes.

Conclusion:

- Right breast UOQ malignant looking mass lesions (BIRADS 4c) for histopathological correlation.
- Benign findings left breast (BIRADS 2)

Yours truly

Signature Dr. Aya Deabes

03/05/2023 5:57 PM



Patient Name: Karima Galal Mohamed Nosair	Date : 03/05/2023
Exam : ultrasound BREAST (BOTH SIDE)	Age : 60 Year(s)
Medical ID: 617	Pat. ID: 33171

Combined bilateral breast mammography and complementary ultrasound

Indication:

Right breast palpable lump.

Technique

- Bilateral MLO and CC views
- Bilateral breast ultrasound

Report:

- Scattered fibro glandular density (ACR B)
- Right breast shows UOQ spiculated irregular mass lesion, of high density at zone C.
- Complementary ultrasound revealed right breast two adjacent irregular spiculated hypoechoic mass lesions, , seen at 10 o'clock position, 0.7cm from the overlying skin, measuring collectively 1.8 x 3.8 cm, consistent to the palpable lump with subtle skin dimpling.
- Normal skin thickness, and nipple-areola complex of the left breast.
- Nonspecific both axillary LN.
- No pathological enlarged right supraclavicular lymph nodes.

Opinion:

- Right breast UOQ malignant looking mass lesions (BIRADS 4c) for histopathological correlation.
- Benign findings left breast (BIRADS 2)

Yours truly

Signature Dr. Aya Deabes

03/05/2023 5:57 PM



Patient Name: Karima Galal Mohamed Nosair	Date : 22/05/2023
Exam : C.T CHEST WITH CONTRAST	Age : 7 Day(s)
Medical ID:	

**POST CONTRAST MULTI-SLICE CT SCAN OF THE CHEST,
ABDOMEN & PELVIS REVEALED: -**

1. Chest:

- Right breast pathologically enhanced irregular speculated mass lesion measuring 2.8 X 3.3 cm.
- right axillary level I and II pathologically enlarged lymph nodes the largest measures 4.5 x 2.5 cm.
- Prominent right internal mammary lymph nodes measuring 1 X 0.5 cm.
- Prominent subcentimetric bilateral supra-clavicular lymph nodes.
- Bilateral scattered tiny pulmonary nodules some of them are calcified, the largest is noted at superior segment of right lower lung lobe measuring 8 mm.
- No pathological hilar or mediastinal lymph nodes.
- No evidence of pleural effusion, pleural thickening or masses seen.
- Average cardiac size. No pericardial effusion detected.
- Normal CT appearance of the thoracic aorta and the great vessels.

2. Abdomen and pelvis:

- The liver is average in size with segment II hypodense non-enhancing focal lesion measures 8 x 10 mm.
- Patent homogenously enhancing portal vein and its main branches as well as its main tributaries.
- No intra-hepatic or extra-hepatic biliary radicles dilatation.
- Calcular G.B.
- Normal size & parenchymal texture of the spleen with no focal lesions seen.
- No pathological abdominal or pelvic lymph nodes.
- Right ureteric stone measures 12 x 15 mm and density HU with subsequent moderate backpressure changes. Right renal stones are noted.
- Normal appearance of the pancreas, aorta, I.V.C, left kidney and both supra-renals.
- Smooth filling of the urinary bladder with no filling defects or diverticular outpouching.

Patient Name: Karima Galal Mohamed Nosair	Date : 22/05/2023
Exam : C.T CHEST WITH CONTRAST	Age : 7 Day(s)
Medical ID:	

- Normal appearance of the other pelvic organs.
- No abdominal or pelvic masses or collections.

3. The scanned skeleton:

- The scanned skeleton shows no definite worrisome lytic or sclerotic lesions.
- No vertebral structural collapse or extra-osseous soft tissue component.

OPINION:

- ***Bilateral scattered pulmonary nodules likely benign in nature.***
- ***Hepatic focal lesion likely cyst for local US evaluation.***
- ***No osseous metastatic deposits.***
- ***Right ureteric and renal stones with moderate backpressure changes.***

Dr. Wafaa Ali

Dr. ~~Amr Farouk~~ M.D.