



## جوستاف روسي انترناشيونال - مصر (EPE) \* طلب علاج أول مرة / متردد

إسم المريض ربيعاً : صفيه ناصر علي عباس  
المحافظة : القاهرة  
الحى / المدينة : مدينة نصر الاول  
العنوان : الجنايني  
رقم البطاقة : 29802172401102 رقم التليفون : 01115323617  
تاريخ تسجيل الإستمارة : 04-10-2026  
العمر (تاريخ الميلاد) : 17-02-1998 المهنة : ربه منزل

### الإقرار

أقر انا الموقع أدناه انني لا اتمتع باي نظام علاج مثل :- التأمين الصحي-القوات المسلحة-الشرطة-الهيئات-المؤسسات او اي نظام يتعارض مع نظام العلاج علي نفقة الدولة- وسوف اتحمل كافة نفقات العلاج في حالة ثبوت غير ذلك  
الإحصائي الاجتماعي  
التوقيع: (.....)  
المقر بما فيه  
التوقيع: (.....)

التشخيص الإكلينيكي : سرطان بالثدي (مبادرة)

نتائج الأبحاث : (مرفق)

التشخيص النهائي : سرطان بالثدي (مبادرة)

خطة العلاج : علاج مبادرة سرطان الثدي علاج هرموني خط ثاني مثبتات  
الاروماتيز [14161]  
قسم العلاج :  
الاورام

التعليق على التشخيص : .....

### تقرير اللجنة الثلاثية المتخصصة

الاسم : د/محمد كيلاني  
الاسم : د/ندى حسن  
الاسم : د/نرمين رمضان  
الوظيفة : .....  
الوظيفة : .....  
الوظيفة : .....  
التوقيع : .....  
التوقيع : .....  
التوقيع : .....  
أطلعت اللجنة علي لائحة العلاج الخاصة بالمجالس  
وتلتزم جهة العلاج بلائحة المجالس الطبية.  
كما تقرر اللجنة بأن البيانات المدونة في هذا النموذج صحيحة.  
تعتمد صحة البيانات المرفقة  
رئيس اللجنة ومدير  
المستشفى.

تتعهد المستشفى أن لا يتم تنفيذ القرار إلا بعد مراجعة الملف الطبي للمريض وإعادة مناظرة المريض بالمستشفى قبل الصرف.

### أعضاء اللجنة

أ.د. / ..... / د. / ..... / د. / ..... / د. / .....

### قرار اللجنة

التشخيص النهائي : .....  
خطة العلاج : .....  
المستشفى : .....  
قسم : .....  
جهة العلاج : .....  
نفقات : .....  
ملاحظات : .....

ختم  
شعار الجمهورية

مدير عام  
مديرية الشؤون الصحية

رئيس  
المجلس الطبي المتخصص

Name: صفية ناصر علي عباس  
National ID: 29802172401102



## تقرير طبي

السيد

تحية طبية وبعد,,

بشأن تقرير طبي للمريض

إيماء للطلب المقدم من

رقم طبي:

بقسم:

نتشرف بأن نوضح فيما يلي تقريراً عن حالته

تاريخ ومساءة الخروج :  
PM 01:17 05-07-2026

تاريخ ومساءة الدخول :  
-- --:-- yyyy-mm-dd

وبعد الكشف والفحوصات والمتابعة وجد أنه

المریضة تعاني من ورم غير حميد بالثدي و تحتاج الي Second Line Hormonal Treatment Aromatase Inhibitor

الوقت :

-- --:--

التاريخ :

05-07-2026

الطبيب المعالج :  
د/شيماء لاشين



TSN-71V72-111

ریبہ منزل

1

3.

البطاقة سارية حتى ٢٠٣١/٠٦/٢



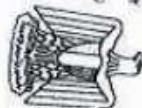

بطاقة ختلي الشامي

صفحة

ناصر علی عباس

اش - للناظر صلاح الدين محمد بن الجليلي

مدينة نصر اول - القاهرة

1994/10



7 8 9 10 11 12 13 14 15 16 17 18 19 20 21 22 23 24 25 26 27 28 29 30 31 32 33 34 35 36 37 38 39 40 41 42 43 44 45 46 47 48 49 50 51 52 53 54 55 56 57 58 59 60 61 62 63 64 65 66 67 68 69 70 71 72 73 74 75 76 77 78 79 80 81 82 83 84 85 86 87 88 89 90 91 92 93 94 95 96 97 98 99 100 101 102 103 104 105 106 107 108 109 110 111 112 113 114 115 116 117 118 119 120 121 122 123 124 125 126 127 128 129 130 131 132 133 134 135 136 137 138 139 140 141 142 143 144 145 146 147 148 149 150 151 152 153 154 155 156 157 158 159 160 161 162 163 164 165 166 167 168 169 170 171 172 173 174 175 176 177 178 179 180 181 182 183 184 185 186 187 188 189 190 191 192 193 194 195 196 197 198 199 200 201 202 203 204 205 206 207 208 209 210 211 212 213 214 215 216 217 218 219 220 221 222 223 224 225 226 227 228 229 230 231 232 233 234 235 236 237 238 239 240 241 242 243 244 245 246 247 248 249 250 251 252 253 254 255 256 257 258 259 260 261 262 263 264 265 266 267 268 269 270 271 272 273 274 275 276 277 278 279 280 281 282 283 284 285 286 287 288 289 290 291 292 293 294 295 296 297 298 299 300 301 302 303 304 305 306 307 308 309 310 311 312 313 314 315 316 317 318 319 320 321 322 323 324 325 326 327 328 329 330 331 332 333 334 335 336 337 338 339 340 341 342 343 344 345 346 347 348 349 350 351 352 353 354 355 356 357 358 359 360 361 362 363 364 365 366 367 368 369 370 371 372 373 374 375 376 377 378 379 380 381 382 383 384 385 386 387 388 389 390 391 392 393 394 395 396 397 398 399 400 401 402 403 404 405 406 407 408 409 410 411 412 413 414 415 416 417 418 419 420 421 422 423 424 425 426 427 428 429 430 431 432 433 434 435 436 437 438 439 440 441 442 443 444 445 446 447 448 449 450 451 452 453 454 455 456 457 458 459 460 461 462 463 464 465 466 467 468 469 470 471 472 473 474 475 476 477 478 479 480 481 482 483 484 485 486 487 488 489 490 491 492 493 494 495 496 497 498 499 500 501 502 503 504 505 506 507 508 509 510 511 512 513 514 515 516 517 518 519 520 521 522 523 524 525 526 527 528 529 530 531 532 533 534 535 536 537 538 539 540 541 542 543 544 545 546 547 548 549 550 551 552 553 554 555 556 557 558 559 560 561 562 563 564 565 566 567 568 569 570 571 572 573 574 575 576 577 578 579 580 581 582 583 584 585 586 587 588 589 590 591 592 593 594 595 596 597 598 599 600 601 602 603 604 605 606 607 608 609 610 611 612 613 614 615 616 617 618 619 620 621 622 623 624 625 626 627 628 629 630 631 632 633 634 635 636 637 638 639 640 641 642 643 644 645 646 647 648 649 650 651 652 653 654 655 656 657 658 659 660 661 662 663 664 665 666 667 668 669 670 671 672 673 674 675 676 677 678 679 680 681 682 683 684 685 686 687 688 689 690 691 692 693 694 695 696 697 698 699 700 701 702 703 704 705 706 707 708 709 710 711 712 713 714 715 716 717 718 719 720 721 722 723 724 725 726 727 728 729 730 731 732 733 734 735 736 737 738 739 740 741 742 743 744 745 746 747 748 749 750 751 752 753 754 755 756 757 758 759 760 761 762 763 764 765 766 767 768 769 770 771 772 773 774 775 776 777 778 779 780 781 782 783 784 785 786 787 788 789 790 791 792 793 794 795 796 797 798 799 800 801 802 803 804 805 806 807 808 809 810 811 812 813 814 815 816 817 818 819 820 821 822 823 824 825 826 827 828 829 830 831 832 833 834 835 836 837 838 839 840 841 842 843 844 845 846 847 848 849 850 851 852 853 854 855 856 857 858 859 860 861 862 863 864 865 866 867 868 869 870 871 872 873 874 875 876 877 878 879 880 881 882 883 884 885 886 887 888 889 890 891 892 893 894 895 896 897 898 899 900 901 902 903 904 905 906 907 908 909 910 911 912 913 914 915 916 917 918 919 920 921 922 923 924 925 926 927 928 929 930 931 932 933 934 935 936 937 938 939 940 941 942 943 944 945 946 947 948 949 950 951 952 953 954 955 956 957 958 959 960 961 962 963 964 965 966 967 968 969 970 971 972 973 974 975 976 977 978 979 980 981 982 983 984 985 986 987 988 989 990 991 992 993 994 995 996 997 998 999 1000 1001 1002 1003 1004 1005 1006 1007 1008 1009 1010 1011 1012 1013 1014 1015 1016 1017 1018 1019 1020 1021 1022 1023 1024 1025 1026 1027 1028 1029 1030 1031 1032 1033 1034 1035 1036 1037 1038 1039 1040 1041 1042 104

KP1545707



مبادرة رئيس الجمهورية  
لدعم صحة المرأة المصرية



04/20/2026

MDT FORM

|                |                        |                 |                |
|----------------|------------------------|-----------------|----------------|
| Name:          | Safya Naser Ali Huseen | MRN:            | 5145           |
| Age:           | 28 Y                   | ID:             | 29802172401102 |
| Menopausal Sta | pre                    | Phone:          | 01044875760    |
| NRS SCORE:     |                        | Marital Status: |                |
| BMI:           |                        | Family History: |                |
| CO Morbidity:  |                        | Reason Of MDT:  |                |

Clinical Data:

BX: IDC  
ER: 8/8 PR: 5/8 HER2: +1 KI67: 20%

R

L

Sonomammography:Mets Workup:History:

28 YEARS OLD FEMAR PT WITH MBC TO BONE+LN ON  
tamoxifen+ZOLADEX+zomata since 9/2024 , IDC ER 8/8 PR 5/8 HER2+1 KI67  
20%  
bone scan 4/2026 : DP (with subjective progression)

Recommendations:

2nd line CDK4/6 inhibitor + femara .

MDT Outcome & Plan

CDK4/6 inhibitor + femara +ZOLADEX

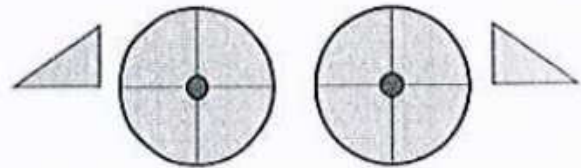

T N M

SIGNATURE

| MEDICAL ONCOLOGY | SURGERY | RADIOLOGY | PATHOLOGY | Nutrition | Psychiatric |
|------------------|---------|-----------|-----------|-----------|-------------|
| د/ ارمين مصطفى   |         |           |           |           |             |

C. ٤٧٤/٢٠



|                                                                                                                                                                                                                                                                                                                                                                                                                                                                                                                                                                                                                                                                                                                                                                                                                                                                                                                                                                                                                                                                                                                                                                                                                                                                                                                                                                                                                                                                                                                                                                                                                                                                                                                                        |                       |                       |
|----------------------------------------------------------------------------------------------------------------------------------------------------------------------------------------------------------------------------------------------------------------------------------------------------------------------------------------------------------------------------------------------------------------------------------------------------------------------------------------------------------------------------------------------------------------------------------------------------------------------------------------------------------------------------------------------------------------------------------------------------------------------------------------------------------------------------------------------------------------------------------------------------------------------------------------------------------------------------------------------------------------------------------------------------------------------------------------------------------------------------------------------------------------------------------------------------------------------------------------------------------------------------------------------------------------------------------------------------------------------------------------------------------------------------------------------------------------------------------------------------------------------------------------------------------------------------------------------------------------------------------------------------------------------------------------------------------------------------------------|-----------------------|-----------------------|
| Name: صفيه ناصر علي عباس                                                                                                                                                                                                                                                                                                                                                                                                                                                                                                                                                                                                                                                                                                                                                                                                                                                                                                                                                                                                                                                                                                                                                                                                                                                                                                                                                                                                                                                                                                                                                                                                                                                                                                               |                       | GUSTAVE ROUSSY        |
| MR. : 5145                                                                                                                                                                                                                                                                                                                                                                                                                                                                                                                                                                                                                                                                                                                                                                                                                                                                                                                                                                                                                                                                                                                                                                                                                                                                                                                                                                                                                                                                                                                                                                                                                                                                                                                             |                       |                       |
| Detailed Medical Report                                                                                                                                                                                                                                                                                                                                                                                                                                                                                                                                                                                                                                                                                                                                                                                                                                                                                                                                                                                                                                                                                                                                                                                                                                                                                                                                                                                                                                                                                                                                                                                                                                                                                                                |                       |                       |
|                                                                                                                                                                                                                                                                                                                                                                                                                                                                                                                                                                                                                                                                                                                                                                                                                                                                                                                                                                                                                                                                                                                                                                                                                                                                                                                                                                                                                                                                                                                                                                                                                                                                                                                                        |                       | السيد                 |
| تحتية طبية وبعد,,                                                                                                                                                                                                                                                                                                                                                                                                                                                                                                                                                                                                                                                                                                                                                                                                                                                                                                                                                                                                                                                                                                                                                                                                                                                                                                                                                                                                                                                                                                                                                                                                                                                                                                                      |                       |                       |
|                                                                                                                                                                                                                                                                                                                                                                                                                                                                                                                                                                                                                                                                                                                                                                                                                                                                                                                                                                                                                                                                                                                                                                                                                                                                                                                                                                                                                                                                                                                                                                                                                                                                                                                                        | بشأن تقرير طبي للمريض | إيماء للطلب المقدم من |
|                                                                                                                                                                                                                                                                                                                                                                                                                                                                                                                                                                                                                                                                                                                                                                                                                                                                                                                                                                                                                                                                                                                                                                                                                                                                                                                                                                                                                                                                                                                                                                                                                                                                                                                                        | رقم طبي:              | بقسم:                 |
| ننشرف بأن نوضح فيما يلي تقريراً عن حالته                                                                                                                                                                                                                                                                                                                                                                                                                                                                                                                                                                                                                                                                                                                                                                                                                                                                                                                                                                                                                                                                                                                                                                                                                                                                                                                                                                                                                                                                                                                                                                                                                                                                                               |                       |                       |
|                                                                                                                                                                                                                                                                                                                                                                                                                                                                                                                                                                                                                                                                                                                                                                                                                                                                                                                                                                                                                                                                                                                                                                                                                                                                                                                                                                                                                                                                                                                                                                                                                                                                                                                                        | تاريخ وساعة الخروج :  | تاريخ وساعة الدخول :  |
| وبعد الكشف والفحوصات والمتابعة وجد انه                                                                                                                                                                                                                                                                                                                                                                                                                                                                                                                                                                                                                                                                                                                                                                                                                                                                                                                                                                                                                                                                                                                                                                                                                                                                                                                                                                                                                                                                                                                                                                                                                                                                                                 |                       |                       |
| <p>The patient is a 28-year-old female with metastatic breast cancer to bone and lymph nodes, diagnosed with invasive ductal carcinoma ER 8/8, PR 5/8, HER2+1, Ki-67 20%. Initial imaging on 24/01/2026 showed a 19 × 17 mm right breast lesion, a 22 × 11 mm right axillary lymph node, and 16 × 8 mm right pulmonary nodules. A bone scan was performed and Zometa 4 mg was initiated with plans for Zoladex 10.8 mg and Femara 1 mg daily, along with calcium supplementation.</p> <p>By 12/04/2026 the patient had been on tamoxifen, Zoladex, and Zometa since 09/2024. Bone scan in 04/2026 demonstrated disease progression. A multidisciplinary team recommended second-line therapy with a CDK4/6 inhibitor plus Femara, and a pain consultation was arranged.</p> <p>On 12/07/2026 the patient was seen for continuation of Femara and Zoladex 10.8 mg, and was started on cycle 2 of Ibrance 125 mg. Laboratory values were within acceptable limits.</p> <p>On 09/08/2026 the patient reported vomiting during the first few days of starting Ibrance. CBC was acceptable; AST was 51 U/L, ALT 61 U/L, and serum calcium was elevated at 10.10 mg/dL. Management included: (1) continuation of cycle 3 of Femara/Ibrance with Zoladex scheduled for October; (2) discontinuation of calcium supplements and repeat serum calcium in one month; (3) continuation of Zometa every 3 months; and (4) CT chest and bone scan follow-up next month.</p> <p>On 31/08/2026 the MDT confirmed the regimen of a CDK4/6 inhibitor plus Femara and Zoladex, with Zometa q 3 months. The patient is on cycle 3 of Ibrance and Femara, with the next visit scheduled for 28/09/2026. The patient has completed 3 cycles of Ibrance.</p> |                       |                       |
| تحريراً في ,                                                                                                                                                                                                                                                                                                                                                                                                                                                                                                                                                                                                                                                                                                                                                                                                                                                                                                                                                                                                                                                                                                                                                                                                                                                                                                                                                                                                                                                                                                                                                                                                                                                                                                                           |                       |                       |
|                                                                                                                                                                                                                                                                                                                                                                                                                                                                                                                                                                                                                                                                                                                                                                                                                                                                                                                                                                                                                                                                                                                                                                                                                                                                                                                                                                                                                                                                                                                                                                                                                                                                                                                                        | التاريخ : 21-09-2026  | الوقت :               |
| شيماء فاروق يحيى لاشين                                                                                                                                                                                                                                                                                                                                                                                                                                                                                                                                                                                                                                                                                                                                                                                                                                                                                                                                                                                                                                                                                                                                                                                                                                                                                                                                                                                                                                                                                                                                                                                                                                                                                                                 |                       | الطبيب المعالج :      |
| يعتمد ,                                                                                                                                                                                                                                                                                                                                                                                                                                                                                                                                                                                                                                                                                                                                                                                                                                                                                                                                                                                                                                                                                                                                                                                                                                                                                                                                                                                                                                                                                                                                                                                                                                                                                                                                |                       |                       |



الوزارة العامة للصحة  
وزارة الصحة والسكان



8 Patient ID  
1 Name

Serial number  
83225209

Old Med

2667-2024

Age 27 Y



Primary history

Medical history

Comorbidity

MR

MR

MR

BM1

GROUP

Initial STAGE

REASON OF MDT

Date of MDT

08/09/2024

### Mets Workup:

pet ct: enlarged hypermetabolic mediastinal, hilar, pt  
axillary subpectoral LN with supra retroclavicular LN  
with few hyper metabolic osseous lesions

|           |      |      |
|-----------|------|------|
| Her 2 Neu | SISH | K157 |
|           |      | 21   |

M  
LNs

6  
axillary LN

Primary history

Medical history

Comorbidity

pet ct: enlarged hypermetabolic mediastinal, hilar, pt  
axillary subpectoral LN with supra retroclavicular LN  
with few hyper metabolic osseous lesions

Pantoxifen for 2 days then start to 41 after E2 LEVEL

For, NEMDT

MEDICAL ONCOLOGY

SURGERY

Pathology

RADIOLOGY

PATHOLOGY

Nutrition

(بص / شيفر)



Presidential Initiative for Women's Health - Pathology Lab  
المبادرة الرئاسية لصحة المرأة - معمل الباثولوجي

|                  |                                 |                    |                                 |
|------------------|---------------------------------|--------------------|---------------------------------|
| Patient Name     | : الأستاذة / صفية ناصر علي عباس | Request No.        | : 13005524                      |
| Patient No.      | : 29802172401102                | Request Date       | : 23/07/2024                    |
| Path No.         | : 2553/24                       | Verification Date  | : 05/08/2024                    |
| Sex              | : Female                        | Financial Category | : ارام دار السلام - نفقة الدولة |
| Age              | : 26 Y                          | Department         | : Out Patient                   |
| Referring Doc. : |                                 | IHC No.            | :                               |
|                  |                                 | Registered by      | : Mrs.Mayada Hegazy             |

### IMMUNOHISTOCHEMISTRY REPORT

Clinical data: Right breast malignant looking mass with pathological lymph node.

Nature of Specimen: Tru-cut biopsy, collected at 22/7/2024, 11:40 am.

#### Technique:

- Sections were prepared from the paraffin block, processed in Bench Mark ULTRA machine (Ventana) and stained by rabbit monoclonal antibodies using ultra view HRP DAB as chromogen and hematoxylin as counter stain. The sections treated against:
- ER clone (1E2), PR clone (SP1), Her2 clone (4B5), & Ki67 clone (30-9).

#### Results:

- IPT (Positive control showed appropriate reactivity):
- ER: Strong nuclear reaction in 90% of tumor cells (score 8/8).
- PR: Moderate nuclear reaction in 12% of tumor cells (score 5/8).
- Her2: Faint incomplete membrane reaction in >10% of tumor cells (score 1+).
- Ki67: 22% nuclear reaction of tumor cells.

#### Conclusion:

Right breast malignant looking mass with pathological lymph node, Tru-cut biopsy: invasive duct carcinoma, Grade II, with focal DCIS and lymphovascular invasion.

#### IPT:

- ER: Positive (score 8/8).
- PR: Positive (score 5/8).
- Her2: score 1+.
- Ki67: Positive in 22% of tumor cells.

Scoring system: "ER, PR"

Verified by :

DR.Menna Nabil

Printing Date : 27/08/2024 12:43:29

Page 1 of 2

Printed By : Mrs.Mayada Hegazy





Patient Name الأستاذة / صفية ناصر علي عباس  
Patient No. 29802172401102  
Path No. 2553/24  
Sex Female  
Age 26 Y  
Referreing Doc.

Request No. 13005524  
Request Date 23/07/2024  
Verification Date 05/08/2024  
Financial Category اورام دار السلام - نفقة الدولة  
Department Out Patient

Registered by Mrs.Mayada Hegazy

### IMMUNOHISTOCHEMISTRY REPORT

ASCO-CAP ER/PR Test Guideline Recommendations: proportion of cells staining (0, no staining; 1,  $\leq 1\%$ ; 2, between 1% and 10%; 3, between 11% and 33%; 4, between 34% and 66% and 5, between 67%-100% of the cells staining). Intensity of positive tumor cells (0, none; 1, weak, 2, intermediate; and 3, strong). Total score from 0 to 8.

\* Scoring system: "Her2"

Reference: ASCO-CAP Her2 Test Guideline Recommendations, 2013. IHC 0: as defined by no staining observed or membrane staining that is incomplete and is faint/barely perceptible and within  $< 10\%$  of the invasive tumor cells. IHC 1+: as defined by incomplete membrane staining that is faint/barely perceptible and within  $< 10\%$  of the invasive tumor cells. IHC 2+: based on circumferential membrane staining that is incomplete and/or weak/moderate and within  $< 10\%$  of the invasive tumor cells or complete and circumferential membrane staining that is intense and within  $< 10\%$  of the invasive tumor cells. IHC 3+: based on circumferential membrane staining that is incomplete, intense  $< 10\%$  of tumor cells.

Comment: Although Her2 is Negative, such cases (Score 1+) are predictive of response to Her2-Ab drug conjugates (ADCs) according to latest 2023 ASCO-CAP guidelines.

Signature

Prof. Dr. Lubna Omar.  
Dr. Menna Nabil.

Verified by :  
DR.Menna Nabil

Printing Date : 27/08/2024 12:43:29

Page 2 of 2

Printed By : Mrs.Mayada Hegazy





|               |                                 |                    |                                  |
|---------------|---------------------------------|--------------------|----------------------------------|
| Patient Name  | : الأستاذة / صفية ناصر على عباس | Request No.        | : 13005524                       |
| Patient No.   | : 29802172401102                | Request Date       | : 23/07/2024                     |
| Path No.      | : 2553/24                       | Verification Date  | : 30/07/2024                     |
| Sex           | : Female                        | Financial Category | : أورام دار السلام - نفقة الدولة |
| Age           | : 26 Y                          | Department         | : Out Patient                    |
| Referring Doc | :                               | Registered by      | : Mrs.Mayada Hegazy              |

### Pathology Report

Clinical data: Right breast malignant looking mass with pathological lymph node.

Nature of Specimen: Tru-cut biopsy, collected at 22/7/2024, 11:40 am.

#### Gross Examination:

- Multiple fragmented grayish white tissue cores up to 0.5 cm, totally submitted.

#### Microscopic Examination:

- \* Histological type: Invasive duct carcinoma.
- \* Grade (differentiation+ nuclear pleomorphism+ mitosis): (3+2+1) Grade II.
- \* Ductal carcinoma in situ: Focally positive.
- \* Perineural invasion: Negative.
- \* Angioinvasion: Positive.

#### Diagnosis:

Right breast malignant looking mass with pathological lymph node, Tru-cut biopsy:  
Invasive duct carcinoma, Grade II, with focal DCIS and lymphovascular invasion.  
For further IHC (ER, PR, Her2, Ki67).

Signature  
Prof. Dr. Lubna Omar.  
Dr. Toka Medhat.

Verified by :  
DR.Menna Nabil

Printing Date : 27/08/2024 12:43:44

Page 1 of 1

Printing By : Mrs.Mayada Hegazy



١٠٤٣ من كورنيليس النيل . قم الخليج . القاهرة

|                                        |                   |
|----------------------------------------|-------------------|
| Patient Name: Safeya Nasser Ali Abbas  | Date : 25/08/2025 |
| Exam : CT CAP+C (CT Chest Abd. Pelvis) | Age : 27 Year(s)  |
| Medical ID: 2667/2024                  | Pat. ID: 77528    |

**FOLLOWUP POST-CONTRAST MULTIPLE SLICE CT SCAN OF THE CHEST, ABDOMEN AND PELVIS REVEAL:**

- Known case of cancer right breast
- Compared to the last study dated 26/02/2025

**I. Chest:**

- **Stationary course of:**
  - Right breast heterogenous parenchyma with overlying skin thickening as well as the small nodule seen at its inferior aspect with no significant changes since last study? nodal? focal lesion.
  - Left axillary lymph nodes largest measuring about 1.6 cm
  - Resolution of the bilateral interstitial and centrilobular thickening.
  - Stationary course of the pleural nodules.
  - Resolution of left breast nodule.
  - Minimal regression of the size of the multiple pathologically enlarged right axillary lymph nodes noted at level I, II and III, largest measuring 18x 11 mm compared to 18 x 14 mm.
  - Regression of the mild enlarged prevascular, pretracheal and precarinal lymph nodes with the largest seen at pretracheal group measuring about 1.8 cm compared to 2.2 cm.
  - No pleural or pericardial effusion.
  - No pulmonary parenchymal consolidation, cavitation or collapse
  - Normal non enhanced CT appearance of the heart and major thoracic vessels.

**II. Abdomen & pelvis:**

- The liver is mildly enlarged in size with homogenous low CT parenchymal attenuation and regular outline. No definite focal lesions or contour irregularities.
- No intra-hepatic or extra-hepatic biliary radicles dilatation.
- Normal size & parenchymal texture of the spleen with no focal lesions seen.
- Patent homogeneously enhancing portal vein and its main branches.
- Normal size, parenchymal thickness & density of both kidneys with no stones or back-pressure changes.
- Normal CT appearance of the pancreas, aorta, I.V.C and both suprarenals.
- Smooth filling of the urinary bladder with no filling defects or diverticular outpouching.
- Normal appearance of the other pelvic organs.
- No abdominal or pelvic masses or collections.

• **Scanned skeleton:**

- D12 lytic focal lesion is still seen.
- Left femoral head sclerotic foci likely bone island.

**OPINION:**

Status follow up showing the above described changes.

Name : Safia Naser Ali Abbas

Date : 04-04-2026 11:30

Branch : Dokki

Medical No. : 342017

Ref.Physician Prof : Goustav Roussey Egypt

Ins.Company : معاهد مستشفيات

## **Tc-99m MDP SKELETAL SCINTIGRAPHY**

- **CLINICAL HISTORY:** 28-year-old female patient with history of right breast cancer with bone metastasis on hormonal treatment complains of bony pain; referred for metastatic survey.
- **Technique:** Anterior and posterior whole-body scans were acquired 2 hours post injection of 20 mCi of the tracer.

## **FINDINGS**

### **Compared to the prior stud dated 20/09/2025,**

- The previously reported lesion at the left greater trochanter is still noted.
- Newly detected osseous lesions are seen at occipital region of skull, anterior end of bilateral lower ribs, mid segment of left 7<sup>th</sup> rib posteriorly as well as costovertebral junction of right 7<sup>th</sup> rib.
- Osteoarthritic changes around big joints.

## **IMPRESSION:**

- Persistent left greater trochanter lesion as well as new osseous lesion identified as above-detailed. Findings are impressive of progressive metastatic bone disease, for radiological correlation and ongoing oncologic follow-up.

**MOHAMED GAMAL HAMED**

*Dr. Alaa Nagy*

*Dr. Alaa Nagy*

Name : SARIA NASER ALI

Date : 24-01-2026 01:16

Branch : Portable

Medical No. : GRI-78528

Ref Physician Prof. CT CAP: C

Ins. Company :

**MULTISCLICE POST CONTRAST C.T. EXAMINATION OF THE CHEST, ABDOMEN AND PELVIS REVEALED:**

Known case of CA breast with

As compared to previous study dated 25/8/2025, the current study revealed

**II. CHEST:**

- Still seen right breast heterogenous parenchyma with overlying skin thickening with no significant changes of the small nodule
- Stationary course of the enlarged right axillary pathological lymph nodes, the largest is still measuring 1.8x1.1cm
- Stationary course of the enlarged mediastinal lymph nodes, the largest is seen at pre-tracheal group measuring 1.8cm
- Still seen left axillary lymph nodes, the largest is measuring 1.6cm
- Stationary course of the pleural and fissural nodules
- No pulmonary masses or cavitary lesions.
- No consolidation or collapse.
- No hilar or mediastinal masses or lymph node enlargement.
- No pleural or pericardial collection.
- Normal CT appearance of the heart and great vessels.

**III. ABDOMEN AND PELVIS:**

- Enlarged liver showing homogenous fatty parenchymal attenuation. No focal lesions
- Both kidneys are normal size, average sized and showing smooth regular cortical outline and preserved parenchymal thickness and function. No stones or back pressure changes.
- Normal C.T appearance of the spleen, pancreas, suprarenal glands, aorta and IVC.
- The urinary bladder shows no evidence of gross masses or diverticulae or stones.
- Normal appearance of the pelvic organs with no pelvic masses or collections.
- No abdominal or pelvic lymphadenopathy.
- No ascites.

**III examined skeleton:**

- Still seen D12 lytic focal lesion
- Left femoral head sclerotic focus likely bone island

**Opinion:**

- Overall stationary course.

DR/NERMEEN RAMADAN.MD

Name : SAFYA NASER ALI

Date : 05-03-2026 02:28

Branch : Portable

Medical No. : GRI-050320269

Ref.Physician Prof :

Ins.Company :

**Bilateral Digital soft tissue mammography with high resolution breast sonography revealed:**

**Clinical summary:** pathologically proven right breast cancer, on hormonal therapy, follow up study.

**Findings:**

**Right breast.**

- Heterogeneously dense breast parenchyma that may obscure small lesions. (ACR c)
- UOQ posterior third speculated irregular high density mass lesion with anteriorly related rather linear densities seen reaching the nipple along with LOQ, posterior third similar masses. Accompanying architectural distortion as well as clusters of suspicious microcalcifications are noted.
- Thickened skin and coarsened trabeculae are noted.
- **Ultrasound** demonstrated outer breast multiple irregular speculated solid mass lesions, largest two are seen at posterior thirds of 10 o'clock, 12 mm deep to the skin measuring 10 x 16 mm and 6 o'clock, 2 mm deep to the skin measuring 16 x 10 mm seen resting on the underline muscle.
- Pathological ducts are seen at the upper quadrant reaching 3 mm with echogenic content reaching the nipple with multiple smaller satellites are seen scattered at the outer breast.
- Thickened skin reaching 4.5 mm and coarsened trabeculae.
- Normal skin/nipple/areola complex.
- Multiple (more than three) level 1 pathological axillary LNs are noted, two are seen matted, multiple pathological nodes are noted at levels 2, 3, and supra-clavicular as well.

**Left breast.**

- Heterogeneously dense breast parenchyma that may obscure small lesions. (ACR c)
- No speculations, masses asymmetry, distortion or suspicious microcalcifications.
- **Ultrasound** demonstrated heterogeneous breast parenchyma with mottled appearance yet no solid or cystic lesions.
- Normal skin/nipple/areola complex.
- Non-specific axillary LNs.

**Conclusion:-**

**Right breast (BIRADS 6):** outer breast multicentric process with multiple pathological axillary and supra-clavicular nodes; progressive disease.

**Left breast (BIRADS 1):** Normal study.

**Recommendation:-**

**For correlation with CESM results.**

Best Regards,  
**DR. Amal Hegazi, M.Sc.**





إسم المريض ثلاثي: .....  
رقم الملف: .....

### تقرير طبي

السيد/

تحية طيبة وبعد،،،

بشأن تقرير طبي للمريض: *Ayad*

إيماء الطالب المقدم من

بقسم: ..... رقم طبي

نتشرف بأن نوضح فيما يلي تقريراً عن حالته :

تاريخ وساعة الدخول ..... تاريخ وساعة الخروج

وبعد الكشف والفحوصات والمتابعة وجد أنه:

*Breast Cancer*

*met.*

*Zaneta 4mg / 3m*

.....

تحريراً في

التاريخ: *٢١ / ٨ / ٢٠٢٢*

الوقت: .....

الطبيب المعالج

*Dr. Maryam*

يُختم ،،،

إسم المريض ثلاثي: .....  
رقم الملف: .....

تقرير طبي

السيد/.....

تحية طيبة وبعد،،،

إيماء للطلب المقدم من ..... بشأن تقرير طبي للمريض:.....

بقسم ..... رقم طبي .....

نتشرف بأن نوضح فيما يلي تقريراً عن حالته :

تاريخ وساعة الدخول ..... تاريخ وساعة الخروج .....

وبعد الكشف والفحوصات والمتابعة وجد أنه:

met breast cancer  
for

Salader 10.8

.....

تحريراً في

التاريخ: / / الوقت: .....

الطبيب المعالج

.....

يؤكد ،،

١٩٩٨/٧  
 KP1545707

٧٩٨٠٧١٧٤٠١١٠٧

الجمهورية الجزائرية الديمقراطية الشعبية  
 وزارة الداخلية  
 مديرية أمن ورقلة - ورقلة

الاسم: علي حسان  
 المسمى: ضابط



٧٠٧٤/٩ ٧٩٨٠٧١٧٤٠١١٠٧

المنطقة: ورقلة

٧٠٧١/٧٧٠٧٧٠

المنطقة: ورقلة




إسم المريض ثلاثي: .....  
رقم الملف: .....

### تقرير طبي

السيد/

تحية طيبة وبعد،،،

بشأن تقرير طبي للمريض: *Ayad*

إيماء الطالب المقدم من

بقسم: ..... رقم طبي

نتشرف بأن نوضح فيما يلي تقريراً عن حالته :

تاريخ وساعة الدخول ..... تاريخ وساعة الخروج

وبعد الكشف والفحوصات والمتابعة وجد أنه:

*Breast Cancer*

*met.*

*Zometax 4mg / 3m*

تحريراً في

التاريخ: *٢١ / ٨ / ٢٠٢٢*

الوقت: .....

الطبيب المعالج

*Dr. Youssef*

يُختم ،،،

إسم المريض ثلاثي: .....  
رقم الملف: .....

تقرير طبي

السيد/.....

تحية طيبة وبعد،،،

إيماء للطلب المقدم من ..... بشأن تقرير طبي للمريض:.....

بقسم ..... رقم طبي .....

نتشرف بأن نوضح فيما يلي تقريراً عن حالته :

تاريخ وساعة الدخول ..... تاريخ وساعة الخروج .....

وبعد الكشف والفحوصات والمتابعة وجد أنه:

met breast cancer  
for

Salader 10.8

.....

تحريراً في

التاريخ: / / الوقت: .....

الطبيب المعالج

.....

يؤكد ،،



إسم المريض ثلاثي: .....  
رقم الملف: .....

### تقرير طبي

السيد/

تحية طيبة وبعد،،،

بشأن تقرير طبي للمريض: *Ayad*

إيماء الطالب المقدم من

بقسم: ..... رقم طبي

نتشرف بأن نوضح فيما يلي تقريراً عن حالته :

تاريخ وساعة الدخول ..... تاريخ وساعة الخروج

وبعد الكشف والفحوصات والمتابعة وجد أنه:

*Breast Cancer*

*met.*

*Zometax 4mg / 3m*

.....

تحريراً في

التاريخ: *٢١ / ٨ / ٢٠٢٢*

الوقت: .....

الطبيب المعالج

*Dr. Youssef*

يُعطى ،،

إسم المريض ثلاثي: .....  
رقم الملف: .....

تقرير طبي

السيد/.....

تحية طيبة وبعد،،،

إيماء للطلب المقدم من ..... بشأن تقرير طبي للمريض:.....

بقسم ..... رقم طبي .....

نتشرف بأن نوضح فيما يلي تقريراً عن حالته :

تاريخ وساعة الدخول ..... تاريخ وساعة الخروج .....

وبعد الكشف والفحوصات والمتابعة وجد أنه:

met breast cancer  
for

Salader 10.8

.....

تحريراً في

التاريخ: / / الوقت: .....

الطبيب المعالج

.....

يؤكد ،،

Patient's Name: Safia Naser Ali Abbas  
Date: 2026-08-31  
Referred by: Prof.Dr. no doctor  
Hospital: Goustave Roussey International Egypt

### OSSEOUS STRUCTURES

- **Small lytic lesion involving the T12 vertebral body**, which remains visualized compared with the prior examination. Its metastatic nature cannot be excluded in this oncologic setting.
- No new suspicious osseous lesion identified.

### IMPRESSION:

1. **Slight interval increase in size of the right axillary lymph node, measuring 25 × 13 mm**, suspicious for persistent nodal metastatic involvement.
2. **New faint right upper-lobe ground-glass opacity**, nonspecific, favoring inflammatory/infectious change; attention on follow-up is advised.
3. **Complete regression of the previously demonstrated pulmonary nodule.**
4. **Fatty hepatomegaly**, without definite focal hepatic metastasis.
5. **Persistent small lytic lesion at T12**; osseous metastatic disease cannot be excluded. Consider correlation with PET/CT or bone scan if clinically indicated.

*Ibrahim*



Name : Safia Naser Ali Abbas

Date : 04-09-2026 03:29

Branch : Dokki

Medical No.: 454265

Ref.Physician Prof : Goustav Roussey Egypt

# Tc<sup>99m</sup>MDP FOLLOW UP SKELETAL SCINTIGRAPHY

## History

28 year-old female patient, with history of metastatic right breast cancer to the bone, referred for follow up.

### Technique

- Anterior and posterior whole body scans were acquired 2 hours post injection of the tracer.

## Findings

Considering the previous bone scan report dated 4/4/2026, the current study revealed regression of the metastatic bone disease evidenced by:

- Near complete disappearance of the previously depicted lesions at occipital region of the skull, anterior end of bilateral lower ribs, mid segment of left 7<sup>th</sup> rib posteriorly and costo-vertebral junction of right 7<sup>th</sup> rib .
- Marked regression in term of size and tracer uptake intensity is also noted at the other lesion involving the greater trochanter of left femur.
- No newly developed lesions could be elicited on the current study.
- Degenerative changes were also noted at different levels of the spine and around big joints.

## OPINION

- Remarkable regression of the previously noted bone lesions as described above with no newly developed ones as described above indicating good response to the given therapy.

**Much Obligated  
Dr. Alaa Nagy, MD  
Nuclear medicine**