

--

Name: نجلاء فتحى عجايبي نجيب National ID: 27406122400245	

---	---

تقرير طبي

السيد
تحية طبية وبعد,,

إيماء للطلب المقدم من	بشأن تقرير طبي للمريض
بقسم:	رقم طبي:

نتشرف بان نوضح فيما يلي تقريرنا عن حالته
--

تاريخ وساعة الدخول : -- --:-- yyyy-mm-dd	تاريخ وساعة الخروج : PM 01:17 05-07-2026
---	---

وبعد الكشف والفحوصات والمتابعة وجد انه
--

المریضة تعاني من ورم غير حميد بالثدى و تحتاج الي Bilateral mammogram and breast ultrasound
--

التاريخ : 05-07-2026	الوقت : -- --:--
	الطبيب المعالج : د/شيماء لاشين



1. Patient ID

2. Referral

3. Referral Date

4. Referral

MDT Form

5. Medication

6. Referral

7. Referral

8. Referral

9. Referral

10. Referral

11. Referral



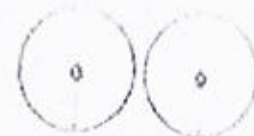

12. Referral

13. Referral

14. Referral

15. Referral

16. Referral

17. Referral

18. Referral

19. Referral

20. Referral

21. Referral

22. Referral

23. Referral

24. Referral

25. Referral

26. Referral

27. Referral

28. Referral

Breast Imaging:
2 clips are inserted

Clinical data

Meta Workup:
CICAP -> TRUE 6/2022

29. Referral

30. Referral

31. Referral

32. Referral

33. Referral

34. Referral

35. Referral

36. Referral

37. Referral

38. Referral

39. Referral

40. Referral

Sonography

7/2022 -> UOQ MASS (B1RA055) ALONG WITH IPSILATERAL AXILLARY LYMPHadenopathy
RETRO-AREOLAR SMALL SUSPICIOUS NODULE. 2 CLIPS INSERTED
LEFT BREAST -> FIBROADENOSIS

PATIENT HISTORY

PT RECEIVED NACT: 4 AC+12 WKS TAXOL (LAST ONE ON 21/2/2023)
post NACT, RT WLE & SLNB:

CPR

free margins

free I H O/S

YPTD, YPND

complete pathological response

MDT OUTCOME & PLAN

FOR PORT

E2 THEN ET ACCORDINGLY (PREMENOPAUSAL TAM 2 YEARS THEN SHIFT / PM AT 5 YEARS)

SIGNATURE

MEDICAL ONCOLOGY

SURGERY

Psychiatric

RADIOLOGY

PATHOLOGY

Nutrition

Patient Name : الأستاذة / نجلاء فتحي عيسى نجيب
Patient No. : 27406122400245
Path No. : 917/2023
Sex : Female
Age : 48 Y
Referring Doc :
Request No. : 13001698
Request Date : 21/03/2023
Verification Date : 08/04/2023
Financial Category : فئة المرضى - Out Patient
Department : Out Patient
Registered by : marwa mohamed youss

Pathology Report

Clinical Data :

Right breast cancer post NACT .

Nature of the specimen :

Right wide local excision and SLNB specimens collected at 21/3/23.

Gross Examination:

- Right wide local excision specimen measured 9x8x3.5cm with covering skin ellipse measured 8.2x7.3 cm.
- Tumor extent : An ill defined rubbery greyish white tumor bed site (wired)
- Size 8x4x2.5cm
- Distance from margins: 0.5 cm away from superior and inferior margins (least margins)
- SLNB specimen: Fibrofatty tissue piece measured 3.5x3.5 cm entangling 5 LNs up to 1 cm.
- Frozen section.
- Free margins
- Free SLNs(0/5)

Microscopic examination:

- Total tumor regression in a previously diagnosed carcinoma
- Lymph node involvement: Free (0/5)
- Resection Margins: Free resected margins
- Histologic response to therapy: Pathologic complete response

Diagnosis:

- Right Breast cancer , post NACT ,wide local excision and SLNB specimens :
- Total tumor regression in a previously diagnosed invasive carcinoma
 - Free resected margins
 - Free lymph nodes: (0/5)

Verified by :
dr.esraa magdy

Printing Date : 01/05/2023 10:18:02

Page 1 of 2

Printing By : marwa mohamed youss

.....



Presidential Initiative for Women's Health - Pathology Lab
المبادرة الرئاسية لصحة المرأة - معمل الباثولوجي

Patient Name	: الأستاذة / نجلاء فتحي محمد علي لبيب	Request No.	: 13001698
Patient No.	: 27408122400245	Request Date	: 21/03/2023
Path No.	: 917/2023	Verification Date	: 08/04/2023
Sex	: Female	Financial Category	: تأمين دار السلام - فئة الدولة
Age	: 48 Y	Department	: Out Patient
Referring Doc :		Registered by	: marwa mohamed youss

Pathology Report

-Pathologic complete response
-Stage : ypT0 , ypN0

Prof.Gamal Abdelatty
Dr.Menna Nabil

Verified by
dr.esraa magdy

Printing Date : 01/05/2023 10:18:01

Page 2 of 2

Printing By : marwa mohamed youss

الطبعة الأولى : ٢٠٢٣ - ٢٠٢٢
الطبعة الثانية : ٢٠٢٣ - ٢٠٢٢
الطبعة الثالثة : ٢٠٢٣ - ٢٠٢٢
الطبعة الرابعة : ٢٠٢٣ - ٢٠٢٢
الطبعة الخامسة : ٢٠٢٣ - ٢٠٢٢
الطبعة السادسة : ٢٠٢٣ - ٢٠٢٢
الطبعة السابعة : ٢٠٢٣ - ٢٠٢٢
الطبعة الثامنة : ٢٠٢٣ - ٢٠٢٢
الطبعة التاسعة : ٢٠٢٣ - ٢٠٢٢
الطبعة العاشرة : ٢٠٢٣ - ٢٠٢٢

Patient Name: Nagiaa Fat'hy Agaybi Naguib	Date : 15/08/2022
Exam : C.T ABDOMEN & PELVIS	Age : 48 Year(s)
Medical ID:	Pat. ID: 15787

**POST CONTRAST MULTI-SLICE CT SCAN OF THE CHEST,
ABDOMEN & PELVIS REVEALED: -**

1. Chest:

- Right breast 12 o'clock irregular speculated mass lesion measuring 3.3 X 2.3 cm.
- Right axillary level I and II enlarged lymph nodes the largest measures 2.2 X 1.3 cm.
- No sizable pulmonary nodules.
- No pathological hilar or mediastinal lymph nodes.
- No evidence of pleural effusion, pleural thickening or masses seen.
- Average cardiac size. No pericardial effusion detected.
- Normal CT appearance of the thoracic aorta and the great vessels.

2. Abdomen and pelvis:

- The liver is average in size with homogenous CT texture. No definite focal lesions or contour irregularities.
- Patent homogeneously enhancing portal vein and its main branches as well as its main tributaries.
- No Intra-hepatic or extra-hepatic biliary radicles dilatation.
- Normal size & parenchymal texture of the spleen with no focal lesions seen.
- No pathological abdominal or pelvic lymph nodes.
- Normal size, parenchymal thickness & density of both kidneys with no stones or back-pressure changes.
- Normal appearance of the pancreas, aorta, I.V.C and both supra-renals.
- Smooth filling of the urinary bladder with no filling defects or diverticular outpouching.
- Normal appearance of the other pelvic organs.
- No abdominal or pelvic masses or collections.

3. The scanned skeleton:

- D3 tiny subcentimetric lytic lesions measuring 2-3 mm each likely insignificant.



Patient Name: Naglaa Fat'hy Agaybi Naguib	Date : 15/08/2022
Exam : C.T ABDOMEN & PELVIS	Age : 48 Year(s)
Medical ID:	Pat. ID: 15787

- No vertebral structural collapse or extra-osseous soft tissue component.

OPINION:

- *Right breast malignant looking mass lesion with pathological ipsilateral axillary lymph nodes as described.*
- *No definite pulmonary or hepatic metastatic deposits.*

Dr. Mohammed Mohsen, MSc.

Dr. Amr Farouk M.D.