

--

Name: زينب عباس هلال السيد National ID: 25509090103941	

---	---

تقرير طبي

السيد
تحية طبية وبعد,,

إيماء للطلب المقدم من	بشأن تقرير طبي للمريض
بقسم:	رقم طبي:

نتشرف بأن نوضح فيما يلي تقريراً عن حالته
--

تاريخ وساعة الدخول : -- --:-- yyyy-mm-dd	تاريخ وساعة الخروج : PM 01:17 05-07-2026
---	---

وبعد الكشف والفحوصات والمتابعة وجد أنه
--

المریضة تعاني من ورم غير حميد بالثدي و تحتاج الي Bilateral mammogram and breast ultrasound
--

التاريخ : 05-07-2026	الوقت : -- --:--
	الطبيب المعالج : د/شيماء لاشين

Patient Name	: الأستاذة / زينب عباس هلال السيد	Request No.	: 13009140
Patient No.	: 25509090103941	Request Date	: 06/12/2023
Path No.	: SR-1553/23	Verification Date	: 19/12/2023
Sex	: Female	Financial Category	: أورام دار السلام - نفقة الدولة
Age	: 68 Y	Department	: Out Patient
Referreing Doc :		Registered by	: .marwa mohamed youss

Pathology Report

- * HER2: Negative (score 0).
- * Ki67: Positive in 5% of tumor cells.

Signature
Dr.Rana Fathy
Dr.Heba Hassan

Verified by :
Dr.Heba Hasan

Printing Date : 19/12/2023 11:43:12

Page 2 of 2

Printing By : .marwa mohamed youss

CAP
ACCREDITED

غرفة رقم (4) - الدور الأول - مبنى رقم (987) - كورنيش النيل - مصر القديمة - القاهرة - مصر
Room No. (4) - First Floor-Building No. 987- Nile Corniche - Misr El Qadema - Cairo, Egypt



MDT form

A-Patient ID:

1- Name : زينة محمد بن علي العبد

Sex:

3- Medical number:

Female

83176064

Old Med :

DATE:

4556-2023

2-ID number: 25509090103941

Patient Age : 68 Y



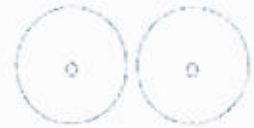

Family history

Family history

Phone

Phone

01008521511

BMI

Wt

REASON OF MDT

REASON OF MDT

Marital status

Marital status

NRS Score

NRS Score

GROUP

GROUP

Date of MDT

Date of MDT

dd/mm/yyyy

Comorbidity

Comorbidity

Menopausal status

Menopausal status

Initial STAGE

Initial STAGE

Initial STAGE

Clinical data

Breast Imaging :

operated outside out hospital

RT wide local excision mammography : revealed no residual lesions

Mets Workup :

CAP : FREE

still : capped wound

BX

ER

8/8

PR

8/8

Her 2 Neu

0

SISH

Ki67

5

EXCISION

Ductal carcinoma
in situ with micro
invasion

EXCISION

EXCISION

EXCISION

EXCISION

T

11C

N

0

M

Sonomammography

PATIENT HISTORY

RT BREAST MASS :DCIS +MICROINVASION operated outside out hospital WLE WITH
FLUSHED SURGICAL MARGIN

RT WIDER excision+SLNB:high grade DCIS

free LN 0/6 , margin

MDT OUTCOME & PLAN

MDT OUTCOME & PLAN

FOR PORT, 1AM FOR 5 YEARS

SIGNATURE

MEDICAL ONCOLOGY

SIGNATURE

RADIOLOGY

SIGNATURE

SURGERY

SIGNATURE

PATHOLOGY

SIGNATURE

Psychiatric

SIGNATURE

Nutrition

SIGNATURE

Patient Name: Zainab Abbas Helal Al Sayed	Date : 05/12/2023
Exam : MAMMOGRAPHY BOTH	Age : 40 Year(s)
Medical ID: 4556/2023	Pat. ID: 44701

**BILATERAL BREAST MAMMOGRAPHY AND HIGH
RESOLUTION ULTRASOUND**

Indication:

Post right breast WLE that proven post-operative to be IDC

Report:

- Scattered fibro glandular density (ACR B)

Right breast:

- Operative bed parenchymal distortion, air and scarring with no sizable mass
- No suspicious microcalcifications
- No sizable collection
- Mild edema pattern in the form of increased trabeculations.
- Reactive levels I & II axillary lymph-nodes showing preserved fatty hila and mild diffuse cortical thickening mostly due to post-operative inflammation.

Left Breast:

- No suspicious micro calcifications or architectural distortion detected.
- No spiculated mass
- Normal retro-areola ducts
- Normal skin thickness, and nipple-areola complex
- Nonspecific axillary LN.

Opinion:

- Post operative status of right breast showing no gross residual mass and axillary reactive lymph-nodes (BIRADS 6)
- Normal study of the left breast (BIRADS 1)

Best regards,

Dr. Amira H Radwan MD,
Breast Imaging consultant,
NCL Cairo University
05/12/2023 2:56 PM

[Signature]

WLE
Rue

Patient Name: Zuhair Abbas Hefal Al Gayen	Date: 19/12/2023
Exam: C. (CH55)	Age: 65 Year(s)
Medical ID: 45586023	

**NON-CONTRAST MULTI-SLICE CT SCAN OF THE CHEST,
ABDOMEN, AND PELVIS: -**

***** Reported history of right breast mass.***

Findings:

I Chest:

- No sizable pulmonary nodules, masses, areas of consolidation or cavitary lesions.
- Left upper lobe faint parenchymal veiling.
- No pathologically enlarged mediastinal lymph nodes.
- Enlarged right axillary lymph nodes, the largest at level I measures about 1.9 x 1.2 cm in axial diameters.
- No evidence of pleural effusion, pleural thickening or masses seen.
- Borderline cardiac size. No pericardial effusion detected.

II Abdomen & pelvis:

- The liver is enlarged showing homogenous parenchymal attenuation. No definite focal lesions on non contrast basis.
- No intra-hepatic or extra-hepatic biliary radicles dilatation.
- Normal non contrast CT appearance of the spleen, pancreas, kidneys, both suprarenals glands.
- Averagely filled brinary bladder showing no sizable diverticular outpouching.
- Small subcentimetric bilateral external iliac lymph nodes.
- No ascites.

III THE EXAMINED SKELETON:

- No evidence of sclerotic or lytic osseous lesions. Advanced spondylodgenerative changes.

Opinion:

- No definite pulmonary, hepatic or osseous deposits on non contrast basis.

Dr. Ali Elsisy, MSc
Dr. Amir Farouk, M.D.