جوستاف روسي انترناشيونال - مصر (EPE) *

طلب علاج أول مرة / متردد

إسم المريض رباعياً : لنده بخيت ميخائيل ميخائيل
المحافظة : القاهره **الحي / المدينة :** حلوان **العنوان :** حلوان
رقم البطاقة : 24807122600329 **رقم التليفون :** 01222516642 **تاريخ تسجيل الإستمارة :** 11-10-2026
العمر(تاريخ الميلاد) : 12-07-1948 **المهنة :** ربه منزل

الإقرار

أقر انا الموقع أدناه انني لا اتمتع باي نظام علاج مثل:-التأمين الصحي-القوات المسلحه-الشرطة-الهيئات-المؤسسات او اي نظام يتعارض مع نظام العلاج علي نفقة الدولة- وسوف اتحمل كافة نفقات العلاج في حالة ثبوت غير ذلك

الإخصائي الاجتماعي **المقر بما فيه**
التوقيع:(----------) **التوقيع:**(----------)

التشخيص الإكلينيكي : سرطان بالثدي (مبادرة)
نتائج الأبحاث : (مرفق)
التشخيص النهائي : سرطان بالثدي (مبادرة)
خطة العلاج : علاج مبادرة سرطان الثدي العلاج المساعد لوقاية العظام للمرضي الذين يتلقوا علاج هرموني حمض الزيلودرونيك [14157] **قسم العلاج :** الاورام
التعليق على التشخيص : ----------

تقرير اللجنة الثلاثية المتخصصة

الاسم: د/محمد كيلاني **الوظيفة:** ---------- **التوقيع:** ----------
الاسم: د/ندى حسن **الوظيفة:** ---------- **التوقيع:** ----------
الاسم: د/نرمين رمضان **الوظيفة:** ---------- **التوقيع:** ----------

أطلعت اللجنة علي لائحة العلاج الخاصة بالمجالس وتلتزم جهة العلاج بلائحة المجالس الطبية.
كما تقر اللجنة بأن البيانات المدونة فى هذا النموذج صحيحة.

تعتمد صحة البيانات المرفقة
رئيس اللجنة و مدير المستشفي.

تتعهد المستشفى أن لا يتم تنفيذ القرار إلا بعد مراجعة الملف الطبي للمريض وإعادة مناظرة المريض بالمستشفي قبل الصرف.

أعضاء اللجنة

ا.د/ ---------- **ا.د/** ---------- **د/** ---------- **د/** ----------

قرار اللجنة

التشخيص النهائي : ----------
خطة العلاج : ----------
المستشفي : ----------**قسم :** ----------
جهة العلاج : ----------**نفقات :** ----------
ملاحظات : ----------

رئيس	مدير عام	ختم
المجلس الطبي المتخصص	مديرية الشئون الصحية	شعار الجمهورية

Name: لنده بخيت ميخائيل ميخائيل
National ID: 24807122600329

تقرير طبي

السيد

تحية طيبة وبعد,,

إيماء للطلب المقدم من	**بشأن تقرير طبي للمريض**
بقسم:	**رقم طبي:**

نتشرف بأن نوضح فيما يلي تقريرا عن حالته

تاريخ وساعة الدخول : -- --:-- yyyy-mm-dd	**تاريخ وساعة الخروج :** PM 01:17 05-07-2026

وبعد الكشف والفحوصات والمتابعة وجد انة

المريضة تعاني من ورم غير حميد بالثدى و تحتاج الي **Zoledronic acid for bone protection during hormonal therapy**

التاريخ : **05-07-2026**	**الوقت :** **-- --:--**
	الطبيب المعالج : د/شيماء لاشين



جمهورية مصر العربية

بطاقة تحقيق الشخصية

لنده

بخيت ميخائيل ميخائيل

٢٥ ش ابوطماعه-عرب عزبة الوالده

حلوان - القاهره

٢٤٨٠٧١٢٢٦٠٠٣٢٩

LG7460493





٢٤٨٠٧١٢٢٦٠٠٣٢٩ ٢٠٢٥/٠٨

بدون عمل

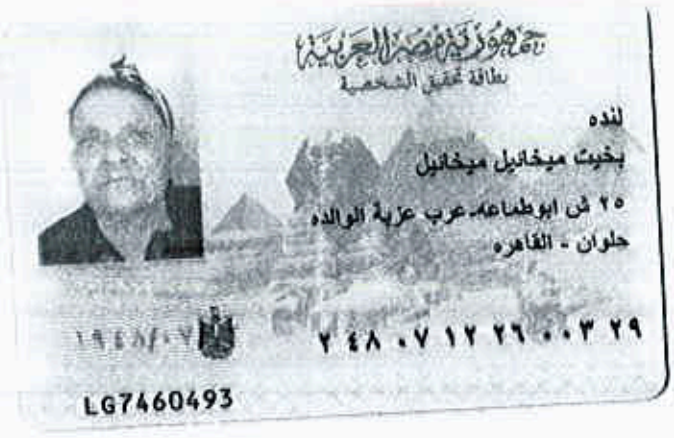
انثى مسيحية متزوجة

صلاح بولس ميخائيل المقدس

١ البطاقة سارية حتى ٢٠٣٢/٠٨/٠١



National ID – Front & Back
[[DOCTYPE:ID_FRONT_BACK]]



تم ذلك بناء على طلب صاحبة الشأن.

تحريرا



National ID – Front & Back
[[DOCTYPE:ID_FRONT_BACK]]

Patient Name	: الأستاذه / لنده بخيت ميخائيل ميخائيل	Request No.	: 13001372
Patient No.	: 24807122600329	Request Date	: 03/05/2023
Path No.	: 1306/2023	Verification Date	: 11/05/2023
Sex	: Female	Financial Category	: اورام دار السلام - نفقة الدولة
Age	: 74 Y	Department	: Out Patient
Referreing Doc	:	Registered by	: .marwa mohamed youss

Pathology Report

Clinical Data: Left breast cancer, post chemotherapy.

Nature of the specimen: Left simple mastectomy and Sentinel lymph node biopsy.

Gross Examination: Two specimens were received:
- Procedure: 1- Left SM specimen; measured 20x16x4 cm with covering skin ellipse measured 20x10 cm
- Tumor extent
  - o Number: Ill defined graiysh white rubbery retro-areolar firm mass
  - o Size: 1.8x1.5 cm
  - o Skin involvement: Negative
- Distance from margins: Least margin 2 cm (Deep margin)
- Lymph nodes number and size:2- SLNs biospy: fibrofatty tissue piece measured 5x2 cm, entangling 5 nodules up to 1.5x1 cm.
- Additional pathologic findings: Unremarkable nipple and areola
- Immunohistochemistry technique: N/A
- Frozen section: Free SLNs (0/5)

Microscopic examination:
- Histological type: No residual tumor tissue
- Grade (differentiation+ nuclear pleomorphism + mitosis): N/A
- Angioinvasion: Negative
- Ductal carcinoma in situ: No
- Lymph node involvement: Free SLNs (0/5).
- Resection Margins: Free deep margin
- Histologic response to therapy: PCR
- Additional pathologic findings: Free nipple and areola.

Verified by :
walaa ghoniem

غرفة رقم (4) – الدور الأول – مبنى رقم (987) – كورنيش النيل – مصر القديمة – القاهرة – مصر
Room No. (4) - First Floor-Building No. 987- Nile Corniche - Misr El Qadema- Cairo, Egypt

Pathology Report
[[DOCTYPE:PATHOLOGY_REPORT]]

Patient Name	: الأستاذه / لنده بخيت ميخائيل ميخائيل	Request No.	: 13001372
Patient No.	: 24807122600329	Request Date	: 03/05/2023
Path No.	: 1306/2023	Verification Date	: 11/05/2023
Sex	: Female	Financial Category	: اورام دار السلام - نفقة الدولة
Age	: 74 Y	Department	: Out Patient
Referreing Doc	:	Registered by	: .marwa mohamed youss

Pathology Report

Diagnosis:
Left breast cancer; Left simple mastectomy and SLNs biopsy:
- No residual tumor tissue
- Free surgical margins
- Free nipple and areola
- Free SLNs (0/5)
- Pathologic complete response
- ypTNM stage= ypT0 ypN0

Prof.Dr. Gamal Abd Alatty
Dr. Walaa Ghonaim

Dr. Israa Ibrahim

Verified by :
walaa ghoniem

غرفة رقم (4) – الدور الأول – مبنى رقم (987) – كورنيش النيل – مصر القديمة – القاهرة – مصر
Room No. (4) - First Floor-Building No. 987- Nile Cornicho - Misr El Qadema- Cairo, Egypt

Pathology Report
[[DOCTYPE:PATHOLOGY_REPORT]]

Patient Name	: الأستاذه / لنده بخيت ميخائيل ميخائيل	Request No.	: 13002821
Patient No.	: 24807122600329	Request Date	: 13/09/2022
Path No.	: SR-692/22	Verification Date	: 26/09/2022
Sex	: Female	Financial Category	: اورام دار السلام - نفقة الدولة
Age	: 74 Y	Department	: Out Patient
Referreing Doc	:	Registered by	: .marwa mohamed youss

Pathology Report

CLINICAL DATA : Left breast lesion
NATURE OF SPECIMEN
Revision of tru cut biopsy &IHC slides
GROSS EXAMINATION
One block (7120/22) + 3 slides .
MICROSCOPIC EXAMINATION
* Histological type: Invasive duct carcinoma .
* Grade (differentiation +nuclear pleomorphism+mitosis): (3+2+2) Grade II
* DCIS: No
* Angioinvasion: No
• IPT (Positive control showed appropriate reactivity) :
* ER: Strong nuclear reaction in 90% of tumor cells (Allred score 8/8)
* PR: Strong nuclear reaction in 50% of tumor cells (Allred score 7/8)
* HER2: Strong complete membrane reaction in >10% of tumor cells (score 3+)
DIAGNOSIS
Left breast mass ; slide revision of tru cut biopsy specimen :
Invasive duct carcinoma, Grade II .
* ER: Positive (score 8/8).
* PR: Positive (score 7/8).
* HER2: Positive (score 3+).

Prof. Dr. Gamal Abdelatty
Dr.Samah Sayed

قسم الباثولجي

Verified by :
saamah sayed

غرفة رقم (4) – الدور الأول – مبنى رقم (987) – كورنيش النيل – مصر القديمة – القاهرة – مصر
Room No. (4) - First Floor-Building No. 987- Nile Corniche - Misr El Qadema- Cairo, Egypt

Pathology Report
[[DOCTYPE:PATHOLOGY_REPORT]]

بهية
مركز بهية للاكتشاف المبكر وعلاج سرطان السيدات

Med. Record No.:	2022199563
Patient Name:	Linda BAKHEET MEKHAEL MEKHAEL
Sex:	Female DOB: 7/12/1948
Nationality:	EGYPTIAN
Unit:	External Clinic

SURGICAL PATHOLOGY - Final Anatomical Diagnosis

Biopsy Small - (1 Site)

Specimen Id	2208140292	Sample Type	Tissue
Accession No	SUR22-7120	Requesting Doctor	Abd ALLAH Mohamed Gamil
Collection Date	8/14/2022 2:10:01PM		
Receive Date	8/14/2022 2:10:06PM		

Clinical Information

Left breast malignant-looking mass (BIRADS 5)

Gross Picture

Multiple cores 0.8-1.5 cm.

Microscopic Picture

A case of invasive duct carcinoma, grade II. No DCIS component nor lymphovascular emboli were detected. Stroma is desmoplastic with TILs about 1%.

Diagnostic Summary

Tumour type:

Invasive duct carcinoma, grade 2

Laterality

["Left"]

Specimen type:

US-guided core biopsy

Histological grade

Mitosis score (1-3):

["2"]

Tubular formation score (1-3):

["2"]

Nuclear grade (1-3):

["2"]

Histological grade (1-3):

["2"]

Peritumoural lymphovascular invasion

["Absent"]

مركز رؤية للاكتشاف المبكر وعلاج سرطان السيدات

Med. Record No.:	2022199563
Patient Name:	Linda BAKHEET MEKHAEL MEKHAEL
Sex:	Female DOB: 7/12/1948
Nationality:	EGYPTIAN
Unit:	External Clinic

IMMUNOPATHOLOGY - Ammended Final Anatomical Diagnosis

Hormone receptors

Specimen Id	2208160102	Sample Type	Paraffin Block
Accession No	IMM22-5592	Requesting Doctor	Abd ALLAH Mohamed Gamil
Collection Date	8/16/2022 10:04:58AM		
Receive Date	8/16/2022 10:05:04AM		

Immunohistochemical Report

pathology number

7120/22

Clinical Data

Lt. breast cancer

Gross Picture :

["Referred block submitted for ER/PR immunostaining."]

System Used :

["Ventana BenchMark ULTRA autostainer."]

Antibody:

["Ventana anti-PR[1E2] Rabbit monoclonal antibody, Ventana anti-ER[SP1] Rabbit monoclonal antibody."]

Scoring system :

According to the ASCO/CAP guideline update, 2019 : Samples with 1% to 100% of tumor nuclei positive for ER or progesterone receptor (PgR) are interpreted as positive. If ER (not PgR), 1% to 10% of tumor cell nuclei are immunoreactive, the sample are reported as ER Low Positive. A sample is considered negative for ER or PgR if < 1% or 0% of tumor cell nuclei are immunoreactive. Allred score: proportion of cells staining (0, no staining; 1, <1%; 2, between 1% and 10%; 3, between 11% and 33%; 4, between 34% and 66% and 5, between 67%–100% of the cells staining). Intensity of positive tumor cells (0, none; 1, weak, 2, intermediate; and 3, strong). Total score from 0 to 8. Comment: - There are much more limited data on the 2% to 3% of cancers that are low ER expressers (most often defined as 1%-10% ER-positive cells by IHC) and their potential benefit from endocrine therapy. - PR positive in 1-20% of tumor cells is considered as Low positive.

(Laterality) breast Cancer:

["left"]

Diagnosis :

ER: Positive, strong nuclear reaction in 95% of tumor cells [8/8].
PR: Positive, strong nuclear reaction in 50% of tumor cells [7/8].

Signature

["MONA MOHAMED MAMDOUH"]

Pathology Report
[[DOCTYPE:PATHOLOGY_REPORT]]

Ministry Of Health
Specialized Medical Centers
Dar El Salam Cancer Hospital
Radiology Department

وزارة الصـــــحة والسكـــان
أمانة المراكز الطبية المتخصصة
مستشفى أورام دار السلام
ادارة الاشعة

Patient Name: Lindah Bekhit Mikhail Mikhail	Date : 17/09/2023
Exam : ultrasound BREAST (BOTH SIDE)	Age : 75 Year(s)
Medical ID: 3646/2022	Pat. ID: 24233

RIGHT BREAST MAMMOGRAPHY WITH BILATERAL US

Indication:

Patient had left MRM in

Technique

- right breast MLO and CC views
- Bilateral ultrasound

Report:

- scattered fibroglandular densities of the right breast (ACR B)
- No spiculated masses or grouped microcalcifications.
- Complementary ultrasound also showed no right breast solid or cystic masses
- Normal skin thickness and nipple-areola complex, with average caliber of the retro-areolar ducts
- Nonspecific right axillary LN, with preserved fatty hila and uniform cortical thickness.
- Free left operative bed with no evidence of recurrent mass lesions
- Free left infra and supra clavicular regions.

Opinion:

- Left MRM with free operative bed with no evidence of recurrent mass lesions
- No right breast suspicious findings (BIRADS 2)

Yours truly

Signature Dr. Aya Deabes

17/09/2023 4:33 PM

Sonography
[[DOCTYPE:SONOGRAPHY]]

Ministry Of Health
Specialized Medical Centers
Dar El Salam Cancer Hospital
Radiology Department

وزارة الصـــــحة والسكـــان
أمانة المراكز الطبية المتخصصة
مستشفى أورام دار السلام
ادارة الاشعة

Patient Name: Lindah Bekhit Mikhail Mikhail	Date : 04/07/2024
Exam : ultrasound BREAST (BOTH SIDE)	Age : 76 Year(s)
Medical ID: 3646/2022	Pat. ID: 24233

RIGHT BREAST MAMMOGRAPHY WITH BILATERAL US

Indication:

Patient had left MRM

Technique

- right breast MLO and CC views
- Bilateral ultrasound

Report:

- scattered fibroglandular densities of the right breast (ACR B)
- No spiculated masses or grouped microcalcifications.
- Complementary ultrasound also showed no right breast solid or cystic masses
- Normal skin thickness and nipple-areola complex, with average caliber of the retro-areolar ducts
- Nonspecific right axillary LN, with preserved fatty hila and uniform cortical thickness.
- Free left operative bed with no evidence of recurrent mass lesions
- Free left infra and supra clavicular regions.

Opinion:

- Left MRM with free operative bed with no evidence of recurrent mass lesions
- No right breast suspicious findings (BIRADS 2)

Yours truly

Signature Dr. Engy Abdallah

04/07/2024 1:42 PM

Mammogram
[[DOCTYPE:MAMMOGRAM]]

قسم الاشعة التشخيصية

بهية
مركز بهية للاكتشاف المبكر
وعلاج سرطان الثدي

PATIENT NAME: **Linda BAKHEET MEKHAEL MEKHAEL**	PATIENT ID #: **2022199563**
GENDER: **Female**	ORDER #: **1779321,1779322**
AGE: **74 y**	DATE OF SERVICE: **11-Aug-2022 06:26 PM**

Report: - all studies

FULL FIELD DIGITAL MAMMOGRAPHY AND COMPLEMENTARY ULTRASOUND

INDICATION:

• Assessment of the left breast.

TECHNIQUE:

• CC and MLO view.
• Complementary ultrasound

REPORT:

• Scattered fibro glandular densities (ACR B).

Left breast:

• Left UOQ, retro, and para areolar dense speculated lesion is seen. It measures about 5 x 4.5 cm (measurements are from left cc). Complementary ultra sound revealed left 12-1 o'clock retro and para areolar region shows speculated heterogeneously hypo echoic lesion abutting the under surface of the skin, and shows vascularity on applied color Doppler.
• Retracted left nipple.
• Left axillary non specific lymph nodes with preserved central fatty hila.
• No pathological supra or infra clavicular lymph nodes.
• Small sub centimetric lower deep cervical lymph nodes are seen bilaterally.

Right breast:

• No right spiculated mass lesions or grouped microcalcifications.
• Complementary ultrasound showed no right solid mass lesions.
• Normal skin thickness and contour.
• Normal nipple areola complexes.
• Right non-specific axillary lymph nodes with central fatty hila.

OPINION:

Left breast suspicious lesion (BIRADS 4), for further assessment.

Reported By,

Dr. Ola Aboulnour, MSc **11-Aug-2022 07:30 PM**

[[DOCTYPE:SONOGRAPHY]]

BAKHET, L, Patient ID: 122022841 DOB: 12-Jul-1948 Date: 12-Nov-2022

Patient Lastname: Bakhet
Patient Firstname: L
HIS Patient ID: 122022841
RIS Patient ID: 313567
Date of Birth: 12/07/1948

Procedure: 70030, Bone Scan
Medical Question:
Clinical Comment:

========== REPORT TEXT ==========
99mTc MDP Bone Scan Report (12/11/2022)
* Whole Body Anterior and Posterior Planar Views Acquired 2Hrs. Post I.V Injection of 20mCi of 99mTc MDP Revealed:

" No definite evidence of active osseous deposits could be seen over the surveyed skeleton.
" Degenerative changes are noted over the dorso-lumbar vertebrae.
" Arthritic changes are noted over both shoulder and both knee joints.
" Both kidneys are visualized.
Conclusion:
" No definite evidence of active metastatic osseous deposits could be seen all over the surveyed skeleton.

Much Obliged
Mariam Ali
Nahla Mamoun

========== REPORT TEXT ENDE ==========