

--

Name: سعيدة الحسيني علي القهوجي National ID: 27510301302029	

--	---

تقرير طبي

السيد
تحية طبية وبعد,,

إيماء للطلب المقدم من	بشأن تقرير طبي للمريض
بقسم:	رقم طبي:

نتشرف بأن نوضح فيما يلي تقريراً عن حالته
--

تاريخ وساعة الدخول : -- --:-- yyyy-mm-dd	تاريخ وساعة الخروج : PM 01:17 05-07-2026
---	---

وبعد الكشف والفحوصات والمتابعة وجد أنه
--

المریضة تعاني من ورم غير حميد بالثدي و تحتاج الي Second Line Hormonal Treatment Plus Goserline
--

التاريخ : 05-07-2026	الوقت : -- --:--
	الطبيب المعالج : د/شيماء لاشين



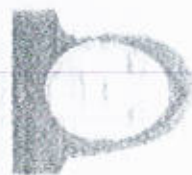

LL8343211

٢٧٥١٠٣٠١٣٠٢٠٢٩

سعيدية
الحسيني علي القهوجي
م السماعات
مركز أولاد صقر - الشرقية



٢٠٢٥/١١ ٢٧٥١٠٣٠١٣٠٢٠٢٩
ربة منزل
انتي
مسلمة
متروجة
عبد الفتاح يوسف مصطفى مصطفى
البطاقة سريّة حتى ٢٠٣٢/١١/١٧



MDT FORM

4/11/2025 G

Name	سعيدة الحسين علي	MRN	V76100
Age	50	ID	C5010200009
Menopausal status		Phone	011 12345678
NRS SCORE		Marital status	M
BMI	Average	Family history	
CO morbidity	DM	REASON OF MDT	post op.

Clinical Data

BX: ID# 1611

ER: 018 PR: 018 HER 2: +3 Ki67:

Sonomammography: Post NACT MRM

Mets Workup: Post Left MRM

Free margins - 0/23 LNs, No residual viable tumor at the specimen, complete response.

Recommendations: for Adj. HT if needed.

د. خالد السيد

MDT OUTCOME & PLAN

- ① Adjuvant phesgo to one year
- ② PORT

SIGNATURE

MEDICAL ONCOLOGY	SURGERY	RADIOLOGY	PATHOLOGY	Nutrition	Psychiatric
ط. زينب					

Patient Name: Saadeya Al Husseiny Ali Alkahwagi	Date : 15/09/2025
Exam : MAMMOGRAPHY BOTH	Age : 50 Year(s)
Medical ID:	Pat. ID: 98306

BILATERAL BREAST MAMMOGRAPHY AND HIGH RESOLUTION ULTRASOUND

INDICATION:

Pathologically proven DCIS , follow up after CT:

TECHNIQUE:

- Bilateral MLO and CC views
- Bilateral breast ultrasound

REPORT:

- The breasts show scattered fibroglandular densities, (ACR B).
- The left LOQ is the seat of segmental suspicious fine pleomorphic micro calcifications.
- Complementary ultrasound showed no suspicious solid or cystic mass lesions.
- Normal skin thickness and nipple-areola complex of both breasts.
- Bilateral nonspecific axillary nodes.

OPINION:

- Left breast mammographic suspicious looking microcalcifications with no corresponding sonographic lesions , BIRADs 6.
- Unremarkable right breast , BIRADs 1 .

Best regards,
Dr. Israa Reda

PATIENT NAME: SAADIAH ALHOSAYNI ALI ELAHWAGY

GENDER: Female

DATE : 24-Feb-2025 10:41 AM

PATIENT ID: 20225016785

AGE: 49 y

ORDER: Z167108,Z167109

FULL FIELD DIGITAL MAMMOGRAPHY AND COMPLEMENTARY ULTRASOUND**INDICATION:**

- Bleeding per nipple for 2 months. (noted nipple ulceration).

TECHNIQUE:

- CC and MLO view.
- Complementary ultrasound

REPORT:**LEFT BREAST:**

- Scattered fibroglandular densities (ACR B).
- Left OQ middle and posterior thirds few groups of fine pleomorphic suspicious microcalcifications, US revealed underlying mildly altered parenchyma seen at 5 o'clock.
- No solid or cystic mass lesions.
- Multiple indeterminate level I axillary lymph nodes showing focal cortical thickening reaching 4.5mm.
- No pathologically enlarged supraclavicular lymph nodes.

RIGHT BREAST:

- Scattered fibroglandular densities (ACR B).
- No spiculated mass lesions or grouped microcalcifications.
- This was confirmed by Complementary Ultrasound which showed no solid or cystic mass lesions.
- Normal skin thickness and contour.
- Normal nipple areola complexes.
- Nonspecific axillary lymph nodes.

OPINION:

- Left outer quadrants few grouped suspicious microcalcifications for histopathological correlation.(BIRADS4c).
- Multiple left axillary level I indeterminate lymph nodes for histopathological correlation.
- Normal study of the right breast (BIRADS1).

RECOMMENDATION:

Reported By,

Dr. Esraa Elmalah,Msc

24-Feb-2025 11:37 AM

PATIENT: SAADIAH ALHOSAYNI ALI ELAHWAGY, 20225016785, Female, 49 y

Report version 1, 24-Feb-2025 11:37 AM

Page 1 of 2



Patient Name : الأستاذ / سعدية الحسيني علي الهجرى
Patient No. : 27510301302029
Path No. : SR-391/25
Sex : Female
Age : 49 Y
Referring Doc :

Request No. : 13008444
Request Date : 09/03/2025
Verification Date : 23/03/2025
Financial Category : نفقة الدولة - جوماتف رومى
Department : Out Patient
Registered by : Mrs.Mayada Hegazy

Pathology Report

Clinical Data: Left breast cancer, left axillary lymph node.

Nature of Specimen: Slide Revision.

Gross Examination:

- 2 paraffin blocks labeled by (200555/25) and 3 slides were received.

Microscopic Examination of block A (left breast):

* Histological type: Duct carcinoma insitu, high grade with microinvasion.

Microscopic Examination of block B (left axillary lymph node):

* Histological type: Metastatic invasive duct carcinoma.

Grade (differentiation+ nuclear pleomorphism+ mitosis): G III (3+3+2).

* IPT of block A & B:

- ER: No nuclear reaction in the tumor cells (score 0 /8).

- PR: No nuclear reaction in the tumor cells (score 0 /8).

- Her2: Strong complete membrane reaction in >10% of tumor cells (score 3+).

Diagnosis:

Left breast cancer, Slide revision (Block A):

- DCIS high grade with microinvasion.

Left axillary lymph node, Slide revision (Block B):

- Metastatic Invasive duct carcinoma G III.

IHC of block A & B:

- ER: Negative (score 0 /8).

- PR: Negative (score 0 /8).

- Her2: Positive (score 3+).

Signature

Prof. Dr. Amal Hareedy.

Verified by :

DR.Menna Nabil

Printing Date : 15/09/2025 12:04:58

Page 1 of 2

Printing By : marwa mohamed youss



غرفة رقم (4) - الدور الأول - مبنى رقم (987) - كورنيش النيل - مصر القديمة - القاهرة - مصر
Room No. (4) • First Floor-Building No. 987- Nile Corniche - Misr El Qadema - Cairo, Egypt

PATIENT NAME: SAADIAH ALHOSAYNI ALI ELAHWAGY

GENDER: Female

DATE : 05-Mar-2025 10:44 AM

PATIENT ID: 20225016785

AGE: 49 y

ORDER: Z169114,Z169115

**NON CONTRAST MULTI-SLICE CT SCAN OF THE CHEST,
ABDOMEN AND PELVIS****FINDINGS:****1-CHEST**

- Left breast diffuse skin thickening with heterogenous parenchyma.
- Prominent left axillary lymph nodes with the largest one measures 12 x 19 mm and cortex 7 mm.
- Bilateral scattered pulmonary nodules the largest one at right lower lung lobe lateral segment measures 9 mm.
- No CT evidence of pathologically enlarged hilar or mediastinal lymph nodes.
- No evidence of pleural effusion, pleural thickening or masses seen.
- Normal cardiac size and shape with no gross abnormality of the cardiac chambers.
- No pericardial effusion detected.
- Enlarged right thyroid lobe with retrosternal extension for US correlation.

2- ABDOMEN AND PELVIS

- The liver is enlarged in size with low homogenous CT texture. No focal lesions or intra-hepatic or extra-hepatic biliary radicles dilatation..
- Normal appearance of the pancreas, spleen, kidneys, adrenals, aorta, I. V.C and the pelvic organs.
- Smooth filling of the urinary bladder with no filling defects or diverticular outpouching.
- No pathologically enlarged abdominal or pelvic lymph nodes.
- No abdominal or pelvic masses or collections.
- The revised bone window revealed:
 1. D5 tiny lytic lesion measures 5 mm.
 2. No CT evidence of vertebral collapse or extra-osseous soft tissue component.

Opinion:

- Left breast skin thickening and heterogenous parenchyma with

PATIENT: SAADIAH ALHOSAYNI ALI ELAHWAGY, 20225016785, Female, 49 y

Report version 3, 06-Mar-2025 11:57 AM

Page 1 of 2



MDT FORM

Patient Name	سعدية الحسيني علي	Age	50
Sex	F	Special habits	
Family History		Comorbidity	DM
Surgical History		Telephone	01012373181
Menopausal Status	post	Marital Status	
ID	27510301302029	Medical ID	762/2025
Date	24/9/2025	Reason for MDT	pre-op

Medical Report

Pathology: Bx-> BLOCK A -> Lt breast DCIS + microInvasion

BLOCK B -> Lt axillary metastatic IDC GIII

ER: 0/8

PR: 0/8

Her2: +3

T N M

S.M:

Lt UOQ few group of fine pleomorphic suspicious microcalcifications, altered parenchyma at 5 o'clock, multiple axillary LNs

Metsworkup:

CT-CAP: bilateral pulmonary nodules, D5 tiny lytic lesion, no hepatic mets, enlarged Rt thyroid lobe (retrosternal extension)

Bone scan: no mets to bone

Neck US: enlarged Rt thyroid lobe (TIRADs 3)

Doctors' notes:

Recommendations/surgical review: for Lt MRM as planned initially

MDT DECISION

For Lt MRM

Name	د/محمد كيلاني د/اندي حسن	د/عبد السلام شلبي	د/منى زكي
Signature			

Patient Name :	الأستاذ / سعيدة الحسيني علي التهرجي	Request No. :	13004003
Patient No. :	27510301302029	Request Date :	05/10/2025
Path No. :	3022/25	Verification Date :	23/10/2025
Sex :	Female	Financial Category :	جوستاف روسي - نفقة الدولة
Age :	50 Y	Department :	Out Patient
Referring Doc :		Registered by :	Mrs.Mayada Hegazy

Pathology Report

Clinical Data: Left breast cancer (post NACT) .
Nature of the specimen: Left MRM

Gross Examination:

- Procedure: Left MRM
measured 16x15x5 cm with covering skin ellipse measured 14x10cm & attached axilla 8x7 cm .
- Tumor extent : A greyish white tumour bed site
- Size: 7x6x1.5 cm .
- Skin Involvement: Nipple & areola were unremarkable grossly .
- Distance from margins: 2 cm away from deep margin .
- Lymph nodes number and size: 23 L.Ns up to 1x1 cm .

BLOCK DESIGNATION :

1:7 TBS
8.NIPPLE. 9.Deep margin
10:13 ALNDS
14:19 TBS

Grossing by Dr.Heba El-Shafeey

Microscopic examination:

- Histological type: No residual viable tumor tissue detected
- Ductal carcinoma In situ: No
- Microcalcification : Positive, focal therapy effect.
- Skin involvement: Free nipple and areola
- Lymph node Involvement: Free L.Ns (0/23)
- Resection Margins: Free margins
- Histologic response to therapy: Pathologic Complete response

Diagnosis:

Left MRM (post NACT) :

Verified by :
Dr.Heba Hasan

Printing Date : 23/10/2025 10:20:40

Page 1 of 2

Printing By : Mrs.Mayada Hegazy



غرفة رقم (4) - الدور الأول - مبنى رقم (987) - كورنيش النيل - مصر القديمة - القاهرة - مصر
Room No. (4) - First Floor-Building No. 987- Nile Corniche - Misr El Qadema - Cairo, Egypt

Patient Name : الأستاذ / سعدية الحسيني علي القهوجي
Patient No. : 27510301302029
Path No. : 3022/25
Sex : Female
Age : 50 Y
Referring Doc :

Request No. : 13004003
Request Date : 05/10/2025
Verification Date : 23/10/2025
Financial Category : نفقة الدولة - جوسف روسي
Department : Out Patient
Registered by : Mrs.Mayada Hegazy

Pathology Report

No residual viable tumor tissue detected.

- Free margins
- Free nipple and areola
- Free L.Ns (0/23)
- Pathologic Complete Response
- Stage : ypT0 , ypN0

Dr. Walaa Ibrahim Ghoneim
Dr.Heba El-Shafeey

Verified by:
Dr.Heba Hasan

Printing Date : 23/10/2025 10:20:40

Page 2 of 2

Printing By : Mrs.Mayada Hegazy



غرفة رقم (4) - الدور الأول - مبنى رقم (987) - كورنيش النيل - مصر القديمة - القاهرة - مصر
Room No. (4) - First Floor-Building No. 987- Nile Corniche - Misr El Qadema - Cairo, Egypt