

--

Name: جميعة عبد التواب عبد الهادي رمضان National ID: 26508252300483	

--	---

تقرير طبي

السيد
تحية طبية وبعد,,

إيماء للطلب المقدم من	بشأن تقرير طبي للمريض
بقسم:	رقم طبي:

نتشرف بأن نوضح فيما يلي تقريراً عن حالته
--

تاريخ وساعة الدخول : -- --:-- yyyy-mm-dd	تاريخ وساعة الخروج : PM 01:17 05-07-2026
---	---

وبعد الكشف والفحوصات والمتابعة وجد أنه
--

المریضة تعاني من ورم غير حميد بالثدي و تحتاج الي Supportive and palliative Treatment
--

التاريخ : 05-07-2026	الوقت : -- --:--
	الطبيب المعالج : د/شيماء لاشين

جمهورية مصر العربية
بطاقة لمحقق الشخصية



جميعه
عبد التواب عبد الهادي رمضان
ابو صبير دفتو
مركز اطعنا - الفيوم

١٩٦٥/٠٨/٢٥ ٢ ٦٥ ٠٨ ٢٥ ٢٣ ٠٠٤ ٨٣

JK5301301

٢٠٢٢/٠٦ ٢٦٥.٨٢٥٢٣.٠٠٤٨٣

لا تعمل



مطلوبة
مطلوبة
أنشئ
رجب رمضان صادق حسن
البطاقة سارية حتى ٢٠٢٩/٠٦/١٥





Patient Name	: الأستاذ / جميعه عبدالنواب عبدالهادي رمضان	Request No.	: 13008460
Patient No.	: 26508252300483	Request Date	: 29/05/2023
Path No.	: 1648/23	Verification Date	: 12/06/2023
Sex	: Female	Financial Category	: اورام دار السلام - نفقة الدولة
Age	: 57 Y	Department	: Out Patient
Referring Doc	:	Registered by	: .marwa mohamed youss

Pathology Report

CLINICAL DATA

Left breast mass

NATURE OF SPECIMEN

Tru cut biopsy, collected at 28/5/2023, 10:30 am

GROSS EXAMINATION

Multiple grayish white tissue cores up to 1.5 cm, totally submitted.

IHC technique: Sections prepared from paraffin block for immune-staining using Bench Mark ULTRA system for ER, PR, HER2, ER clone (1E2), PR clone (SP1), HER-2 clone (4B5), & Ki67 clone (30-9).

MICROSCOPIC EXAMINATION

- * Histological type: Invasive carcinoma.
- * Grade : Undifferentiated
- * DCIS: Negative
- * Angioinvasion: Couldn't be detected in the received biopsy
- * IPT (Positive control showed appropriate reactivity) :
- * ER: Negative nuclear reaction in tumor cells (Allred score 0/8)
- * PR: Negative nuclear reaction in tumor cells (Allred score 0/8)
- * HER2: Weak incomplete membrane reaction in tumor cells (score 1+)
- * Ki 67: 70 % nuclear reaction of tumor cells

DIAGNOSIS

Left breast mass, Tru cut biopsy:

Invasive carcinoma consist with breast origin, for correlation with imaging finding .

For further IHC results:

- * ER: Negative (score 0/8).

Verified by :

Dr.Hebatallah Mostafa



Patient Name: Gamiah Abd Al Tawwab Abd Al Hady	Date : 05/08/2024
Exam : C.T CHEST	Age : 59 Year(s)
Medical ID: 2228/2023	44231

NON-CONTRAST MULTI-SLICE CT SCAN OF THE CHEST, ABDOMEN, AND PELVIS:

Findings:

I Chest:

- Status post left BCS showing skin thickening and parenchymal distortion.
- Prominent left axillary level I & II lymph nodes, the largest seen at level I measures about 2x1.2 cm.
- Bilateral scattered pulmonary nodules reaching 5 mm at right basal lateral segment.
- No hilar or mediastinal lymph nodes.
- No evidence of pleural effusion, pleural thickening or masses seen.
- Normal cardiac size and shape with no gross abnormality of the cardiac chambers. No pericardial effusion detected.

II Abdomen & pelvis:

- The liver is of average size with homogenous CT texture. No focal lesions or contour irregularities.
- Gall bladder stone.
- No intra-hepatic or extra-hepatic biliary radicles dilatation.
- Normal size & parenchymal texture of the spleen with no focal lesions seen.
- Normal size, parenchymal thickness & density of both kidneys with no stones or back-pressure changes.
- Normal appearance of the pancreas and both suprarenals.
- Smooth filling of the urinary bladder with no filling defects or diverticular outpouching.
- Normal appearance of the other pelvic organs.
- No abdominal or pelvic masses or collections.
- Faint L5 and dense D1 sclerotic foci.



Patient Name: Gamiah Abd Al Tawwab Abd Al Hady	Date : 05/08/2024
Exam : C.T CHEST	Age : 59 Year(s)
Medical ID: 2228/2023	44231

Opinion:

- Multiple bilateral pulmonary nodules of indeterminate nature for close follow up.
- Few osseous lesions for bone scan.
- No hepatic deposits on non contrast basis.

Dr.Shaimaa Megahed,MSc

Signature Dr. Mohamed Mohsen

10/08/2024 03:44 م



Presidential Program for Women's Health
Ministry of Health and Population

البرنامج الرئاسي لصحة المرأة
وزارة الصحة والسكان



MDT form

A-Patient ID:

1- Name : جميعه عبدالكواب عبدالهادى رمضان Sex:

3- Medical number:

Female

83147936

Old Med :

Old Med :

2228-2023

2-ID number: 26508252300483

Patient Age : 59 Y



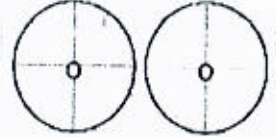

Family history

Family History
-VB

Phone

Phone

01156134915

BMI

BMI

REASON OF MDT

REASON OF MDT
POST OPERATIVE

marital status

Marital Status

NRS Score

NRS Score

GROUP

GROUP
A

Date of MDT

Date of MDT

05/03/2024

Co morbidity

Co Morbidity
freeMenopausal
statusMenopausal Status
POSTMENOPAUSAL

Initial STAGE

Initial STAGE
Advanced

Breast Imaging :			Mets Workup : CYCAP-->FREE		
BX IDC BX COMMENT:	ER 0/8 ER COMMENT:	PR 0/8 PR COMMENT:	Her 2 Neu 0 Her 2 Neu COMMENT:	SISH SISH COMMENT :	Ki67 70
T 2		N 2		M 0	
Sonomammography LT BREAST MASS UOQ 2.4X2.9 CM+MULTI AXILLARY LNS					
PATIENT HISTORY pt received NACT AC x4+ taxotere / carbo x 4 with v. good clinical response LT WLE +ALND: free surgical margins LN 0/15 ,YP TO YPNO					
MDT OUTCOME & PLAN FOR PORT					

MEDICAL ONCOLOGY	MEDICAL ONCOLOGY الأورام / د. جليل	RADIOLOGY	RADIOLOGY د. شادن محمود
SURGERY	SURGERY	PATHOLOGY	PATHOLOGY
Psychiatric	Psychiatric	Nutrition	Nutrition