

--

Name: سناء عبد الحميد السيد ابراهيم National ID: 27604141401844	

--	---

تقرير طبي

السيد
تحية طبية وبعد,,

إيماء للطلب المقدم من	بشأن تقرير طبي للمريض
بقسم:	رقم طبي:

نتشرف بان نوضح فيما يلي تقريرنا عن حالته
--

تاريخ وساعة الدخول : -- --:-- yyyy-mm-dd	تاريخ وساعة الخروج : PM 01:17 05-07-2026
---	---

وبعد الكشف والفحوصات والمتابعة وجد انه
--

المریضة تعاني من ورم غير حميد بالثدي و تحتاج الي Bilateral mammogram and breast ultrasound
--

التاريخ : 05-07-2026	الوقت : -- --:--
	الطبيب المعالج : د/شيماء لاشين

جمهورية مصر العربية
 وزارة الداخلية
 بطاقة تعريف شخصية

سناء
 عبد الحميد السيد إبراهيم
 ١١ جمال الدين أبو المفضل بن موسى
 قصر النيل - القاهرة

٢٧٦٠٤١٤١٤٠١٨٤٤

J20407168

٢٠٢٣/٠٥ ٢٧٦٠٤١٤١٤٠١٨٤٤
 جامله على طريق نجدة

مصرية
 شعبة
 عبد أمين محمد عبدالجواد
 النطاقه ساريه حتى ٢٠٢٣/٠٥/٢

١١



Presidential Program for Women's Health
Ministry of Health and Population

البرنامج الرئاسي لصحة المرأة
وزارة الصحة والسكان



MDT form

A-Patient ID:

1- Name : **سواء عبدالحكيم السيد ابراهيم**

Sex:

3- Medical number:

Female

83211863

Old Med :

Old Med :

2-ID number:

Patient Age : 49 Y



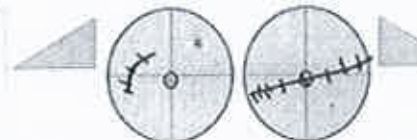

Family history

Family history

Phone

Phone

BMI

BMI

REASON OF MDT

REASON OF NOT
POST OPERATIVE

marital status

Marital status

NRS Score

NRS Score

GROUP

GROUP

Date of MDT

Date of MDT

16/12/2024

Co morbidity

Co Morbidity

Menopausal
status

Menopausal status

Initial STAGE

Initial STAGE

Clinical data

Breast Imaging :

bilateral breasts LIQ malignant looking mass lesion BIRADS 4c
pathological rt axillary LN
Indeterminate lt axillary LN

Mets Workup :

free

BX
IDC

ER +
8/8

PR
8/8

Her 2 Neu
3

SISH

Ki67

BX COMMENT

ER COMMENT

PR COMMENT

Her 2 Neu COMMENT

SISH COMMENT

T
Rt. cT2
Lt. cT2

N
1
0

M

Sonomammography

PATIENT HISTORY

received nact tchp then LT MRM
RT BCS AND ALND
BOTH SIDES
ypT2,ypN0

MDT OUTCOME & PLAN

MDT OUTCOME & PLAN

PORTA-CATH
KADCYLA X12
PORT TO RIGHT BREAST ONLY
ADJUVANT ZOLADEX AI

SIGNATURE

MEDICAL ONCOLOGY	MEDICAL ONCOLOGY / د. نور قاسم / د. لؤي جليل	RADIOLOGY	RADIOLOGY / د. مروان ابو السعود
SURGERY	SURGERY / د. ممد ممد	PATHOLOGY	PATHOLOGY
Psychiatric	Psychiatric	Nutrition	Nutrition



Patient Name : الأستاذ / مناء عبد الحميد السيد ابراهيم
Patient No. : 27604141401844
Path No. : 17/6/24
Sex : Female
Age : 48 Y
Referring Doc. :

Request No. : 13000604
Request Date : 23/05/2024
Verification Date : 06/06/2024
Financial Category : اورام دار السلام - مبادره
Department : Out Patient
IHC No. :
Registered by : marwa mohamed yousse

IMMUNOHISTOCHEMISTRY REPORT

Clinical Data: Bilateral breast masses.

Nature of Specimen: Tru-cut biopsy, collected at 23/5/2024 ,10:30 am

Technique:

- Sections were prepared from the paraffin block, processed in Bench Mark ULTRA machine (Ventana) stained by rabbit monoclonal antibodies using Ultraview HRP DAB as chromogen and hematoxylin as counter-stain. The sections were treated against: ER clone (1E2), PR clone (SP1), Her2 clone (4B5) and Ki67 clone (30-9).

Results:

- * IPT (Positive control showed appropriate reactivity): IPT was done on the left side only as the right side was exhausted:
- ER: Strong nuclear reaction in 90% of tumor cells (Allred score 8/8).
- PR: Strong nuclear reaction in 80 % tumor cells (Allred score 8/8).
- Her2: Strong complete membrane reaction in >10 % tumor cells (score 3+).
- Ki67: 10% nuclear reaction of tumor cells.

Conclusion:

Bilateral breast cancer, Tru-cut biopsy:
Bilateral Invasive duct carcinoma, Grade II,
IPT:(IPT was done on the left side)
- ER: Positive (score 8/8).
- PR: Positive (score 8/8).
- Her2: Positive (score 3+).
- Ki67: Positive in 10% of tumor cells.
- Right core was exhausted

Verified by :
Dr.Heba Hasan

Printing Date : 08/07/2024 10:30:15

Page 1 of 2

Printed By : Mrs.Mayada Hegazy





Patient Name الأستاذة / سناء عبد الحميد السيد إبراهيم
Patient No. 27604141401844
Path No. 1716/24
Sex Female
Age 48 Y
Referring Doc.

Request No. 13000604
Request Date 23/05/2024
Verification Date 06/06/2024
Financial Category أورام دار السلام - ميلترو
Department Out Patient

Registered by .marwa mohamed yousse

IMMUNOHISTOCHEMISTRY REPORT

Signature
Prof Dr Gamal Abdelatty
Dr.Salma Tarek

Verified by :
Dr.Heba Hasan

Printing Date : 08/07/2024 10:30:15

Page 2 of 2

Printed By : Mrs.Mayada Hegazy



Patient Name : الأستاذ / منى عبد الحميد السيد إبراهيم	Request No. : 13007407
Patient No. : 27604141401844	Request Date : 23/06/2024
Path No. : 2050/24	Verification Date : 07/07/2024
Sex : Female	Financial Category : أورام دار السلام - ميانره
Age : 48 Y	Department : Out Patient
Referring Doc :	Registered by : marwa mohamed youss

Pathology Report

Clinical data:

Right breast mass.

Nature of specimen:

Tru-cut biopsy, collected at 23/6/2024.

Gross examination

Multiple greyish white tissue cores up to 1.3 cm long, totally submitted.

- Sections prepared from paraffin block for immune-staining using Bench Mark ULTRA system for ER, PR, Her2, Ki67.

ER clone (1E2), PR clone (SP1), Her2 clone (4B5), & Ki67 clone (30-9).

Microscopic examination:

* Histological type: Invasive duct carcinoma.

* Grade (differentiation +nuclear pleomorphism+mitosis): (3+2+1) Grade II.

* DCIS: Focally detected (5%).

* Angiolinvasion: Could not be detected within the limits of biopsy recieved.

* Additional pathologic findings: Focal microcalcification.

* IPT (Positive control showed appropriate reactivity):

- ER: Moderate nuclear reaction in 90 % of tumor cells (score 7/8)✓

- PR: Strong nuclear reaction in 90 % of tumor cells (score 8/8)✓

- Her2: Strong complete membrane reaction in more than 10% of tumor cells (score 3+)✓

- Ki67: 15 % nuclear reaction of tumor cells.

Diagnosis:

Right breast mass, Tru-cut biopsy:

Invasive duct carcinoma, Grade II, With focal DCIS.

Verified by :

Dr.Duaa Mohamed



Patient Name : الأستاذة / منى عبد الحميد السيد إبراهيم
Patient No. : 27604141401844
Path No. : 2050/24
Sex : Female
Age : 48 Y
Referring Doc :

Request No. : 13007407
Request Date : 23/06/2024
Verification Date : 07/07/2024
Financial Category : أورام دار السلام - مياثره
Department : Out Patient
Registered by : marwa mohamed youss

Pathology Report

IPT:

- ER: Positive (score 7/8).
- PR: Positive (score 8/8).
- Her2: Positive (score 3+).
- Ki67: Positive in 15 % of tumor cells.

* Scoring system: "ER, PR"

ASCO-CAP ER/PR Test Guideline Recommendations: proportion of cells staining (0, no staining; 1, >1%; 2, between 1% and 10%; 3, between 11% and 33%; 4, between 34% and 66% and 5, between 67%-100% of the cells staining). Intensity of positive tumor cells (0, none; 1, weak, 2, intermediate; and 3, strong). Total score from 0 to 8.

* Scoring system: "Her2"

Reference: ASCO-CAP Her2 Test Guideline Recommendations, 2013. IHC 0: as defined by no staining observed or membrane staining that is incomplete and is faint/barely perceptible and within < 10% of the invasive tumor cells. IHC 1+: as defined by incomplete membrane staining that is faint/barely perceptible and within > 10% of the invasive tumor cells. IHC 2+: based on circumferential membrane staining that is incomplete and/or weak/moderate and within > 10% of the invasive tumor cells or complete and circumferential membrane staining that is intense and within < 10% of the invasive tumor cells. IHC 3+: based on circumferential membrane staining that is incomplete, intense > 10% of tumor cells.

Signature

Prof. Dr. Lobna Omar. Dr. Salma Tarek.
Dr. Esraa Magdy.

Verified by :
Dr. Duaa Mohamed

Printing Date : 08/07/2024 10:30:06

Page 2 of 3

Printing By : Mrs. Mayada Hegazy

غرفة رقم (4) - الدور الأول - مبنى رقم (987) - كورنيش النيل - مصر القديمة - القاهرة - مصر
Room No. (4) - First Floor - Building No. 987 - Nile Corniche - Misr El Qadima - Cairo, Egypt





Patient Name	: الأستاذة / مناء عبدالحميد السيد ابراهيم	Request No.	: 13000250
Patient No.	: 27604141401844	Request Date	: 26/11/2024
Path No.	: 4630/24	Verification Date	: 12/12/2024
Sex	: Female	Financial Category	: اورام دار السلام - ميانره
Age	: 48 Y	Department	: Out Patient
Referring Doc :		Registered by	: .marwa mohamed youss

Pathology Report

Clinical Data: Bilateral breast cancer post NACT

Nature of the specimen: Left breast & Left axilla (MRM)&right BCS&ALND

Gross Examination:

- Procedure: Left MRM

measured 24x18x4 cm with covering skin ellipse measured 20x14 cm .

- Localization: UOQ

- Tumor extent : Aclipped greyish white tumour bed site

- ✓ Size: 2.5 x2.5 x2.5 cm . PT2

- Skin involvement: Nipple & areola were unremarkable grossly .

- Distance from margins: 2 cm away from deep margin , 2 cm away from the skin

- Axilla :Fibrofatty tissue piece measured 6x4x2.5 cm entangling 14 nodules up to 2.5x2 cm

- Procedure: Right BCS

Fibrofatty tissue piece measured 8x6x3 cm with covering skin ellipse measured 3.5x2 cm .

- Tumor extent : A greyish white tumour bed site

- Size: 2.5x1.5x1 cm . PT2

- Skin involvement: Unremarkable grossly .

- Distance from margins: 0.4 cm away from least margin

- Extramargin :Fibrofatty tissue piece measured 5.5x4.5x2 cm

- Axilla:Fibrofatty tissue piece measured 8x6x2 cm entangling 9 nodules up to 2.5x2 cm

- Microscopic examination:

Left side :

- Histological type: Invasive duct carcinoma (Actual tumour size 2.5x2.5 cm , Cellularity 20%)

- Grade (differentiation+ nuclear pleomorphism + mitosis): G II(3+2+1)

- Ductal carcinoma in situ: Focal (2%)

Verified by :

Dr.Heba Hasan





Patient Name	: الأستاذة / مناء عبدالحميد السيد ابراهيم	Request No.	: 13000250
Patient No.	: 27604141401844	Request Date	: 26/11/2024
Path No.	: 4630/24	Verification Date	: 12/12/2024
Sex	: Female	Financial Category	: اورام دار السلام - ميانره
Age	: 48 Y	Department	: Out Patient
Referring Doc :		Registered by	: .marwa mohamed youss

Pathology Report

- Skin involvement: Free nipple and areola
- Lymph node involvement: Free L.Ns (0/14)
- Resection Margins: Free margins
- Histologic response to therapy: Pathologic partial response
- Right side :
- Histological type: Invasive duct carcinoma (Cellularity 80%)
- Grade (differentiation+ nuclear pleomorphism + mitosis): G II(3+2+1)
- Ductal carcinoma in situ: Extensive (25%)
- Skin involvement: Free
- Resection margins: Free margins
- Lymph nodes: Free (0/8)
- Histologic response to therapy: Pathologic partial response

Diagnosis:

Left MRM (post NACT) :

Invasive duct carcinoma grade II (Actual tumour size 2.5x2.5cm)

- Free margins
- Free nipple and areola
- Free L.Ns (0/14)
- Pathologic partial response
- Stage : ypT2 , ypN0
- RCB : 1.834 , RCB class II

Right BCS (post NACT) :

Invasive duct carcinoma grade II with extensive DCIS

- Free margins
- Free lymph nodes (0/8)
- Pathologic partial response (PPR)
- Stage : ypT2,ypN0

Verified by :

Dr.Heba Hasan





Patient Name	: الأستاذة / مناء عبدالحميد السيد ابراهيم	Request No.	: 13000250
Patient No.	: 27604141401844	Request Date	: 26/11/2024
Path No.	: 4630/24	Verification Date	: 12/12/2024
Sex	: Female	Financial Category	: اورام دار السلام - مياطرة
Age	: 48 Y	Department	: Out Patient
Referring Doc :		Registered by	: marwa mohamed youss

Pathology Report

- RCB : 2.124 , RCB class II

Signature

Dr. Rana Fathy

Dr.Wala Ghoneim

Verified by :

Dr.Heba Hasan

Printing Date : 16/12/2024 11:10:05

Page 3 of 3

Printing By : Mrs.Mayada Hegazy



غرفة رقم (4) - الدور الأول - مبنى رقم (987) - كورنيش النيل - مصر القديمة - القاهرة - مصر
Room No. (4) - First Floor-Building No. 987- Nile Corniche - Misr El Qadema - Cairo, Egypt



Total DLP (mGy.cm):

Patient Name: Sanaa Abdel Hameed Al Sayed Ibrahim	Date : 06/06/2024
Exam : C.T CHEST	Age : 48 Year(s)
Medical ID: 1825/2024	Pat. ID: 53936

NON CONTRAST MULTI-SLICE CT SCAN OF THE CHEST, ABDOMEN, AND PELVIS: -

Findings:

I Chest:-

- Right axillary level I enlarged lymph nodes the largest measures about 25x11 mm.
- Calcified left axillary lymph node measures 5.5 mm.
- No sizable pulmonary nodules, masses, areas of consolidation or cavitary lesions.
- No sizable hilar or mediastinal lymph nodes.
- No evidence of pleural effusion, pleural thickening or masses seen.
- Normal cardiac size and shape with no gross abnormality of the cardiac chambers. No pericardial effusion detected.
- Normal CT appearance of the thoracic aorta and the great vessels.
- Right tracheal multiple diverticulae are seen.

II Abdomen & pelvis:

- The liver is of enlarged with homogenous CT texture. No focal lesions or contour irregularities.
- No intra-hepatic or extra-hepatic biliary radicles dilatation.
- Clips is seen in the gall bladder fossa
- Normal size & parenchymal texture of the spleen with no focal lesions seen.
- Normal size, parenchymal thickness & density of both kidneys with no stones or back-pressure changes.



Total DLP (mGy.cm):

Patient Name: Sanaa Abdel Hameed Al Sayed Ibrahim	Date : 06/06/2024
Exam : C.T CHEST	Age : 48 Year(s)
Medical ID: 1825/2024	Pat. ID: 53936

- Normal appearance of the pancreas, aorta, I.V.C and both suprarenals.
- Smooth filling of the urinary bladder with no filling defects or diverticular outpouching.
- Normal appearance of the other pelvic organs.
- No abdominal or pelvic masses or collections.
- Skeletal examination shows:
 - D2 and D4 sclerotic bone lesions are seen.
 - Bilateral sacroiliitis.
 - Dorsolumbar spondylotic changes.
 - L5/S1 1st degree lytic spondylolithesis.

Opinion:

- Right axillary enlarged lymph nodes.
- D2 and D4 sclerotic bone lesions, for bone scan correlation.
- No hepatic or pulmonary metastatic deposits.
- Previous cholecystectomy.

Signature Dr. Mai Salem
10/06/2024 2:17 PM

Dr. Reham Anwar, FEBR, MD



Patient : Sanaa Abdel Hameed El Sayed

Date: 29/6/2024

^{99m}Tc -MDP BONE SCAN

Desired information: *skeletal surveying to detect multiple lesions.*

Technique: Anterior and posterior whole-body scan performed 2 hours after I.V administration of 20 mCi ^{99m}Tc -MDP:

Report:

- Abnormal heterogenous radiotracer uptakes are seen opposite the spine , more advanced at the lumbar vertebrae , likely of degenerative changes .
- No definite hot spot that accounts for osseous deposits could be detected all over the surveyed skeleton.
- Osteoarthritic changes are seen at both shoulders , both knees .
- Both kidneys are normally seen.

Conclusion:

The surveyed skeleton is free of any active osseous lesions.

Thanks for referral

Nuclear Medicine Unit

DR. Huda Fathy, MD

DR/ Mohamed Emam



Name: Sanaa abdel hamiod **Date:** 10-7-20214

BILATERAL BREAST ULTRASOUND GUIDED CLIP LOCALIZATION:

CLINICAL SUMMARY:

Bilateral invasive ducts carcinoma

TECHNIQUE:

Under complete sterile conditions, 2ml of local anaesthesia were administered at the sites of concern in the both breast.

Right breast :one clip marker was inserted within the centre of the mass, at 4 o'clock

Left breast two clips marker were inserted to bracketing lesions and unhealthy parenchyma seen from 3 o'clock to 8 o'clock ,the first clip inserted at outer lesion seen at 3 o'clock other at 8 o'clock

Post procedure ML and CC views were done to confirm.

Left breast



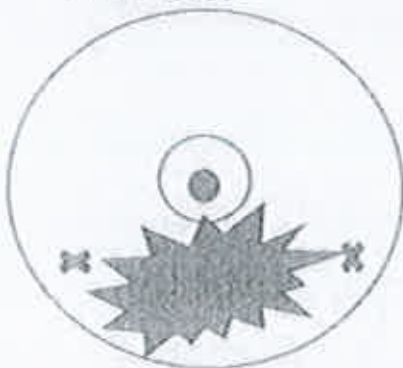

Best regards,
Dr. Marwa M.Hassan

Right breast

