



جوستاف روسي انترناشيونال - مصر (EPE) * طلب علاج أول مرة / متردد

إسم المريض ربيعاً : عيبر كامل جابر احمد
المحافظة : القاهرة الحي / المدينة : حلوان
رقم البطاقة : 27904130102261 رقم التليفون : 01148267668
العنوان : القاهرة حلوان
العمر (تاريخ الميلاد) : 13-04-1979 المهنة : ربه منزل
تاريخ تسجيل الإستمارة : 25-09-2026

الإقرار

أقر انا الموقع أدناه انني لا اتمتع باي نظام علاج مثل :- التأمين الصحي-القوات المسلحة-الشرطة-الهيئات-المؤسسات او اي نظام يتعارض مع نظام العلاج علي نفقة الدولة- وسوف اتحمل كافة نفقات العلاج في حالة ثبوت غير ذلك
الإحصائي الاجتماعي
التوقيع: (-----) المقرر بما فيه
التوقيع: (-----)

التشخيص الإكلينيكي : سرطان بالثدي (مبادرة)
نتائج الأبحاث : (مرفق)
التشخيص النهائي : سرطان بالثدي (مبادرة)
خطة العلاج : أبحاث أورام ماموجرام وسونار علي الثديين [10888] قسم العلاج : الاورام
التعليق على التشخيص : -----

تقرير اللجنة الثلاثية المتخصصة

الاسم: د/محمد كيلاني
الاسم: د/ندى حسن
الاسم: د/نرمين رمضان
الوظيفة: -----
الوظيفة: -----
الوظيفة: -----
التوقيع: -----
التوقيع: -----
التوقيع: -----
أطلعت اللجنة علي لائحة العلاج الخاصة بالمجالس وتلتزم جهة العلاج بلائحة المجالس الطبية. كما تقرر اللجنة بان البيانات المدونة في هذا النموذج صحيحة.
تعتمد صحة البيانات المرفقة
رئيس اللجنة ومدير المستشفى.
تعهد المستشفى أن لا يتم تنفيذ القرار إلا بعد مراجعة الملف الطبي للمريض وإعادة مناظرة المريض بالمستشفى قبل الصرف.

أعضاء اللجنة

د. / د. / د. / د. / د. / د. / د. / د. / د. / د.

قرار اللجنة

التشخيص النهائي :
خطة العلاج :
المستشفى :
جهة العلاج :
ملاحظات :
قسم :
نفقات :
ملاحظات :

ختم
شعار الجمهورية

مدير عام
مديرية الشؤون الصحية

رئيس
المجلس الطبي المتخصص

--

Name: عبير كامل جابر احمد National ID: 27904130102261	

--	---

تقرير طبي

السيد
تحية طبية وبعد,,

إيماء للطلب المقدم من	بشأن تقرير طبي للمريض
بقسم:	رقم طبي:

نتشرف بان نوضح فيما يلي تقريرنا عن حالته
--

تاريخ وساعة الدخول : -- --:-- yyyy-mm-dd	تاريخ وساعة الخروج : PM 01:17 05-07-2026
---	---

وبعد الكشف والفحوصات والمتابعة وجد انه
--

المریضة تعاني من ورم غير حميد بالثدى و تحتاج الي Mammography and breast ultrasound
--

التاريخ : 05-07-2026	الوقت : -- --:--
	الطبيب المعالج : د/شيماء لاشين

جمهورية مصر العربية
بطاقة تحقيق الشخصية

عبيد
كامل جابر احمد
٢٢ ش الشهيد
حنوان - القاهرة

١٩٧٩/٠٤/٢١
٢٧٩.٠٤١٣.٠١.٢٢٦١
L17094627

د م
اش

٢٠٢٥/٠٨/٢١ ٢٧٩.٠٤١٣.٠١.٢٢٦١
بكالوريوس تجارة وإدارة أعمال
أنثى
المسيد رمضان عبدالنبي البسوقي
البطاقة سارية حتى ٢٠٢٢/٠٨/٢٠

١



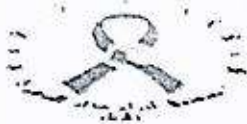

Presidential Program for Women's Health
Ministry of Health and Population

البرنامج الرئاسي لصحة المرأة
وزارة الصحة والسكان



MDT form

A-Patient ID:

1- Name : عبيد كامل جابر احمد

Sex:

3- Medical number:
Female

83267319

Old Med :

Old Med

934-2025

2-ID number: 27904130102261

Patient Age : 46 Y



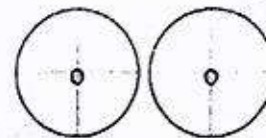

Family history

Family history

Phone

Phone

BMI

BMI

REASON OF MDT

REASON OF MDT
NEW

marital status

Marital status

NRS Score

NRS Score

GROUP

GROUP

Date of MDT

Date of MDT

2025-04-06 ☐

Co morbidity

Co morbidity

Menopausal
status

Menopausal status

Initial STAGE

Line of STAGE

Clinical data

Breast Imaging :

Mets Workup :

BX IDC	ER	PR	Her 2 Neu	SISH	KI67
BX COMMENT	ER COMMENT 80%	PR COMMENT 60%	Her 2 Neu COMMENT +ve	SISH COMMENT	20-30%

T	N	M
---	---	---

Sonomammography

PATIENT HISTORY

rt breast cancer with large axillary LN involment (morev than 5cm) ER 80+VE PR 60%+ve
HER2 -ve KI67% 20-30%

pet ct:free

neoadj cth:DD adriamycin, cyclophosphamide followed by 12 wks of taxol last 5/2024 in UAE
she under went rt lumpectomy+axillary LN clearance 6/2024 YPT2N2 LN 6/12-->RTH-->letrazole
+zoladex+abemaciclib

MDT OUTCOME & PLAN

MDT OUTCOME & PLAN

FOR AI + ZOLADEX + ZOMETA Q 6 MONTH

SIGNATURE

MEDICAL ONCOLOGY	MEDICAL ONCOLOGY د/ هادي عكرت	RADIOLOGY	RADIOLOGY د/ هادي عكرت
SURGERY	SURGERY	PATHOLOGY	PATHOLOGY
Psychiatric	Psychiatric	Nutrition	Nutrition

Patient Name: ABIR KAMEL GABER AHMED
Emirates ID: 784-1979-9087506-0

EPI Number: EPI08-326-102
Mobile Number: 050-782-5287

Order Details:

Order Name: Surgical Pathology Final Report
Order Category: Laboratory
Activity Type:
Physician Name: Alsalam, Suhail
Performend Lab:
Lab Result Date: 01-01-1900 00:00:00

Laboratory Details:

Laboratory Details:

Clinical Information

History clinical History: right breast cancer. cT2N1. post neoadjuvant chemo
Clinical Diagnosis: right breast cancer. cT2N1.
post neoadjuvant chemo

Diagnosis

A. Labeled as right breast lump 12:00Residual invasive ductal carcinoma (NOS) with mucinous carcinoma, grade 2 The excisional margins are freeInvasive Carcinoma is seen 1.6 mm close to medial margin and 0.6mm from anterior margin.
B. Labeled as right axillary contentOne mass of matted lymph node positive for metastatic carcinoma5 out of 12 lymph nodes involved by metastatic carcinomaC. Labeled as medial marginFibrofatty tissue.No malignancy in the examined materialD. Labeled as lateral marginFibrofatty tissue.No malignancy in the examined materialE. Labeled as posterior marginFibrofatty tissue.No malignancy in the examined materialCommentPlease, correlate clinically and radiologically

Gross Description

A. Specimen is received in formalin labeled with patient's name, MRN and unit number. Container is additionally labeled as right breast lump 12:00 Markedly short sutures Lillian long suture laterally.The cold ischemic time is 30 minutes. It consists of a lumpectomy specimen measuring 7 x 4 x 4.5 cm (SI, ML, AP respectively). The specimen is inked differentially as superior -orange, inferior -red, medial -green, lateral -blue, posterior - black, and anterior - yellow. The specimen is then serially sliced along the anterior posterior surface into 12 slices numbered from superior to inferior end. A gray-white infiltrative tumor is seen from slices 2-8 measuring 3.2 x 2 x 1.5 cm (SI, ML, AP respectively) cm. Distance from margins grossly is: Grossly abutting the medial surface, 0.5 cm from lateral, 1 cm from anterior and 1.5 cm from posterior margins. Representative sections are submitted in 24 cassettes..Block keepA 1?2 superior margin, A3?4 inferior marginA5-6 slice #2 bisected and all submittedA7?9 slice #3 all submittedA10?12 slice #4 also admittedA 13?15/#5 he was admittedA 16?18, A 19 ?21, A 22?24 slice #6, 7, 8 trisected and all submitted (respectively).B. Specimen is received in formalin labeled with patient's name, MRN and unit number. Container is additionally labeled as right axillary content.Specimen consists of 3 fragments of fatty tissue in aggregate measuring 7 x 5 x 3 cm. Multiple lymph nodes isolated along with a large mass of matted lymph nodes. The largest mass measures 6 x 4.5 x 2.7 cm. Cut surface of this



Patient Name: Abeer Kamel Gaber Ahmed	Date: 29/04/2025
Exam: C.T CHEST	Age: 46 Year(s)
Medical ID: 934/2025	Pat. ID: 99222

NON-CONTRAST MULTI-SLICE CT SCAN OF THE CHEST, ABDOMEN AND PELVIS:

- Reported case of breast cancer with no available data.

I Chest:

- Evidence of right breast operative intervention showing 12 o'clock cystic lesion with related metallic clips it measures 6.3 X 4 cm.
- Right axillary scarring with prominent nodular structures.
- Middle lobe subpleural reticulation with reduced right hemithoracic volume and ipsilateral cardiac shift.
- Left breast UIQ irregular lesion measuring 1.3 X 2 cm.
- Left upper lobe 2 mm pulmonary nodule mostly non specific.
- No CT evidence of pathological mediastinal lymph node enlargement.
- No pleural or pericardial collection, pleural thickening or masses.
- No cardiac gross enlargement.

II Abdomen & pelvis:

- The liver is enlarged showing homogenous parenchymal attenuation. No sizable focal lesions on non-contrast basis.
- No intra-hepatic or extra-hepatic biliary radicles dilatation.
- Normal non contrast CT appearance of the spleen, pancreas, kidneys and suprarenals glands.
- Averagely filled urinary bladder showing no sizable diverticular outpouching.
- No pathological abdominal or pelvic lymph node enlargement.
- No ascites.
- D6 and D8 as well as left iliac wing tiny sclerotic foci.
- Element of mesentric panniculitis.

Opinion:

- Reported case of breast cancer revealed:

Dynamic Contrast Enhanced MRI Study of the Breast :

Pulse Sequences :

Pre-contrast axial T1,T2 ,STIR and Sagittal T2WIs.

Post-contrast axial VIBE and Subtraction WIs.

Indication of the examination:

47 years old female patient with history of right CBS for follow up.

Report :

- Right breast: Clear left operative bed no recurrent / residual masses.
- Post operative seroma seen measuring 8x1.5 cm.
- Left breast : known of granulomatous mastitis, showing residual cystic pockets with marginal enhancement in UIQ, UOQ, LOQ their average size was about 10x 11mm.
- Normal nipple areola complex of both breasts.
- Bilateral non specific axillary lymph.

OPINION:

- Right breast (BIRADS II).
- Left breast (BIRADS III).

Dr. HIBA NABIL

Women imaging consultant

Dynamic Contrast Enhanced MRI Study of the Breast :

Pulse Sequences :

Pre-contrast axial T1,T2 ,STIR and Sagittal T2WIs.

Post-contrast axial VIBE and Subtraction WIs.

Indication of the examination:

47 years old female patient with history of right CBS for follow up.

Report :

- Right breast: Clear left operative bed no recurrent / residual masses.
- Post operative seroma seen measuring 8x1.5 cm.
- Left breast : known of granulomatous mastitis, showing residual cystic pockets with marginal enhancement in UIQ, UOQ, LOQ their average size was about 10x 11mm.
- Normal nipple areola complex of both breasts.
- Bilateral non specific axillary lymph.

OPINION:

- Right breast (BIRADS II).
- Left breast (BIRADS III).

Dr. HIBA NABIL

Women imaging consultant

Dynamic Contrast Enhanced MRI Study of the Breast :

Pulse Sequences :

Pre-contrast axial T1,T2 ,STIR and Sagittal T2WIs.

Post-contrast axial VIBE and Subtraction WIs.

Indication of the examination:

47 years old female patient with history of right CBS for follow up.

Report :

- Right breast: Clear left operative bed no recurrent / residual masses.
- Post operative seroma seen measuring 8x1.5 cm.
- Left breast : known of granulomatous mastitis, showing residual cystic pockets with marginal enhancement in UIQ, UOQ, LOQ their average size was about 10x 11mm.
- Normal nipple areola complex of both breasts.
- Bilateral non specific axillary lymph.

OPINION:

- Right breast (BIRADS II).
- Left breast (BIRADS III).

Dr. HIBA NABIL

Women imaging consultant

Dynamic Contrast Enhanced MRI Study of the Breast :

Pulse Sequences :

Pre-contrast axial T1,T2 ,STIR and Sagittal T2WIs.

Post-contrast axial VIBE and Subtraction WIs.

Indication of the examination:

47 years old female patient with history of right CBS for follow up.

Report :

- Right breast: Clear left operative bed no recurrent / residual masses.
- Post operative seroma seen measuring 8x1.5 cm.
- Left breast : known of granulomatous mastitis, showing residual cystic pockets with marginal enhancement in UIQ, UOQ, LOQ their average size was about 10x 11mm.
- Normal nipple areola complex of both breasts.
- Bilateral non specific axillary lymph.

OPINION:

- Right breast (BIRADS II).
- Left breast (BIRADS III).

Dr. HIBA NABIL

Women imaging consultant

13/09/2026

التاريخ:

Dynamic Contrast Enhanced MRI Study of the Breast :

Pulse Sequences :

Pre-contrast axial T1,T2 ,STIR and Sagittal T2WIs.

Post-contrast axial VIBE and Subtraction WIs.

Indication of the examination:

47 years old female patient with history of right CBS for follow up.

Report :

- Right breast: Clear left operative bed no recurrent / residual masses.
- Post operative seroma seen measuring **8x1.5 cm.**
- Left breast : known of granulomatous mastitis, showing residual cystic pockets with marginal enhancement in UIQ, UOQ, LOQ their average size was about 10x 11mm.
- Normal nipple areola complex of both breasts.
- Bilateral non specific axillary lymph.

OPINION:

- Right breast (BIRADS II).
- Left breast (BIRADS III).

Dr. HIBA NABIL

Women imaging consultant