



جوستاف روسي انترناشيونال - مصر (EPE) * طلب علاج أول مرة / متردد

إسم المريض ربيعاً : صباح احمد معوض المليجي

العنوان :-

الحي / المدينة : امبابه

المحافظة : الجيزه

تاريخ تسجيل الإستماره : 26-09-2026

رقم البطاقة : 26705251700828 رقم التليفون : 01068075577

العمر (تاريخ الميلاد) : 25-05-1967 المهنة : ربه منزل

الإقرار

أقر انا الموقع أدناه انني لا اتمتع باي نظام علاج مثل :- التأمين الصحي-القوات المسلحة-الشرطة-الهيئات-المؤسسات او اي نظام يتعارض مع نظام العلاج علي نفقة الدولة- وسوف اتحمل كافة نفقات العلاج في حالة ثبوت غير ذلك

الإخصائي الاجتماعي : _____

المقرر بما فيه : _____

التوقيع : (_____)

التشخيص الإكلينيكي : سرطان بالثدي (مبادرة)

نتائج الأبحاث : (مرفق)

التشخيص النهائي : سرطان بالثدي (مبادرة)

خطة العلاج : أبحاث أورام مزيد من الابحاث و الاشعات [7954] قسم العلاج : الاورام

التعليق على التشخيص : _____

تقرير اللجنة الثلاثية المتخصصة

الاسم : د/محمد كيلاني

الاسم : د/ندى حسن

الاسم : د/نرمين رمضان

الوظيفة : _____

الوظيفة : _____

الوظيفة : _____

التوقيع : _____

التوقيع : _____

التوقيع : _____

تعتمد صحة البيانات المرفقة

رئيس اللجنة ومدير

المستشفى.

أطلعت اللجنة علي لائحة العلاج الخاصة بالمجالس

وتلتزم جهة العلاج بلائحة المجالس الطبية.

كما تقرر اللجنة بأن البيانات المدونة في هذا النموذج صحيحة.

تعهد المستشفى أن لا يتم تنفيذ القرار إلا بعد مراجعة الملف الطبي للمريض وإعادة مناظرة المريض بالمستشفى قبل الصرف.

أعضاء اللجنة

د. / _____ د. / _____ د. / _____ د. / _____

قرار اللجنة

التشخيص النهائي : _____

خطة العلاج : _____

المستشفى : _____

قسم : _____

جهة العلاج : _____

نفقات : _____

ملاحظات : _____

ختم
شعار الجمهورية

مدير عام
مديرية الشؤون الصحية

رئيس
المجلس الطبي المتخصص

--

Name: صباح احمد معروض المليح National ID: 26705251700828	

---	---

تقرير طبي

السيد
تحية طبية وبعد,,

إيماء للطلب المقدم من	بشأن تقرير طبي للمريض
بقسم:	رقم طبي:

نتشرف بان نوضح فيما يلي تقريرنا عن حالته
--

تاريخ وساعة الدخول : -- --:-- yyyy-mm-dd	تاريخ وساعة الخروج : PM 01:17 05-07-2026
---	---

وبعد الكشف والفحوصات والمتابعة وجد انه
--

المریضة تعاني من ورم غير حميد بالثدى و تحتاج الي Further investigations and imaging

التاريخ : 05-07-2026	الوقت : -- --:--
	الطبيب المعالج : د/شيماء لاشين



جمهورية مصر العربية
بطاقة تحقيق الشخصية

صباح
احمد معوض الملبجي

٦٨ ش النمر - امتداد ش الوحدة - المنيرة
امبابة - الجيزة

١٩٩٧/٠٥/٢٥

٢٠٦٧ ٠٥ ٢٥ ١٧ ٠٠٨ ٢٨

١٠٢٥١٧١٨٦

DMG

اجبات وفحوصات
شركة مصر
سونار طنز وحوش
سونار شري

٢٠٢٠/٠٩ ٢٦٧.٥٢٥١٧.٠٠٨٢٨

حاصله على دبلوم صناعي

أنثى مسلمة متزوجة

على سعيد محمد على

البطاقة سارية حتى ٢٠٢٧/٠٩/١٦

١

Name: صباح احمد معوض المليجي		GUSTAVE ROUSSY	
MR. : 1598			
Detailed Medical Report			
			السيد
تحتية طبية وبعد,,			
		إيماء للطلب المقدم من	بشأن تقرير طبي للمريض
		رقم طبي:	بقسم:
ننشرف بأن نوضح فيما يلي تقريراً عن حالته			
تاريخ وساعة الدخول :		تاريخ وساعة الخروج :	
وبعد الكشف والفحوصات والمتابعة وجد انه			
The patient with right-sided breast cancer underwent a modified radical mastectomy (MRM) following neoadjuvant chemotherapy (NACT) with aramidex for three months; subsequent treatment with zomrta was initiated after laboratory evaluation. The patient is a 58-year-old female with right breast cancer, estrogen receptor (ER) 8/8, progesterone receptor (PR) 8/8, HER2-negative. She received neoadjuvant chemotherapy consisting of 3 cycles of AC followed by 12 cycles of Taxol, after which she underwent right-sided MRM on 10 January 2026. Pathology demonstrated a partial response with 2 of 3 lymph nodes involved. Port planning was completed for placement on 24 March 2026, and adjuvant therapy with aramidex (calcium 1 × 1 × 90) and one alpha formulation has been ongoing since February 2026. The patient has completed 3 cycles of AC and 12 cycles of Taxol. The patient presented today for continuation of femara and supportive treatment for three months; breast ultrasound, abdominal/pelvic ultrasound, and chest X-ray were requested. The patient completed radiation therapy (PORT) on 19 May 2026.			
تحريراً في ,			
		التاريخ : 20-09-2026	الوقت :
		Ali Adel	الطبيب المعالج :
يعتمد ,			

MDT FORM

30 / 12 / 2025 G

Name	صباح احمد معوض	MRN	صباح احمد معوض المراجعي
Age	58	ID	DOB: 1967-05-25 Female
Menopausal status	Post menopausal	Phone	MRN: 1087/2025
NRS SCORE		Marital status	
BMI		Family history	EU.05014.11.11
CO morbidity	-ve	REASON OF MDT	Singof

Clinical Data

BX:

R

ER:	PR:	HER 2:	Ki67:
8/8	8/8	ve	2+

Sonomammography:

Locally Rt breast & ipsilateral
axilla LUS

Mets/Workup:

Received NACT
X4 AC 12XWK
Taxol

Focal skin thickening
no clip - (Pine) NACT



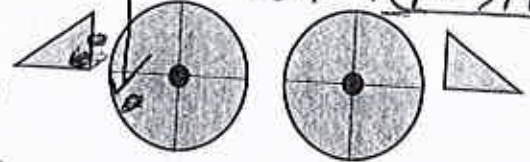

TNM

CT CAP => few bilateral
pulmonary nodules
(millimetric)

Recommendations:

BSM -> (R)

Bone scan => Free

for surgical consultation

30 / 12 / 11

MDT OUTCOME & PLAN

for Rt MRM after revision

still
*Tub
no clips

still
Focal
skin thick
noted

SIGNATURE

MEDICAL ONCOLOGY	SURGERY	RADIOLOGY	PATHOLOGY	Nutrition	Psychiatric



Patient Name : الأستاذ / صباح احمد معوض المليجي	Request No. : 13006468
Patient No. : 26705251700828	Request Date : 23/01/2025
Path No. : 323/25	Verification Date : 09/02/2025
Sex : Female	Financial Category : نفقة الدولة - اورام دار السلام
Age : 57 Y	Department : Out Patient
Referring Doc :	Registered by : .marwa mohamed youss

Pathology Report

Clinical Data: Right LOQ lesion.

Nature of Specimen: Tru cut biopsy collected at 23/1/2025 at 10.40 am.

Gross Examination:

- Multiple grayish white tissue cores up to 1 cm, totally submitted.
- Sections prepared from paraffin block for immune-staining using Bench Mark ULTRA system for ER, PR, Her2, ER clone (1E2), PR clone (SP1), Her2 clone (4B5), & Ki67 clone (30-9).

Microscopic Examination:

- * Histological type: Invasive duct carcinoma.
- * Grade (differentiation+ nuclear pleomorphism+ mitosis): (3+2+1) Grade II.
- * Duct carcinoma insitu: No DCIS.
- * Perineural invasion: No.
- * Angioinvasion: No.
- * IPT (Positive control showed appropriate reactivity):
 - ER: Strong nuclear reaction in 90% of tumor cells (score 8 /8).
 - PR: Strong nuclear reaction in 60% of tumor cells (score 7 /8).
 - Her2: No membrane reaction in the tumor cells (score 0).
 - Ki67: 21% nuclear reaction of tumor cells.

Diagnosis:

Right LOQ breast swelling, Slide revision:

Invasive duct carcinoma Grade II.

IPT :

- ER: Positive (score 8 /8).
- PR: Positive (score 7 /8).

Verified by :

DR.Menna Nabil

Printing Date : 22/02/2025 09:49:02

Page 1 of 2

Printing By : .marwa mohamed youss



غرفة رقم (4) - الدور الأول - مبنى رقم (987) - كورنيش النيل - مصر القديمة - القاهرة - مصر
Room No. (4) - First Floor-Building No. 987- Nile Corniche - Misr El Qadema - Cairo, Egypt



Patient Name : الأستاذ / صباح احمد معوض المليجي	Request No. : 13006468
Patient No. : 26705251700828	Request Date : 23/01/2025
Path No. : 323/25	Verification Date : 09/02/2025
Sex : Female	Financial Category : نفقة الدولة - اورام دار السلام
Age : 57 Y	Department : Out Patient
Referreing Doc :	Registered by : marwa mohamed youss

Pathology Report

- Her2: Negative (score 0).
- Ki67: Positive in 21% of tumor cells.

* Scoring system: "ER, PR"

ASCO-CAP ER/PR Test Guideline Recommendations: proportion of cells staining (0, no staining; 1, >1%; 2, between 1% and 10%; 3, between 11% and 33%; 4, between 34% and 66% and 5, between 67%-100% of the cells staining). Intensity of positive tumor cells (0, none; 1, weak, 2, intermediate; and 3, strong). Total score from 0 to 8.

* Scoring system: "Her2"

Reference: ASCO-CAP Her2 Test Guideline Recommendations, 2013. IHC 0: as defined by no staining observed or membrane staining that is incomplete and is faint/barely perceptible and within < 10% of the invasive tumor cells. IHC 1+: as defined by incomplete membrane staining that is faint/barely perceptible and within < 10% of the invasive tumor cells. IHC 2+: based on circumferential membrane staining that is incomplete and/or weak/moderate and within < 10% of the invasive tumor cells or complete and circumferential membrane staining that is intense and within < 10% of the invasive tumor cells. IHC 3+: based on circumferential membrane staining that is incomplete, intense < 10% of tumor cells.

Signature
Prof. Dr. Lubna Omar.
Dr. Menna Nabil.

Verified by :
DR.Menna Nabil

Printing Date : 22/02/2025 09:49:02

Page 2 of 2

Printing By : marwa mohamed youss



غرفة رقم (4) - الدور الأول - مبنى رقم (987) - كورنيش النيل - مصر القديمة - القاهرة - مصر
Room No. (4) - First Floor-Building No. 987- Nile Corniche - Misr El Qadema - Cairo, Egypt



Patient Name : الأستاذ / صباح احمد معوض المليجي	Request No. : 13006468
Patient No. : 26705251700828	Request Date : 23/01/2025
Path No. : 323/25	Verification Date : 09/02/2025
Sex : Female	Financial Category : اورام دار السلام - نفقة الدولة
Age : 57 Y	Department : Out Patient
Referring Doc :	Registered by : marwa mohamed youss

Pathology Report

Clinical Data: Right LOQ lesion.

Nature of Specimen: Tru cut biopsy collected at 23/1/2025 at 10.40 am.

Gross Examination:

- Multiple grayish white tissue cores up to 1 cm, totally submitted.
- Sections prepared from paraffin block for immune-staining using Bench Mark ULTRA system for ER, PR, Her2, ER clone (1E2), PR clone (SP1), Her2 clone (4B5), & Ki67 clone (30-9).

Microscopic Examination:

- * Histological type: Invasive duct carcinoma.
- * Grade (differentiation+ nuclear pleomorphism+ mitosis): (3+2+1) Grade II.
- * Duct carcinoma insitu: No DCIS.
- * Perineural invasion: No.
- * Angioinvasion: No.
- * IPT (Positive control showed appropriate reactivity):
 - ER: Strong nuclear reaction in 90% of tumor cells (score 8 /8).
 - PR: Strong nuclear reaction in 60% of tumor cells (score 7 /8).
 - Her2: No membrane reaction in the tumor cells (score 0).
 - Ki67: 21% nuclear reaction of tumor cells.

Diagnosis:

Right LOQ breast swelling, Slide revision:

Invasive duct carcinoma Grade II.

IPT :

- ER: Positive (score 8 /8).
- PR: Positive (score 7 /8).

Verified by :

DR.Menna Nabil

Printing Date : 22/02/2025 09:49:02

Page 1 of 2

Printing By : marwa mohamed youss



غرفة رقم (4) - الدور الأول - مبنى رقم (987) - كورنيش النيل - مصر القديمة - القاهرة - مصر
Room No. (4) - First Floor-Building No. 987- Nile Corniche - Misr El Qadema - Cairo, Egypt

Patient Name : الأستاذة / صباح احمد معوض المليجي	Request No. : 13006468
Patient No. : 26705251700828	Request Date : 23/01/2025
Path No. : 323/25	Verification Date : 09/02/2025
Sex : Female	Financial Category : نفقة الدولة - اورام دار السلام
Age : 57 Y	Department : Out Patient
Referring Doc :	Registered by : .marwa mohamed youss

Pathology Report

- Her2: Negative (score 0).
- Ki67: Positive in 21% of tumor cells.

* Scoring system: "ER, PR"

ASCO-CAP ER/PR Test Guideline Recommendations: proportion of cells staining (0, no staining; 1, >1%; 2, between 1% and 10%; 3, between 11% and 33%; 4, between 34% and 66% and 5, between 67%-100% of the cells staining). Intensity of positive tumor cells (0, none; 1, weak, 2, intermediate; and 3, strong). Total score from 0 to 8.

* Scoring system: "Her2"

Reference: ASCO-CAP Her2 Test Guideline Recommendations, 2013. IHC 0: as defined by no staining observed or membrane staining that is incomplete and is faint/barely perceptible and within < 10% of the invasive tumor cells. IHC 1+: as defined by incomplete membrane staining that is faint/barely perceptible and within < 10% of the invasive tumor cells. IHC 2+: based on circumferential membrane staining that is incomplete and/or weak/moderate and within < 10% of the invasive tumor cells or complete and circumferential membrane staining that is intense and within < 10% of the invasive tumor cells. IHC 3+: based on circumferential membrane staining that is incomplete, intense < 10% of tumor cells.

Signature

Prof. Dr. Lubna Omar.

Dr. Menna Nabil.

Verified by :

DR.Menna Nabil

Printing Date : 22/02/2025 09:49:02

Page 2 of 2

Printing By : .marwa mohamed youss



غرفة رقم (4) - الدور الأول - مبنى رقم (987) - كورنيش النيل - مصر القديمة - القاهرة - مصر
Room No. (4) - First Floor-Building No. 987- Nile Corniche - Misr El Qadema - Cairo, Egypt

Mrs. Sabah Ahmed Moawad

Date: 22/1/2025

Breast Mammography and Ultrasonography

➤ Complain: right sided palpable mass.

- Right breast shows LOQ spiculated mass lesion with corresponding hypoechoic irregular mass seen by US, showing internal vascularity by Doppler activity with surrounding small satellites as well as desmoplastic reaction, the whole area of concern measures about 5x4 cm.
- Left breast shows normal glandular pattern, with no definite solid or cystic lesions.
- Normal appearance of nipple, areola & skin.
- Right axillary suspicious LN with thickened cortex measuring 13mm.

Conclusions

- Right breast suspicious mass as described above with ipsilateral suspicious LN. BIRADS 4 for biopsy.

Dr. Sabar Mousa



Patient Name: Sabah Ahmed Moawwad	Date: 04/05/2025
Exam: C.T CHEST WITH CONTRAST	Age: 58 Year(s)
Medical ID: 1087/2025	Pat. ID: 99298

**POST-CONTRAST MULTI-SLICE CT SCAN OF THE CHEST,
ABDOMEN & PELVIS REVEALED: -**

A case with history of right breast cancer.

1. Chest:

- Irregular soft tissue mass lesion seen at right breast (rest of the breast is seen out of field of view).
- Enlarged right axillary LNs (level I&II) , largest seen at level I measuring about 3.2x2.9cm.
- Few bilateral millimetric pulmonary nodules are seen.
- Prominent subcentimetric mediastinal lymph nodes (perivascular and para tracheal).
- No evidence of pleural effusion or masses.
- Cardiomegaly is seen.
- No pericardial effusion detected.

2. Abdomen and pelvis:

- The liver is of average size with homogenous low CT texture. No focal lesions or contour irregularities.
- Patent homogenously enhancing portal vein and its main branches as well as its main tributaries.
- No intra-hepatic or extra-hepatic biliary radicles dilatation.
- The spleen is of average size with no focal lesions seen.
- Normal size, parenchymal thickness & density of both kidneys with no stones or back-pressure changes.
- Normal appearance of the pancreas, aorta, I.V.C and both suprarenals.
- Smooth filling of the urinary bladder with no filling defects or diverticular outpouching.
- No pelvi-abdominal collections.
- Multiple pelvic phleboliths are noted.

3.skeleton:

- No lytic or sclerotic bone lesions.
- Multilevel spondylo-degenerative changes seen with first L4 spondylolithesis

OPINION:

**Few bilateral millimetric pulmonary nodules for follow up
No CT evidence of hepatic or osseous depoists.**

Dr.Mona Ahmed

Prof. Menna Tallah Hanafy, M.D.

ECHO REPORT

Name: *محمد محمد*

Date: 17 / 6 / 2025

EF	54 %	55-75%	PWT	0.7	0.6-1.1cm
LVEDD	5.8	3.5-5.8cm	AO.R	2.7	2-3.7cm
LVESD		2-4cm	LA	4.2	2-4cm
FS		25-45%	RV		0.7-2.3cm(supine)
SWT	0.8	0.6-1.1cm	AO.CUSP		1.5-2.6cm

LV dimensions *Borderline L.V int dimension*

LV wall thickness *normal*

LV diastolic function *D.D grade I*

SWMA *Mild Global Hypokinesia*

LA and Ao root dimensions *Dilated L.A*

Mitral Valve *Mild TR*

Aortic valve *normal*

Tricuspid valve *Mild TR*

Pulmonary valve *normal*

Right side and systolic function *normal*

Intracardiac masses and effusion *normal*

Borderline L.V systolic function

EF = 54 % Biphasic Simpson's method

So SS I. Eye Balling

Dr / Mina Adel

[Signature]