



جوستاف روسي انترناشيونال - مصر (EPE) * طلب علاج أول مرة / متكرر

إسم المريض ربيعاً : إيريني واصف ابراهيم واصف

المحافظة : القاهرة الحي / المدينة : خمسة عشر مايو العنوان : القاهرة

رقم البطاقة : 28708152302281 رقم التليفون : 01184975958 تاريخ تسجيل الإستمارة : 26-09-2026

العمر (تاريخ الميلاد) : 15-08-1987 المهنة : ربه منزل

الإقرار

أقر أنا الموقع أدناه أنني لا اتمتع بأي نظام علاج مثل:- التأمين الصحي-القوات المسلحة-الشرطة-الهيئات-المؤسسات أو أي نظام يتعارض مع نظام العلاج علي نفقة الدولة- وسوف اتحمل كافة نفقات العلاج في حالة ثبوت غير ذلك

الإخصائي الاجتماعي (.....) التوقيع: (.....)

المقرر بما فيه (.....) التوقيع: (.....)

التشخيص الإكلينيكي :

نتائج الأبحاث : (مرفق)

التشخيص النهائي :

خطة العلاج : أبحاث أورام مسح ذري علي الجسم [8530] قسم العلاج :

التعليق على التشخيص :

تقرير اللجنة الثلاثية المتخصصة

الاسم : د/محمد كيلاني الوظيفة : التوقيع :
الاسم : د/ندى حسن الوظيفة : التوقيع :
الاسم : د/نرمين رمضان الوظيفة : التوقيع :

أطلعت اللجنة علي لائحة العلاج الخاصة بالمجالس وتلتزم جهة العلاج بلائحة المجالس الطبية. كما تقرر اللجنة بأن البيانات المدونة في هذا النموذج صحيحة.

تعهد المستشفى أن لا يتم تنفيذ القرار إلا بعد مراجعة الملف الطبي للمريض وإعادة مناظرة المريض بالمستشفى قبل الصرف.

أعضاء اللجنة

..... د/..... د/..... د/..... د/.....

قرار اللجنة

التشخيص النهائي :
خطة العلاج :
المستشفى : قسم :
جهة العلاج : نفقات :
ملاحظات :

ختم
شعار الجمهورية

مدير عام
مديرية الشؤون الصحية

رئيس
المجلس الطبي المتخصص

--

Name: إيرني واصف ابراهيم واصف National ID: 28708152302281	

--	---

تقرير طبي

السيد
تحية طبية وبعد,,

إيماء للطلب المقدم من	بشأن تقرير طبي للمريض
بقسم:	رقم طبي:

نتشرف بأن نوضح فيما يلي تقريراً عن حالته
--

تاريخ وساعة الدخول : -- --:-- yyyy-mm-dd	تاريخ وساعة الخروج : PM 01:17 05-07-2026
---	---

وبعد الكشف والفحوصات والمتابعة وجد أنه
--

A patient of uterine cancer for Whole-body PET/CT scan
--

التاريخ : 05-07-2026	الوقت : -- --:--
	الطبيب المعالج : د/شيماء لاشين

جمهورية مصر العربية
بطاقة تحقيق الشخصية



ابرينى

واصف ابراهيم واصف

مجاورة ١٨ - عمارة ٢ - مجموعة ٧
خمسه عشر مايو - القاهرة

١٩٨٧/٠٨



٢ ٨٧ ٠ ٨ ١٥ ٢٣ ٠ ٢٢ ٨١

LQ7766089

٢٠٢٦/٠٢ ٢٨٧٠٨١٥٢٣٠٢٢٨١

حاصله على بكالوريوس خدمه اجتماعيه



انثى مسيحية متزوجه

ميشيل عريان عبدالمسيد اسكندر

البطاقة ماريه حتى ٢٠٢٢/٠٢/٢٧



MDT FORM

Name:	Irene Wassef Ibrahim Wassef	MRN:	3695
Age:	39 Y	ID:	28708152302281
Menopausal Sta	POST	Phone:	01067358460
NRS SCORE:	0	Marital Status:	
BMI:		Family History:	
CO Morbidity:		Reason Of MDT:	

Clinical Data:

R

L

BX:
ER: PR: HER2: KI67:

Sonomammography:

Mets Workup:

History:

STAGE 3 CANCER OVARY UNDERGONE TAH BSO 11/11/2025 HIGH GRADE SEROUS CARCINOMA BOTH OVARIES WERE INFILTRATED POSITIVE OMENTAL DEPOSITS PT IS ON ADJUVANT TAXOL CARBOPLATIN ,,BRCA 1 MUTANT FOR MDT CONCERNING NEED FOR OLAPARIB

Recommendations:

MDT Outcome & Plan

To add maintenance olaparib x 2 years (if no PD on platinum chemotherapy)
From NGO



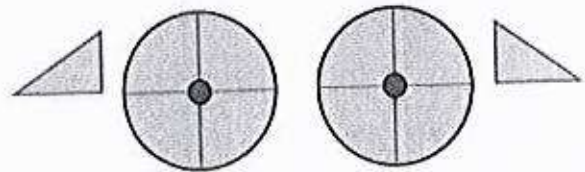

TNM

SIGNATURE

MEDICAL ONCOLOGY	SURGERY	RADIOLOGY	PATHOLOGY	Nutrition	Psychiatric
د/ خالد عبد العزيز	د/ محمد التبركي				

Name: ايريني واصف ابراهيم واصف			

MR. : 3695			
Detailed Medical Report			
			السيد
تحتية طبية وبعد,,			
		إيماء للطلب المقدم من	بشأن تقرير طبي للمريض
		رقم طبي:	بقسم:
ننشرف بأن نوضح فيما يلي تقريراً عن حالته			
تاريخ وساعة الدخول :		تاريخ وساعة الخروج :	
وبعد الكشف والفحوصات والمتابعة وجد انه			
The patient is a 38-year-old with stage 3 high-grade serous ovarian carcinoma who underwent a total abdominal hysterectomy and bilateral salpingo-oophorectomy on 11-11-2025. Post-operative chemotherapy was initiated with weekly Taxol 130 mg plus carboplatin AUC 2. The patient completed the first four cycles (W1–W4) before neutropenia prompted a one-week delay and consideration of prophylactic G-CSF. Subsequent cycles were administered as follows: W5–W6 with Neupogen 1 amp; W7 with Taxol 130 mg plus carboplatin AUC 2 and prophylactic Neupogen every two weeks; W8–W9 with the same regimen and ANC $3.65 \times 10^9/L$; W10–W12 with continued Taxol 130 mg plus carboplatin AUC 2; W13–W15 with the same regimen and monitoring of liver function, with sylimarine continued if hepatic enzymes remained elevated; W16–W18 with Taxol 130 mg plus carboplatin AUC 2, prophylactic Neupogen, and a plan to initiate olaparib for two years based on BRCA1 mutation status. The patient has also been receiving supportive care, including controloc and cetil at discharge, and has declined gastric prophylaxis or anti-emetics for liver support. Recent imaging on 27-06-2026 showed a few tiny pulmonary nodules and an L1 vertebral bony lesion; bone scan findings on 23-07-2026 indicated a small LV1 lesion likely a hemangioma rather than metastatic disease. The patient remains under consideration for ongoing olaparib therapy.			
تحريرا في ,			
		التاريخ :	21-09-2026
		الوقت :	
		الطبيب المعالج :	dina makram
يعتمد ,			

Patient Name : الأستاذ / إيريني واصف ابراهيم واصف	Request No. : 13003565
Patient No. : 28708152302281	Request Date : 23/11/2025
Path No. : SR-1685/25	Verification Date : 03/12/2025
Sex : Female	Financial Category : جوسف روسي - نفقة الدولة
Age : 38 Y	Department : Out Patient
Referring Doc :	Registered by : .marwa mohamed youss

Pathology Report

Clinical Data: Right ovarian mass with massive pelvic peritoneal nodules.
Nature of specimen: Referred blocks & slides (Total abdominal hysterectomy & bilateral salpingo-oophorectomy, Appendicectomy, Omentectomy with peritonectomy & Aspiration).

Gross Examination:
Thirty referred blocks labelled (1008099). Together with, thirty-five referred (H&E) stained slides.

Microscopic Examination:
* Procedure: Total abdominal hysterectomy & bilateral salpingo-oophorectomy, Appendicectomy, Omentectomy with peritonectomy & Aspiration.
- Primary Tumor Site: Both ovaries.
- Laterality: Bilateral.
- Histologic Grade: High grade.
- Histologic Type: High-grade carcinoma, likely serous subtype.
- Description: Sheets, acini & papillae lined by highly pleomorphic malignant epithelial cells showing hyperchromatic nuclei.
- Mitosis: 20/10 Hpfs.
- Necrosis: Focal.
- Angio-invasion: Present.
- Ovarian Surface Involvement: Identified.
- Fallopian Tubes Involvement: Both tubes are involved from outside inward.
- Uterine body: Free.
- Cervix: Free.
- Vaginal cuff: Free.
- Appendix: Infiltrated by tumor.
- Omentum & peritoneum: Positive deposits of tumor nodules.
- Cytology: Positive for malignant cells.

Verified by :
Dr.Duaa Mohamed



Patient Name :	الأستاذة / ايريني واصف ابراهيم واصف	Request No. :	13003565
Patient No. :	28708152302281	Request Date :	23/11/2025
Path No. :	SR-1685/25	Verification Date :	03/12/2025
Sex :	Female	Financial Category :	جوستاف روسي - نفقة الدولة
Age :	38 Y	Department :	Out Patient
Referring Doc :		Registered by :	marwa mohamed youss

Pathology Report

Diagnosis:

Referred blocks & slides (Total abdominal hysterectomy & bilateral salpingo-oophorectomy, Appendicectomy, Omentectomy with peritonectomy & Aspiration):

- High grade carcinoma, likely serous carcinoma, involving (Both ovaries, both tubes, appendix, peritoneum & omentum).

- Free uterine body, cervix & vaginal cuff.

- Cytology: Positive for malignant cells.

* STAGE: pT3b.

* Immunophenotyping for (PAX-8, P53, ER,) is recommended.

Signature:

Dr. Walaa Ibrahim Ghoneim.

Dr. Heba El-Shafeey.

Verified by :

Dr. Duaa Mohamed

Printing Date : 06/12/2025 09:32:10

Page 2 of 2

Printing By : Ali mostafa



غرفة رقم (4) - الدور الأول - مبنى رقم (987) - كورنيش النيل - مصر القديمة - القاهرة - مصر
Room No. (4) - First Floor-Building No. 987- Nile Corniche - Misr El Qadema - Cairo, Egypt

Patient Name	: الأمثلة / إيريني واصف ابراهيم واصف	Request No.	: 13003565
Patient No.	: 28708152302281	Request Date	: 23/11/2025
Path No.	: SR-1685/25	Verification Date	: 09/12/2025
Sex	: Female	Financial Category	: جوستاف روسي - نفقة الدولة
Age	: 38 Y	Department	: Out Patient
Referring Doc. :		IHC No.	:
		Registered by	: .marwa mohamed yousse

IMMUNOHISTOCHEMISTRY REPORT

Clinical Data: Right ovarian mass with massive pelvic peritoneal nodules.

Nature of specimen: Referred blocks & slides (Total abdominal hysterectomy & bilateral salpingo-oophorectomy, Appendicectomy, Omentectomy with peritonectomy & Aspiration).

Gross Examination:

Thirty referred blocks labelled (1008099).

Technique:

- Sections prepared from paraffin block for immune-staining using Bench Mark ULTRA system for; PAX8 clone (MRQ-50), P53 clone (Bp53-11) & ER clone (SP1).

Results:

- * IPT (Positive control showed appropriate reactivity):
- PAX-8: Shows diffuse strong positive nuclear staining in the tumor cells.
- P53: Strong diffuse positive staining, Mutant.
- ER: Weak patchy positive staining in tumor cells.

Diagnosis:

Right ovarian mass with massive pelvic peritoneal nodules, Referred blocks (Total abdominal hysterectomy & bilateral salpingo-oophorectomy, Appendicectomy, Omentectomy with peritonectomy & Aspiration):

The immunohistochemical findings (Positive PAX-8, Mutant P53 & Weakly positive ER) are in keeping with high grade serous carcinoma of mullerian origin.

Signature

Dr. Walaa Ibrahim Ghoneim.

Dr. Heba El-Shafeey.

Verified by :



Dr.

Elia Anis Ishak

M. Sc. Ph. D. Pathology - Prof. of Pathology , Cairo University
Fellow, Armed Forces Institute of Pathology , USA
Member, United States Canadian Academy of Pathology

Dr.

Shady Elia Anis

M. Sc. MD Pathology , Ass. Prof. of Pathology , Cairo University
Fellow , Mass General Hospital , Harvard , USA
Member , United States Canadian Academy of Pathology

Patient Name : ايريني واصف ابراهيم واصف

Age : 38 Y : 2 M : 2 D

Referred By Prof. Dr. : فؤاد عبد الشهيد

Clinical Diagnosis : Right ovarian mass with massive pelvic peritoneal nodules

Nature of Specimen : Total abdominal hysterectomy & bilateral salpingo-oophorectomy,
Appendicectomy, Omentectomy with peritonectomy & Aspiration

Receiving Date : 2025-11-11

Analysis ID : 1008099

Gender : Female

Patient ID : 743010

PATHOLOGY REPORT

Gross :

Three designated containers were received as:

1) Total abdominal hysterectomy & bilateral salpingo-oophorectomy specimen, Uterus measuring 6.5x6x3 cm. Endometrial thickness 0.3 cm, posterior outer surface of the uterus showed multiple nodules, the largest measured 2x2x1.5 cm. Myometrial thickness 2 cm and showed trabeculations.

Cervix 4 cm long, 3.5 cm in diameter with rubbery grayish white cut section.

Attached vaginal cuff was 1.5 cm.

RT ovary measuring 3.5x2.5x1 cm, ovarian mass measured 4x2x1.5 cm, cut section was greyish white rubbery causing disruption of ovarian capsule, right tube measured 6 cm long, showed fairly defined mass measured 12x7x4 cm, cut section was variegated greyish white yellowish.

LT ovary measuring 3x2x1 cm, ovarian mass measured 2.5x2x1 cm, cut section was greyish white rubbery causing disruption of the ovarian capsule, left tube measured 7 cm long.

Also received in the same container, Appendicectomy specimen measured 6 cm long, with 0.6 cm in diameter, maximal wall thickness was 0.3 cm, outer surface was glistening showing multiple nodules measured up to 0.8x0.8 cm.

2) Omentectomy: Specimen measured 42x8 cm, showing multiple firm nodules measured up to 1.8x1.8 cm.

Also received in the same container multiple peritoneal nodules measured up to 2x2 cm.

3) 16 cc of reddish fluid.

Microscopic :

Sections examined from the specimen (1) received revealed both ovaries showing infiltrating tumour formed of malignant epithelial cells with moderate to marked nuclear pleomorphism with scattered mitotic activity arranged in solid sheets, acini and papillae.

There is moderate desmoplasia.



عمارة رمسيس - بلوك أ - ميدان رمسيس - الدور السادس و السابع
تليفون : ٢٥٧٤٤٧٤٢ - ٢٥٧٧٣٢٥٣ - ٢٥٧٩٠٩٣٥ - ٢٥٢١٧٠٠٠١٢٨٧

Dr.

Elia Anis Ishak

M. Sc. Ph. D. Pathology - Prof. of Pathology , Cairo University
Fellow, Armed Forces Institute of Pathology , USA
Member, United States Canadian Academy of Pathology

Dr.

Shady Elia Anis

M. Sc. MD Pathology , Ass. Prof. of Pathology , Cairo University
Fellow , Mass General Hospital , Harvard , USA
Member , United States Canadian Academy of Pathology

Patient Name : إيريني واصف ابراهيم واصف

Analysis ID : 1008099

Age : 38 Y : 2 M : 2 D

Gender : Female

Referred By Prof. Dr. : فؤاد عبد الشهيد

Clinical Diagnosis : Right ovarian mass with massive pelvic peritoneal nodules

Nature of Specimen : Total abdominal hysterectomy & bilateral salpingo-oophorectomy,
Appendectomy, Omentectomy with peritonectomy & Aspiration

Receiving Date : 2025-11-11

Patient ID : 743010

PATHOLOGY REPORT

There is focal tumoural necrosis.

Ovarian capsule is disrupted.

Lympho-vascular space invasion is present.

Uterine wall revealed simple endometrial hyperplasia.

There is positive adherent peritoneal deposits.

Cervix is free.

Free vaginal cuff. The appendix is involved.

The tumor is adherent to outer surface of both tubes (right and left).

Sections examined from the specimen (2) received revealed omental tissue and peritoneal tissue positive for tumor deposits.

Cytological examination of the films and cell block prepared from the centrifugate of the fluid (3) received revealed eosinophilic proteinaceous material, red blood cells, lymphocytes, mesothelial cells and groups of cells with hyperchromatic nuclei.

Diagnosis :

Right ovarian mass with pelvic peritoneal nodules,

1) Total abdominal hysterectomy & bilateral salpingo-oophorectomy & Appendectomy, BILATERAL OVARIAN HIGH GRADE CARCINOMA LIKELY HIGH GRADE SEROUS CARCINOMA, INVOLVING BOTH TUBES FROM OUTSIDE, POSITIVE ADHERENT PERITONEUM, INVOLVED APPENDIX, FREE UTERINE WALL, FREE CERVIX, FREE VAGINAL CUFF.

2) Omentectomy with peritonectomy, POSITIVE FOR TUMOR DEPOSITS.

3) Aspiration, Cytology, POSITIVE FOR MALIGNANCY.

- TUMOR STAGE: pT3b.

- CASE FOR IMMUNOPHENOTYPING.

Prof. Dr. Shady Elia Anis

Prof. Dr. Elia Anis Ishak



Shady Elia Anis

This report is electronically signed, any alteration or modification would render it void.

عمارة رمسيس - بلوك أ - ميدان رمسيس - الدور السادس و السابع
تليفون : ٢٥٧٤٤٧٤٢ - ٢٥٧٧٣٢٥٣ - ٢٥٧٩٠٩٣٥ - ٢٥٧٩٠٥٢١٧

Name : Eriny Wassef Ibrahim Wassef

Date : 20-12-2025 11:14

Branch : Portable

Medical No. : GRI-133408

Ref.Physician Prof :

Ins.Company :

POST CONTRAST MULTI-SLICE CT SCAN OF THE CHEST WITH CORONAL RECONSTRUCTION: -

Clinical History:

- **No available history?! Metastatic work up.**

Findings:

- Clear both lung fields. No sizable pulmonary nodules, masses, areas of consolidation or cavitary lesions.
- No hilar or mediastinal lymph nodes.
- No evidence of pleural effusion, pleural thickening or masses seen.
- Normal cardiac size and shape with no gross abnormality of the cardiac chambers. No pericardial effusion detected.
- Normal CT appearance of the thoracic aorta and the great vessels.
- Normal appearance of the chest wall.

OPINION:

- **Free metastatic work up.**

MULTI-SLICE CT SCAN OF THE ABDOMEN AND PELVIS AFTER I.V. CONTRAST ADMINISTRATION: -

Findings:

- The liver is of average size with homogenous CT texture. No focal lesions or contour irregularities.
- Patent homogeneously enhancing portal vein and its main branches as well as its main tributaries.
- No intra-hepatic or extra-hepatic biliary radicles dilatation.

Name : Eriny Wassef Ibrahim Wassef

Date : 20-12-2025 11:14

Branch : Portable

Medical No. : GRI-133408

Ref.Physician Prof :

Ins.Company :

- Normal size & parenchymal texture of the spleen with no focal lesions seen.
- Normal size, parenchymal thickness & density of both kidneys with no stones or back-pressure changes.
- Normal appearance of the pancreas, aorta, I.V.C and both suprarenals.
- Smooth filling of the urinary bladder with no filling defects or diverticular outpouching.
- Uterus could not be seen likely surgically removed.
- Normal appearance of the other pelvic organs.
- No abdominal or pelvic masses or collections.
- No suspicious osseous lesions.

Opinion:

- Free metastatic work up.

Dr. Mai Shaaban MD

Dr. Mai Shaaban

Dr. Mai Shaaban

جمهورية مصر العربية
بطاقة تحقيق الشخصية

البرينى
واصف ابراهيم واصف

مجاورة ١٨ - عمارة ٢ - مجموعة ٧
خمسـة عشر مايو - القاهرة

١٩٨٧/٠٨/١٥ ٢٨٧٠٨١٥٢٣٠٢٢٨١
LQ7766089

٢٠٢٦/٠٢ ٢٨٧٠٨١٥٢٣٠٢٢٨١

حاصله على بكالوريوس خدمة اجتماعية

متزوجة مسيحية أنثى

ميشيل عريان عبدالسيد اسكندر

البطاقة مارية حتى ٢٠٢٣/٠٢/٢٧