

--

Name: ياسمين نصر زيدان السيد National ID: 28608302101161	

---	---

تقرير طبي

السيد
تحية طبية وبعد,,

إيماء للطلب المقدم من	بشأن تقرير طبي للمريض
بقسم:	رقم طبي:

نتشرف بأن نوضح فيما يلي تقريراً عن حالته
--

تاريخ وساعة الدخول : -- --:-- yyyy-mm-dd	تاريخ وساعة الخروج : PM 01:17 05-07-2026
---	---

وبعد الكشف والفحوصات والمتابعة وجد أنه
--

المریضة تعاني من ورم غير حميد بالثدي و تحتاج الي Contrast-enhanced CT Chest & abdomen and pelvis
--

التاريخ : 05-07-2026	الوقت : -- --:--
	الطبيب المعالج : د/شيماء لاشين

جمهورية مصر العربية
بطاقة تحقيق الشخصية

ياسمين
نصر زيدان السيد جاد
قرية الشويك الغربى
مركز البدرشين - الجيزة

١٩٨٦/٠٨/٢٨
٢٨٦٠٨٣٠٢١٠١١٦١
JV2729727

~~١١٠٨٩٣٩١٦٤~~

١١٠٨٩٣٩١٦٤
١١٤٦٨٤٠٧٠٨

٢٠٢٢/١٢ ٢٨٦٠٨٣٠٢١٠١١٦١
بدون عمل

انتقى
مسلمة
متروجة
حسن محمد حسن منصور
البطاقة سارية حتى ٢٠٢٩/١٢/٣٠

١



ياسمين
نصر زيان السيد جاد
قرية الشويك الغربى
مركز البدر بطنين - الجيزة

JW2729727

987. A. P. 1. 1. 1.



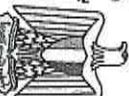

٢٠٢٢/١٢ ٢٨٦,٨٣,٢١,١٦٦١
 جون عل
 مملوكة
 حسن محمد حسن منصور
 ٢٠٢٢/١٢/٣٠ البطاقة سارية حتى





Gustave Roussy International-Egypt- Pathology Lab
جوستاف روسي الدولي للبحوث الطبية - مصر - مستشفى الجوستاف روجيه



Patient Name	ياسمين نصر زيدان السيد	Case No.	361872
Sex/Age	Female 40 Y	Patient No.	26573
Registered Date	01/9/2026 10:12:39 AM	Referred By Dr.	Interventional Radiology
Validation Date	24/9/2026 11:12:52 AM	Branch	Gustave Roussy
Reporting Date	27/9/2026 12:16:34 PM	Pathology No.	2816/26

Pathology Report

Clinical Data: Left breast mass.

Nature of Specimen: Tru-cut biopsy, collected on 1/09/2026. Cold ischemia time is 20 seconds.

Gross Examination:

Four greyish, white tissue cores, ranging in size between 1.5 cm & 2.0 cm long, totally submitted.

Technique:

- Sections prepared from paraffin block for immune-staining using Bench Mark ULTRA system for;
- ER clone (1E2), PR clone (SP1), Her2 clone (4B5), & Ki67 clone (30-9).

Microscopic examination:

- Histologic type: Invasive duct carcinoma.
- Histologic grade: 3 (differentiation 3, pleomorphism 3, mitosis 2)
- DCIS: Absent.
- Microcalcification: Absent.
- Angioinvasion: Absent.
- Perineural invasion: Absent.
- Tumor infiltrating lymphocytes (TILs): Mild

Results:

* IPT (All controls showed appropriate reactivity):

- ER: Strong nuclear reaction in 90% of tumor cells (score 8/8).
- PR: Strong nuclear reaction in 80% of tumor cells (score 8/8).
- Her2: Strong membrane staining in more than 10% of the tumor cells (score 3+)
- Ki67%: 70%.

Conclusion:

Left breast mass, Tru-cut biopsy:

- Invasive duct carcinoma, Grade 2.

IPT:

- ER: Positive (score 8/8).



مركز جوستاف روجيه الدولي للبحوث الطبية - مصر
Room No. (4) - First Floor-Building No. 987- Nile Corniche - Mistr El Qadema - Cairo, Egypt

Gustave Roussy International-Egypt- Pathology Lab
جوستاف روسي قتر زيلوئول - مصر عمل الباثولوجي

Patient Name	ياسمين نصر زيان السيد	Case No.	361872
Sex/Age	Female 40 Y	Patient No.	26573
Registered Date	01/9/2026 10:12:39 AM	Referred By Dr.	Interventional Radiology
Validation Date	24/9/2026 11:12:52 AM	Branch	Gustave Roussy
Reporting Date	27/9/2026 12:16:34 PM	Pathology No.	2816/26

- PR: Positive (score 8/8).

- Her2: Positive (score 3+)

- Ki67%: 70%.

****Scoring system: "ER, PR"**

ASCO-CAP ER/PR Test Guideline Recommendations: proportion of cells staining (0, no staining; 1, >1%; 2, between 1% and 10%; 3, between 11% and 33%; 4, between 34% and 66%; 5, between 67%-100% of the cells staining). Intensity of positive tumor cells (0, none; 1, weak; 2, intermediate; and 3, strong). Total score from 0 to 8.

**** Scoring system: "Her2"**

Reference: ASCO-CAP Her2 Test Guideline Recommendation. IHC 0 (Null): as defined by no staining observed. IHC 0+ (Ultra-low) as defined by membrane staining that is incomplete and is faint/barely perceptible and within < 10% of the invasive tumor cells. IHC 1+: as defined by incomplete membrane staining that is faint/barely perceptible and within > 10% of the invasive tumor cells.

IHC 2+: based on circumferential membrane staining that is incomplete and/or weak/moderate and within >10% of the invasive tumor cells or complete and circumferential membrane staining that is intense and within < 10% of the invasive tumor cells. IHC 3+: based on circumferential membrane staining that is complete, intense > 10% of tumor cells.

Signature

Dr. Walaa Ibrahim Ghonaim, MD.



غرفة رقم (4) - الدور الأول - مبنى رقم (987) - كورنيش النيل - مصر الطبية - القاهرة - مصر
Room No. (4) - First Floor-Building No. 987- Nile Corniche - Mistr El Qadema - Cairo, Egypt

10

511.11.71.71.71

قرية الشوبك الغربى
مركز البدريين - الجيزة

JV2729727



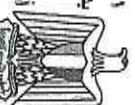

بدون عمل

إلهنا

العطاقة سارية حتى ٢٠٢٩/١٢/٣٠

100

Patient Name	ياسمين نصر زيدان السيد	Case No.	361872
Sex/Age	Female 40 Y	Patient No.	26573
Registered Date	01/9/2026 10:12:39 AM	Referred By Dr.	Interventional Radiology
Validation Date	24/9/2026 11:12:52 AM	Branch	Gustave Roussy
Reporting Date	27/9/2026 12:16:34 PM	Pathology No.	2816/26

Pathology Report

Clinical Data: Left breast mass.

Nature of Specimen: Tru-cut biopsy, collected on 1/09/2026. Cold ischemia time is 20 seconds.

Gross Examination:

Four greyish, white tissue cores, ranging in size between 1.5 cm & 2.0 cm long, totally submitted.

Technique:

- Sections prepared from paraffin block for immune-staining using Bench Mark ULTRA system for;
- ER clone (1E2), PR clone (SP1), Her2 clone (4B5), & Ki67 clone (30-9).

Microscopic examination:

- Histologic type: Invasive duct carcinoma.
- Histologic grade: 3 (differentiation 3, pleomorphism 3, mitosis 2)
- DCIS: Absent.
- Microcalcification: Absent.
- Angioinvasion: Absent.
- Perineural invasion: Absent.
- Tumor infiltrating lymphocytes (TILs): Mild

Results:

* IPT (All controls showed appropriate reactivity):

- ER: Strong nuclear reaction in 90% of tumor cells (score 8/8).
- PR: Strong nuclear reaction in 80% of tumor cells (score 8/8).
- Her2: Strong membrane staining in more than 10% of the tumor cells (score 3+)
- Ki67%: 70%.

Conclusion:

Left breast mass, Tru-cut biopsy:

- Invasive duct carcinoma, Grade 2.

IPT:

- ER: Positive (score 8/8).



Patient Name	ياسمين نصر زيان السيد	Case No.	361872
Sex/Age	Female 40 Y	Patient No.	26573
Registered Date	01/9/2026 10:12:39 AM	Referred By Dr.	Interventional Radiology
Validation Date	24/9/2026 11:12:52 AM	Branch	Gustave Roussy
Reporting Date	27/9/2026 12:16:34 PM	Pathology No.	2816/26

- PR: Positive (score 8/8).

- Her2: Positive (score 3+)

- Ki67%: 70%.

****Scoring system: "ER, PR"**

ASCO-CAP ER/PR Test Guideline Recommendations: proportion of cells staining (0, no staining; 1, >1%; 2, between 1% and 10%; 3, between 11% and 33%; 4, between 34% and 66%; 5, between 67%-100% of the cells staining). Intensity of positive tumor cells (0, none; 1, weak; 2, intermediate; and 3, strong). Total score from 0 to 8.

**** Scoring system: "Her2"**

Reference: ASCO-CAP Her2 Test Guideline Recommendation. IHC 0 (Null): as defined by no staining observed. IHC 0+ (Ultra-low) as defined by membrane staining that is incomplete and is faint/barely perceptible and within < 10% of the invasive tumor cells. IHC 1+: as defined by incomplete membrane staining that is faint/barely perceptible and within > 10% of the invasive tumor cells.

IHC 2+: based on circumferential membrane staining that is incomplete and/or weak/moderate and within >10% of the invasive tumor cells or complete and circumferential membrane staining that is intense and within < 10% of the invasive tumor cells. IHC 3+: based on circumferential membrane staining that is complete, intense > 10% of tumor cells.

Signature

Dr. Walaa Ibrahim Ghonaim, MD.

