



جوستاف روسي انترناشيونال - مصر (EPE) * طلب علاج أول مرة / متردد

إسم المريض ربيعاً : هويدا فاروق عبدالحكيم الليثي

العنوان : +++

المحافظة : القاهرة

رقم البطاقة : 26303190103146

رقم التليفون : 01003077336

العمر (تاريخ الميلاد) : 19-03-1963 المهنة : ربه منزل

الإقرار

أقر أنا الموقع أدناه أنني لا اتمتع بأي نظام علاج مثل:- التأمين الصحي-القوات المسلحة-الشرطة-الهيئات-المؤسسات أو أي نظام يتعارض مع نظام العلاج علي نفقة الدولة- وسوف اتحمل كافة نفقات العلاج في حالة ثبوت غير ذلك

الإحصائي الاجتماعي (.....) التوقيع: (.....)

المقرر بما فيه (.....) التوقيع: (.....)

التشخيص الإكلينيكي : سرطان بالثدي (مبادرة)

نتائج الأبحاث : (مرفق)

التشخيص النهائي : سرطان بالثدي (مبادرة)

خطة العلاج : أبحاث أورام مزيد من الأبحاث و الاشعات [7954] قسم العلاج : الاورام

التعليق على التشخيص :

تقرير اللجنة الثلاثية المتخصصة

الاسم: د/محمد كيلاني الوظيفة: التوقيع:
 الاسم: د/ندى حسن الوظيفة: التوقيع:
 الاسم: د/نرمين رمضان الوظيفة: التوقيع:
 أطلعت اللجنة علي لائحة العلاج الخاصة بالمجالس وتلتزم جهة العلاج بلائحة المجالس الطبية. كما تقرر اللجنة بأن البيانات المدونة فى هذا النموذج صحيحة.

تعهد المستشفى أن لا يتم تنفيذ القرار إلا بعد مراجعة الملف الطبي للمريض وإعادة مناظرة المريض بالمستشفى قبل الصرف.

أعضاء اللجنة

..... /د. /..... /د. /..... /د.

قرار اللجنة

التشخيص النهائي :
 خطة العلاج :
 المستشفى :
 قسم :
 نفقات :
 ملاحظات :

ختم
شعار الجمهورية

مدير عام
مديرية الشؤون الصحية

رئيس
المجلس الطبي المتخصص

--

Name: هويدا فاروق عبدالحكيم اللش National ID: 26303190103146	

---	---

تقرير طبي

السيد
تحية طبية وبعد,,

إيماء للطلب المقدم من	بشأن تقرير طبي للمريض
بقسم:	رقم طبي:

نتشرف بان نوضح فيما يلي تقريرنا عن حالته
--

تاريخ وساعة الدخول : -- --:-- yyyy-mm-dd	تاريخ وساعة الخروج : PM 01:17 05-07-2026
---	---

وبعد الكشف والفحوصات والمتابعة وجد انه
--

المریضة تعاني من ورم غير حمید بالثدي و تحتاج الي Further investigations and imaging

التاريخ : 05-07-2026	الوقت : -- --:--
	الطبيب المعالج : د/شيماء لاشين

جمهورية مصر العربية
بطاقة تحقيق الشخصية

هويدا
فاروق عبد الحكيم الليثي
٤٤ ح النوبى - الرومى
الموسكى - القاهرة

١٩٦٣/٠٣ ٢٦٣٠٣١٩٠١٠٣١٤٦

LA1870953

Dms
و ناربطة صوتي

٢٠٢٥/٠٢ ٢٦٣٠٣١٩٠١٠٣١٤٦

حاصلة على دبلومة تجارة
أنثى
مسلمة
متزوجة
عادل محمد بيومي محمد على
البطاقة سارية حتى ٢٠٢٢/٠٢/١٥

١



Presidential Program for Women's Health
Ministry of Health and Population

البرنامج الرئاسي لصحة المرأة
وزارة الصحة والسكان



A-Patient ID:

1- Name : هويدا فاروق عبدالحكيم اللبشي

Sex:

MDT form

3- Medical number:
Female

83139147

Old Med :

Old Med :

1550-2023

2-ID number: 26303190103146

Patient Age : 61 Y

MDT



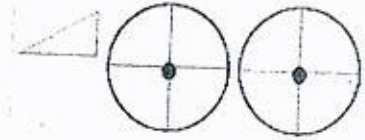

Family history

Family History

Phone

Phone

01068848255

BMI

BMI

REASON OF MDT

REASON OF MDT
POST OPERATIVE

marital status

Marital Status

NRS Score

NRS Score

GROUP

GROUP
A

Date of MDT

Date of MDT

Co morbidity

Co Morbidity
htnMenopausal
statusMenopausal Status
POSTMENOPAUSAL

Initial STAGE

Initial STAGE

02/12/2023

Clinical data					
Breast Imaging :			Mets Workup :		
			free		
BX IDC BX COMMENT: gll with focal DCIS	ER 8/8 ER COMMENT:	PR 5/6 PR COMMENT:	Her 2 Neu 3 Her 2 Neu COMMENT:	SISH SISH COMMENT:	Ki67 25
T 4	N 1	M 0			
Sonomammography					
RT UOQ MALIGANT LOOKING MASS LESION BIRADS5 ABOUT 4.7X9.5 CM					
PATIENT HISTORY					
PT received taxol/carbo x 6 cycles+phesgo x 3 with good clinical response					
RT MRM:					
free margins					
LN 0/19					
MDT OUTCOME & PLAN					
FOR ADJUVANT PHESGO FOR 12 CYCLES , PORT, AI FOR 5 YEARS					
DEXA SCAN					

SIGNATURE			
MEDICAL ONCOLOGY	MEDICAL ONCOLOGY د/ هاجر الخواوي	RADIOLOGY	RADIOLOGY د/ شادن محمود
SURGERY	SURGERY	PATHOLOGY	PATHOLOGY
Psychiatric	Psychiatric	Nutrition	Nutrition



Patient Name : الأستاذة / هويدا فاروق عبد الحكيم	Request No. : 13006787
Patient No. : 26303190103146	Request Date : 11/04/2023
Path No. : 1125/23	Verification Date : 30/04/2023
Sex : Female	Financial Category : مبادره - اورام دار السلام
Age : 59 Y	Department : Out Patient
Referring Doc :	Registered by : .marwa mohamed youss

Pathology Report

(Amended Report)

CLINICAL DATA

Right breast mass

NATURE OF SPECIMEN

Tru cut biopsy, collected at 10/4/2023, 10:30 am

GROSS EXAMINATION

Multiple(4) grayish white tissue cores up to 1 cm, totally submitted.

IHC technique: Sections prepared from paraffin block for immune-staining using Bench Mark ULTRA system for ER, PR, HER2, ER clone (1E2), PR clone (SP1), HER-2 clone (4B5), & Ki67 clone (30-9).

MICROSCOPIC EXAMINATION

- * Histological type: Invasive duct carcinoma
- * Grade (differentiation +nuclear pleomorphism+ mitosis): (3+2+2) Grade II
- * DCIS: Focal
- * Angioinvasion: Couldn't be detected in the received biopsy
- * Perineural invasion: No
- * IPT (Positive control showed appropriate reactivity) :
- * ER: Strong nuclear reaction in 90% tumor cells (Allred score 8/8)
- * PR: Strong nuclear reaction in 15% tumor cells (Allred score 6/8)
- * HER2: Strong complete membrane reaction in of tumor cells (score +3)
- * Ki 67: 35 % nuclear reaction of tumor cells

DIAGNOSIS

Verified by :

Dr.Heba Hasan

Printing Date : 17/05/2023 11:46:09

Page 1 of 2

Printing By : .marwa mohamed youss



Presidential Initiative for Women's Health - Pathology Lab
المبادرة الرئاسية لصحة المرأة - معمل الباثولوجي

Patient Name	: الأستاذة / هويدا فاروق عبد الحكيم	Request No.	: 13006787
Patient No.	: 26303190103146	Request Date	: 11/04/2023
Path No.	: 1125/23	Verification Date	: 30/04/2023
Sex	: Female	Financial Category	: مبادره - اورام ناز السلام
Age	: 59 Y	Department	: Out Patient
Referreing Doc :		Registered by	: .marwa mohamed youss

Pathology Report

Right breast mass, Tru cut biopsy:
Invasive duct carcinoma, Grade II with focal DCIS

IPT:

- * ER: Positive (score 8/8).
- * PR: Positive (score 6/8).
- * HER2: Positive (score +3).
- * Ki67: Positive in 35% of tumor cells.

Signature
Prof. Dr. Amal hareedy
Dr. Israa Magdy

Verified by :
Dr. Heba Hasan

Printing Date : 17/05/2023 11:46:09

Page 2 of 2

Printing By : .marwa mohamed youss



Patient Name	: الأستاذة / هويدا فاروق عبد الحكيم	Request No.	: 13002774
Patient No.	: 26303190103146	Request Date	: 13/11/2023
Path No.	: 4007/23	Verification Date	: 22/11/2023
Sex	: Female	Financial Category	: أورام دار السلام - مبادره
Age	: 59 Y	Department	: Out Patient
Referring Doc :		Registered by	: Ali mostafa

Pathology Report

Data: Right breast cancer (post NACT) .

Nature of the specimen: Right MRM

Gross Examination:

- Procedure: Right MRM measured 25x20x5 cm with covering skin ellipse measured 20x17cm & attached axilla 9x7 cm .
- Tumor extent : A greyish ruberry white tumour bed site
- Size: 3x3 cm .
- Skin involvement: Nipple & areola were unremarkable grossly .
- Distance from margins: 4 cm away from deep margin , 1.5 cm away from the skin .
- Lymph nodes number and size: 19 L.Ns up to 1.5x1 cm .

Microscopic examination:

- Histological type: No residual viable tumor tissue detected.
- Ductal carcinoma in situ: No.
- Skin involvement: Free nipple and areola.
- Lymph node involvement: Free L.Ns (0/19), some lymph nodes showed therapy changes.
- Resection Margins: Free deep margin.
- Histologic response to therapy: Pathologic Complete response.
- Additional pathological findings: Microcalcification.

Diagnosis:

Right MRM (post NACT) :

- No residual viable tumor tissue detected.
- Free margins.
- Free nipple and areola.
- Free L.Ns (0/19).

Verified by :

DR.Menna Nabil





Patient Name	: الأستاذة / هويدا فاروق عبد الحكيم	Request No.	: 13002774
Patient No.	: 26303190103146	Request Date	: 13/11/2023
Path No.	: 4007/23	Verification Date	: 22/11/2023
Sex	: Female	Financial Category	: اورام دار السلام - مبادره
Age	: 59 Y	Department	: Out Patient
Referring Doc :		Registered by	: Ali mostafa

Pathology Report

- Pathologic Complete Response to therapy.
- Stage : ypT0 , ypN0.

Prof. Dr. Lubna Omar.
Dr. Menna Nabil.

Verified by :
DR.Menna Nabil





Patient Name: Howaida Farouk Abdel Hakeem Al Leithy	Date : 15/10/2023
Exam : MAMMOGRAPHY BOTH	Age : 60 Year(s)
Medical ID: 1550/2023	Pat. ID: 32474

Combined bilateral breast mammography and complementary ultrasound

Indication:

Right breast pathologically proved carcinoma on NACT.

Technique

- Bilateral MLO and CC views
- Bilateral breast ultrasound

Report:

- Scattered fibro glandular density (ACR B)
- Still noted Right breast edema pattern with small area of altered pathological parenchyma and UOQ segmental pleomorphic calcifications covering an area measures about 4.7 x 9.5 cm in MLO view.
- Complementary ultrasound revealed left breast no suspicious solid lesions
- Normal skin thickness, and nipple-areola complex of the right breast.
- Still noted multiple Pathological right axillary level I lymph nodes are seen with muffled hila, largest at level I measuring 11 x7mm
- Nonspecific left axillary LN.

Opinion:

- Right breast pathologically proved carcinoma on NACT with partial radiological response and still noted segmental microcalcifications and ipsilateral pathological axillary lymph nodes.(BIRADS 6).
- Benign findings left breast (BIRADS 2)

Signature Dr. Nehal Hamdy

15/10/2023 3:53 PM



Patient Name: Howaida Farouk Abdel Hakeem Al Leithy	Date : 08/05/2023
Exam : C.T. ABDOMEN & PELVIS WITH CONTRAST	Age : 60 Year(s)
Medical ID: 1550/2023	Pat. ID: 32474

POST CONTRAST MULTI-SLICE CT SCAN OF THE CHEST, ABDOMEN, AND PELVIS: -

Findings:

I Chest:-

- Right breast edema with ill defined mass measuring 4 cm with enlarged right axillary lymph nodes measuring 2.3X1.2 cm.
- Left lower lobe apical segment fissure based nodule measures 2 mm.
- No hilar or mediastinal lymph nodes.
- No evidence of pleural effusion, pleural thickening or masses seen.
- Normal cardiac size and shape with no gross abnormality of the cardiac chambers. No pericardial effusion detected.
- Normal CT appearance of the thoracic aorta and the great vessels.

II Abdomen & pelvis:

- The liver is of average size with homogenous CT texture. No focal lesions or contour irregularities.
- Patent homogeneously enhancing portal vein and its main branches as well as its main tributaries.
- No intra-hepatic or extra-hepatic biliary radicles dilatation.
- Normal size & parenchymal texture of the spleen with no focal lesions seen.
- Cholecystectomy clips are noted.
- Normal size, parenchymal thickness & density of both kidneys with no stones or back-pressure changes.
- Normal appearance of the pancreas, aorta, I.V.C and both suprarenals.
- Smooth filling of the urinary bladder with no filling defects or diverticular outpouching.
- Normal appearance of the other pelvic organs.



Presidential Program for Women's Health
Ministry of Health and Population

البرنامج الرئاسي لصحة المرأة
وزارة الصحة والسكان



A-Patient ID:

1- Name : هويدا فتوى عبدالحكيم اللواتي

Sex:

MDT form

3- Medical number:
Female

83139147

Old Med :

Old Med :

1550-2023

2-ID number: 26303190103146

Patient Age : 61 Y

MDT



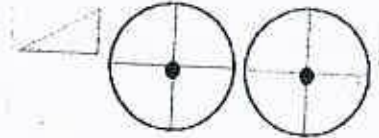

Family history

Family History

Phone

Phone

01068848255

BNI

BNI

REASON OF MDT

REASON OF MDT
POST OPERATIVE

marital status

Marital Status

NRS Score

NRS Score

GROUP

GROUP

Date of MDT

Date of MDT

Co morbidity

Co Morbidity

Menopausal
statusMenopausal Status
POSTMENOPAUSAL

Initial STAGE

Initial STAGE

02/12/2023

Breast Imaging :			Clinical data		
			Mets Workup : free		
BX IDC EX COMMENT: gli with focal DCIS	ER 8/8 ER COMMENT:	PR 5/8 PR COMMENT:	Her 2 Neu 3 Her 2 Neu COMMENT:	SISH SISH COMMENT :	K167 25 K167 COMMENT:
T 4	N 1	M 0			
Sonomammography RT UOQ MALIGANT LOOKING MASS LESION BIRADS5 ABOUT 4.7X9.5 CM					
PATIENT HISTORY PT received taxol/carbo x 6 cycles+phesgo x 3 with good clinical response RT MRM: free margins LN 0/19					
MDT OUTCOME & PLAN FOR ADJUVANT PHESGO FOR 12 CYCLES , PORT, AI FOR 5 YEARS DEXA SCAN					

SIGNATURE			
MEDICAL ONCOLOGY	MEDICAL ONCOLOGY د/ هاني الزاوي	RADIOLOGY	RADIOLOGY د/ شادن محمود
SURGERY	SURGERY د/ هادي الزاوي	PATHOLOGY	PATHOLOGY د/ شادن محمود
Psychiatric	Psychiatric	Nutrition	Nutrition



Patient Name: Howaida Farouk Abdel Hakeem Al Leithy	Date : 15/10/2023
Exam : MAMMOGRAPHY BOTH	Age : 60 Year(s)
Medical ID: 1550/2023	Pat. ID: 32474

Combined bilateral breast mammography and complementary ultrasound

Indication:

Right breast pathologically proved carcinoma on NACT.

Technique

- Bilateral MLO and CC views
- Bilateral breast ultrasound

Report:

- Scattered fibro glandular density (ACR B)
- Still noted Right breast edema pattern with small area of altered pathological parenchyma and UOQ segmental pleomorphic calcifications covering an area measures about 4.7 x 9.5 cm in MLO view.
- Complementary ultrasound revealed left breast no suspicious solid lesions.
- Normal skin thickness, and nipple-areola complex of the right breast.
- Still noted multiple Pathological right axillary level I lymph nodes are seen with muffled hila, largest at level I measuring 11 x7mm
- Nonspecific left axillary LN.

Opinion:

- Right breast pathologically proved carcinoma on NACT with partial radiological response and still noted segmental microcalcifications and ipsilateral pathological axillary lymph nodes.(BIRADS 6).
- Benign findings left breast (BIRADS 2)

Signature Dr. Nehal Hamdy

15/10/2023 3:53 PM



Patient Name	: الأستاذة / هويدا فاروق عبد الحكيم	Request No.	: 13002774
Patient No.	: 26303190103146	Request Date	: 13/11/2023
Path No.	: 4007/23	Verification Date	: 22/11/2023
Sex	: Female	Financial Category	: مبادرات - مبادرات
Age	: 59 Y	Department	: Out Patient
Referring Doc :		Registered by	: Ali mostafa

Pathology Report

Data: Right breast cancer (post NACT) .

Nature of the specimen: Right MRM

Gross Examination:

- Procedure: Right MRM measured 25x20x5 cm with covering skin ellipse measured 20x17cm & attached axilla 9x7 cm .
- Tumor extent : A greyish ruberry white tumour bed site
- Size: 3x3 cm .
- Skin involvement: Nipple & areola were unremarkable grossly .
- Distance from margins: 4 cm away from deep margin , 1.5 cm away from the skin .
- Lymph nodes number and size: 19 L.Ns up to 1.5x1 cm .

Microscopic examination:

- Histological type: No residual viable tumor tissue detected.
- Ductal carcinoma in situ: No.
- Skin involvement: Free nipple and areola.
- Lymph node involvement: Free L.Ns (0/19), some lymph nodes showed therapy changes.
- Resection Margins: Free deep margin.
- Histologic response to therapy: Pathologic Complete response.
- Additional pathological findings: Microcalcification.

Diagnosis:

Right MRM (post NACT) :

- No residual viable tumor tissue detected.
- Free margins.
- Free nipple and areola.
- Free L.Ns (0/19).

Verified by :

DR.Menna Nabil





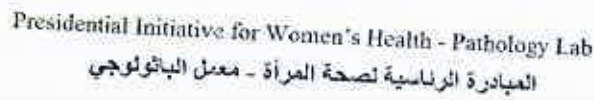

Patient Name :	الاستاذ / هويدا فاروق عبد الحكيم	Request No. :	13006787
Patient No. :	26303190103146	Request Date :	11/04/2023
Path No. :	1125/23	Verification Date :	30/04/2023
Sex :	Female	Financial Category :	اورام دار السلام - عياده
Age :	59 Y	Department :	Out Patient
Referring Doc :		Registered by :	marwa mohamed youss

Pathology Report

(Amended Report)

CLINICAL DATA

Right breast mass

NATURE OF SPECIMEN

Tru cut biopsy, collected at 10/4/2023, 10:30 am

GROSS EXAMINATION

Multiple(4) grayish white tissue cores up to 1 cm, totally submitted.
IHC technique: Sections prepared from paraffin block.

IHC technique: Sections prepared from paraffin block for immune-staining using Bench Mark ULTRA system for ER, PR, HER2, ER clone (1E2), PR clone (324),

Mark ULTRA system for ER, PR, HER2, ER clone (1E2), PR clone (SP1), HER-2 clone (4B5), & Ki67 clone (30-9).

MICROSCOPIC EXAMINATION
* Histology

- * Histological type: Invasive duct carcinoma
- * Grade (differentiation +nuclear pleomorphism+ mitosis): (3+2+2) Grade II
- * DCIS: Focal
- * Angioinvasion: Couldn't be detected in the received biopsy
- * Perineural invasion: No
- * IPT (Positive control showed appropriate reactivity) :
- * ER: Strong nuclear reaction in 90% tumor cells (Allred score 8/8)
- * PR: Strong nuclear reaction in 15% tumor cells (Allred score 6/8)
- * HER2: Strong complete membrane reaction in of tumor cells (score +3)
- * Ki 67: 35 % nuclear reaction of tumor cells

DIAGNOSIS

Verified by :

Dr. Heba Hasan

Printing Date : 17/05/2023 11:46:09

Page 1 of 2

Printing By : .marwa mohamed youss

عزلة رقم (4) - الدور الثاني - مبنى رقم (987) - مستشفى الحبيب - مستشفى القادسية - الكويت - 1430
Room No. (4) - First Floor-Building No. 987 - Nils Corniche - Min El Qadisia - Kuwait
Egpt



Presidential Initiative for Women's Health - Pathology Lab
المبادرة الرئاسية لصحة المرأة - معمل الباثولوجي

Patient Name	: الأستاذة / هويدا فاروق عبد الحكيم	Request No.	: 13006787
Patient No.	: 26303190103146	Request Date	: 11/04/2023
Path No.	: 1125/23	Verification Date	: 30/04/2023
Sex	: Female	Financial Category	: اورام دار السلام - مبادره
Age	: 59 Y	Department	: Out Patient
Referreing Doc :		Registered by	: marwa mohamed youss

Pathology Report

Right breast mass, Tru cut biopsy:
Invasive duct carcinoma, Grade II with focal DCIS
IPT:

- * ER: Positive (score 8/8).
- * PR: Positive (score 6/8).
- * HER2: Positive (score +3).
- * Ki67: Positive in 35% of tumor cells.

Signature
Prof. Dr. Amal Hareedy
Dr. Israa Magdy

Verified by :
Dr. Heba Hasan

Printing Date : 17/05/2023 11:46:09

Page 2 of 2

Printing By : marwa mohamed youss

القاهرة (4) - 10001 - مصر - شارع النيل - مبنى 547 - Nile Corniche - Near El Qadima - Cairo, Egypt
Room No. (4) - First Floor - Building No. 547 - Nile Corniche - Near El Qadima - Cairo, Egypt

Patient Name: Howaida Farouk Abdel Hakeem Al Leithy	Date : 02/09/2025
Exam : MAMMOGRAPHY BOTH	Age : 62 Year(s)
Medical ID: 1550/2023	Pat. ID: 32474

LEFT BREAST MAMMOGRAPHY WITH BILATERAL ULTRASOUND

INDICATION:

Right MRM

TECHNIQUE:

- Left breast MLO and CC views
- Bilateral ultrasound

REPORT:

- Fairly dense breast, (ACR B).
- No spiculated masses or grouped microcalcifications.
- Complementary U/S showed no left breast solid or cystic masses
- Normal skin thickness and nipple-areola complex of the left breast.
- Few benign calcifications are noted.
- Left nonspecific axillary nodes, with preserved fatty hila and uniform cortical thickness.
- Free right operative bed with no evidence of recurrent mass lesions, and free infra and supra clavicular regions

OPINION:

- Right MRM with free operative bed.
- Left benign calcifications, (BIRADS 2).

Best regards,
 Dr. Mahi Mokhtar