**جوستاف روسي انترناشيونال - مصر (EPE) ***

# طلب علاج أول مرة / متردد

**إسم المريض رباعياً :** نسمه محمد سليمان محمد
**المحافظة :** القاهره **الحي / المدينة :** المطريه **العنوان :** الوابور
**رقم البطاقة :** 28509070105743 **رقم التليفون :** 01158197757 **تاريخ تسجيل الإستمارة :** 24-10-2026
**العمر(تاريخ الميلاد) :** 07-09-1985 **المهنة :** ربه منزل

## الإقرار

**أقر انا الموقع أدناه انني لا اتمتع باي نظام علاج مثل:-التأمين الصحي-القوات المسلحه-الشرطة-الهيئات-المؤسسات او اي نظام يتعارض مع نظام العلاج علي نفقة الدولة- وسوف اتحمل كافة نفقات العلاج في حالة ثبوت غير ذلك**

**الإخصائي الاجتماعي** **المقر بما فيه**
**التوقيع:**(----------) **التوقيع:**(----------)

**التشخيص الإكلينيكي :** سرطان بالثدي (مبادرة)
**نتائج الأبحاث :** (مرفق)
**التشخيص النهائي :** سرطان بالثدي (مبادرة)
**خطة العلاج :** أبحاث أورام مزيد من الابحاث و الاشعات [7954] **قسم العلاج :** الاورام
**التعليق على التشخيص :** ----------

## تقرير اللجنة الثلاثية المتخصصة

**الاسم:** د/محمد كيلاني **الوظيفة:** ---------- **التوقيع:** ----------
**الاسم:** د/ندى حسن **الوظيفة:** ---------- **التوقيع:** ----------
**الاسم:** د/نرمين رمضان **الوظيفة:** ---------- **التوقيع:** ----------

**أطلعت اللجنة علي لائحة العلاج الخاصة بالمجالس وتلتزم جهة العلاج بلائحة المجالس الطبية.**
**كما تقر اللجنة بأن البيانات المدونة فى هذا النموذج صحيحة.**

**تعتمد صحة البيانات المرفقة**
**رئيس اللجنة و مدير المستشفي.**

**تتعهد المستشفى أن لا يتم تنفيذ القرار إلا بعد مراجعة الملف الطبي للمريض وإعادة مناظرة المريض بالمستشفي قبل الصرف.**

## أعضاء اللجنة

**ا.د/** ---------- **ا.د/** ---------- **د/** ---------- **د/** ----------

## قرار اللجنة

**التشخيص النهائي :** ----------
**خطة العلاج :** ----------
**المستشفي :** ----------**قسم :** ----------
**جهة العلاج :** ----------**نفقات :** ----------
**ملاحظات :** ----------

| رئيس | مدير عام | ختم |
|---|---|---|
| المجلس الطبي المتخصص | مديرية الشئون الصحية | شعار الجمهورية |

**Name:** نسمه محمد سليمان محمد
**National ID:** 28509070105743

# تقرير طبي

**السيد**

**تحية طيبة وبعد,,**

| | |
|---|---|
| **إيماء للطلب المقدم من** | **بشأن تقرير طبي للمريض** |
| **بقسم:** | **رقم طبي:** |

**نتشرف بأن نوضح فيما يلي تقريرا عن حالته**

| | |
|---|---|
| **تاريخ وساعة الدخول :** -- --:-- yyyy-mm-dd | **تاريخ وساعة الخروج :** PM 01:17 05-07-2026 |

**وبعد الكشف والفحوصات والمتابعة وجد انة**

المريضة تعاني من ورم غير حميد بالثدى و تحتاج الي **Further investigations and imaging**

| | |
|---|---|
| **التاريخ :** **05-07-2026** | **الوقت :** -- --:-- |
| | **الطبيب المعالج :** د/شيماء لاشين |










-١١٥٨١٩٧٧٥٧

٢٨٦٨
٢٠٢٤

مطلقة ثنى

National ID – Front & Back
[[DOCTYPE:ID_FRONT_BACK]]

STAVE/
USSY
ATIONAL

٣٧٢٧

| | | | |
|---|---|---|---|
| Patient Name | : الأستاذه / نسمه محمد سليمان محمد | Request No. | : 13005012 |
| Patient No. | : 28509070105743 | Request Date | : 12/02/2026 |
| ath No. | : 422/26 | Verification Date | : 23/02/2026 |
| Sex | : Female | Financial Category | : نفقة الدولة - جوستاف روسي |
| Age | : 40 Y | Department | : Out Patient |
| Referreing Doc | : | Registered by | : Mrs.Mayada Hegazy |

# Pathology Report

Clinical Data: Right cervical lymphadenopathy in patient with history of breast cancer and granuloma.
Nature of specimen: Excisional biopsy, collected on 11/02/2026.

Gross examination:
A Fibrofatty tissue piece measured 2x1.5x0.5 cm, entangling six lymph nodes, the largest is 1x0.5x0.5 cm. Totally submitted.
* 2 Blocks.
* Gross was done by; Dr. Menan Hossam.

Microscopic examination:
- Histopathological examination reveals six lymph nodes showing capsule with patent sinuses, formed of small & intermediate sized reactive lymphocytes arranged in follicles with reactive germinal centers. No granuloma. No evidence of metastatic deposits in specimen received. No evidence of malignancy in sections examined.

Diagnosis:
Cervical lymph nodes, Excisional biopsy:
Six lymph nodes with reactive folliclular hyperplasia. No granuloma. No malignancy.

Signature:
Dr. Walaa Ibrahem Ghoneim.
Dr. Heba El-Shafeey.

Verified by :
Dr.Duaa Mohamed



CAP ACCREDITED

غرفة رقم (4) – الدور الأول – مبنى رقم (987) – كورنيش النيل – مصر القديمة – القاهرة – مصر
Room No. (4) - First Floor-Building No. 987- Nile Corniche - Misr El Qadema - Cairo, Egypt

Pathology Report
[[DOCTYPE:PATHOLOGY_REPORT]]

جوستاف روسي

مبادرة رئيس الجمهورية
لدعم صحة المرأة المصرية

مصر صحة

mm/dd/yyyy

# MDT FORM

| | | | |
|---|---|---|---|
| **Name:** | Nesma Mohamed Soliman Mohamed | **MRN:** | 3737 |
| **Age:** | 40 Y | **ID:** | |
| **Menopausal Sta** | | **Phone:** | 01158197757 |
| **NRS SCORE:** | | **Marital Status:** | |
| **BMI:** | | **Family History:** | |
| **CO Morbidity:** | TB | **Reason Of MDT:** | NEW CASE |

## Clinical Data:

**BX:** RT SUPRACLAVICULAR LN TRUE CUT SHOWS EXTENSIVEI

**ER:** **PR:** **HER2:** **KI67:**

**Sonomammography:**
SP LT MRM POST NACT PORT HORMONAL THERAPY
H/O TB

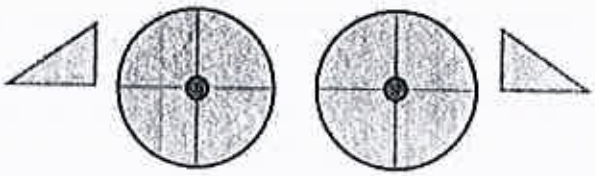
FOR EXCISIONAL BIOPSY

**Mets Workup:**

**Recommendations:**

**MDT Outcome & Plan**
EXCESIONAL LYMPH NODE BIOPSY FROM RT LOWER NECK SWELLING

R L



**TNM**

## SIGNATURE

| MEDICAL ONCOLOGY | SURGERY | RADIOLOGY | PATHOLOGY | Nutrition | Psychiatric |
|---|---|---|---|---|---|
| د/ خالد عبد العزيز | د/ محمد الشرقاوي | | | | |



MDT Form
[[DOCTYPE:MDT_FORM]]

| | | | |
|---|---|---|---|
| Patient Name | : الأستاذه / نسمه محمد سليمان محمد | Request No. | : 13003596 |
| Patient No. | : 28509070105743 | Request Date | : 11/03/2024 |
| Path No. | : 1005/24 | Verification Date | : 24/03/2024 |
| Sex | : Female | Financial Category | : اورام دار السلام - تغطة الدولة |
| Age | : 38 Y | Department | : Out Patient |
| Referreing Doc | : | Registered by | : .marwa mohamed youss |

# Pathology Report

Clinical Data: Left breast cancer, Post NACT.

Nature of the specimen: Left MRM, collected at 10/3/2024.

Gross Examination:
- Procedure: Left MRM specimen measured 20x15x7 cm, covering skin ellipse measured 16x8 cm, nipple and areola were unremarkable grossly.
- Tumor extent
  - o Number: Ill dfined graiysh white TBs
  - o Size: 7x5x4 cm.
  - o Skin involvement: No
- Distance from margins: 0.5 cm from deep margin
- Lymph nodes number and size: 11 nodules up to 1.3 cm.
- Additional pathologic findings: N/A
- Immunohistochemistry technique: N/A
- Frozen section: N/A

Microscopic examination:
- Histological type: No remnants of tumor tissue
- Grade (differentiation+ nuclear pleomorphism + mitosis): N/A
- Angioinvasion: Negative
- Ductal carcinoma in situ: No
- Lymph node involvement: Free axillary lymph nodes (0/11).
- Resection Margins: Free
- Histologic response to therapy: PCR
- Additional pathologic findings: Free nipple.

Diagnosis:

Verified by :
walaa ghoniem



غرفة رقم (4) – الدور الأول – مبنى رقم (987) – كورنيش النيل – مصر القديمة – القاهرة – مصر
Room No. (4) - First Floor-Building No. 987- Nile Corniche - Misr El Qadema - Cairo, Egypt

Pathology Report
[[DOCTYPE:PATHOLOGY_REPORT]]

| | | | |
|---|---|---|---|
| Patient Name | : الأستاذه / نسمه محمد سليمان محمد | Request No. | : 13003596 |
| Patient No. | : 28509070105743 | Request Date | : 11/03/2024 |
| Path No. | : 1005/24 | Verification Date | : 24/03/2024 |
| Sex | : Female | Financial Category | : اورام دار السلام - نفقة الدولة |
| Age | : 38 Y | Department | : Out Patient |
| Referreing Doc | : | Registered by | : .marwa mohamed youss |

## Pathology Report

Left breast cancer, post NACT; Left MRM:
- No residual tumor tissue
- Free nipple
- Free deep margin
- Free axillary lymph nodes (0/11)
- ypT0 ypN0.

Dr. Rana Fathy
Dr.Walaa Ghonaim

Verified by :
walaa ghoniem



غرفة رقم (4) – الدور الأول – مبنى رقم (987) – كورنيش النيل – مصر القديمة – القاهرة – مصر
Room No. (4) - First Floor-Building No. 987- Nile Corniche - Misr El Qadema - Cairo, Egypt

Pathology Report
[[DOCTYPE:PATHOLOGY_REPORT]]

Ministry Of Health
Specialized Medical Centers
Dar El Salam Cancer Hospital
Radiology Department

وزارة الصحة والسكان
أمانة المراكز الطبية المتخصصة
مستشفى أورام دار السلام
ادارة الاشعة

| | |
|---|---|
| Patient Name: Nesma Mohamed Soliman Mohamed | Date : 21/10/2023 |
| Exam : US Neck | Age : 38 Year(s) |
| Medical ID: 3868/2023 | Pat. ID: 42995 |

# Neck Ultrasonography

- *The right and left lobes and isthmus of thyroid gland are of normal size, homogenous echopattern, with regular outline.*
- *Normal vascularity at CCDI.*
- *The gland moves freely with deglutition.*
- *The trachea is centralized.*
- *Both carotid sheaths are free.*
- *No enlarged cervical lymph nodes*
- *Right supraclavicular heterogenous soft tissue lesion measuring 13x8mm related to the underlying surgical scar*

## Conclusions

*Right supraclavicular heterogenous soft tissue lesion as described for further evaluation*

Signature Dr . Nermien Ramadan

21/10/2023 2:32 PM

Ultrasound
[[DOCTYPE:ULTRASOUND]]

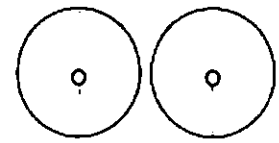
Presidential Program for Women's Health
Ministry of Health and Population

البرنامج الرئاسي لصحة المرأة
وزارة الصحة والسكان

# MDT form

A-Patient ID:
1- Name : نسمه محمد سليمان محمد
Sex: Female
3- Medical number: 83167618
Old Med : 3868-2023
2-ID number: 28509070105743
Patient Age : 38 Y

Bst. NACT
Clinical CR



| | | | | | | | |
|---|---|---|---|---|---|---|---|
| Family history | Family History | Phone | Phone 01062592976 | BMI | BMI | REASON OF MDT | REASON OF MDT POST NACT |
| marital status | Marital Status | NRS Score | NRS Score | GROUP | GRC_P A | Date of MDT | Date Of MDT 21/02/2024 |
| Co morbidity | Co Morbidity free | Menopausal status | Menopausal Status PREMENOPAUSAL | Initial STAGE | Initial STAGE | | |

## Clinical data

**Breast Imaging :**
LT breast locally advanced breast + ipsilateral axillary LN

**Mets Workup :**
CT CAP : FREE
large adenexial lesion mostly neoplastic
Bone scan : requested
transvaginal U/S :LARGE adenxal midline & to the rt side complex cystic lesion

| BX | ER | PR | Her 2 Neu | SISH | Ki67 |
|---|---|---|---|---|---|
| IDC | 0/8 | 7/8 | 3 | | 50 |
| BX COMMENT: | ER COMMENT: | PR COMMENT: | Her 2 Neu COMMENT: | SISH COMMENT : | |

| T | N | M |
|---|---|---|
| 4b | 1 | 0 |

**Sonomammography**

**PATIENT HISTORY**
finished 6 cycle TC + HP x4 10/2/2024

## MDT OUTCOME & PLAN

MDT OUTCOME & PLAN
MRI : follicular ovarian cysts.
post NACT ( clinical CR) for LT MRM.

## SIGNATURE

| | | | |
|---|---|---|---|
| MEDICAL ONCOLOGY | MED CAL ONCOLOGY د/شوماء لاشين | RADIOLOGY | RADIOLOGY د/ناهد وهبي |
| SURGERY | SURGERY د/ محمود عبد المنعم | PATHOLOGY | PATHOLOGY |
| Psychiatric | Psychiatric | Nutrition | Nutrition |

| | | | |
|---|---|---|---|
| Patient Name | : الأستاذه / نسمه محمد سليمان محمد | Request No. | : 13003142 |
| Patient No. | : 28509070105743 | Request Date | : 17/02/2025 |
| Path No. | : 686/25 | Verification Date | : 09/03/2025 |
| Sex | : Female | Financial Category | : اورام دار السلام - نفقة الدولة |
| Age | : 39 Y | Department | : Out Patient |
| Referreing Doc | : | Registered by | : Mrs.Mayada Hegazy |

# Pathology Report

Clinical data
Ovarian mass

Nature of specimen
Ovarian mass excision, ometectomy &appendectomy , small bowel resection

Gross specimen
Four specimens werereceived :
1)Right ovarian mass : an intact bilocular cyst measured 9.5x5x4.5 cm, outer surfacewas focally rough , on opening , it contains yellowish serous fluid , the lining was smooth showing cystification , wall thickness 0.3 cm, the outer surface showed disrupted fimbriated tubal segments measured 3.5 cm , also received in the same containener multiple irregular tissue pieces measured collectively 5x2.5 cm , with grey brown &rim of glodedn yellow cut section
2)Omental tissue piece , two omental tissue pieces measured 8x4 cm, and 4.5 x2 cm with no gross nodules or induration
3)Appendectomy specimen measured 4.5 long , ouetr surface was smooth &glistening , lumen was patent , maximum diameter 0.4 cm, average wall thickness 0.3 c,
4) Small intestinal segement measured 12 cm lomg with one end diameter 2 cm , the other end 1.5 cm , ouer surface was rough and congested , showed mutiple perforations , ranging in size from 1.5x1 cm , upto 2.5x2 cm, the smallest perforationn located 0.4 cm from narrower end, on opening , the mucosa showed thinned out area measured 2x2 cm, located 3 cm from wider end with hemorrhagic mucosal cystification

Microscopic examination
-histopathological examination of sections prepared from the ovarian cystectomy received reveals a serous cyst lined by low cuboidal cells. The wall shows small papillae with broad fibrous cores covered by same type of epithelium. There is no evidence of malignancy in

Verified by :
Dr.Heba Hasan



غرفة رقم (4) – الدور الاول – مبنى رقم (987) – كورنيش النيل – مصر القديمة – القاهرة – مصر
Room No. (4) - First Floor-Building No. 987- Nile Corniche - Misr El Qadema - Cairo, Egypt

Pathology Report
[[DOCTYPE:PATHOLOGY_REPORT]]

| | | | |
|---|---|---|---|
| Patient Name | : الأستاذه / نسمه محمد سليمان محمد | Request No. | : 13003142 |
| Patient Nc. | : 28509070105743 | Request Date | : 17/02/2025 |
| Path No. | : 686/25 | Verification Date | : 09/03/2025 |
| Sex | : Female | Financial Category | : اورام دار السلام - نفقة الدولة |
| Age | : 39 Y | Department | : Out Patient |
| Referreing Doc : | | Registered by | : Mrs.Mayada Hegazy |

## Pathology Report

sections examined.
-Para tubal cyst
-Ovarian tissue with hemorrhagic corpus leuteum cyst
-Congested omentum
-histopatholgical examination of sections prepared from the appendicectomy specimen received shows partially ulcerated mucosa, congested oedematous submucosa and hyperplastic submucosal lymphoid follicles. There is no evidence of specific inflammation or neoplasia in sections examined.
-Hemorrhagic inetestinal mucosa with angiodysplasia
--No malignancy

Diagnosis
Right ovarian mass, excision, &ometectomy &appendectomy :-Ovarian serous cystadenoma
-Paratubal cyst
-Ovarian tissue with hemorrhagic corpus leutum
-C ngested omentum
-Follicular appendicitis
-Hemorrhagic intestinal mucosa with angio dysplasia
-No malignancy

Signature
Dr. Rana Fathy
Dr.Heba Hassan

Verified by :
Dr.Heba Hasan



غرفة رقم (4) – الدور الأول – مبنى رقم (987) – كورنيش النيل – مصر القديمة – القاهرة – مصر
Room No. (4) - First Floor-Building No. 987- Nile Corniche - Misr El Qadema - Cairo, Egypt

Pathology Report
[[DOCTYPE:PATHOLOGY_REPORT]]







National ID – Front & Back
[[DOCTYPE:ID_FRONT_BACK]]