



جوستاف روسي انترناشيونال - مصر (EPE) * طلب علاج أول مرة / متردد

إسم المريض ربيعاً : عزيزه عبدالمنعم محمد البلكى

المحافظة : القاهرة الحي / المدينة : المقطم

العنوان : 64 ش 4 ميدان النافورة

تاريخ تسجيل الإستمارة : 19-09-2026

رقم البطاقة : 25412040101587 رقم التليفون : 01151094129

العمر (تاريخ الميلاد) : 04-12-1954 المهنة : بدون عمل

الإقرار

أقر أنا الموقع أدناه أنني لا اتمتع بأي نظام علاج مثل:- التأمين الصحي-القوات المسلحة-الشرطة-الهيئات-المؤسسات أو أي نظام يتعارض مع نظام العلاج علي نفقة الدولة- وسوف اتحمل كافة نفقات العلاج في حالة ثبوت غير ذلك

المقر بما فيه
التوقيع: (-----)

الإحصائي الاجتماعي
التوقيع: (-----)

التشخيص الإكلينيكي : سرطان بالثدي (مبادرة)

نتائج الأبحاث : (مرفق)

التشخيص النهائي : سرطان بالثدي (مبادرة)

خطة العلاج : أبحاث أورام مزيد من الأبحاث و الاشعات [7954] قسم العلاج : الاورام

التعليق على التشخيص : -----

تقرير اللجنة الثلاثية المتخصصة

الاسم: د/محمد كيلاني	الوظيفة: -----	التوقيع: -----
الاسم: د/ندى حسن	الوظيفة: -----	التوقيع: -----
الاسم: د/نرمين رمضان	الوظيفة: -----	التوقيع: -----

أطلعت اللجنة علي لائحة العلاج الخاصة بالمجالس وتلتزم جهة العلاج بلائحة المجالس الطبية. كما تقرر اللجنة بأن البيانات المدونة في هذا النموذج صحيحة.

تعهد المستشفى أن لا يتم تنفيذ القرار إلا بعد مراجعة الملف الطبي للمريض وإعادة مناظرة المريض بالمستشفى قبل الصرف.

أعضاء اللجنة

أ.د. /----- /أ.د. /----- /د. /----- /د. /-----

قرار اللجنة

التشخيص النهائي : -----
خطة العلاج : -----
المستشفى : -----
جهة العلاج : -----
ملاحظات : -----

ختم
شعار الجمهورية

مدير عام
مديرية الشؤون الصحية

رئيس
المجلس الطبي المتخصص

--

Name: عزيزه عبدالمنعم محمد البكري National ID: 25412040101587	

--	---

تقرير طبي

السيد
تحية طبية وبعد,,

إيماء للطلب المقدم من	بشأن تقرير طبي للمريض
بقسم:	رقم طبي:

نتشرف بان نوضح فيما يلي تقريراً عن حالته
--

تاريخ وساعة الدخول : -- --:-- yyyy-mm-dd	تاريخ وساعة الخروج : PM 01:17 05-07-2026
---	---

وبعد الكشف والفحوصات والمتابعة وجد انه
--

المریضة تعاني من ورم غير حميد بالثدى و تحتاج الي Further investigations and imaging

التاريخ : 05-07-2026	الوقت : -- --:--
	الطبيب المعالج : د/شيماء لاشين

جوستاف
روني
مركز
مصر

بأذن
9-14



مبادرة رئيس الجمهورية
لدعم صحة المرأة المصرية

الاستشارة
صحة
مصر

09/13/2026

MDT FORM

Name: عزيزه عبدالمنعم محمد البلكي	MRN: 13363
Age: 72 Y	ID: 25412040101587
Menopausal Sta: POST MENOPASUAL	Phone: * 01206763060
NRS SCORE: 0	Marital Status: MARRIED
BMI:	Family History: FREE
Gender:	Reason Of MDT: NEW
CO Morbidity: DIABETIC ON ORAL HYPOGLYCEMICS	ECOG Performance Status © 0 1 2 3 4
Surgical History: * HERNIOPLASTY	

Clinical Data:

BX: INVASIVE DUCT CARCINOMA
ER: 8/8 PR: 5/8 HER2: 1+ KI67: 25%

History:

Sonomammography:

UOQ MASS LESION 7X 6X 6 CM
MULTIPLE MORE THAN 3 AXILLARY LYMPH NODES

Biomarker/Molecular

Mets Workup:

CAP PULMONARY NODULES 7 MM
AFTER REVISION OF RADIOLOGY DEPARTEMENT (FOR FOLLOW UP)

Recommendations:

FUNGATING BREAST MASS FOR POSSIBILITY OF NACT THEN RT MRM

MDT Outcome & Plan

PORTACATH , ECHO
NACT(AC X4 , TAXOTERE X 4) ,
EVALUATION US EVERY 2 CYCLES
THEN RT MRM



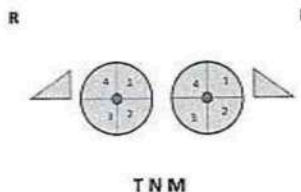

Right Side				Left Side			
Q1	Q2	Q3	Q4	Q1	Q2	Q3	Q4

Clinical Staging:

Pathological Staging:

SIGNATURE

MEDICAL ONCOLOGY	SURGERY	RADIOLOGY	PATHOLOGY
د محمد كيلاني	د محمد المنار اوي		

جمهورية مصر العربية
بطاقة تعريف شخصية



عزيزه
عبد المنعم محمد البلقي
٦٤ ش - ميدان النافوره
المقطم - القاهره

٢٥٤١٢٠٤٠١٠١٥٨٧

IH0557279

١٤٠٦٧٦٢٠٦
١٠٥٥٠٧٠٥٦

٧/١٦ ع

٢٠١٩/١٢ ٢٥٤١٢٠٤٠١٠١٥٨٧
رية منزل

أنثى مسلمة متزوجة
صالح زينهم صالح حسن

البطاقة سارية حتى ٢٠٢٦/١٢/٢٣

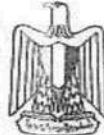

Patient's Name: Aziza Abdul-Moneim Mohammed Al-Balaki
Date: 2026-08-25
Referred by: Prof.Dr. no doctor
Hospital: Goustave Roussey International Egypt

Pre and post triphasic Multi-Slice CT scan of the Chest and Abdomen Revealed:

Chest findings

- The scanned part of right breast revealed large malignant looking breast lesion with diffuse breast skin thickening associated with multilevel right axillary suspicious LNs, the largest measuring about (3.8 x2.5xm)
- Few bilateral pulmonary nodules seen at both lung fields, the largest seen at upper segment of left lower lung lobe measuring about (7.5 cm) ...? **Metastatic for follow up.**
- Patent trachea, main and segmental bronchi.
- No significant enlarged hilar or mediastinal lymphadenopathy.
- Clear pleural surfaces with no evidence of pleural effusion.
- Normal cardiac size. No pericardial effusion.
- Bilateral elastofibroma dorsi (incidental findings).



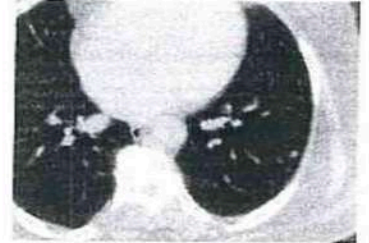

Abdomen and pelvis findings

- **Enlarged liver.** No abnormal attenuation values or enhancing lesions.
- No dilated intra-hepatic biliary radicles.
- Normal caliber patent Portal Vein
- Normal gallbladder. No hyperdense gall stones. Normal extrahepatic bile ducts.
- Normal size, shape and parenchymal density of the pancreas. No enhancing lesions.
- Normal size, shape and density of the spleen. No focal lesions.
- Normal size, and contrast excretion by both kidneys. Normal parenchymal thickness. No renal, masses stones or back pressure changes, Right lower polar small non enhancing fatty lesion measuring 10mm (likely angiomyolipoma).
- Gas and fluid filled duodenal diverticulum is noted.
- Normal right supra-renal glands, no masses
- Well defined hypodense left adrenal gland nodule 12mmLikely adrenal adenoma.
- No ascites
- Normal aorta, I.V.C.
- Normal filling of the urinary bladder with smooth inner surface and uniform wall thickness.
- No pelvic masses or collections. No abdominal or pelvic lymphadenopathy.
- Degenerative changes of the scanned bones with dorso-lumbar scoliosis its concavity to the right side.
- Small sclerotic bone island noted at right femoral neck.
- No aggressive bony lesions.

CONCLUSION:

- Known case of right breast cancer with bilateral suspicious pulmonary nodules as described ...for follow up.
- Other findings as described.
-

PROF/HANAN EL-AHWAL

Patient Name	عزيزه عبدالمنعم محمد	Case No.	342461
Sex/Age	Female 71 Y	Patient No.	24886
Registered Date	16/7/2026 02:00:53 PM	Referred By Dr.	Out Patient
Validation Date	05/8/2026 09:53:06 AM	Branch	Gustave Roussy
Reporting Date	18/8/2026 11:18:42 AM	Pathology No.	2246/26

Clinical Data: Right breast UOQ mass (BIRADS 5).

Nature of Specimen: Tru-cut biopsy, collected on 16/07/2026.

Gross Examination:

- Five grey, white tissue cores, the longest is 1 cm, totally submitted.

Technique:

- Sections prepared from paraffin block for immune-staining using Bench-Mark ULTRA system for;
- ER clone (1E2), PR clone (SP1), Her2 clone (4B5), & Ki67 clone (30-9).

Microscopic examination:

- **Histologic type:** Invasive duct carcinoma.
- **Histologic grade:** 2 (differentiation 3, pleomorphism 2, mitosis 2).
- **Ductal carcinoma in situ:** Absent.
- **Angioinvasion:** Present.
- **Perineural invasion:** Absent.

Results:

*** IPT (All controls showed appropriate reactivity):**

- ER: Strong nuclear reaction in 90% of tumor cells (score 8/8).
- PR: Moderate nuclear reaction in 30% of tumor cells (score 5/8).
- Her2: Faint incomplete membrane reaction in more than 10% of tumor cells



Patient Name	عزيزه عبدالمنعم محمد	Case No.	342461
Sex/Age	Female 71 Y	Patient No.	24886
Registered Date	16/7/2026 02:00:53 PM	Referred By Dr.	Out Patient
Validation Date	05/8/2026 09:53:06 AM	Branch	Gustave Roussy
Reporting Date	18/8/2026 11:18:42 AM	Pathology No.	2246/26

(score 1+).

- Ki67%: 25%.

Conclusion:

Right breast mass, Tru-cut biopsy:

- Invasive duct carcinoma, Grade 2.

IPT:

- ER: Positive (score 8/8).

- PR: Positive (score 5/8).

- Her2: Low (score 1+).

- Ki67%: 25%.

**Scoring system: "ER, PR"

ASCO-CAP ER/PR Test Guideline Recommendations: proportion of cells staining (0, no staining; 1, >1%; 2, between 1% and 10%; 3, between 11% and 33%; 4, between 34% and 66%

and 5, between 67%-100% of the cells staining). Intensity of positive tumor cells (0, none; 1, weak, 2, intermediate; and 3, strong). Total score from 0 to 8.

** Scoring system: "Her2"

Reference: ASCO-CAP Her2 Test Guideline Recommendation. IHC 0 (Null): as defined by no staining observed. IHC 0+ (Ultra-low) as defined by membrane staining that is incomplete and is faint/barely perceptible and within < 10% of the invasive tumor cells. IHC 1+: as defined by incomplete membrane staining that is faint/barely perceptible and within > 10% of the invasive tumor cells.

IHC 2+: based on circumferential membrane staining that is incomplete



غرفة رقم (4) - الدور الأول - مبنى رقم (987) - كورنيش النيل - مصر القديمة - القاهرة - مصر
Room No. (4) - First Floor-Building No. 987- Nile Corniche - Misr El Qadema - Cairo, Egypt

Patient Name	عزيزه عبدالمنعم محمد	Case No.	342461
Sex/Age	Female 71 Y	Patient No.	24886
Registered Date	16/7/2026 02:00:53 PM	Referred By Dr.	Out Patient
Validation Date	05/8/2026 09:53:06 AM	Branch	Gustave Roussy
Reporting Date	18/8/2026 11:18:42 AM	Pathology No.	2246/26

and/or weak/moderate and within >10% of the invasive tumor cells or complete and circumferential membrane staining that is intense and within < 10% of the invasive tumor cells. IHC 3+: based on circumferential membrane staining that is complete, intense > 10% of tumor cells.

Signature

Dr. Walaa Ibrahim Ghonaim, MD.



غرفة رقم (4) - الدور الأول - مبنى رقم (987) - كورنيش النيل - مصر القديمة - القاهرة - مصر
Room No. (4) - First Floor-Building No. 987- Nile Corniche - Misr El Qadema - Cairo, Egypt

9/13/26, 2:34 PM

code:09 -- Name_A MDT FORM -- Name_E MDT FORM

رئيسة
رؤية
رؤيةأحمد
أحمد
أحمد مبادرة رئيسة الجمهورية
لصحة المرأة المصريةالجمهورية
مصر
مصر

09/13/2026

MDT FORM

Name:	عزيزه جلاله محمد الطائي	MRN:	13363
Age:	72 Y	ID:	25412040101567
Menopausal Sta	POST MENOPASUAL	Phone:*	01206763060
NRS SCORE:	0	Marital Status:	MARRIED
BMI:		Family History:	FREE
Gender		Reason Of MDT:	NEW
CO Morbidity:	DIABETIC ON ORAL HYPOGLYCEMICS	ECOG Performance Status	00 10 20 30 4
Surgical History:*	HERNIOPLASTY		

Clinical Data:

BX: INVASIVE DUCT CARCINOMA

ER: 8/8 PR: 5/8 HER2: 1+ KI67: 25%

History:

Sonomammography:

UOQ MASS LESION 7X 6X 6 CM
MULTIPLE MORE THAN 3 AXILLARY LYMPH NODES

Biomarker/Molecular

Metis Workup:

CAP POLUMNARY MODULES 7 MM
AFTER REVISION OF RADIOLOGY DEPARTEMENT (FOR FOLLOW UP)

Recommendations:

FUNGATING BREAST MASS FOR POSSIBILITY OF NACT THEN RT MRM

MDT Outcome & Plan

PORTACATH , ECHO
NACT (AC X4 , TAXOTERE X 4) ,
EVALUATION US EVERY 2 CYCLES
THEN RT MRM

SIGNATURE

MEDICAL ONCOLOGY	SURGERY	RADIOLOGY	PATHOLOGY
د محمد كبرى	د محمد الطائي		



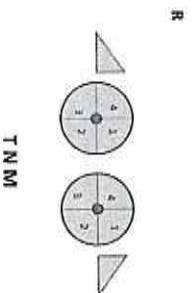

Q1	Q2	Q3	Q4	Q1	Q2	Q3	Q4

Clinical Staging:

Pathological Staging:

Patient's Name: Aziza Abdul-Moneim Mohammed Al-Balaki
Date: 2026-08-25
Referred by: Prof.Dr. no doctor
Hospital: Goustave Roussey International Egypt

Pre and post triphasic Multi-Slice CT scan of the Chest and Abdomen Revealed:
Chest findings

- The scanned part of right breast revealed large malignant looking breast lesion with diffuse breast skin thickening associated with multilevel right axillary suspicious LNs, the largest measuring about (3.8 x2.5cm)
- Few bilateral pulmonary nodules seen at both lung fields, the largest seen at upper segment of left lower lung lobe measuring about (7.5 cm) ...? Metastatic for follow up.
- Patent trachea, main and segmental bronchi.
- No significant enlarged hilar or mediastinal lymphadenopathy.
- Clear pleural surfaces with no evidence of pleural effusion.
- Normal cardiac size. No pericardial effusion.
- Bilateral elastofibroma dorsi (incidental findings).



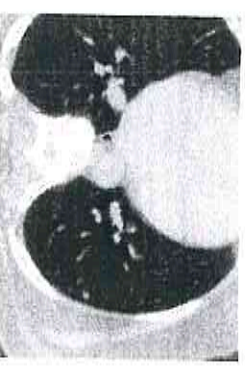

Abdomen and pelvis findings

- **Enlarged liver.** No abnormal attenuation values or enhancing lesions.
- No dilated intra-hepatic biliary radicles.
- Normal caliber patent Portal Vein
- **Normal gallbladder.** No hyperdense gall stones. Normal extrahepatic bile ducts.
- Normal size, shape and parenchymal density of the pancreas. No enhancing lesions.
- Normal size, shape and density of the spleen. No focal lesions.
- Normal size, and contrast excretion by both kidneys. Normal parenchymal thickness. No renal masses stones or back pressure changes, Right lower polar small non enhancing fatty lesion measuring 10mm (likely angiomyolipoma).
- **Gas and fluid filled duodenal diverticulum is noted.**
- Normal right supra-renal glands, no masses
- Well defined hypodense left adrenal gland nodule 12mm ...Likely adrenal adenoma.
- No ascites
- Normal aorta, I.V.C.
- Normal filling of the urinary bladder with smooth inner surface and uniform wall thickness.
- No pelvic masses or collections. No abdominal or pelvic lymphadenopathy.
- Degenerative changes of the scanned bones with dorso-lumbar scoliosis its concavity to the right side.
- Small sclerotic bone island noted at right femoral neck.
- No aggressive bony lesions.

CONCLUSION:

- Known case of right breast cancer with bilateral suspicious pulmonary nodules as described ...for follow up.
- Other findings as described.
-

PROF/HANAN EL-AHWAL

Patient's Name: Aziza Abdul-Moneim Mohammed Al-Balaki
Date: 2026-08-25
Referred by: Prof.Dr. no doctor
Hospital: Goustave Roussey International Egypt

Pre and post triphasic Multi-Slice CT scan of the Chest and Abdomen Revealed:

Chest findings

- The scanned part of right breast revealed large malignant looking breast lesion with diffuse breast skin thickening associated with multilevel right axillary suspicious LNs, the largest measuring about (3.8 x2.5xm)
- Few bilateral pulmonary nodules seen at both lung fields, the largest seen at upper segment of left lower lung lobe measuring about (7.5 cm) ...? Metastatic for follow up.
- Patent trachea, main and segmental bronchi.
- No significant enlarged hilar or mediastinal lymphadenopathy.
- Clear pleural surfaces with no evidence of pleural effusion.
- Normal cardiac size. No pericardial effusion.
- Bilateral elastofibroma dorsi (incidental findings).



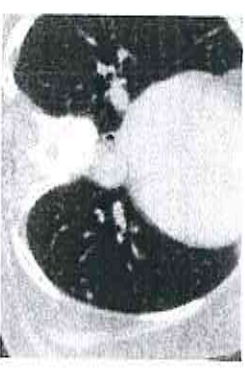

Abdomen and pelvis findings

- Enlarged liver. No abnormal attenuation values or enhancing lesions.
- No dilated intra-hepatic biliary radicles.
- Normal caliber patent Portal Vein
- Normal gallbladder. No hyperdense gall stones. Normal extrahepatic bile ducts.
- Normal size, shape and parenchymal density of the pancreas. No enhancing lesions.
- Normal size, shape and density of the spleen. No focal lesions.
- Normal size, and contrast excretion by both kidneys. Normal parenchymal thickness. No renal masses or back pressure changes, Right lower polar small non enhancing fatty lesion measuring 10mm (likely angiolipoma).
- Gas and fluid filled duodenal diverticulum is noted.
- Normal right supra-renal glands, no masses
- Well defined hypodense left adrenal gland nodule 12mmLikely adrenal adenoma.
- No ascites
- Normal aorta, I.V.C.
- Normal filling of the urinary bladder with smooth inner surface and uniform wall thickness.
- No pelvic masses or collections. No abdominal or pelvic lymphadenopathy.
- Degenerative changes of the scanned bones with dorso-lumbar scoliosis its concavity to the right side.
- Small sclerotic bone island noted at right femoral neck.
- No aggressive bony lesions.

CONCLUSION:

- Known case of right breast cancer with bilateral suspicious pulmonary nodules as described ...for follow up.
- Other findings as described.
-

PROF/HANAN EL-AHWAL

Patient's Name: Aziza Abdul-Moneim Mohammed Al-Balaki
Date: 2026-08-25
Referred by: Prof.Dr. no doctor
Hospital: Goustave Roussey International Egypt

Pre and post triphasic Multi-Slice CT scan of the Chest and Abdomen Revealed:

Chest findings

- The scanned part of right breast revealed large malignant looking breast lesion with diffuse breast skin thickening associated with multilevel right axillary suspicious LNs, the largest measuring about (3.8 x2.5xm)
- Few bilateral pulmonary nodules seen at both lung fields, the largest seen at upper segment of left lower lung lobe measuring about (7.5 cm) ...? Metastatic for follow up.
- Patent trachea, main and segmental bronchi.
- No significant enlarged hilar or mediastinal lymphadenopathy.
- Clear pleural surfaces with no evidence of pleural effusion.
- Normal cardiac size. No pericardial effusion.
- Bilateral elastofibroma dorsi (incidental findings).



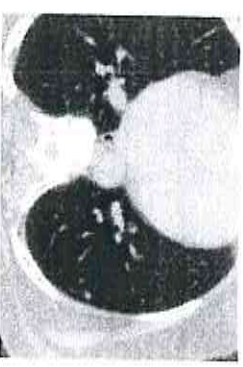

Abdomen and pelvis findings

- Enlarged liver. No abnormal attenuation values or enhancing lesions.
- No dilated intra-hepatic biliary radicles.
- Normal caliber patent Portal Vein
- Normal gallbladder. No hyperdense gall stones. Normal extrahepatic bile ducts.
- Normal size, shape and parenchymal density of the pancreas. No enhancing lesions.
- Normal size, shape and density of the spleen. No focal lesions.
- Normal size, and contrast excretion by both kidneys. Normal parenchymal thickness. No renal masses stones or back pressure changes, Right lower polar small non enhancing fatty lesion measuring 10mm (likely angiomyolipoma).
- Gas and fluid filled duodenal diverticulum is noted.
- Normal right supra-renal glands, no masses
- Well defined hypodense left adrenal gland nodule 12mm Likely adrenal adenoma.
- No ascites
- Normal aorta, I.V.C.
- Normal filling of the urinary bladder with smooth inner surface and uniform wall thickness.
- No pelvic masses or collections. No abdominal or pelvic lymphadenopathy.
- Degenerative changes of the scanned bones with dorso-lumbar scoliosis its concavity to the right side.
- Small sclerotic bone island noted at right femoral neck.
- No aggressive bony lesions.

CONCLUSION:

- Known case of right breast cancer with bilateral suspicious pulmonary nodules as described ...for follow up.
- Other findings as described.
-

PROF/HANAN EL-AHWAL

Patient's Name: Aziza Abdul-Moneim Mohammed Al-Balaki
Date: 2026-08-25
Referred by: Prof.Dr. no doctor
Hospital: Goustave Roussey International Egypt

Pre and post triphasic Multi-Slice CT scan of the Chest and Abdomen Revealed:

Chest findings

- The scanned part of right breast revealed large malignant looking breast lesion with diffuse breast skin thickening associated with multilevel right axillary suspicious LNs, the largest measuring about (3.8 x2.5cm)
- Few bilateral pulmonary nodules seen at both lung fields, the largest seen at upper segment of left lower lung lobe measuring about (7.5 cm) ...? Metastatic for follow up.
- Patent trachea, main and segmental bronchi.
- No significant enlarged hilar or mediastinal lymphadenopathy.
- Clear pleural surfaces with no evidence of pleural effusion.
- Normal cardiac size. No pericardial effusion.
- Bilateral elastofibroma dorsi (incidental findings).



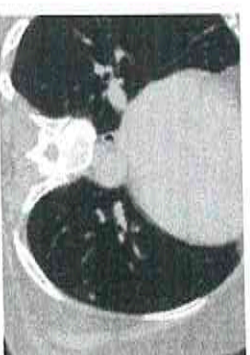

Abdomen and pelvis findings

- Enlarged liver. No abnormal attenuation values or enhancing lesions.
- No dilated intra-hepatic biliary radicles.
- Normal caliber patent Portal Vein
- Normal gallbladder. No hyperdense gall stones. Normal extrahepatic bile ducts.
- Normal size, shape and parenchymal density of the pancreas. No enhancing lesions.
- Normal size, shape and density of the spleen. No focal lesions.
- Normal size, and contrast excretion by both kidneys. Normal parenchymal thickness. No renal masses stones or back pressure changes, Right lower polar small non enhancing fatty lesion measuring 10mm (likely angiomyolipoma).
- Gas and fluid filled duodenal diverticulum is noted.
- Normal right supra-renal glands, no masses
- Well defined hypodense left adrenal gland nodule 12mm ...Likely adrenal adenoma.
- No ascites
- Normal aorta, I.V.C.
- Normal filling of the urinary bladder with smooth inner surface and uniform wall thickness.
- No pelvic masses or collections. No abdominal or pelvic lymphadenopathy.
- Degenerative changes of the scanned bones with dorso-lumbar scoliosis its concavity to the right side.
- Small sclerotic bone island noted at right femoral neck.
- No aggressive bony lesions.

CONCLUSION:

- Known case of right breast cancer with bilateral suspicious pulmonary nodules as described ...for follow up.
- Other findings as described.

PROF/HANAN EL-AHWAL

جوسناف
رونيست
مركز سرطان الثدي

أحمد
9-11



مبادرة رئيس الجمهورية
لحماية صحة المرأة المصرية

الهيئة العامة
للتنظيم
والإدارة

09/13/2026

MDT FORM

Name:	عزيزه عبدالعليم محمد الطائي	MRN:	13363
Age:	72 Y	ID:	25412040101567
Menopausal Sta	POST MENOPASUAL	Phone:*	01206763060
NRS SCORE:	0	Marital Status:	MARRIED
BMI:		Family History:	FREE
Gender		Reason Of MDT:	NEW
CO Morbidity:	DIABETIC ON ORAL HYPOGLYCEMICS	ECOG Performance Status	00 10 20 30 4
Surgical History:*	HERNIOPLASTY		

Clinical Data:

BX: INVASIVE DUCT CARCINOMA

ER: 8/8 PR: 5/8 HER2: 1+ KI67: 25%

History:

Sonomammography:

UOQ MASS LESION 7X 6X 6 CM
MULTIPLE MORE THAN 3 AXILLARY LYMPH NODES

Biomarker/Molecular

Mets Workup:

CAP PULMONARY MODULES 7 MM
AFTER REVISION OF RADIOLOGY DEPARTEMENT (FOR FOLLOW UP)

Recommendations:

FUNGATING BREAST MASS FOR POSSIBILITY OF NACT THEN RT MRM

MDT Outcome & Plan

PORTACATH , ECHO
NACT (AC X4 , TAXOTERE X 4) ,
EVALUATION US EVERY 2 CYCLES
THEN RT MRM

SIGNATURE

MEDICAL ONCOLOGY	SURGERY	RADIOLOGY	PATHOLOGY
د. محمد كبري	د. محمد الطائي		



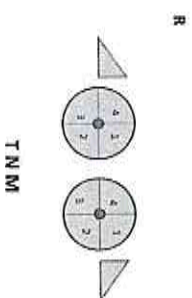

Right Side				Left Side			
Q1	Q2	Q3	Q4	Q1	Q2	Q3	Q4

Clinical Staging:

Pathological Staging: