



جوستاف روسي انترناشيونال - مصر (EPE) * طلب علاج أول مرة / متردد

إسم المريض رباعياً : حنان محمد حسين وهبه
المحافظة : الجيزة
الحى / المدينة : الهرم
رقم البطاقة : 27601151300206 رقم التليفون : 01015322051
العنوان : الطالبية
العمر (تاريخ الميلاد) : 15-01-1976 المهنة : ربه منزل
تاريخ تسجيل الإستمارة : 19-09-2026

الإقرار

أقر انا الموقع أدناه انني لا اتمتع باي نظام علاج مثل:- التأمين الصحي-القوات المسلحة-الشرطة-الهيئات-المؤسسات او اي نظام يتعارض مع نظام العلاج علي نفقة الدولة- وسوف اتحمل كافة نفقات العلاج في حالة ثبوت غير ذلك
الإخصائي الاجتماعي
التوقيع: (.....)
المقرر بما فيه
التوقيع: (.....)

التشخيص الإكلينيكي : سرطان بالثدي (مبادرة)

نتائج الأبحاث : (مرفق)

التشخيص النهائي : سرطان بالثدي (مبادرة)

خطة العلاج : أبحاث أورام اشعه مقطعيه علي البطن والصدر بالصبغه
[11127]

التعليق على التشخيص :

تقرير اللجنة الثلاثية المتخصصة

الاسم: د/محمد كيلاني
الاسم: د/ندى حسن
الاسم: د/نرمين رمضان
الوظيفة:
الوظيفة:
الوظيفة:
التوقيع:
التوقيع:
التوقيع:
أطلعت اللجنة علي لائحة العلاج الخاصة بالمجالس وتلتزم جهة العلاج بلائحة المجالس الطبية. كما تقرر اللجنة بأن البيانات المدونة فى هذا النموذج صحيحة.
تعتمد صحة البيانات المرفقة
رئيس اللجنة ومدير
المستشفى.

تتعهد المستشفى أن لا يتم تنفيذ القرار إلا بعد مراجعة الملف الطبي للمريض وإعادة مناظرة المريض بالمستشفى قبل الصرف.

أعضاء اللجنة

أ.د. / / د. / / د. /

قرار اللجنة

التشخيص النهائي :
خطة العلاج :
المستشفى :
جهة العلاج :
ملاحظات :
قسم :
نفقات :

ختم
شعار الجمهورية

مدير عام
مديرية الشؤون الصحية

رئيس
المجلس الطبي المتخصص

Name: **حنان محمد حسين وهبه**
National ID: **27601151300206**



تقرير طبي

السيد

تحية طيبة وبعد,,

بشأن تقرير طبي للمريض

إيماء للطلب المقدم من

رقم طبي:

بقسم:

نتشرف بان نوضح فيما يلي تقريراً عن حالته

تاريخ وساعة الخروج :
PM 01:17 05-07-2026

تاريخ وساعة الدخول :
--:-- yyyy-mm-dd

وبعد الكشف والفحوصات والمتابعة وجد انه

المریضة تعاني من ورم غير حميد بالثدي و تحتاج الي Contrast-enhanced CT of chest and abdomen

الوقت :

--:--

التاريخ :

05-07-2026

الطبيب المعالج :
د/شيماء لاشين



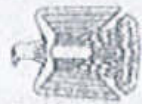

٢٠٢٦/٠٦
٩٧٨٠٠١٥١٣٠٠٠٠٢٠٦
٢٠٢٦/٠٦

٢٠٢٦/٠٦

٢٠٢٦/٠٦



٢٠٢٦/٠٦
٩٧٨٠٠١٥١٣٠٠٠٠٢٠٦
٢٠٢٦/٠٦

٢٠٢٦/٠٦

٢٠٢٦/٠٦

٢٠٢٦/٠٦

٢٠٢٦/٠٦

٢٠٢٦/٠٦

L90325211



(8)

٢٠٢٦/٠٦



مبادرة رئيس الجمهورية
لحماية صحة المرأة المصرية



05/20/2026

0

MDT FORM

Name: منال محمد حسن وافي	MRN: 9680
Age: 50 Y	ID: 27601151300206
Menopausal Sta: PRE	Phone: 01152531328
NRS SCORE:	Marital Status:
BMI:	Family History: +VE
CO Morbidity: HTN	Reason Of MDT:

Clinical Data:

BX: LT, IDC G2	R	L
ER: 8/8	PR: 0/8	HER2: +3
HER2: +3	HER2: +3	HER2: +3
HER2: +3	HER2: +3	HER2: +3

Sonomammography:

SM LT. BREAST DIFFUSE EDEMA PATTERN AND DIFFUSE SKIN THICKENING
SPICULATED MASS FORMATION
LT. AXILLARY LN MULTIPLE 3 IN NUMBERS PATHOLOGICAL BIRADS 5
T4D N1 M0

Mets Workup:

CT CAP>>FREE
BONE SCAN>> FREE

History:**Recommendations:****MDT Outcome & Plan**

In view of having cT4d Her2+ disease, start NACT AC x4 followed by
Taxotere/Herceptin/perjeta x4 guided by response then proceed with Lt MRM.



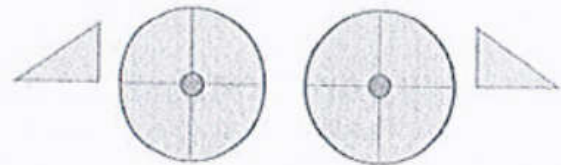

TNM

SIGNATURE

MEDICAL ONCOLOGY	SURGERY	RADIOLOGY	PATHOLOGY	Nutrition	Psychiatric
25/5/2026	25/5/2026	25/5/2026			

Patient Name : الأستاذ / حنان محمد حسين وهبه	Request No. : 13005588
Patient No. : 27601151300206	Request Date : 26/03/2026
Path No. : SR-396/26	Verification Date : 31/03/2026
Sex : Female	Financial Category : جوسفاف روسي - نفقة الدولة
Age : 50 Y	Department : Out Patient
Referring Doc :	Registered by : .marwa mohamed youss

Pathology Report

Clinical Data: Left breast 12-2 O'clock mass (BIRADs 5).
Nature of specimen: Referred block & slides (Tru-cut biopsy).

Gross examination:

One referred block labelled by (201114/26) & three referred IHC stained slides for (ER, PR & HER2) were received labelled by (201114/26).

Microscopic Examination:

- * Histological type: Invasive duct carcinoma with focal mucinous differentiation.
- * Grade 2 (differentiation 2, nuclear pleomorphism 2, mitosis 2).
- * Ductal carcinoma in situ: Absent.
- * Perineural invasion: Absent.
- * Angioinvasion: Absent.
- * Microcalcification: Absent
- * Necrosis: Focal.

IPT :

- ER: Strong nuclear reaction in 70% of tumor cells (score 8/8).
- PR: Negative nuclear reaction in tumor cells (score 0/8).
- Her2: Strong complete membrane reaction in more than 10% of tumor cells (score 3+).

Diagnosis:

Left breast mass, Referred block & slides (Tru-cut biopsy):

- Invasive duct carcinoma with focal mucinous differentiation, Grade 2.

IPT:

- ER: Positive (score 8/8).
- PR: Negative (score 0/8).
- Her2: Positive (score 3+).

Verified by :

Dr.Duaa Mohamed

Printing Date : 02/04/2026 09:30:04

Page 1 of 2

Printing By : Mrs.Mayada Hegazy



غرفة رقم (4) - الدور الأول - مبنى رقم (987) - كورنيش النيل - مصر القديمة - القاهرة - مصر
Room No. (4) - First Floor-Building No. 987- Nile Corniche - Misr El Qadema - Cairo, Egypt

Patient Name : الأستاذ / حنان محمد حسين وهبة	Request No. : 13005588
Patient No. : 27601151300206	Request Date : 26/03/2026
Path No. : SR-396/26	Verification Date : 31/03/2026
Sex : Female	Financial Category : جوستاف روسي - نفقة الدولة
Age : 50 Y	Department : Out Patient
Referring Doc :	Registered by : marwa mohamed youss

Pathology Report

* Scoring system: "ER, PR"

ASCO-CAP ER/PR Test Guideline Recommendations: proportion of cells staining (0, no staining; 1, >1%; 2, between 1% and 10%; 3, between 11% and 33%; 4, between 34% and 66% and 5, between 67%-100% of the cells staining). Intensity of positive tumor cells (0, none; 1, weak, 2, intermediate; and 3, strong). Total score from 0 to 8.

* Scoring system: "Her2"

Reference: ASCO-CAP Her2 Test Guideline Recommendations. IHC 0 (Null): as defined by no staining observed. IHC 0+ (Ultra-low): as defined by membrane staining that is incomplete and is faint/barely perceptible and within < 10% of the invasive tumor cells. IHC 1+ as defined by incomplete membrane staining that is faint/barely perceptible and within > 10% of the invasive tumor cells. IHC 2+: based on circumferential membrane staining that is incomplete and/or weak/moderate and within >10% of the invasive tumor cells or complete and circumferential membrane staining that is intense and within < 10% of the invasive tumor cells. IHC 3+: based on circumferential membrane staining that is complete, intense > 10% of tumor cells.

Signature

Dr. Walaa Ibrahim Ghoneim.

Verified by :

Dr.Duaa Mohamed

Printing Date : 02/04/2026 09:30:04

Page 2 of 2

Printing By : Mrs.Mayada Hegazy



غرفة رقم (4) - الدور الأول - مبنى رقم (987) - كورنيش النيل - مصر القديمة - القاهرة - مصر
Room No. (4) - First Floor-Building No. 987- Nile Corniche - Misr El Qadema - Cairo, Egypt

RN:	20226028940	D.O.B:	15/01/1976
atient Name:	HANAN MOHAMED HUSEN WAHBA	Sex:	Female
No.:	27601151300206		
ocation:	External Clinic		

IMMUNOPATHOLOGY

Hormone receptors

ecimen Id	992603090126	Collection Date	09/03/2026 12:48 PM
ession No	Z-IMM26-200970	Received Date	09/03/2026 12:48 PM
mple Type	Paraffin Block	Doctor	Abd ALLAH Mohamed Gamil

Immunohistochemical Report

thology number
1114-26

nical Data
breast cancer.

oss Picture :

ferred block submitted for ER/PR immunostaining.

stem Used :

ntana BenchMark ULTRA autostainer.

tibody:
ntana anti-PR[1E2] Rabbit monoclonal antibody, Ventana anti-ER[SP1] Rabbit monoclonal
tibody.

oring system :
ording to the ASCO/CAP guideline update, 2019 : Samples with 1% to 100% of tumor nuclei
sitive for ER or progesterone receptor (PgR) are interpreted as positive. If ER (not PgR), 1%
10% of tumor cell nuclei are immunoreactive, the sample are reported as ER Low Positive. A
mple is considered negative for ER or PgR if < 1% or 0% of tumor cell nuclei are
munoreactive.

red score: proportion of cells staining (0, no staining; 1, <1%; 2, between 1% and 10%; 3,
etween 11% and 33%; 4, between 34% and 66% and 5, between 67%-100% of the cells
aining). Intensity of positive tumor cells (0, none; 1, weak, 2, intermediate; and 3, strong).
tal score from 0 to 8.

mmment:

alidated on 12/03/2026 01:38 PM

Print Date: 18/03/2026 11:18 AM

Page Number: 1 of 2



www.Baheya.org



16602

مركز دة الورم
شارع علوية أول شارع الهرم بجوار دة الجيزة

مستشفى دة الشيخ زايد

IRN:	20226028940	D.O.B:	15/01/1976
atient Name:	HANAN MOHAMED HUSEN WAHBA	Sex:	Female
No.:	27601151300206		
ocation:	External Clinic		

SURGICAL PATHOLOGY

Biopsy Small - (1 Site)

ecimen Id	992603070131	Collection Date	07/03/2026 12:57 PM
ession No	Z-SUR26-201114	Received Date	07/03/2026 12:57 PM
mple Type	Tissue	Doctor	Abd ALLAH Mohamed Gamil

Clinical Information

breast 12-2 o'clock highly suspicious altered parenchyma mounting to mass formation (RADS 5).

Gross Picture

issue cores 0.5-1.3 cm

Microscopic Picture

case of invasive micropapillary carcinoma, grade 2. No DCIS component nor lymphovascular emboli were detected. Stroma is desmoplastic with mild inflammatory cell reaction.

Diagnostic Summary

Tumor type:

invasive micropapillary carcinoma, grade 2.

Laterality

ft

Specimen type:

i-guided biopsy

Location

-2 o'clock

Histological grade

Tostis score (1-3):

Ductular formation score (1-3):



Patient Name : حنان محمد حسين وهبة
MRN : 20226028940
Date of Birth : 15/01/1976
Specimen Id : 992603050135
Sample Type : Serum

Gender : Female
Location : Surgical Oncology Z
Collection Date : 05/03/2026 12:33
Validation Date : 05/03/2026 13:58

CHEMISTRY

Test	Results	Unit	Reference Range
reatinine	0.65	mg/dl	(0.46 - 0.82)

Validated by: Hussien Mohamed Ali Mohamed

Lab. Manager
Dr. Lamiaa A. Fathalla

Patient Name	: حنان محمد حسين وهبة	Gender	: Female
MRN	: 20226028940	Location	: Surgical Oncology Z
Date of Birth	: 15/01/1976	Collection Date	: 05/03/2026 12:33
Specimen Id	: 992603050134	Validation Date	: 05/03/2026 14:55
Sample Type	: Plasma		

HEMATOLOGY HEMOSTASIS

Test	Results	Unit	Reference Range
ontrol	12.7		
T	12.7	Sec	(11 - 14)
oncentration	100		(70 - 100)
IR	1		(0 - 1)
atio	1		

Validated by: Hussien Mohamed Ali Mohamed

Lab. Manager
Dr. Lamiaa A. Fathalla

PATIENT NAME: HANAN MOHAMED HUSEN WAHBA

GENDER: Female

DATE : 07-Mar-2026 10:23 AM

PATIENT ID: 20226028940

AGE: 50 y

ORDER: Z361969,Z361970

**POST CONTRAST MULTI-SLICE CT SCAN OF THE CHEST,
ABDOMEN AND PELVIS WITH TRIPHASIC LIVER STUDY****TECHNIQUE:**

- Multislice helical CT acquisition with automatic IV low osmolar non-ionic contrast medium infusion 80 ml.

FINDINGS:**1-CHEST**

- Diffusely dense enhancing left breast parenchyma mounting to mass formation measuring roughly 8.5x4.5 cm. Associated moderate overlying skin thickening.
- Left axillary level I pathologically enlarged lymph nodes, the largest measuring 20x18 mm.
- Clear both lung fields. No sizable pulmonary nodules, masses, areas of consolidation or cavitary lesions.
- No CT evidence of pathologically enlarged hilar or mediastinal lymph nodes.
- No evidence of pleural effusion, pleural thickening or masses seen.
- Normal cardiac size and shape with no gross abnormality of the cardiac chambers.
- No pericardial effusion detected.

2- ABDOMEN AND PELVIS

- The liver is of average size with homogenous CT texture. No focal lesions or intra-hepatic or extra-hepatic biliary radicles dilatation..
- Patent homogenously enhancing portal vein and its main branches as well as its main tributaries.
- Normal appearance of the pancreas, spleen, kidneys, adrenals, aorta, I.

PATIENT: HANAN MOHAMED HUSEN WAHBA, 20226028940, Female, 50 y

Report version 2, 07-Mar-2026 03:48 PM

Page 1 of 2

V.C and the pelvic organs.

- Smooth filling of the urinary bladder with no filling defects or diverticular outpouching.
 - No pathologically enlarged abdominal or pelvic lymph nodes.
 - No abdominal or pelvic masses or collections.
 - **The revised bone window revealed:**
1. No CT evidence of vertebral collapse or extra-osseous soft tissue component.

Opinion:

- Left breast neoplastic process with ipsilateral pathological axillary lymph nodes.
- No CT evidence of pulmonary or hepatic deposits.

Reported By,
Dr. Esraa Saleh,
Dr. Mennatallah Mohamed, MD

07-Mar-2026 03:48 PM

PATIENT: HANAN MOHAMED HUSEN WAHBA, 20226028940, Female, 50 y

Report version 2, 07-Mar-2026 03:48 PM

Page 2 of 2



جمهورية مصر العربية
بطاقة تحقيق الشخصية

حنان
محمد حسين وهبه
١٧ ش عثمان محرم-الطالبيه
الهرم - الجيزه

١٩٧٦/٠١/١٤

٢٧٦.١١٥١٣.٠٢.٦

LP0325211

٢٠٢٦/٠١/١٤ ٢٧٦.١١٥١٣.٠٢.٦

بدون عمل
أنثى
مسلمة

البطاقة سارية حتى ٢٠٣٢/٠١/١٤

١

ECHO REPORT

NAME: med. 3. rlio

DATE: 19/8/2026

ID NUMBER: /

SEX: AGE:

EF	64%	55-75%	PWT	0.7	0.6-1.1cm
LVEDD	4.8	3.5-5.8cm	AO.R	2.3	3-3.7cm
LVESD	2.5	2-4cm	LA	3.7	2-4cm
FS	30%	25-45%	RV		0.7-2.3cm(supine)
SWT	0.8	0.6-1.1cm	AO.CUSP		1.5-2.6cm

LV Dimensions Normal

LV Wall Thickness Normal

LV Diastolic Function Normal

SWMA no. RMA

LA and Ao Root Dimensions Normal

Mitral Valve Normal

Aortic Valve Normal

Tricuspid Valve trivial TR

Pulmonary Valve

Right Side and Systolic Function TAPSE: 2.5

Intracardiac Masses and Effusion

DR.

DR. Z. Z. Z.