

--

Name: رضا عبد الحميد احمد علي National ID: 28105130104004	

--	---

تقرير طبي

السيد
تحية طبية وبعد,,

إيماء للطلب المقدم من	بشأن تقرير طبي للمريض
بقسم:	رقم طبي:

نتشرف بان نوضح فيما يلي تقريرنا عن حالته
--

تاريخ وساعة الدخول : -- --:-- yyyy-mm-dd	تاريخ وساعة الخروج : PM 01:17 05-07-2026
---	---

وبعد الكشف والفحوصات والمتابعة وجد انه
--

المریضة تعاني من ورم غير حميد بالثدى و تحتاج الي Further investigations and imaging

التاريخ : 05-07-2026	الوقت : -- --:--
	الطبيب المعالج : د/شيماء لاشين

جمهورية مصر العربية
بطاقة حقوق الشخصية

رضا
عبد الحميد احمد على
عمارة ١٠٣ - مدينة مكي
الجيزة - الجيزة

٢٨١٠٥١٣٠١٤٠٠٤

LA2242052



٢٠٢٥/٠٢/٢٨ ٢٨١٠٥١٣٠١٤٠٠٤
حاصلة على بكالوريوس هندسة اجتماعية
مستلمة
التي

البطاقة سارية حتى ٢٠٢٨/٠٢/٢٨






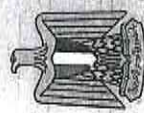

Handwritten signature in blue ink.



مبادرة رئيس الجمهورية
لدعم صحة المرأة المصرية

بنك الدم
مصر

MDT FORM 30 / 8 / 20 22 G

Name	رانيا عبد الحاميد احمد	MRN	C. CC / C7V1
Age	41 yr	ID	٤٨١٠٥١٢٠١٤٣٤
Menopausal status	premenopausal	Phone	- ١١٤٤٤٥١٠
NRS SCORE		marital status	married
BMI		Family history	- ve
Co morbidity	- ve	REASON OF MDT	

Clinical Data			
Bx:	Mixed IDC & ILC II		
ER:	8/8	PR:	7/8
HER 2:	-ve	Ki67:	5%
Sonomammography: SM (ACRC) Lt breast retro areolar Mass 12°c - 24 X 17.5 mm - nonspecific LND			
Mets Workup: - Cis e Contrast CAP → Free			



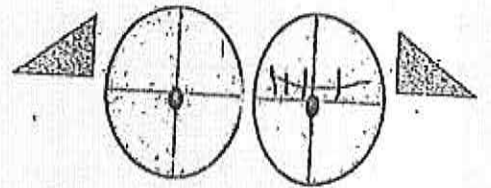

T N M

Recommendations:	upfront Lt simple mastectomy + sentinel LNB (30/8/22) - Tumor size 1.9 X 1.2 cm pT1c N0/5 - For MDT
------------------	---

MDT OUTCOME & PLAN

for N DC (Tardar/Endowh)
~~for N DC~~ Tardar/Endowh
Abone Scan

SIGNATURE

MEDICAL ONCOLOGY

SURGERY

RADIOLOGY

PATHOLOGY

Nutrition

psychiatric

for N DC

for N DC

for N DC

Patient Name: Re-la Abd Al Hamid Ahmed Ali	Date : 15/06/2022
Exam : MAMMOGRAPHY BOTH	Age : 41 Year(s)
Medical ID: 689	

Combined bilateral breast mammography and complementary ultrasound

Indication:

left breast palpable lump.

Technique

- Bilateral MLO and CC views
- Bilateral breast ultrasound

Report:

- Heterogenous dense fibro glandular density (ACR C)
- Left breast shows retro areolar spiculated irregular mass lesion, of high density.
- Complementary ultrasound revealed left breast retro areolar irregular spiculated hypoechoic mass lesion, with subtle vascularity detected within on color Doppler, seen at 12 o'clock position 10mm from the nipple which is reaching to nipple, measuring 24 x 17.5mm, consistent to the palpable lump with confluence of ducts dilated within lesion
- Right retro areolar dilated ducts reaching to 3.3mm with inspissated secretions.
- Normal skin thickness, and nipple-areola complex.
- Nonspecific axillary LN.

Opinion:

- Left breast UOQ suspicious looking mass lesion (BIRADS 4) for histopathological correlation.
- right breast duct ectasia (BIRADS 2)

Yours truly

Signature Dr. Nehal Hamdy

15/06/2022 2:21 PM



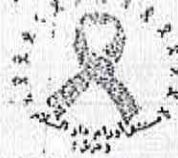

Patient Name: Rifa Abd Al-Jarid Ahmed Ali	Date: 18/07/2022
Exam: CT ABDOMEN & PELVIS WITH CONTRAST	Age: 41 Yea (s)
Medical ID:	Ref ID: 13476

POST CONTRAST MULTI-SLICE CT SCAN OF THE CHEST, ABDOMEN, AND PELVIS: -

Findings:

I Chest:-

- Left breast UIQ partially obscured dense lesion for sonomammography correlation.
- Clear both lung fields. No sizable pulmonary nodules, masses, areas of consolidation or cavitary lesions.
- No hilar or mediastinal lymph nodes.
- No evidence of pleural effusion, pleural thickening or masses seen.
- Normal cardiac size and shape with no gross abnormality of the cardiac chambers. No pericardial effusion detected.
- Normal CT appearance of the thoracic aorta and the great vessels.

II Abdomen & pelvis:

- Enlarged liver with homogenous CT texture. No focal lesions or contour irregularities.
- Patent homogeneously enhancing portal vein and its main branches as well as its main tributaries.
- No intra-hepatic or extra-hepatic biliary radicles dilatation.
- Normal size & parenchymal texture of the spleen with no focal lesions seen.
- Normal size, parenchymal thickness & density of both kidneys with no stones or back-pressure changes.
- Normal appearance of the pancreas, aorta, I.V.C and both suprarenals.
- Smooth filling of the urinary bladder with no filling defects or diverticular outpouching.
- Normal appearance of the other pelvic organs.
- No abdominal or pelvic masses or collections.

Opinion:



Patient Name	: الأستاذ / رضا عبد الحميد احمد علي	Request No.	: 13003742
Patient No.	: 28105130104004	Request Date	: 10/08/2022
Path No.	: 2281/22	Verification Date	: 28/08/2022
Sex	: Female	Financial Category	: ارقام دار السلام - فئة الادوية
Age	: 41 Y	Department	: Out Patient
Referring Doc :		Registered by	: Ali mostafa

Pathology Report

CLINICAL DATA: Left breast cancer

NATURE OF SPECIMEN: Left SM & Left SLN biopsy

GROSS EXAMINATION:

- Procedure: Left simple mastectomy specimen measured 15x10x2 cm with covering skin ellipse measured 14x11 cm.
- Tumor extent : An ill defined firm greyish white mass
- Size: 1.9x1.9x1.2 cm
- Skin involvement: Nipple & areola were unremarkable grossly
- Distance from margins: 1 cm away from deep margin
- Lymph nodes number and size: Fibrofatty tissue piece measured 3x3 cm enclosing 4 SLNs up to 0.5x0.5 cm.
- Frozen section: Free SLNs (0/5)

MICROSCOPIC EXAMINATION:

- Histological type: Invasive lobular carcinoma
- Grade (differentiation+ nuclear pleomorphism + mitosis): Grade II (3+2+1)
- Angiolinvasion: No
- Skin involvement: Free nipple and areola
- Lymph node involvement: Free SLNs (0/5)
- Resection Margins: Free margins
- Additional pathological features: Foci of atypical lobular hyperplasia/lobular neoplasia.

Verified by :
saamah sayed

Printing Date : 28/08/2022 14:00:00

Page 1 of 2

Printing By : saamah sayed



Patient Name : الأستاذ / رضا عبد الحميد احمد علي
Patient No. : 28105130104004
Path No. : 2281/22
Sex : Female
Age : 41 Y
Referring Doc :

Request No. : 13003742
Request Date : 10/08/2022
Verification Date : 28/08/2022
Financial Category : فئة الدولة
Department : اورام دار السلام
Registered by : Out Patient
: Ali mostafa

Pathology Report

DIAGNOSIS:

- Left Simple Mastectomy & Left SLN biopsy :
- Invasive lobular carcinoma, grade II with foci of atypical lobular hyperplasia/lobular neoplasia.
- Free deep margin
- Free nipple and areola
- Free SLNs (0/5)
- Stage : pT1c , pN0

Prof. Dr. Gamal Abdelatty
Dr. Samah Sayed

[Signature]

JB
2)

Verified by :
saamah sayed

ig Date : 28/08/2022 14:00:00

Printing By : saamah sayed

[Signature]

Psychiatric