

العمر(تاريخ الميلاد) : 1967-06-22 المهنة : ربه منزل

رئيس
المجلس الطبي المتخصص

--

Name: صباح محمد رفاعي عطالله National ID: 26706222101547	

---	---

تقرير طبي

السيد
تحية طبية وبعد,,

إيماء للطلب المقدم من	بشأن تقرير طبي للمريض
بقسم:	رقم طبي:

نتشرف بان نوضح فيما يلي تقريرنا عن حالته
--

تاريخ وساعة الدخول : -- --:-- yyyy-mm-dd	تاريخ وساعة الخروج : PM 01:17 05-07-2026
---	---

وبعد الكشف والفحوصات والمتابعة وجد انه
--

المریضة تعاني من ورم غير حمید بالثدي و تحتاج الي Contrast-enhanced CT scan of the abdomen and chest.
--

التاريخ : 05-07-2026	الوقت : -- --:--
	الطبيب المعالج : د/شيماء لاشين

جمهورية مصر العربية
بطاقة تحقق الشخصية

صباح
محمد رفاعي عطالله
قرية دهب شور
مركز البرشين - الجيزة



٢٦٧.٦٢٢٢١.١٥٤٧

IN1794491



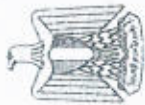

٢٠٦/٠٨ ٢٦٧.٦٢٢٢١.١٥٤٧
ربة منزل

متزوجة
مسلمة
عطيہ رياض امام منسى
البطاقة سارية حتى ٢٠٢٧/٠٨/٢٥



Patient Name : الأستاذة / صباح محمد رفاعي
Patient No. : 26706222101547
Path No. : 1346/25
Sex : Female
Age : 58 Y
Referring Doc :

Request No. : 13007447
Request Date : 16/04/2025
Verification Date : 27/04/2025
Financial Category : مملكة - مملكة
Department : Out Patient
Registered by : Mrs. Mayada Hegazy

Pathology Report

Clinical Data: Right breast mass.

Nature of Specimen: Tru cut biopsy collected at 15/4/2025.

Gross Examination:

- 4 grayish white tissue cores up to 1.2 cm, totally submitted.

Microscopic Examination:

- * Histological type: Invasive duct carcinoma.
- * Grade (differentiation+ nuclear pleomorphism+ mitosis): Grade II (3+2+1).
- * DCIS: Focal DCIS.
- * Angioinvasion: No.
- * Perineural invasion: No.
- * Additional pathological findings: Calcification.
- * IPT:
- ER: Strong nuclear reaction in 90% of tumor cells (Allred score 8/8).
- PR: Strong nuclear reaction in 30% of tumor cells (Allred score 6/8).
- Her2: No membrane reaction in the tumor cells (score 0).
- Ki67: 25% nuclear reaction of tumor cells.

Diagnosis:

Right breast mass, Tru cut biopsy:

Invasive duct carcinoma G II with focal DCIS.

IPT:

- ER: Positive (score 8/8).

- PR: Positive (score 6/8).

- Her2: Negative (score 0).

- Ki67: Positive in 25% of tumor cells

Verified by :

DR. Menna Nabil

Printing Date : 29/04/2025 09:53:39

Page 1 of 2

Printing By : Mrs. Mayada Hegazy



شرفة رقم (4) - الدور الاول - مبنى رقم (987) - كورنيش النيل - مصر الجديدة - القاهرة - مصر
Room No. (4) - First Floor - Building No. 987 - Nile Corniche - Mier El Qadema - Cairo, Egypt



Presidential Initiative for Women's Health - Pathology Lab
المبادرة الرئاسية لصحة المرأة - معمل الباثولوجي

Patient Name : الأستاذة / صياح محمد رفاعي
Patient No. : 26706222101547
Path No. : 1346/25
Sex : Female
Age : 58 Y
Referring Doc :

Request No. : 13007447
Request Date : 16/04/2025
Verification Date : 27/04/2025
Financial Category : اورام دار السلام - ميانور
Department : Out Patient
Registered by : Mrs. Mayada Hegazy

Pathology Report

Signature
Prof. Dr. Lubna Omar.
Dr. Menna Nabil.

Verified by :
DR. Menna Nabil

Printing Date : 29/04/2025 09:53:39

Page 2 of 2

Printing By : Mrs. Mayada Hegazy



غرفة رقم (4) - الدور الأول - ميانور رقم (987) - كورنيش النيل - مصر القديمة - القاهرة - مصر
Room No. (4) - First Floor-Building No. 987- Nile Corniche - Mizr El Qadema - Cairo, Egypt

Patient Name: Sabah Mohamed Refaie Atalla	Date : 29/04/2025
Exam : C.T CHEST	Age : 58 Year(s)
Medical ID: 1242/2025	Pat. ID: 98904

NON-CONTRAST MULTI-SLICE CT SCAN OF THE CHEST, ABDOMEN AND PELVIS:

- Reported case of right breast cancer.

I Chest:

- Right breast skin thickening and asymmetrical density.
- Enlarged right axillary level, I, II and III lymph nodes the largest measures 2.5 X 1.3 cm.
- Left axillary subcutaneous soft tissue with related calcific foci measuring 1.6 X 2.4 cm.
- Prominent right internal mammary lymph nodes reaching 6 mm.
- Widespread bilateral pulmonary nodules the largest is middle lobar measuring 10 mm.
- Prominent subcentimeteric mediastinal lymph nodes.
- Mild pericardial effusion.
- No pleural collection, pleural thickening or masses.
- No cardiac gross enlargement.

II Abdomen & pelvis:

- The liver is enlarged showing homogenous parenchymal attenuation. No sizable focal lesions on non-contrast basis.
- No intra-hepatic or extra-hepatic biliary radicles dilatation.
- Normal non contrast CT appearance of the spleen, pancreas, kidneys and suprarenals glands.
- Averagely filled urinary bladder showing no sizable diverticular outpouching.
- No pathological abdominal or pelvic lymph node enlargement.
- No ascites.
- No sizable worrisome osseous lesions.

Opinion:

- Reported case of right breast cancer revealed:

Patient Name: Sabah Mohamed Refaie Atalla	Date : 29/04/2025
Exam : C.T CHEST	Age : 58 Year(s)
Medical ID: 1242/2025	Pat. ID: 98904

- Widespread bilateral pulmonary nodules mostly metastatic.
- No sizable hepatic deposits on non-contrast basis.
- Mild pericardial effusion.

Dr. Mohamed Mohsen, M.D.

09/14/2026

MDT FORM

Name:	Sape Mohammoud Refai Attiah	MRN:	6482
Age:	59 Y	ID:	26706222101547
Menopausal Sta	post	Phone:	011540810635
NRS SCORE:		Marital Status:	
BMI:		Family History:	-ve
CO Morbidity:	free	Reason Of MDT:	

Clinical Data:

BX: R

ER: PR: HER2: KI67: L

Sonomammography:

Mets Workup:

History:

postm rt breast cancer ct4b n1 m1 initial cts bilat pulmonary nodules largest 10 mm bs free no osseous lesions in initial cts and bs idc 2 er8/8 pr6/8 her2-ve ki 25% st femara from 6/2025 till now cts 5/3/2026 sd of osseous lesions newly developed mixed lytic and sclerotic lesions d3 d4 l3 iliac bone

t received faslodex , librance for 3 months

CT CAP 27-7-2026 > -CHEST: progressive course regarding size right breast retro-areolar nodule measures about 17x15 mm compared to 13x11 mm. with still noted nipple retraction and overlying skin thickness measures about 7 mm for sono Still mammograph -the examined skeleton rather stationary course of multiple sclerotic lesions of D3, D4, L3 and bilateral iliac bones for further bone sc

T N M

Pt reported clinical regression of breast mass after dr khaled cons >> Ct s showing stationary course to continue on faslodex , librance

mdt 1/9/2026 >> After revision of radiology images and examination, the patient us stationary and mass is clinically responding

approval refused from MOH with responding as DP

Recommendations:

MDT Outcome & Plan

afintor /aromasine

SIGNATURE

MEDICAL ONCOLOGY	SURGERY	RADIOLOGY	PATHOLOGY	Nutrition	Psychiatric
☒	☒	☒	☒	☒	☒

د. نوره محمد
د. نوره محمد