



|  |
|--|
|  |
|--|

|                                                                               |                                                                                     |
|-------------------------------------------------------------------------------|-------------------------------------------------------------------------------------|
| <b>Name:</b> لحظي قلّس عبد الشّهد الحظي<br><b>National ID:</b> 25902012600818 |   |
|-------------------------------------------------------------------------------|-------------------------------------------------------------------------------------|

|           |
|-----------|
| تقرير طبي |
|-----------|

|                  |
|------------------|
| السيد            |
| تحية طيبة وبعد,, |

|                       |                       |
|-----------------------|-----------------------|
| إيماء للطلب المقدم من | بشأن تقرير طبي للمريض |
| بقسم:                 | رقم طبي:              |

|                                          |
|------------------------------------------|
| نتشرف بأن نوضح فيما يلي تقريراً عن حالته |
|------------------------------------------|

|                                             |                                             |
|---------------------------------------------|---------------------------------------------|
| تاريخ وساعة الدخول :<br>-- --:-- yyyy-mm-dd | تاريخ وساعة الخروج :<br>PM 01:17 05-07-2026 |
|---------------------------------------------|---------------------------------------------|

|                                        |
|----------------------------------------|
| وبعد الكشف والفحوصات والمتابعة وجد أنه |
|----------------------------------------|

|                                                     |
|-----------------------------------------------------|
| A patient of lung cancer for Docetaxel chemotherapy |
|-----------------------------------------------------|

|                         |                                   |
|-------------------------|-----------------------------------|
| التاريخ :<br>05-07-2026 | الوقت :<br>-- --:--               |
|                         | الطبيب المعالج :<br>د/شيماء لاشين |



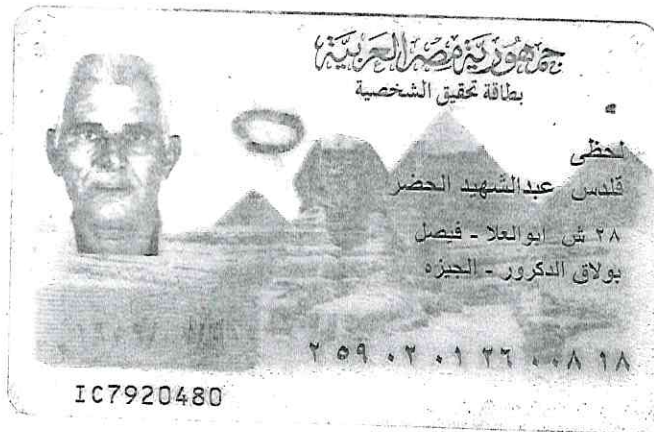

٢٥٩٠٢٠١٣٦٠٠٨١٨

١٠٧٣٥٥١٢٦



7

Patient's Name: Lahzi Qaldas Abdulshaheed  
Date: 2026-07-01  
Referred by: Prof.Dr. no doctor  
Hospital: Goustave Roussey International Egypt

**MULTISLICE NON CONTRAST CT SCAN OF THE CHEST:**

**TECHNIQUE:** Multislice axial CT images of the chest with multiplanar reconstruction. No IV contrast was used.

**FINDINGS:**

- Reported case of right lung cancer
- Reduced right hemithorax with ipsilateral mediastinal shift and subsequent left lung compensatory hyperinflation and retrosternal herniation.
- Right ill-defined heterogeneous hilar mass lesion with hyperdensities with endobronchial spread totally obliterated right main bronchus and extending to trachea with subsequent total right lung collapse. Associated enlarged paratracheal lymph nodes
- Underlying right encysted hydropneumothorax
- Left multiple ground glass nodular densities and tree in bud suggestive of superimposed inflammatory process for clinical and lab correlation
- No left plural or pericardial collection.
- No gross cardiomegaly
- Dorsal spondylosis.
- 

Dr.Nourhan Ewis

د. نورا عيسى  
عاطف  
د. نورا عيسى  
٢٠٢٦/٧/٧

To whom it may concern

Mr. Abdullah, 67 years old  
female (male) patient presented with diagnosis RA

She/He was referred to us for ( radical / adjuvant / Neoadjuvant / palliative ) Radiotherapy

She (He) has received (3D/IMRT) radiotherapy to... *Pb...lung*

At Dose: 30...Gyl...to...w.

Additional ( Boost) ; yes/ no. at dose .....Gy/.....fx/.....w  
(sequential / concomitant)

Started: 5/19/2026

ended: 6.19.2026. With good tolerance.

Head of department  
*Dr. Henry William*

2/2/2018