



جوستاف روسي انترناشيونال - مصر (EPE) * طلب علاج أول مرة / متدد

إسم المريض ربيعاً : شيماء ياسين محمود سليمان

العنوان : مم

الحي / المدينة : شبرا الخيمة

المحافظة : القليوبية

تاريخ تسجيل الإستمارة : 21-09-2026

رقم التليفون : 01285079825

رقم البطاقة : 28606081400963

العمر (تاريخ الميلاد) : 08-06-1986 المهنة : ربه منزل

الإقرار

أقر انا الموقع أدناه انني لا اتمتع باي نظام علاج مثل:- التأمين الصحي-القوات المسلحة-الشرطة-الهيئات-المؤسسات او اي نظام يتعارض مع نظام العلاج علي نفقة الدولة- وسوف اتحمل كافة نفقات العلاج في حالة ثبوت غير ذلك

الإحصائي الاجتماعي (.....) التوقيع: (.....)

المقرر بما فيه (.....) التوقيع: (.....)

التشخيص الإكلينيكي : سرطان بالثدي (مبادرة)

نتائج الأبحاث : (مرفق)

التشخيص النهائي : سرطان بالثدي (مبادرة)

خطة العلاج : أبحاث أورام تصوير مقطعي للصدر والبطن والحوض بالصبغة

قسم العلاج :
الأورام

[11129]

التعليق على التشخيص :

تقرير اللجنة الثلاثية المتخصصة

الاسم : د/محمد كيلاني الوظيفة : التوقيع :
الاسم : د/ندى حسن الوظيفة : التوقيع :
الاسم : د/نرمين رمضان الوظيفة : التوقيع :

أطلعت اللجنة علي لائحة العلاج الخاصة بالمجالس وتلتزم جهة العلاج بلائحة المجالس الطبية. كما تقر اللجنة بأن البيانات المدونة فى هذا النموذج صحيحة.

تعتمد صحة البيانات المرفقة
رئيس اللجنة ومدير
المستشفى.

تتعهد المستشفى أن لا يتم تنفيذ القرار إلا بعد مراجعة الملف الطبي للمريض وإعادة مناظرة المريض بالمستشفى قبل الصرف.

أعضاء اللجنة

أ.د. /د. /د. /د.

قرار اللجنة

التشخيص النهائي :
خطة العلاج :
المستشفى : قسم :
جهة العلاج : نفقات :
ملاحظات :

ختم
شعار الجمهورية

مدير عام
مديرية الشؤون الصحية

رئيس
المجلس الطبي المتخصص

Name: شيماء ياسين محمود سليمان
National ID: 28606081400963



تقرير طبي

السيد

تحية طيبة وبعد,,

بشأن تقرير طبي للمريض

إيماء للطلب المقدم من

رقم طبي:

بقسم:

نتشرف بأن نوضح فيما يلي تقريراً عن حالته

تاريخ وساعة الخروج :
PM 01:17 05-07-2026

تاريخ وساعة الدخول :
-- --:-- yyyy-mm-dd

وبعد الكشف والفحوصات والمتابعة وجد أنه

المریضة تعاني من ورم غير حميد بالثدي و تحتاج الي Contrast-enhanced CT of chest, abdomen and pelvis.

الوقت :

-- --:--

التاريخ :

05-07-2026

الطبيب المعالج :
د/شيماء لاشين

Doctor

شيماء
ياسين محمود سليمان
مساكن اسكو بلوك - يهتيم
شبرا الخيمة ثان - القليوبية

٢٨٦٠٦٠٨١٤٠٠٩٦٣

LC4430729

بطاقة تحقيق الشخصية

جمهورية مصر العربية

National ID - Front [IDOC-VPEID-FRONT]

الأوامر

chest:.....

Temp:.....

Oral mucositis:.....

Canula site infection.....

* C.I.D: severe bony ridges, especially at Lt. Lt.

* For:

W6 Taxol 160mg Today Saltier ches

W7 Taxol 160mg on 26/6/2022 (C.I.D)

W8 Taxol 160mg on 3/7/2022 (C.I.D)

* Bone scan: - requested & pending.

c.c.c 17/19 التاريخ: Control oc 40mg 1x1x30d.

الوقت: Paramol 500mg 2x2x30d. W6

الأوامر

chest:.....

Temp:.....

Oral mucositis:.....

Canula site infection.....

W7 taxol
Cph/D. B
26/6/2022

W8 Taxol
Cl. Ph. 3/7/2022

17/7/2022

W10

W10

W10

W10

W10

W10

W10

W10

W10

W10



chest:.....
Temp:.....
Oral mucosi

Canula site inrection.....

* CID: severe bony aches, especially a

* For:

w6 Taxol 160mg Today
w7 Taxol 160mg on 26/6/2022
w8 Taxol 160mg on 3/7/2022

* Bone scan: requested & pending

Control 40mg 1x1x3
Paramol 500mg 2x2

chest:.....
Temp:.....
Oral mucositis:.....
Canula site infection.....

17/7/2022

w10

التاريخ: 1 / 1
الوقت:

Handwritten signature and date 15/7/2022



مبادرة رئيس الجمهورية
لحصد صحة المرأة المصرية

الملكة المصرية
سماح

C.C.C/1/14 MDT FORM

Name	سماح
Age	25
MRN	C.C.C/1/14
ID	1510.09100
Co morbidity	HTN +ve Family history (Grandmother (Heart)



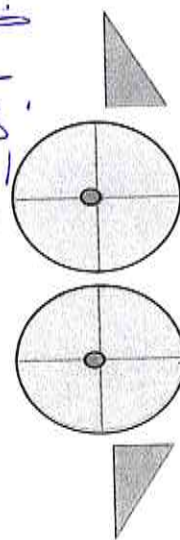

C.A.R. 1/14/2014
Clinical Data

Bx: IDC G2	SM: 1.8 x 1.2 x 0.8 cm at 10 o'clock
IHC: ER: +ve PR: +ve Her2: -ve Ki67: 8%	Mets Workup: -ve
CT No Ms	

COMMENT:
For CESM → if unifocal BCS & SNB, if multifocal or multicentric → R-melt

14-2-2014 BCS+SN. done → R-T2 NoMs
MDT OUTCOME & PLAN (2.5C1)

for Adv. also ACX → T2 x 12
the PORT →
2.5C1

SIGNATURE			
MEDICAL ONCOLOGY	SURGERY	RADIOLOGY	PATHOLOGY
محمد	محمد	محمد	محمد

Handwritten signatures and initials in the bottom left corner.



Presidential Initiative for Women's Health - Pathology Lab
المبادرة الرئاسية لصحة المرأة - معمل الباثولوجي



Patient Name : الأستاذ / شيماء ياسين محمود
Patient No. : 28606081400963
Path No. : 243/22
Sex : Female
Age : 35 Y
Referring Doc :

Request No. : 13000831
Request Date : 25/01/2022
Verification Date : 08/02/2022
Financial Category : أورام دار السلام - مبداء
Department : Out Patient
Registered by : marwa mohamed youss

Pathology Report

Clinical Data:
Breast cancer.

Nature of the specimen:
WLE & sentinel lymph nodes biopsy

Gross Examination:

Four specimens wer received:

- 1- WLE specimen measured 8x7x2.5cm. Cut section revealed a fairly defined greyish white mass measured 2.5x2.5x2cm.
- Distance from margins: superficial 0.1cm (least), deep 1cm, medial 2cm, lateral 0.3cm, superior 1cm, inferior 3cm.
- 2- Sentinel lymph nodes specimen measured 3x1.5cm, including 4 lymph nodes, up to 1x0.9cm.
- 3- Extra superficial margin specimen measured 9x5x1cm, skin covering 7x1.5cm.
- 4- Extra lateral margin specimen measured 6x5cm

Microscopic examination:

- Histological type: Invasive duct carcinoma, with DCIS less than 5%.
- Grade 2 (differentiation+ nuclear pleomorphism + mitosis): G (2+2+2)
- Positive perineural invasion
- Angioinvasion: No
- Lymph node involvement: All sentinel lymph nodes were free (0/3).
- Resection Margins: All margins were free, including extra superficial and extra lateral margins
- Additional pathologic findings: No
- Frozen section: All sentinel lymph nodes were free (0/4). All margins were free, including extra superficial and extra lateral margins.

Verified by :

Printing Date : 10/02/2022 11:57:25

Page 1 of 2

Printing By : marwa mohamed youss

Patient Name : الأستكدة / منيرة - حسن

Request No. : 132993

Patient No. : 28606081400963

Request Date : 16/12/2021

Patient Age : 41/12/21

Verification Date : 29/12/2021

Sex : Female

Financial Category : أورام دار السلام - مياثرو

Age : 41 Y

Department : Out Patient

Referring Doc :

IHC No :

Registered by : marwa mohamed yousse

IMMUNOHISTOCHEMISTRY REPORT

Clinical Data

Left breast mass

Nature of the specimen

Excised biopsy

Process examination

Multiple gray white tissue cores up to 1cm, totally submitted. Sections prepared from paraffin block for immunohistochemistry- staining using Bench Mark ULTRA system for ER, PR,HER2, ER clone (1E2), PR clone (SP1), Ki67 clone (4B5) & Ki67 clone (30-9)

Microscopic examination

- Histological type IDC
- Carcinoma
- Angioinvasion no
- T ductal carcinoma in situ, Positive

Diagnosis

Left breast mass, tru cut biopsy

Invasive duct carcinoma GII

Markers

ER negative nuclear reaction in tumor cells (Allred score 0/8)

PR negative nuclear reaction in tumor cells (Allred score 0/8)

HER2 negative membrane reaction in tumor cells (score 0)

Ki67 10 % nuclear reaction

Prof. Gamal Abdelaty

Verified by

Rana fathy

Printing Date : 10/02/2022 10:23:27

Page 1 of 2

Printed By : marwa mohamed yousse



Presidential Initiative for Women's Health - Pathology Lab
المبادرة الرئاسية لصحة المرأة - معمل الباثولوجي



Patient Name	: الأستادة / شيما ياسين محمود	Request No.	: 13000831
Patient No.	: 28606081400963	Request Date	: 25/01/2022
Path No.	: 243/22	Verification Date	: 08/02/2022
Sex	: Female	Financial Category	: أورام دار السلام - مبتلة
Age	: 35 Y	Department	: Out Patient
Referreing Doc :		Registered by	: marwa mohamed youss

Pathology Report

Diagnosis:

WLE & sentinel lymph nodes:

Invasive duct carcinoma grade II, with DCIS less than 5%.

All sentinel lymph nodes were free (0/4).

All margins were free.

Stage: pT2, pN0

Prof. Dr. Amal Hareedy

Dr. Abdulrahman Ibrahim

Verified by :

Printing Date : 10/02/2022 11:57:25

Page 2 of 2

Printing By : marwa mohamed youss

Ministry Of Health
Specialized Medical Centers
Dar El Salam Cancer Hospital
Radiology Department



وزارة الصحة والسكان
أمانة المراكز الطبية المتخصصة
مستشفى أورام دار السلام
إدارة الأشعة

Total DLP (mGy.cm) |:1097

Patient Name: Shaimaa Yasin Mahmoud Soliman	Date : 01/01/2024
Exam : C.T. ABDOMEN & PELVIS WITH CONTRAST	Age : 37 Year(s)
Medical ID: 48/2022	13758

POST CONTRAST MULTI-SLICE CT SCAN OF THE CHEST, ABDOMEN AND PELVIS: -

Compared to 06/02/2023

I Chest: -

- Right breast post operative status.
- Middle lobe anterior sub-pleural reticulatlions.
- No sizable pulmonary nodules, masses, areas of consolidation or cavitary lesions.
- No hilar or mediastinal lymph nodes.
- No evidence of pleural effusion, pleural thickening or masses seen.
- Normal cardiac size and shape with no gross abnormality of the cardiac chambers. No pericardial effusion detected.
- Normal CT appearance of the thoracic aorta and the great vessels.

II Abdomen & pelvis:

- The liver is enlarged with homogenous CT texture. No focal lesions or contour irregularities.
- Patent homogenously enhancing portal vein and is main branches as well as its main tributaries.
- No intra-hepatic or extra-hepatic biliary radicles dilatation.
- Normal size & parenchymal texture of the spleen with no focal lesions seen.
- Normal size, parenchymal thickness & density of both kidneys with no stones or back-pressure changes.
- Normal appearance of the pancreas, aorta, I.V.C and both suprarenals.

Ministry Of Health
Specialized Medical Centers
Dar El Salam Cancer Hospital
Radiology Department



وزارة الصحة والسكان
أمانة المراكز الطبية المتخصصة
مستشفى أورام دار السلام
إدارة الأشعة

Total DLP (mGy.cm) | :1.097

Patient Name: Shaimaa Yasin Mahmoud Soliman	Date : 01/01/2024
Exam : C.T. ABDOMEN & PELVIS WITH CONTRAST	Age : 37 Year(s)
Medical ID: 48/2022	13758

- Smooth filling of the urinary bladder with no filling defects or diverticular outpouching.
- IUCD is noted.
- No abdominal or pelvic masses or collections.
- Dorsolumbar spondylosis.

Opinion:

- No CT evidence of metastatic pulmonary, hepatic or osseous disease.

Dr. Mohammed Mohsen, MSc

Dr. Amir Farouk, M.D.

Ministry Of Health
Specialized Medical Centers
Dar El Salam Cancer Hospital
Radiology Department



وزارة الصحة والسكان
أمانة العراكر الطبية المتخصصة
مستشفى أورام دار السلام
الدارة الإشعة

Patient Name: Shaimaa Yasin Mahmoud Soliman	Date: 24/12/2023
Exam : MAMMOGRAPHY BOTH	Age : 37 Year(s)
Medical ID: 48/2022	Pat. ID: 13758

BILATERAL BREAST MAMMOGRAPHY AND HIGH RESOLUTION ULTRASOUND

Report:

Right breast:

- Operative bed parenchymal distortion and scarring with no sizable mass
- No suspicious mass lesions, micro calcifications
- No sizable collection
- Diffuse edema pattern in the form of increased trabeculations and skin thickness.
- No regional lymphadenopathy

Left Breast:

- ACR C
- No suspicious micro calcifications or architectural distortion detected.
- No spiculated mass
- Normal retro-areola ducts
- Normal skin thickness, and nipple-areola complex
- Nonspecific axillary LN.

Opinion:

Post right BCS status showing no evidence of recurrence (BIRADS 2)
Normal study of the left breast (BIRADS 1)

Signature Dr. Wafaa Ali

Ministry Of Health
Specialized Medical Centers
Dar El Salam Cancer Hospital
Radiology Department



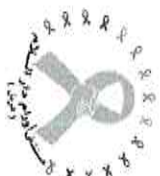

وزارة الصحة والسكان
أمانة المراكز الطبية المتخصصة
مستشفى أورام دار السلام
إدارة الأشعة

Patient Name: Shaimaa Yasin Mahmoud Soliman	Date : 06/02/2023
Exam : C.T. ABDOMEN & PELVIS WITH CONTRAST	Age : 36 Year(s)
Medical ID:	13758

POST CONTRAST MULTI-SLICE CT SCAN OF THE CHEST, ABDOMEN AND PELVIS:-

Findings:

I Chest:-

- Right breast post operative status.
- Middle lobe anterior sub-pleural reticulations.
- No sizable pulmonary nodules, masses, areas of consolidation or cavitary lesions.
- No hilar or mediastinal lymph nodes.
- No evidence of pleural effusion, pleural thickening or masses seen.
- Normal cardiac size and shape with no gross abnormality of the cardiac chambers. No pericardial effusion detected.
- Normal CT appearance of the thoracic aorta and the great vessels.

II Abdomen & pelvis:

- The liver is enlarged with homogenous CT texture. No focal lesions or contour irregularities.
- Patent homogenously enhancing portal vein and its main branches as well as its main tributaries.
- No intra-hepatic or extra-hepatic biliary radicles dilatation.
- Normal size & parenchymal texture of the spleen with no focal lesions seen.
- Normal size, parenchymal thickness & density of both kidneys with no stones or back-pressure changes.
- Normal appearance of the pancreas, aorta, I.V.C and both suprarenals.
- Smooth filling of the urinary bladder with no filling defects or diverticular outpouching.
- IUCD is noted.
- No abdominal or pelvic masses or collections.



Patient name: Shaimaa Yassin Mahmoud

Date: 12/12/2021

Combined bilateral breast mammography and complementary ultrasound

Indication:

Right breast palpable lump.

Technique

- Bilateral MLO and CC views
- Bilateral 3D MLO DBT (Digital Breast tomosynthesis)
- Bilateral breast ultrasound

Report:

- The breasts are heterogeneously dense which may obscure small lesions (ACR C)
- Right breast UIQ middle third irregular area of focal asymmetry .
- Complementary ultrasound showed right breast UIQ irregular spiculated hypoechoic mass, with internal vascularity on color Doppler applanation, seen at 1 o'clock, 1.1cm from the overlying skin, 3.7cm from the nipple, measured 1.3x2.1cm, consistent to the palpable lump.
- No left breast suspicious cystic or solid mass lesions.
- Normal skin thickness, and nipple-areola complex with average caliber of the retro-areolar central ducts.
- Nonspecific left axillary LN.
- only 2 in number axillary LNs, with cortical thickness 3mm, likely indeterminate.

Opinion:

- Right breast 1o'clock highly suspicious mass (BIRADS 4c), for histopathological correlation.
- No left breast suspicious findings (BIRADS 2)

Yours truly

Dr Engy Abdullah



Name : *Shaimaa Yaseen Mahmoud*

Date : *4/1/2022*

POST CONTRAST MULTI-SLICE CT SCAN OF THE CHEST, ABDOMEN & PELVIS REVEALED:-

1. Chest:

- Right breast upper central enhanced mass measuring about 23x21 mm with right axillary level I enlarged lymph nodes are seen the largest measures about 18x13 mm.
- No sizable pulmonary masses, areas of consolidation or cavitary lesions.
- No sizable hilar or mediastinal lymph nodes.
- No evidence of pleural effusion, pleural thickening or masses seen.
- Normal cardiac size. No pericardial effusion detected.
- Normal CT appearance of the thoracic aorta and the great vessels.

2. Abdomen and pelvis:

- The liver is average in size with homogenous CT texture. No focal lesions or contour irregularities.
- Patent homogenously enhancing portal vein and its main branches as well as its main tributaries.
- No intra-hepatic or extra-hepatic biliary radicles dilatation.
- Normal size & parenchymal texture of the spleen with no focal lesions seen.
- Normal size, parenchymal thickness & density of both kidneys with no stones or back-pressure changes.
- Normal appearance of the pancreas, aorta, I.V.C and both suprarenals.
- Smooth filling of the urinary bladder with no filling defects or diverticular outpouching.
- IUCD is seen.
- Normal appearance of the other pelvic organs.
- No abdominal or pelvic masses or collections.
- Right adenexal hypodense cyst measures about 4x2.5cm
- No lytic or sclerotic bone lesions.

OPINION:

- *Right breast enhanced mass with right axillary enlarged lymph nodes.*
- *No CT evidence of pulmonary or hepatic metastatic deposits.*

Dr. Reham Anwar, MSc, FEBR

Dr. M. Gomaa, M.D.

Ministry Of Health
Specialized Medical Centers
Dar El Salam Cancer Hospital
Radiology Department



وزارة الصحة والسكان
أمانة النكر الطبية المتخصصة
مستشفى أورام دار السلام
إدارة الأشعة

Patient Name: Shaimaa Yasin Mahmoud Soliman	Date : 06/02/2023
Exam : MAMMOGRAPHY BOTH	Age : 36 Year(s)
Medical ID: 48/2022	Pat. ID: 13758

BILATERAL BREAST MAMMOGRAPHY AND HIGH RESOLUTION ULTRASOUND

Report:

Right breast:

- Operative bed parenchymal distortion and scarring with no sizable mass
- No suspicious mass lesions, micro calcifications
- No sizable collection
- Diffuse edema pattern in the form of increased trabeculations and skin thickness.
- No regional lymphadenopathy

Left Breast:

- ACR C
- No suspicious micro calcifications or architectural distortion detected.
- No spiculated mass
- Normal retro-areola ducts
- Normal skin thickness, and nipple-areola complex
- Nonspecific axillary LN.

Opinion:

- Post right BCS status showing no evidence of recurrence (BIRADS 2)
- Normal study of the left breast (BIRADS 1)

Signature Dr. Peter Nashat

06/02/2023 3:30 PM