



جوستاف روسي انترناشيونال - مصر (EPE) * طلب علاج أول مرة / متردد

إسم المريض رباعياً : غاده عبدالعزيز مصطفى= في السيد

العنوان : ===

المحافظة : الشرقية الحي / المدينة : الحسينيه

تاريخ تسجيل الإستمارة : 22-09-2026

رقم البطاقة : 28210011302441 رقم التليفون : 01116854441

العمر (تاريخ الميلاد) : 01-10-1982 المهنة : ربه منزل

الإقرار

أقر أنا الموقع أدناه أنني لا اتمتع بأي نظام علاج مثل:- التأمين الصحي-القوات المسلحة-الشرطة-الهيئات-المؤسسات أو أي نظام يتعارض مع نظام العلاج علي نفقة الدولة- وسوف اتحمل كافة نفقات العلاج في حالة ثبوت غير ذلك الإخصائي الاجتماعي التوقيع: (.....) المقر بما فيه التوقيع: (.....)

التشخيص الإكلينيكي : سرطان بالثدي (مبادرة)

نتائج الأبحاث : (مرفق)

التشخيص النهائي : سرطان بالثدي (مبادرة)

قسم العلاج :
الأورام

خطة العلاج : أبحاث أورام أشعه مقطعيه علي البطن والصدر والحوض بالصبغه [11127]

التعليق على التشخيص :

تقرير اللجنة الثلاثية المتخصصة

الاسم : د/محمد كيلاني الوظيفة : التوقيع :
الاسم : د/ندى حسن الوظيفة : التوقيع :
الاسم : د/نرمين رمضان الوظيفة : التوقيع :
أطلعت اللجنة علي لائحة العلاج الخاصة بالمجالس وتلتزم جهة العلاج بلائحة المجالس الطبية. كما تقر اللجنة بأن البيانات المدونة في هذا النموذج صحيحة. تعتمد صحة البيانات المرفقة رئيس اللجنة ومدير المستشفى.

تتعهد المستشفى أن لا يتم تنفيذ القرار إلا بعد مراجعة الملف الطبي للمريض وإعادة مناظرة المريض بالمستشفى قبل الصرف.

أعضاء اللجنة

أ.د. / أ.د. / أ.د. / د. / د. /

قرار اللجنة

التشخيص النهائي :
خطة العلاج :
المستشفى : قسم :
جهة العلاج : نفقات :
ملاحظات :

ختم
شعار الجمهورية

مدير عام
مديرية الشؤون الصحية

رئيس
المجلس الطبي المتخصص

Name: غاده عبدالعزيز مصطفي السيد
National ID: 28210011302441



تقرير طبي

السيد

تحية طيبة وبعد,,

بشأن تقرير طبي للمريض

إيماء للطلب المقدم من

رقم طبي:

بقسم:

نتشرف بأن نوضح فيما يلي تقريراً عن حالته

تاريخ وساعة الخروج :
PM 01:17 05-07-2026

تاريخ وساعة الطول :
-- -- yyyy-mm-dd

وبعد الكشف والفحوصات والمتابعة وجد انه

المریضة تعاني من ورم غير حميد بالبدن و تحتاج الي Contrast-enhanced CT Chest & abdomen and pelvis

الوقت :

-- --

التاريخ :

05-07-2026

الطبيب المعالج :
د/شيماء لاشين

A18

w/ov

جمهورية العراق
وزارة الداخلية
سجل المقيمين الأجانب

غداد
عبد العزيز مصطفى السيد
سجل المقيمين الأجانب
مركز التسجيل والتوثيق

٢٨٢١٠٠١١٣٠٤٤١

LF5581353

٢٠٢٥/٠٦
٢٨٢١٠٠١١٣٠٤٤١
خالد بن يوسف جليل
سجل المقيمين الأجانب
مركز التسجيل والتوثيق

٢٠٢٧/٠٦/٢٩
المنطقة سكنية حتى

٨



Ministry of Health and Family Welfare
Government of Punjab, Pakistan

الوزارة الصحية والعائلي
الحكومة البنجاب



MDT form

Patient ID: 29210011302441
Name: **Dr. Muhammad Ali**
Sex: Female
3- Medical number: 03167451
Female
Old Med: 3855-2023
Patient Age: 42 Y



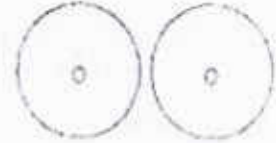

Family history	Family history	Phone	Phone	ER	ER	REASON OF MDT	REASON OF MDT
-ve	-ve	01226283583	01226283583				
Current status	Current status	HRS Score	HRS Score	GROUP	GROUP	Date of MDT	Date of MDT
-ve	-ve					23/04/2024	23/04/2024
Comorbidity	Comorbidity	Menopausal status	Menopausal status	Initial STAGE	Initial STAGE		
-ve	-ve						

Clinical data

Breast Imaging :
Mets Workup :
et cap: no mets
bone scan: free

3X	ER	PR	Her 2 Neu	SISH	Ki67
LOC	2/8	4/8	3		15
ER content	ER content	PR content	HER2 content	SISH content	Ki67 content
4d		2			

Sonomammography

PATIENT HISTORY

pt ended NACT 6 TC + 4 HP last 20/2/2024
on ex: nearly CR
It breast mastectomy+axillary LN dissection: no residual viable tumor
free resection margins, skin
complete pathological response

MDT OUTCOME & PLAN

complete 1 year phesgo,,, PORT,,, nolvadex 5 years

SIGNATURE

MEDICAL ONCOLOGY	MEDICAL ONCOLOGY	RADIOLOGY	RADIOLOGY
SURGERY	SURGERY	PATHOLOGY	PATHOLOGY
Psychiatric	Psychiatric	Nutrition	Nutrition

Patient Name : الأستاذة / غادة عبدالعزيز مصطفى

Patient No. : 2821001132441

Path No. : 1111/24

Sex : Female

Age : 41 Y

Referring Doc :

Request No. : 13005622

Request Date : 20/03/2024

Verification Date : 27/03/2024

Financial Category : نفقة الدولة - ورام دار السلام

Department : Out Patient

Registered by : marwa mohamed youss

Pathology Report

Clinical Data: Left breast cancer, post NACT.

Nature Specimen: Left breast mastectomy & Axillary lymph nodes dissection.

Gross Examination:

- * Procedure: Left breast mastectomy measured 20x19x4 cm, with covering skin ellipse measured 17x11 cm.
- * Tumor extent: A greyish white rubbery to firm tumor bed site.
- * Size: 8 x7 x4 cm.
- * Skin: Nipple & areola looked unremarkable grossly.
- * Distance from margins: 0.3 cm away from deep margin.
- * Axilla: Fibrofatty tissue piece measured 5x5x3 cm, entangling 17 L.Ns, up to 2x1x0.5 cm

Microscopic Examination:

- * Histological type: No residual viable tumor tissue.
- Actual tumor cellularity: 0%.
- * Ductal carcinoma in situ: Not detected.
- * Skin: Free.
- * Resection Margins: Free.
- * Additional pathologic findings: Multiple fibroadenomas.
- * Lymph nodes: Free lymph nodes, L.N (0/17).
- * Histologic response to therapy: Complete pathological response to therapy in previously diagnosed invasive duct carcinoma.

Diagnosis:

Left breast cancer post NACT, Left breast mastectomy & Axillary lymph nodes dissection:

- No residual viable tumor tissue.
- Actual tumor cellularity: 0%.

Verified by :

Dr.Duaa Mohamed

Printing Date : 03/04/2024 11:54:14

Page 1 of 2

Printing By : marwa mohamed youss



غرفة رقم (4) - الدور الأول - مبنى رقم (987) - كورنيش النيل - مصر القديمة - القاهرة - مصر
Room No. (4) - First Floor-Building No. 987- Nile Corniche - Mizr El Qadema - Cairo, Egypt

Patient Name : الأستاذة / غادة عبدالعزيز مصطفى
Patient No. : 2821001132441
Path No. : 1111/24
Sex : Female
Age : 41 Y
Referring Doc :

Request No. : 13005622
Request Date : 20/03/2024
Verification Date : 27/03/2024
Financial Category : نفقة الدولة
Department : Out Patient
Registered by : marwa mohamed you

Pathology Report

- Resection Margins: Free.
- Skin: Free.
- Lymph nodes: Free axillary lymph nodes, L.N (0/17).
- Histologic response to therapy: Complete pathological response in previously diagnosed invasive duct carcinoma.
- Stage: ypT0, ypN0.

Signature
Prof. Dr. Iman Gouda.
Dr. Muhamed Turkey.

Verified by :
Dr. Duaa Mohamed

Printing Date : 03.04/2024 11:54:14

Page 2 of 2

Printing By : marwa mohamed youss



غرفة رقم (4) - الدور الأول - مبنى رقم (987) - كورنيش النيل - مصر القديمة - القاهرة - مصر
Room No. (4) - First Floor - Building No. 987 - Nile Corniche - Mistr El Qadema - Cairo, Egypt

IMMUNOHISTOCHEMISTRY REPORT

atient Name	الأمينة / شاد عبدالمعز مصطفى السيد	Request No.	13004450
atient No.	28210011302441	Request Date	12/10/2023
ith No.	SR-1234/23	Verification Date	02/11/2023
ex	Female	Financial Category	المرورين السلام - نفقة الدولة
ge	41 Y	Department	Out Patient
eferring Doc.		Registered by	.marwa mohamed youssef

IMMUNOHISTOCHEMISTRY REPORT

Dr.Rana Fahty
Dr.Heba Hassan

Verified by :
Dr.Heba Hasan

Printing Date : 02/11/2023 11:46:42

Page 2 of 2

Printed By : .marwa mohamed youssef

Patient Name: Ghada Abdel Aziz Moustafa Al Sayed	Date: 20/02/2024
Exam: ultrasound BREAST (BOTH SIDE)	Age: 41 Year(s)
Medical ID: 3856/2023	Pat ID: 47061

**DIGITAL BILATERAL SOFT TISSUE MAMMOGRAPHY AND
COMPLEMENTARY ULTRASOUND**

Indication:

PNCT assessment of left breast pathologically proven IDC.

Report:

- ACR c: heterogeneous fibroglandular parenchyma
- Left Breast:
 - Irregular dense mass is seen in the UOQ with overlying skin thickening and microcalcification.
 - Ultrasound shows this mass as an irregular heterogenous lobulated mass at 12 o'clock measuring about 21x12mm, mildly reduced in size with increased echogenicity denoting partial response.
 - No residual pathologically enlarged axillary lymph nodes.
 - No supra or infraclavicular lymph node.
- Right Breast:
 - No suspicious micro calcifications or architectural distortion detected.
 - Complementary ultrasound no cystic or solid mass lesions.
 - Normal skin thickness, and nipple-areola complex with average caliber of the retro-areolar central ducts.
 - Nonspecific axillary LN.

Opinion:

- Post NACT status of left breast showing partial response of the previously noted malignant mass with no residual lymphadenopathy (BIRADS 6)
- Normal sonomammography of right breast (BIRADS 1)

Best regards,

D. Amal Ibrahim.

Dr. Amira H Radwan MD,

Breast Imaging consultant,

NCI, Cairo University

20/02/2024 3:01 PM

أ.د. خالد أحمد لكوظ
أ.د. أحمد صبري راغب
أ.د. ماجد عبدالجبار
أ.د. كريم خالد لكوظ
أ.د. أيمن فتحي أحمد
أ.د. تامر محمد إبراهيم
أ.د. محمد هشام صالح



Patient Name: محمد عبد العزيز مصطفى السيد	Study Date: 11-Sep-23
PROF DR.: محمد عبد الجواد سليمان	Patient ID: 585214

Tc-99m MDP BONE SCAN

History

41 years old female patient presented with non-operated left cancer breast and referred for metastatic work-up.

Technique

- Anterior and posterior whole body scans were acquired 2 hours post injection of 20 mCi of the tracer.

Findings

- The current study is free from focal active osseous lesions that would account for bone metastases.
- Mild degenerative changes are noted at different levels of the spine.
- N.B. the increased tracer activity seen at the right sacroiliac region is likely of benign degenerative nature.



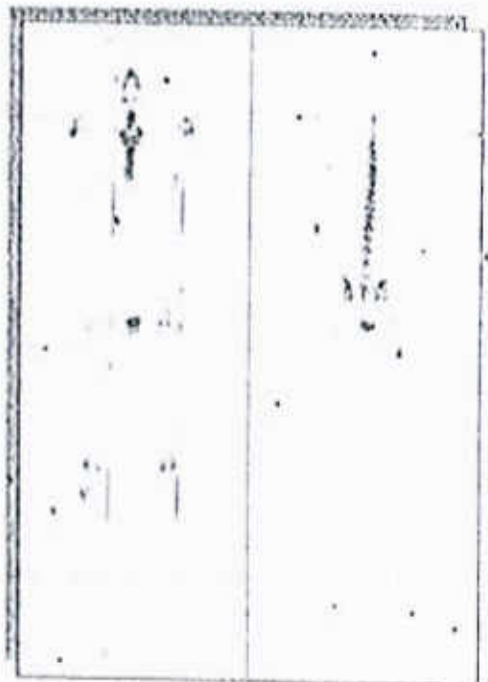

IMPRESSION :-

- The skeleton is free from metastases.

MUCH OBLIGED;

Dr. AMIR M. SALAH, M.Sc.

PROF. DR. MAGED ABDEL GALIL.

د. أحمد صبري راغب
د. طارق محمد إبراهيم
د. محمد هاشم جمال
د. خالد لكوظ



Patient Name: غادة عبد العزيز مصطفى السيد	Study Date: 07/09/2023
PROF DR.: محمد عبد الجواد مائمان	Patient ID: 585214

MULTISLICE CT CHEST, ABDOMEN & PELVIS POST IV CONTRAST STUDY
REVEALS: Known case of LT. breast CA.

- Diffuse LT. breast skin thickening with dense glandular tissue and multiple LT. axillary metastatic LNs, ranging from 5-19 mm.
- Normal CT characteristics of both lungs with no focal pulmonary masses or infiltration.
- No mediastinal masses or LNs enlargement.
- No pleural or pericardial effusion.
- Average size, normal density liver with no focal masses or intrahepatic biliary dilatation.
- Normal size spleen with no focal masses.
- Both kidneys, GB & pancreas are displaying normal CT characteristics with no focal enhanced masses.
- No pelviabdominal LNs enlargement.
- Normal examined bowel loops with no focal masses.
- Normal UB.
- Normal size Uterus with an IUD in place. No adnexal masses.
- No osteolytic or sclerotic bony lesions.

CONCLUSION:

- Unremarkable CT study.

Thanks for references
Yours
Dr Tamer Ibrahim
Prof. Dr: Khaled Lakouz

أ.د. خالد أحمد لكوظ
أ.د. أحمد صبري راغب
أ.د. ماجي عبدالرحمن
أ.د. كريم خالد لكوظ
أ.د. أيمن فتحي أحمد
أ.د. تامر محمد إبراهيم
أ.د. محمد هشام صالح

Patient Name: غاده عبدالمعز مصطفى السيد	Study Date: 26/08/2023
PROF DR.: أحمد توفيق	Patient ID: 581860

**COMPUTED MAMMOGRAPHIC EXAMINATION OF BOTH BREASTS REVEAL:
CRANIO-CAUDAL & MEDIO-LATERAL, OBLIQUE VIEWS WERE TAKEN.**

-Normal parenchymal densities of both breasts with an ill-defined LT upper breast faint opaque breast mass harbors few calcifications with overlying skin thickening & nipple retraction. No other focal breast masses.

US EXAMINATION OF BOTH BREASTS REVEAL:

-Normal echogenic pattern of both breasts with LT upper breast soft tissue mass (12 O'clock) measuring about 20x18 mm with lobulated borders, showing small foci of calcifications. It is associated with overlying skin thickening & nipple retraction.
-Multiple enlarged LT axillary LNs, the largest one measures about 22x16 mm, most of them show lost central fatty hilum.
-Normal RT breast. No focal masses.

Conclusion:

- LT upper breast mass as described ...(BIRADS-IVc), For biopsy if further evaluation if needed.

Thanks for references

Yours

Prof. DR: Khaled Lakouz

Dr. Mohamed G. Menshawy, MSc

2021
J856-2023

Scm:

Sec 11

Scm:

Figure 1

23/04/2024 23

1999, 2000, 2001, 2002, 2003, 2004, 2005, 2006, 2007, 2008, 2009, 2010, 2011, 2012, 2013, 2014, 2015, 2016, 2017, 2018, 2019, 2020, 2021, 2022, 2023, 2024, 2025, 2026, 2027, 2028, 2029, 2030, 2031, 2032, 2033, 2034, 2035, 2036, 2037, 2038, 2039, 2040, 2041, 2042, 2043, 2044, 2045, 2046, 2047, 2048, 2049, 2050, 2051, 2052, 2053, 2054, 2055, 2056, 2057, 2058, 2059, 2060, 2061, 2062, 2063, 2064, 2065, 2066, 2067, 2068, 2069, 2070, 2071, 2072, 2073, 2074, 2075, 2076, 2077, 2078, 2079, 2080, 2081, 2082, 2083, 2084, 2085, 2086, 2087, 2088, 2089, 2090, 2091, 2092, 2093, 2094, 2095, 2096, 2097, 2098, 2099, 2100, 2101, 2102, 2103, 2104, 2105, 2106, 2107, 2108, 2109, 2110, 2111, 2112, 2113, 2114, 2115, 2116, 2117, 2118, 2119, 2120, 2121, 2122, 2123, 2124, 2125, 2126, 2127, 2128, 2129, 2130, 2131, 2132, 2133, 2134, 2135, 2136, 2137, 2138, 2139, 2140, 2141, 2142, 2143, 2144, 2145, 2146, 2147, 2148, 2149, 2150, 2151, 2152, 2153, 2154, 2155, 2156, 2157, 2158, 2159, 2160, 2161, 2162, 2163, 2164, 2165, 2166, 2167, 2168, 2169, 2170, 2171, 2172, 2173, 2174, 2175, 2176, 2177, 2178, 2179, 2180, 2181, 2182, 2183, 2184, 2185, 2186, 2187, 2188, 2189, 2190, 2191, 2192, 2193, 2194, 2195, 2196, 2197, 2198, 2199, 2200, 2201, 2202, 2203, 2204, 2205, 2206, 2207, 2208, 2209, 2210, 2211, 2212, 2213, 2214, 2215, 2216, 2217, 2218, 2219, 2220, 2221, 2222, 2223, 2224, 2225, 2226, 2227, 2228, 2229, 2230, 2231, 2232, 2233, 2234, 2235, 2236, 2237, 2238, 2239, 2240, 2241, 2242, 2243, 2244, 2245, 2246, 2247, 2248, 2249, 2250, 2251, 2252, 2253, 2254, 2255, 2256, 2257, 2258, 2259, 2260, 2261, 2262, 2263, 2264, 2265, 2266, 2267, 2268, 2269, 2270, 2271, 2272, 2273, 2274, 2275, 2276, 2277, 2278, 2279, 2280, 2281, 2282, 2283, 2284, 2285, 2286, 2287, 2288, 2289, 2290, 2291, 2292, 2293, 2294, 2295, 2296, 2297, 2298, 2299, 2300, 2301, 2302, 2303, 2304, 2305, 2306, 2307, 2308, 2309, 2310, 2311, 2312, 2313, 2314, 2315, 2316, 2317, 2318, 2319, 2320, 2321, 2322, 2323, 2324, 2325, 2326, 2327, 2328, 2329, 2330, 2331, 2332, 2333, 2334, 2335, 2336, 2337, 2338, 2339, 2340, 2341, 2342, 2343, 2344, 2345, 2346, 2347, 2348, 2349, 2350, 2351, 2352, 2353, 2354, 2355, 2356, 2357, 2358, 2359, 2360, 2361, 2362, 2363, 2364, 2365, 2366, 2367, 2368, 2369, 2370, 2371, 2372, 2373, 2374, 2375, 2376, 2377, 2378, 2379, 2380, 2381, 2382, 2383, 2384, 2385, 2386, 2387, 2388, 2389, 2390, 2391, 2392, 2393, 2394, 2395, 2396, 2397, 2398, 2399, 2400, 2401, 2402, 2403, 2404, 2405, 2406, 2407, 2408, 2409, 2410, 2411, 2412, 2413, 2414, 2415, 2416, 2417, 2418, 2419, 2420, 2421, 2422, 2423, 2424, 2425, 2426, 2427, 2428, 2429, 2430, 2431, 2432, 2433, 2434, 2435, 2436, 2437, 2438, 2439, 2440, 2441, 2442, 2443, 2444, 2445, 2446, 2447, 2448, 2449, 2450, 2451, 2452, 2453, 2454, 2455, 2456, 2457, 2458, 2459, 2460, 2461, 2462, 2463, 2464, 2465, 2466, 2467, 2468, 2469, 2470, 2471, 2472, 2473, 2474, 2475, 2476, 2477, 2478, 2479, 2480, 2481, 2482, 2483, 2484, 2485, 2486, 2487, 2488, 2489, 2490, 2491, 2492, 2493, 2494, 2495, 2496, 2497, 2498, 2499, 2500, 2501, 2502, 2503, 2504, 2505, 2506, 2507, 2508, 2509, 2510, 2511, 2512, 2513, 2514, 2515, 2516, 2517, 2518, 2519, 2520, 2521, 2522, 2523, 2524, 2525, 2526, 2527, 2528, 2529, 2530, 2531, 2532, 2533, 2534, 2535, 2536, 2537, 2538, 2539, 2540, 2541, 2542, 2543, 2544, 2545, 2546, 2547, 2548, 2549, 2550, 2551, 2552, 2553, 2554, 2555, 2556, 2557, 2558, 2559, 2560, 2561, 2562, 2563, 2564, 2565, 2566, 2567, 2568, 2569, 2570, 2571, 2572, 2573, 2574, 2575, 2576, 2577, 2578, 2579, 2580, 2581, 2582, 2583, 2584, 2585, 2586, 2587, 2588, 2589, 2590, 2591, 2592, 2593, 2594, 2595, 2596, 2597, 2598, 2599, 2600, 2601, 2602, 2603, 2604, 2605, 2606, 2607, 2608, 2609, 2610, 2611, 2612, 2613, 2614, 2615, 2616, 2617, 2618, 2619, 2620, 2621, 2622, 2623, 2624, 2625, 2626, 2627, 2628, 2629, 2630, 2631, 2632, 2633, 2634, 2635, 2636, 2637, 2638, 2639, 2640, 2641, 2642, 2643, 2644, 2645, 2646, 2647, 2648, 2649, 2650, 2651, 2652, 2653, 2654, 2655, 2656, 2657, 2658, 2659, 2660, 2661, 2662, 2663, 2664, 2665, 2666, 2667, 2668, 2669, 2670, 2671, 2672, 2673, 2674, 2675, 2676, 2677, 2678, 2679, 2680, 26

0475-2149

1997, 2000, 2002, 2003, 2004, 2005, 2006, 2007, 2008, 2009, 2010, 2011, 2012, 2013, 2014, 2015, 2016, 2017, 2018, 2019, 2020, 2021, 2022, 2023, 2024, 2025, 2026, 2027, 2028, 2029, 2030, 2031, 2032, 2033, 2034, 2035, 2036, 2037, 2038, 2039, 2040, 2041, 2042, 2043, 2044, 2045, 2046, 2047, 2048, 2049, 2050, 2051, 2052, 2053, 2054, 2055, 2056, 2057, 2058, 2059, 2060, 2061, 2062, 2063, 2064, 2065, 2066, 2067, 2068, 2069, 2070, 2071, 2072, 2073, 2074, 2075, 2076, 2077, 2078, 2079, 2080, 2081, 2082, 2083, 2084, 2085, 2086, 2087, 2088, 2089, 2090, 2091, 2092, 2093, 2094, 2095, 2096, 2097, 2098, 2099, 2100, 2101, 2102, 2103, 2104, 2105, 2106, 2107, 2108, 2109, 2110, 2111, 2112, 2113, 2114, 2115, 2116, 2117, 2118, 2119, 2120, 2121, 2122, 2123, 2124, 2125, 2126, 2127, 2128, 2129, 2130, 2131, 2132, 2133, 2134, 2135, 2136, 2137, 2138, 2139, 2140, 2141, 2142, 2143, 2144, 2145, 2146, 2147, 2148, 2149, 2150, 2151, 2152, 2153, 2154, 2155, 2156, 2157, 2158, 2159, 2160, 2161, 2162, 2163, 2164, 2165, 2166, 2167, 2168, 2169, 2170, 2171, 2172, 2173, 2174, 2175, 2176, 2177, 2178, 2179, 2180, 2181, 2182, 2183, 2184, 2185, 2186, 2187, 2188, 2189, 2190, 2191, 2192, 2193, 2194, 2195, 2196, 2197, 2198, 2199, 2200, 2201, 2202, 2203, 2204, 2205, 2206, 2207, 2208, 2209, 2210, 2211, 2212, 2213, 2214, 2215, 2216, 2217, 2218, 2219, 2220, 2221, 2222, 2223, 2224, 2225, 2226, 2227, 2228, 2229, 2230, 2231, 2232, 2233, 2234, 2235, 2236, 2237, 2238, 2239, 2240, 2241, 2242, 2243, 2244, 2245, 2246, 2247, 2248, 2249, 2250, 2251, 2252, 2253, 2254, 2255, 2256, 2257, 2258, 2259, 2260, 2261, 2262, 2263, 2264, 2265, 2266, 2267, 2268, 2269, 2270, 2271, 2272, 2273, 2274, 2275, 2276, 2277, 2278, 2279, 2280, 2281, 2282, 2283, 2284, 2285, 2286, 2287, 2288, 2289, 2290, 2291, 2292, 2293, 2294, 2295, 2296, 2297, 2298, 2299, 2300, 2301, 2302, 2303, 2304, 2305, 2306, 2307, 2308, 2309, 2310, 2311, 2312, 2313, 2314, 2315, 2316, 2317, 2318, 2319, 2320, 2321, 2322, 2323, 2324, 2325, 2326, 2327, 2328, 2329, 2330, 2331, 2332, 2333, 2334, 2335, 2336, 2337, 2338, 2339, 2340, 2341, 2342, 2343, 2344, 2345, 2346, 2347, 2348, 2349, 2350, 2351, 2352, 2353, 2354, 2355, 2356, 2357, 2358, 2359, 2360, 2361, 2362, 2363, 2364, 2365, 2366, 2367, 2368, 2369, 2370, 2371, 2372, 2373, 2374, 2375, 2376, 2377, 2378, 2379, 2380, 2381, 2382, 2383, 2384, 2385, 2386, 2387, 2388, 2389, 2390, 2391, 2392, 2393, 2394, 2395, 2396, 2397, 2398, 2399, 2400, 2401, 2402, 2403, 2404, 2405, 2406, 2407, 2408, 2409, 2410, 2411, 2412, 2413, 2414, 2415, 2416, 2417, 2418, 2419, 2420, 2421, 2422, 2423, 2424, 2425, 2426, 2427, 2428, 2429, 2430, 2431, 2432, 2433, 2434, 2435, 2436, 2437, 2438, 2439, 2440, 2441, 2442, 2443, 2444, 2445, 2446, 2447, 2448, 2449, 2450, 2451, 2452, 2453, 2454, 2455, 2456, 2457, 2458, 2459, 2460, 2461, 2462, 2463, 2464, 2465, 2466, 2467, 2468, 2469, 2470, 2471, 2472, 2473, 2474, 2475, 2476, 2477, 2478, 2479, 2480, 2481, 2482, 2483, 2484, 2485, 2486, 2487, 2488, 2489, 2490, 2491, 2492, 2493, 2494, 2495, 2496, 2497, 2498, 2499, 2500, 2501, 2502, 2503, 2504, 2505, 2506, 2507, 2508, 2509, 2510, 2511, 2512, 2513, 2514, 2515, 2516, 2517, 2518, 2519, 2520, 2521, 2522, 2523, 2524, 2525, 2526, 2527, 2528, 2529, 2530, 2531, 2532, 2533, 2534, 2535, 2536, 2537, 2538, 2539, 2540, 2541, 2542, 2543, 2544, 2545, 2546, 2547, 2548, 2549, 2550, 2551, 2552, 2553, 2554, 2555, 2556, 2557, 2558, 2559, 2560, 2561, 2562, 2563, 2564, 2565, 2566, 2567, 2568, 2569, 2570, 2571, 2572, 2573, 2574, 2575, 2576, 2577, 2578, 2579, 2580, 2581, 2582, 2583, 2584, 2585, 2586, 2587, 2588, 2589, 2590, 2591, 2592, 2593, 2594, 2595, 2596, 2597, 2598, 2599, 2600, 2601, 2602, 2603, 2604, 2605, 2606, 2607, 2608, 2609, 2610, 2611, 2612, 2613, 2614, 2615, 2616, 2617, 2618, 2619, 2620, 2621, 2622, 2623, 2624, 2625, 2626, 2627, 2628, 2629, 2630, 2631, 2632, 2633, 2634, 2635, 2636, 2637, 2638, 2639, 2640, 2641, 2642, 2643, 2644, 2645, 2646, 2647, 2648, 2649, 2650, 2651, 2652, 2653, 2654, 2655, 2656, 2657, 2658, 2659, 2660, 2661, 2662, 2663, 2664, 2665, 2666, 2667, 2668, 2669, 2670, 2671, 2672, 2673, 2674, 2675, 2676, 2677, 2678, 2679, 2680, 2681, 26

Mets Workup:

Mets Workshop :
et capino mets
bonne scan:free

8X IDC	ER 2/8	PR 4/8	Her 2 Neu 3	SISH	Ki67 15
T		N		M	
Ad		2		0	

PATIENT HISTORY

PATIENT HISTORY	Completed NACT 6 TC + 4 HP last 20/2/2024
-----------------	---

on ex:nearly CR

on ex-nearby CR
it breast mastectomy+ axillary LN dissection: no residual viable tumor

free resection margins, skin

complete pathological response

MDT OUTCOME & PLAN

PORTOLANOLVADex 5 years

SIGNATURE

MEDICAL ONCOLOGY

RADIOLOGY

SURGERY

PATHOLOGY

Psychiatric

Presidential Initiative for Women's Health - Pathology Lab
المبادرة الرئاسية لصحة المرأة - معمل الباثولوجي

Patient Name	: الاسم / غاده عبدالعزيز مصطفى	Request No.	: 13005622
Patient No.	: 2821001132441	Request Date	: 20/03/2024
Path No.	: 11111/24	Verification Date	: 27/03/2024
Sex	: Female	Financial Category	: فئة المرضى - اورام نر السليم
Age	: 41 Y	Department	: Out Patient
Referring Doc	:	Registered by	: marwa mohamed youss

Pathology Report

- Resection Margins: Free.
- Skin: Free.
- Lymph nodes: Free axillary lymph nodes, L.N (0/17).
- Histologic response to therapy: Complete pathological response in previously diagnosed invasive duct carcinoma.
- Stage: ypT0, ypN0.

Signature

Prof. Dr. Iman Gouda.
Dr. Mohamed Turkey.

Verified by :
Dr.Duaa Mohamed

Printing Date : 03/04/2024 11:54:14

Page 2 of 2

Printing By : marwa mohamed youss

CAP
ACCREDITED

غرفة رقم (4) - المعمل الأول - مبنى رقم (987) - كورنيش النيل - مصر الجديدة - القاهرة - مصر
Room No. (4) - First Floor-Building No. 987- Nile Corniche - Eltor El Gendana - Cairo, Egypt

Dr. M. Nabil El Bolkainy

Ph. D. (Path.) Michigan, U.S.A.

Dr. Tarek N. El Bolkainy

Ph. D. (Path.) Cairo University



دكتور محمد نبيل البلقيني

دكتوراه الباثولوجيا - جامعة ميشيغان

دكتور طارق نبيل البلقيني

دكتوراه الباثولوجيا - جامعة القاهرة

Name: علاء عبدالعزيز مصطفى السيد

Age: 41 Years Sex: Female

Clinical: Left breast highly suspicious mass with suspicious axillary lymph nodes

Referred By: Prof

ا.د. احمد توفيق

Date: 30-Aug-23

Gross

Multiple cores, totally submitted.

Microscopic

- * The breast tissue shows an invasive carcinoma, composed of nests and cords of cells with ductal differentiation. Tumor cells are large, pleomorphic, cohesive and show mitotic activity. There is stromal fibrosis of moderate degree. No associated major intraduct carcinoma. There is lymphovascular invasion.

Diagnosis

Breast, Left side, Biopsy: Invasive duct carcinoma, grade 2

Category

Dr. M. Nabil

{code: 7610 / 50 }

M. N. El Bolkainy, M.D. Ph. D.
Date: 31/08/2023

2 Sherif Street, Apt. 18 Cairo. Tel.: 23922022 - Fax : 23927964

٣٣٩٣٣٩٦٤ : فاكس ٢٣٩٢٢٠٢٢ : القاهرة

٢ شارع شريف. عمارة اللواء ١٨، شقة ١٨. ت: ٢٣٩٢٢٠٢٢. فاكس: ٢٣٩٢٧٩٦٤
لرجو الاحتفاظ بالشرائح المرفقة كسجل دائم للتشخيص / ويحتفظ بالعينات الجراحية لمدة أسبوع ولطوك السمع الدال على المرض لمدة عام

Dr. M. Nabif El Bolkainy

Ph. D. (Path.) Michigan, U.S.A.

Dr. Tarek N. El Bolkainy

Ph. D. (Path.) Cairo University



دكتور محمد نبيل البلقيني

دكتوراه الباثولوجيا - جامعة ميشيغان

دكتور طارق نبيل البلقيني

دكتوراه الباثولوجيا - جامعة القاهرة

Name: غاده عبد العزيز مصطفى السيد

Age: 41 Years Sex: Female

Clinical: Paraffin blocks for determination of hormone receptors status.

Referred By: Prof احمد توفيق

Date: 07-Sep-23

Gross

Sections immunostained using supersensitive monoclonal antibodies with Dako Envision (Dextran substrate polymer) detection system. Microwave pretreatment for antigen retrieval and blocking of internal peroxidases were performed. DAB was utilized as a chromogen.

Microscopic

Tumor cells show no evidence of any nuclear staining for ER (-) or PR (-)

Diagnosis

ER and PR status: Negative (-)

Category

Hormone receptor immunohistochemical assay.

{code: 7931 / 0 }

M. N. El Bolkainy, M.D. Ph. D.
Date 10/09/2023

2 Sherif Street, Apt. 18 Cairo. Tel.: 23922022 - Fax: 23927964

شارع شريف، عمارة اللؤلؤ، شقة ١٨، القاهرة. ت: ٢٣٩٢٢٠٢٢، فاكس: ٢٣٩٢٧٩٦٤
نرجو الاحتفاظ بالشرائح المرفقة كسجل دائم للتشخيص، ويحتفظ بالعينات الجراحية لمدة أسبوع وولوج الشمع الدال على المرض لمدة عام



ARMED FORCES ONCOLOGY CENTERS
مراكز الأورام بالقوات المسلحة

Radiotherapy Report

Patient Name: *Abdo jayda* *أبو جادة*

Age: *25* *25*

Patient ID : *403/2024*

Diagnosis: *Lt Breast cancer*

Dose Prescription : *40 Gy* *(chest wall + Node)*

Technique: *3D CRT*

Number of Fractions: *15 f#*

Dose / fraction: *2.67 Gy/f*

Started : *7/5/2024* Finished : *26/5/2024*

Recommendations:

.....

Hospital Manager



Doctor in charge



Presidential Initiative for Women's Health - Pathology Lab
المبادرة الرئاسية لصحة المرأة - معمل الباثولوجي

Patient Name	: الأستاذة / غادة عبدالجبار مصطفى	Request No.	: 13005622
Patient No.	: 2821001132441	Request Date	: 20/03/2024
Birth No.	: 1111/24	Verification Date	: 27/03/2024
Sex	: Female	Financial Category	: فئة المرأة - أورام دار السلام
Age	: 41 Y	Department	: Out Patient
Referring Doc :		Registered by	: marwa mohamed youss

Pathology Report

Clinical Data: Left breast cancer, post NACT.

Specimen: Left breast mastectomy & Axillary lymph nodes dissection.

Gross Examination:

Procedure: Left breast mastectomy measured 20x19x4 cm, with covering skin ellipse measured 17x11 cm.
Tumor extent: A greyish white rubbery to firm tumor bed site.
Size: 8 x7 x4 cm.
Skin: Nipple & areola looked unremarkable grossly.
Distance from margins: 0.3 cm away from deep margin.
Axilla: Fibrofatty tissue piece measured 5x5x3 cm, entangling 17 L.Ns, up to 2x1x0.5 cm.

Microscopic Examination:

Histological type: No residual viable tumor tissue.
Actual tumor cellularity: 0%.
Ductal carcinoma in situ: Not detected.
Skin: Free.
Resection Margins: Free.
Additional pathologic findings: Multiple fibroadenomas.
Lymph nodes: Free lymph nodes, L.N (0/17).
Histologic response to therapy: Complete pathological response to therapy in previously diagnosed invasive duct carcinoma.

Diagnosis:

Left breast cancer post NACT, Left breast mastectomy & Axillary lymph nodes dissection: No residual viable tumor tissue.
Actual tumor cellularity: 0%.

Verified by :

Dr.Duaa Mohamed

Printing Date : 03/04/2024 11:54:14

Page 1 of 2

Printing By : marwa mohamed youss

Pt Name : عبد الله بن محمد بن عبد الله / Abdullah	Request No. : 13004450
Ref No. : 28210011302441	Request Date : 19/10/2023
Id. : SR-1234/23	Verification Date : 02/11/2023
: Female	Financial Category : مستشفى - Out Patient
: 41 Y	Department :
Refng Doc. :	IHC No. :
	Registered by : marwa mohamed youssef

IMMUNOHISTOCHEMISTRY REPORT

Ref Data: Left breast mass.
Ref of Specimen: Slide revision, IPT (ER,PR,Her2)REPEATED IN OUR LAB

Technique: The sections were treated against ER clone (1E2), PR clone (SP1), Her2 clone (AE5) and were prepared from the paraffin block, processed in Bench Mark ULTRA machine (Ventana) and stained by rabbit monoclonal antibodies using Ultraview HRP DAB as chromogen and hematoxylin as counter-stain. The sections were treated against ER clone (1E2), PR clone (SP1), Her2 clone (AE5) and were prepared from the paraffin block, processed in Bench Mark ULTRA machine (Ventana) and stained by rabbit monoclonal antibodies using Ultraview HRP DAB as chromogen and hematoxylin as counter-stain. The sections were treated against ER clone (1E2), PR clone (SP1), Her2 clone (AE5) and were prepared from the paraffin block, processed in Bench Mark ULTRA machine (Ventana) and stained by rabbit monoclonal antibodies using Ultraview HRP DAB as chromogen and hematoxylin as counter-stain.

- Interpretation:
- 1- Positive control showed appropriate reactivity.
 - 2- Weak nuclear reaction in 1% of tumor cells (Allred score 2/8).
 - 3- Weak nuclear reaction in 30% tumor cells (Allred score 4/8).
 - 4- Strong complete membrane reaction in >10% tumor cells (score +3).
 - 5- 15% nuclear reaction of tumor cells.

Diagnosis: Invasive duct carcinoma, Grade II, repeated in our lab

Immunohistochemistry results:

- 1- Negative (score 2/8).
- 2- Positive (score 4/8).
- 3- Positive (score +3).
- 4- Positive in 15% of tumor cells.

Signature

Verified by :
Dr.Heba Hasan

Refng Date : 02/11/2023 11:46:42 Page 1 of 2

Printed By : marwa mohamed youssef

CAP

Room No. (4) - First Floor-Building No. 987, Nile Fortification - El-Dokki - Cairo, Egypt
Phone: +967 11 123 4567 - Fax: +967 11 123 4567 - Email: info@pdr.org



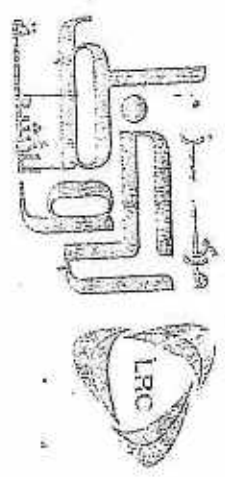

أ.أ. خالد أحمد لكؤز
أ.أ. أحمد صبري رافع
أ.أ. خالد لكؤز
أ.أ. خالد لكؤز
أ.أ. خالد لكؤز
أ.أ. خالد لكؤز

طبيب: عبد العزيز مصطفى	Study Date: 07/09/2023
PROF DR.: محمد عبد الجواد سليمان	Patient ID: 585214

MULTISLICE CT CHEST, ABDOMEN & PELVIS POST IV CONTRAST STUDY
REVEALS: Known case of LT. breast CA.

- Diffuse LT. breast skin thickening with dense glandular tissue and multiple LT. axillary metastatic LNs, ranging from 5-19 mm.
- Normal CT characteristics of both lungs with no focal pulmonary masses or infiltration.
- No mediastinal masses or LNs enlargement.
- No pleural or pericardial effusion.
- Average size, normal density liver with no focal masses or intrahepatic biliary dilatation.
- Normal size spleen with no focal masses.
- Both kidneys, GB & pancreas are displaying normal CT characteristics with no focal enhanced masses.
- No pelviabdominal LNs enlargement.
- Normal examined bowel loops with no focal masses.
- Normal UB.
- Normal size Uterus with an IUD in place. No adnexal masses.
- No osteolytic or sclerotic bony lesions.

CONCLUSION:

- o Unremarkable CT study.

Thanks for references
Yours
Dr. Tamer Ibrahim
Prof. Dr. Khaled Lakouz

د. خالد محمد الجوعان
د. خالد محمد الجوعان
د. خالد محمد الجوعان



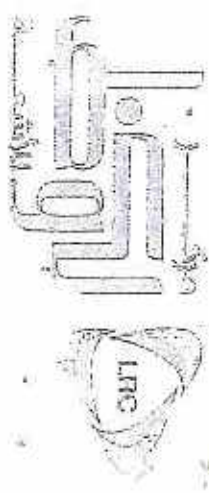

Patient Name: د. خالد محمد الجوعان	Study Date: 11-Sep-23
PROF DR. : د. خالد محمد الجوعان	Patient ID: 585214

History

41 years old female patient presented with non-operated left cancer breast and referred for metastatic work-up.

Technique

Anterior and posterior whole body scans were acquired 2 hours post injection of 20 mCi of the tracer.

Findings

- The current study is free from focal osseous lesions that would account for bone metastases.
- Mild degenerative changes are noted at different levels of the spine.
- N.B. the increased tracer activity seen at the right sacroiliac region is likely of benign degenerative nature.

IMPRESSION :-

- The skeleton is free from metastases.

MUHAMMAD OMAR

Dr. AMIR M. SALAH, M.Sc.

PROF. DR. MAGUED ABDEL GALIL



أ.د. خالد أحمد لكوخا
 أ.د. أحمد صبري رافع
 أ.د. ماهر عبدالجبار
 أ.د. كريم خالد لكوخا
 أ.د. محمد هشام صالح



Patient Name: <u>علاء عبدالعزيز مصطفى السيد</u>	Study Date: <u>26/08/2023</u>
PROF DR.: <u>أحمد توفيق</u>	Patient ID: <u>581860</u>

COMPUTED MAMMOGRAPHIC EXAMINATION OF BOTH BREASTS REVEAL:

CRANIO-CAUDAL & MEDIO-LATERAL OBLIQUE VIEWS WERE TAKEN.

-Normal parenchymal densities of both breasts with an ill-defined LT upper breast faint opaque breast mass harbors few calcifications with overlying skin thickening, & nipple retraction. No other focal breast masses.

US EXAMINATION OF BOTH BREASTS REVEAL:

-Normal echogenic pattern of both breasts with LT upper breast soft tissue mass (12 O'clock) measuring about 20x18 mm with lobulated borders, showing small foci of calcifications. It is associated with overlying skin thickening & nipple retraction.

-Multiple enlarged LT axillary LNs, the largest one measures about 22x16 mm most of them show lost central fatty hilum.

-Normal RT breast. No focal masses.

Conclusion:

- LT upper breast mass as described ... (BIRADS-IVc), For biops further evaluation if needed.

Thanks for references
 Yours

Prof. DR: Khaled Lakou
 Dr. Mohamed G. Menshawy, MS

١.د. خالد احمد الجوز
١.د. احمد صبري رافع
١.د. ماجد عبدالجبار
١.د. كريم خالد الجوز
١.د. محمد هشام صالح



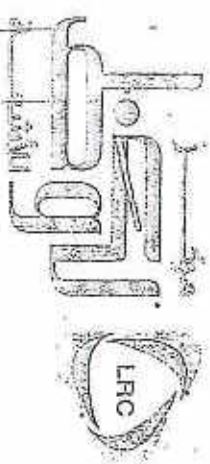

Patient Name: *علاء عبدالرزاق مصطفى السيد*	Study Date: 07/09/2023
PROF DR.: *محمّد عبدالرزاق سليمان*	Patient ID: 585214

Echocardiography Report

2D AND M-MODE Measurements:

Ao root	26	(20-37) mm	LV EDD	46	(38-57) mm
LA	37	(20-40) mm	LV EDS	25	(22-40) mm
Ao exc.	20	(15-26) mm	E.F.	76%	50-75 %
RVD	27	(16-32) mm	F.S.	45%	25-45 %
IVST	9	(7-11) mm	MVA	Normal	4-6 cm ²
PWT	9	(7-11) mm	EPSS	-----	< 8 mm

*Comments:

- ◊ Normal left ventricular internal dimensions, normal echometry, normal wall thickness and normal LV functions.
- ◊ Normal LA dimension.
- ◊ LV Diastolic Dysfunction Grade I.
- ◊ Normal Cardiac valves flow and morphology.
- ◊ Normal pulmonary artery pressure (SPAP = 24 mmHg).
- ◊ Normal resting segmental wall motions.
- ◊ Intact intracardiac septae.
- ◊ No TTE evidence of intra-cardiac masses or thrombi.
- ◊ Free pericardium.

Conclusion:

LV Diastolic Dysfunction Grade I

Dr Ahmed Darwish, MD
Lecturer of cardiology

dr ahmed darwish

Date & Time: 07/09/2023 02:43:23

Patient Name: Ghada Abdel Aziz Moustafa Al Sayed	Date : 20/02/2024
Exam : ultrasound BREAST (BOTH SIDE)	Age : 41 Year(s)
Medical ID : 3856/2023	Pat. ID: 47061

DIGITAL BILATERAL SOFT TISSUE MAMMOGRAPHY AND COMPLEMENTARY ULTRASOUND

Indication:

PNCT assessment of left breast pathologically proven IDC.

Report:

- ACR c: heterogeneous fibroglandular parenchyma
 - Left Breast:
 - Irregular dense mass is seen in the UOQ with overlying skin thickening and microcalcification.
 - Ultrasound shows this mass as an irregular heterogeneous lobulated mass at 12 o'clock measuring about 21x12mm. mildly reduced in size with increased echogenicity denoting partial response.
 - No residual pathologically enlarged axillary lymph nodes.
 - No supra or infraclavicular lymph node.
 - Right Breast:
 - No suspicious micro calcifications or architectural distortion detected.
 - Complementary ultrasound no cystic or solid mass lesions.
 - Normal skin thickness, and nipple-areola complex with average caliber of the retro-areolar central ducts.
 - Nonspecific axillary LN.
- Opinion:**
- Post NACT status of left breast showing partial response of the previously noted malignant mass with no residual lymphadenopathy (BIRADS 6)
 - Normal sonomammography of right breast (BIRADS 1)
- Best regards,

D. Amal Ibrahim.
Dr. Amira H Radwan MD,
Breast Imaging consultant,
NCI, Cairo University
20/02/2024 3:01 PM