

--

Name: جملات خلف الله عبد الملاك معوض National ID: 25906242600189	

---	---

تقرير طبي

السيد
تحية طبية وبعد,,

إيماء للطلب المقدم من	بشأن تقرير طبي للمريض
بقسم:	رقم طبي:

نتشرف بأن نوضح فيما يلي تقريراً عن حالته
--

تاريخ وساعة الدخول : -- --:-- yyyy-mm-dd	تاريخ وساعة الخروج : PM 01:17 05-07-2026
---	---

وبعد الكشف والفحوصات والمتابعة وجد أنه
--

المریضة تعاني من ورم غير حميد بالثدى و تحتاج الى Further investigations and imaging

التاريخ : 05-07-2026	الوقت : -- --:--
	الطبيب المعالج : د/شيماء لاشين



الحكومة

٢٥٩.٠٦٢٤٢٦.٠٠١٨٩

DM5

* سونار جافون

* سونار (لشركة)

* روي (موظف)

Presidential Program for Women's Health
Ministry of Health and Populationالبرنامج الرئاسي لصحة المرأة
وزارة الصحة والسكان

A-Patient ID:

1- Name : جماليت خلف الله عبدالملاك معوض Sex:

MDT form

3- Medical number:
Female

83209462

Old Med :

Old Med :

1672-2024

2-ID number: 25906242600189

Patient Age : 65 Y



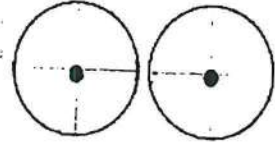

Family history

Family History

Phone

Phone

01201323687

BMI

BMI

REASON OF MDT

REASON OF MDT
POST OPERATIVE

marital status

MARITAL STATUS

NRS Score

NRS Score

GROUP

GROUP
B

Date of MDT

DATE OF MDT

10/08/2024

Co morbidity

Co Morbidity

dm,htn,cardiac

Menopausal
statusMenopausal Status
POSTMENOPAUSAL

Initial STAGE

INITIAL STAGE

Clinical data

Breast Imaging :

lt LOQ retro areolar multifocal + microcalcification

Mets Workup :

ct cap:free

BX

ER
8/8PR
8/8Her 2 Neu
0

SISH

Ki67
15BX COMMENT:
Invasive papillary

ER COMMENT:

PR COMMENT:

Her 2 Neu COMMENT:

SISH COMMENT :

T

ct 1
multifocalN
0M
0

Sonomammography

PATIENT HISTORY

LT SM+SLNB : bifocal IDC on top of papillary Insitu lesion GII , focal DCIS
free nipple . areolar , deep margin , LN 0/4

LN Involvement 2/14 with extra capsular Invasion

MDT OUTCOME & PLAN

MDT OUTCOME & PLAN

BONE SCAN.....IF NOT METS
FOR ADJUVANT 4C TC
THEN PORT
THEN AI 5 YS

SIGNATURE

MEDICAL ONCOLOGY

MEDICAL ONCOLOGY

د. محمد فوزي

RADIOLOGY

RADIOLOGY

د. محمد فوزي

SURGERY

SURGERY

PATHOLOGY

PATHOLOGY

Psychiatric

Psychiatric

Nutrition

Nutrition



Patient Name : الأستاذة / جمالات خلف الله عبدالملاك	Request No. : 13003818
Patient No. : 25906242600189	Request Date : 17/07/2024
Path No. : 2450/24	Verification Date : 29/07/2024
Sex : Female	Financial Category : اورام دار السلام - مباحره
Age : 65 Y	Department : Out Patient
Referring Doc :	Registered by : Mrs.Mayada Hegazy

Pathology Report

Clinical Data:

Left breast masses

Nature of the specimen:

Left Simple mastectomy and sentenil lymph node biopsy and extra lymph nodes biopsy specimens , collected at 17/7/2024.

Gross Examination:

Three specimens were received :

- Sentenil lymph node biopsy specimen :Fibrofatty tissue peice measured 4.5x4 cm enclosing 4 nodules up to 1x0.5 cm.
- Simple mastectomy specimen measured 23x20x6 cm with covering skin elipse measured 23x15 cm.Serialling revealed two ill defined grey white UOQ masses measured 1.5x1x1cm and 2.5x1.5x1.5 cm located 1.5 cm from each other.
- Distance from margins:0.5 cm from deep margin.
- Additional pathologic findings:Axillary tail showed 4 lymph nodes measured up to 1x0.5 cm .Also an intamammry node was found 0.5x0.5 cm.
- Extra lymph nodes:Fibrofatty tissue peice measured 4x4x1 cm entangling 5 lymph nodes measured up to 3x1x0.5 cm.
- Frozen section:
- Free SLNs (0/4).

Microscopic examination:

- Histological type:Bifocal invasive duct carcinoma on top of papillary insitu lesion.
- Grade (differentiation+ nuclear pleomorphism + mitosis): G II(3+2+1).
- DCIS:Focal , papillary.
- Angioinvasion :Not detected.

Verified by :

dr.esraa magdy

Printing Date : 30/07/2024 12:43:43

Page 1 of 2

Printing By : .marwa mohamed youss



غرفة رقم (4) - الدور الأول - مبنى رقم (987) - كورنيش النيل - مصر القديمة - القاهرة - مصر
Room No. (4) - First Floor-Building No. 987- Nile Corniche - Misr El Qadema - Cairo, Egypt



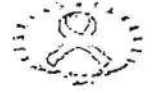

Patient Name	: الأستاذه / جمالات خلف الله عبدالملاك	Request No.	: 13003818
Patient No.	: 25906242600189	Request Date	: 17/07/2024
Path No.	: 2450/24	Verification Date	: 29/07/2024
Sex	: Female	Financial Category	: اورام دار السلام - مبادره
Age	: 65 Y	Department	: Out Patient
Referring Doc :		Registered by	: Mrs.Mayada Hegazy

Pathology Report

- Skin involvement :Free nipple and areola.
- Lymph node involvement:Positive (2/14) with extracapsular invasion.
- Positive intra mammary nodes (2/4) with extracapsular invasion.
- Free sentenil nodes (0/4) .
- Free extra lymph nodes (0/5).
- Free intamammary lymph node (0/1).
- Resection Margins: Free deep margin .

Diagnosis:

Left breast mass , simple mastectomy and sentenil lymph node biopsy and extra lymph node biopsy specimens:

- Bifocal invasive duct carcinoma , grade II.
- Free nipple and areola.
- Free deep margin.
- Lymph node involvement: Positive (2/14) with extracapsular extension.
- Stage : pT2 , ypN1.

Prof.Gamal Abdelatty

Dr.Menna nabil

Verified by :
dr.esraa magdy

Printing Date : 30/07/2024 12:43:43

Page 2 of 2

Printing By : .marwa mohamed youss



غرفة رقم (4) - الدور الأول - مبنى رقم (987) - كورنيش النيل - مصر القديمة - القاهرة - مصر
Room No. (4) - First Floor-Building No. 987- Nile Corniche - Misr El Qadema - Cairo, Egypt



Patient Name: Gamalat Khalaf Allah Abd Malak Moawwad	Date : 02/06/2024
Exam : C.T CHEST	Age : 65 Year(s)
Medical ID: 1672/2024	Pat. ID: 54472 Total DLP (mGy.cm): 1170

NON-CONTRAST MULTI-SLICE CT SCAN OF THE CHEST, ABDOMEN, AND PELVIS: -

Findings:

I Chest: -

- Left breast UOQ mass lesion is seen measuring about 2 x 1.6 cm with ipsilateral pathologically enlarged axillary level I and level II lymph nodes, the largest is seen at level I measuring about 2 x 2.3 cm.
- Middle lobar and lingular atelectatic plates are noted.
- Clear both lung fields. No sizable pulmonary nodules, masses, areas of consolidation or cavitary lesions.
- No sizable hilar or mediastinal lymph nodes.
- No evidence of pleural effusion, pleural thickening or masses seen.
- Normal cardiac size and shape with no gross abnormality of the cardiac chambers. No pericardial effusion detected.
- Normal CT appearance of the thoracic aorta and the great vessels.

II Abdomen & pelvis:

- The liver is of average size with homogenous CT texture. No focal lesions or contour irregularities, on non-contrast basis.
- No intra-hepatic or extra-hepatic biliary radicles dilatation. On non-contrast basis.
- Normal size & parenchymal texture of the spleen with no focal lesions seen.
- Normal size, parenchymal thickness & density of both kidneys with no stones or back-pressure changes.
- Normal non-enhanced CT appearance of the pancreas, aorta, I.V.C and both suprarenals.
- Smooth filling of the urinary bladder with no filling defects or diverticular outpouching.



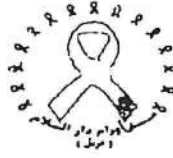

Patient Name: Gamalat Khalaf Allah Abd Malak Moawwad	Date : 02/06/2024
Exam : C.T CHEST	Age : 65 Year(s)
Medical ID: 1672/2024	Pat. ID: 54472 Total DLP (mGy.cm): 1170

- Uterine fundal calcified fibroid. Otherwise, normal appearance of the other pelvic organs.
- No abdominal or pelvic masses or collections.
- The scanned skeleton shows several dorsal and lumbar lytic lesions with vertical striations likely hemangiomas.

Opinion:

- Left breast mass lesion with pathological ipsilateral axillary lymph nodes.
- No evidence of pulmonary or hepatic metastatic deposits.

Dr. Amal Ibrahim.

Dr. Amr Farouk M.D.