

--

Name: دنيا عمر محمد عمر National ID: 28506112100209	

--	---

تقرير طبي

السيد
تحية طبية وبعد,,

إيماء للطلب المقدم من	بشأن تقرير طبي للمريض
بقسم:	رقم طبي:

نتشرف بان نوضح فيما يلي تقريرنا عن حالته
--

تاريخ وساعة الدخول : -- --:-- yyyy-mm-dd	تاريخ وساعة الخروج : PM 01:17 05-07-2026
---	---

وبعد الكشف والفحوصات والمتابعة وجد انه
--

المریضة تعاني من ورم غير حميد بالثدي و تحتاج الي Capecitabine therapy

التاريخ : 05-07-2026	الوقت : -- --:--
	الطبيب المعالج : د/شيماء لاشين



Patient's Name: Dunia Omar Mohammed
Date: 2026-05-21
Referred by: Prof.Dr. no doctor
Hospital: Goustave Roussey International Egypt

**MULTISCLICE NON CONTRAST C.T. EXAMINATION OF THE CHEST,
ABDOMEN AND PELVIS REVEALED:**

I- CHEST:

- Known case of breast cancer
- No pulmonary nodules, masses or cavitary lesions.
- No consolidation or collapse.
- No hilar or mediastinal masses or lymph node enlargement.
- No pleural or pericardial collection.
- Normal plain CT appearance of the heart and great vessels.

II- ABDOMEN AND PELVIS:

- Average sized liver showing homogenous parenchymal attenuation. Two right and left focal lesions the largest seen in the right lobe segment VI measuring 15 x 15 mm showed marginal enhancement. No dilated biliary radicles.
- Both kidneys are normal size, average sized and showing smooth regular cortical outline and preserved parenchymal thickness and function. No stones or back pressure changes.
- Normal C.T appearance of the spleen, pancreas, suprarenal glands, aorta and IVC.
- The urinary bladder shows no evidence of gross masses or diverticulae or stones.
- Normal appearance of the pelvic organs with no pelvic masses or collections.
- No abdominal or pelvic lymphadenopathy.
- No ascites.

Opinion:

- ❖ Known case of breast cancer.
- ❖ Two hepatic focal lesions likely metastatic.

Dr. Asser Ahmed

Dr. Asser Ahmed



٢٠٢٣/٠٨

٢٨٥٠٦١١٢١٠٠٢٠٩

اخصائية تحاليل طبية



متزوجة

مصلحة

أنثى

محمد نور الدين محمد السيد

البطاقة سارية حتى ٢٠٣٠/٠٨/٠٩



دنيا
بطاقة تحقيق الشخصية

دنيا

عمر محمد عمر

١١ ش عبدالرحمن عنبر

الجيزة - الجيزة

١٩٨٥/٠١



٢٨٥٠٦١١٢١٠٠٢٠٩

KC3436581



A-Patient ID:

1- Name: داليا عبد محمد عمر

Sex:

MDT form

3- Medical number:
Female

83124529

Old Med:

Old Med:

431-2023

2-ID number:

Patient Age: 39 Y

MDT



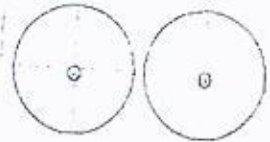

Family history

Family history

PRGNA

PRGNA

BMC

BMC

REASON OF MDT

REASON OF MDT

marital status

marital status

NRS Score

NRS Score

GROUP

GROUP

Date of MDT

Date of MDT

Co morbidity

Co morbidity

HTN

Menopausal status

Menopausal status

Initial STAGE

Initial STAGE

25/08/2024

Breast Imaging:

Clinical data

Mets Workup:

BX

IDC

ER

4/8

PR

5/8

Her 2 Neu

3

SISH

Ki67

20

BX COMMENT:
IDC G1, 2019
2023 HFL

ER COMMENT:

PR COMMENT:

Her 2 Neu COMMENT:

SISH COMMENT:

T

2

N

2

M

Liver

Sonomammography

PATIENT HISTORY

2019 PREMENOPUSAL BREAST CANCER --> RT BCS 6/2019 T2 N0 M0,, IDC
RECEIVED 4 AC+ 12 TAXOL + 17 CYCLE HERCEPTIN LAST ONE ON 2/2021
AND WAS ON TAMOXIFEN + ZOLADEX,, RECENTLY PA U/S--> HFL
CTS ON 4/12/2023--> MULTIPLE HFL 3.6X4.5 CM
TRU CUT BIOPSY OF HFL--> MET ADENOCARCINOMA,, ER 4/8 PR -VE ,, HER2 +3
ended taxol x 9 weeks , herceptin x 3 cycles
new ct cap--> DP (29/4) HFL rise size 4.2 x 8 cm
WAS ON TYKERB+ NAVELBine how ever MOH refused to conti. tykerb (full course)
she was clinically responding

MDT OUTCOME & PLAN

MDT OUTCOME & PLAN

Continue Tykerb/ Navelbine.

SIGNATURE

MEDICAL ONCOLOGY

MEDICAL ONCOLOGY

RADIOLOGY

RADIOLOGY

SURGERY

SURGERY

PATHOLOGY

PATHOLOGY

Psychiatric

Psychiatric

Nutrition

Nutrition



Age / Gender 38 Years - Female

Registered Date 2022-12-18 01:23 م

Reporting Date 2023-01-05 12:03 م

Visit No.

0-1473

Patient Name

دنيا عمر محمد عمر

PATHOLOGY REPORT

Specimen : Tissue blocks from hepatic focal lesion in a known case of breast cancer.

Technique :

Immunostaining effectuated on 4 um thick paraffin sections from the paraffin block, processed in Benchmark: UXT (Ventana) and stained by primary antibodies against DAB as chromogen and hematoxylin as counter stain The sections were treated against: ER, PR, Her-2-neu, Ki-67, GATA3

Result :

- ER: Moderate positive nuclear staining in 10% of tumor cells (Allred score 4/8).
- PR: Weak positive nuclear staining in 5% of tumor cells (Allred score 2/8).
- Her2-neu: Strong complete membranous staining of 80% of tumor cells (score 3+).
- Ki67: Low proliferation index 15%.
- GATA3: Positive nuclear staining of neoplastic cells.

Diagnosis :

Hepatic focal lesion:

Immunohistochemical results confirm the previous diagnosis of metastatic adenocarcinoma of breast origin.

Fatma El-Gendy

Signature

Prof. Dr. Nehal Radwan

DR. Peng Ahmed

4/1/2023



Patient Name: Donia Omar Mohamed Omar	Date : 04/05/2025
Exam : C.T CHEST WITH CONTRAST	Age : 40 Year(s)
Medical ID: 431/2023	Pat. ID: 32936

POST-CONTRAST MULTI-SLICE CT SCAN OF THE CHEST, ABDOMEN, AND PELVIS:

****As compared to the previous study dated 2-2-2025, the following study shows:**

I Chest:

- Status post right BCS showing **rather stationary** appearance of the right UIQ irregular density likely scaring.
- No pathological axillary lymph nodes.
- No pulmonary masses, nodules, consolidation, cavitation or collapse
- No hilar or mediastinal enlarged lymph nodes.
- No evidence of pleural effusion, or masses seen.
- Normal cardiac size and shape with no gross abnormality of the cardiac chambers. No pericardial effusion detected.
- Normal CT appearance of the thoracic aorta and the great vessels.
- **Still noted** Left sided porta A Cath.

II Abdomen & pelvis:

- **Still noted** enlarged liver with diffuse homogeneous low CT parenchymal attenuation denoting fatty infiltration with still noted focal area of isodense attenuation at segment VI of right lobe.
- No intra-hepatic or extra-hepatic biliary radicles dilatation.
- Normal size & parenchymal texture of the spleen with no focal lesions seen.
- Normal size, parenchymal thickness & density of both kidneys with no stones or back-pressure changes.
- Normal enhanced CT appearance of the pancreas, aorta, I.V.C and both suprarenal's.
- Smooth filling of the urinary bladder with no filling defects or diverticular outpouching.

Pat. Name: Donia Omar Mohamed Omar	Pat. ID: 1411557486
Date : 15/09/2024	

Nuclear Medicine Unit

ISOTOPIC BONE SCAN REPORT

Clinical History:

39-Y/O lady; history of right breast cancer; referred for metastatic workup.

TECHNIQUE:

Bone scintigraphy done 2 hrs. Following I.V injection of 20 mCi of Tc-99m M.D.P.

FINDINGS:

- The scanned skeleton is free from any definite scintigraphic evidence of abnormal active or cold focal bony lesions that may account for metastatic bone disease.
- Degenerative changes are noticed at the spine, especially the lower lumbar vertebrae.
- Osteoarthritic changes are noticed over the big joints, especially both knees.

IMPRESSION:

- The scanned skeleton is currently scintigraphically free from metastases.

Thanks for reference,

Dr/Ahmed NASR, M.D.

Consultant of Nuclear Medicine

(AN)

"For Any Inquiries regarding the findings in the report please contact us on
radreport@technoscan.com.eg"



Patient Name: Donia Omar Mohamed Omar	Date : 21/01/2024
Age : 38 Year(s)	Patient ID: 32936
Exam : Item 1	

MRI EXAMINATION OF THE DORSAL SPINE:

Technique of examination:

- Sagittal T1 & T2 WIs
- Axial T1 & T2 WIs
- Post Gadolinium DTPA Axial, & Sagittal T1 WIs

**** A reported case of MBC,**

MRI Findings:

- Few small areas of altered marrow signals are seen implicating the D4 and D7 vertebral bodies eliciting low signals in all pulse sequences with no appreciable enhancement in the post gadolinium series. No associated soft tissue components.
- Preserved dorsal curvature.
- Normal diameters of the bony spinal canal.
- No evidence of disc herniation or significant bulges.
- Normal MRI appearance of the dorsal cord with no evidence of cord edema, malacia or syrinx formation.
- No paraspinal signal abnormalities.

Conclusion:

Few D4 and D7 small marrow focal lesions, considering the patient history of Cancer breast the possibility of metastatic deposits is to be considered for correlation with the Bone Scan Findings.

Dr. Alaa R. Hani, M.Sc., FEBR

Dr. Amr Farouk, M.D.



جمهورية الكويت
بطاقة تعريف الشخصية

دنيا

عسر محمد عسر

١١ شى عزالرحمن عسر

الجزء - الجزء

١٩٨٥/٠١/١١

٢٨٥٠٦١١٢١٠٠٢٠٩

KC3436581



٢٠٢٣/٠٨

٢٨٥٠٦١١٢١٠٠٢٠٩

اخصائية تحليل طبيه

متروجه

مسلمة

آش

محمد نور الدين محمد السيد

البطاقة سارية حتى ٢٠٣٠/٠٨/٠٩



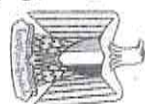

جوسناف
رئيس
مجلس مبادرة رئيس الجمهورية
لدعم صحة المرأة المصريةالهيئة العامة
للتنظيم

09/16/2026

MDT FORM

Name:	Donia Omar Mohamed .	MRN:	437
Age:	41 Y	ID:	28506112100209
Menopausal Sta	premenopausal	Phone:*	01093680205
NRS SCORE:		Marital Status:	married with one daughter
BMI:		Family History:	+ve FH (her aunt , breast cancer)
Gender		Reason Of MDT:	
CO Morbidity:	no	progressive	
Surgical History:*	RT BCS	ECOG Performance Status	☐ 0 ☒ 1 ☐ 2 ☐ 3 ☐ 4

Clinical Data:

BX:	
ER:	PR: ☐ HER2: ☐ KI67: ☐

History:

2019 PREMENOPASUAL RT BREAST CANCER >>>>RT BCS 6/2019
>>>>T2N0M0 IDC GIII ER 4/8 PR 5/8 HER2+3 KI6720% RECEIVED
4AC+12 TAXOL +17 HERCEPTIN LAST ONE AT 2/2021
TAMOXIFEN+ZOLADEX TILL 12/2023
then >>> HFL BIOPSY MET ADENOCARCINOMA >> ER 4/8 PR -VE
HER2+3 received TAXOL x9 +3 HERCEPTIN
NEW CT CAP DP 29/4 HFL PD
received xeloda x 3-4 months months >> was unviable so shifted to
navelbine , tykerb
MDT AT 8/2024 NAVELBINE+TYKERB on navelbine 120 mg D1,D8 tykeb
from Mersal (As NGO refused tykerb patient recieved full course)
MRI >> SOL >> recieved WCI 30/10 (9/2025)
continued on tykerb , navelbine
new MRI brain 5/2026 > marked RD of intraxial SOLs.
CT CAP 30/08/2026 reviewed vs previous:
Chest: R lower post. pleural nodularity, max ~19x13 mm ? stationary.
.....Liver: S6 focal lesion with interval ? size, ~15x15 mm ? progressed to
~23x27 mm (30x20 mm in body of report), with marginal/central
enhancement.

Sonomammography:

Biomarker/Molecular

Mets Workup:

Recommendations:

MDT Outcome & Plan

For shifting to Xeloda/Tykerb with close monitoring of response.

SIGNATURE

MEDICAL ONCOLOGY	SURGERY	RADIOLOGY	PATHOLOGY
د/نبيل لاشين	د/احمد عيسى		

about:blank

Patient's Name: Dunia Omar Mohammed
Date: 2026-08-30
Referred by: Prof.Dr. no doctor
Hospital: Goustave Roussey International Egypt

MULTISLICE CONTRAST ENHANCED C.T. EXAMINATION OF THE CHEST,
 ABDOMEN AND PELVIS REVEALED:

I- CHEST:

- Known case of breast cancer.
- Left breast porta cath, its tip noted in SVC.
- Few left axillary lymph nodes largest 9 mm .
- Still noted Right lower posterior pleural nodularity ,largest measures about (19x13mm) in AP and transverse diameter.
- No pulmonary nodules, masses or cavitary lesions.
- No consolidation or collapse.
- No hilar or mediastinal masses or lymph node enlargement.
- Normal plain CT appearance of the heart and great vessels.

II- ABDOMEN AND PELVIS:

- Mild enlarged liver showing homogenous parenchymal attenuation. Progressive course according to the right lobe segment VI lesion measuring 30× 20 mm show marginal and central enhancement. That was 15x 15 mm
- No lesion detected in the left lobe.
- No dilated biliary radicles.
- Both kidneys are normal in site, average sized and showing smooth regular cortical outline and preserved parenchymal thickness and function. No stones or back pressure changes.
- Normal C.T. appearance of the spleen, pancreas, suprarenal glands, aorta and IVC.
- The urinary bladder shows no evidence of gross masses or diverticulae or stones.
- Normal appearance of the pelvic organs with no pelvic masses or collections.
- No abdominal or pelvic lymphadenopathy.
- No ascites.
- IUD is seen in place

Opinion:

- ❖ Known case of breast cancer.
 regarding last study :
- ❖ progressive course : increase size of hepatic focal lesion from (15x15mm) to (23x27mm).
- ❖ Stationary course regarding pleural nodularity in right side .

اسم المريض ثلاثي:
رقم الملف:

تقرير طبي

السيند /

تحية طيبة وبعد،،

إيماء للطلاب المقدم من بشأن تقرير طبي للمريض: **دنيا كهر محمد كهر**

بقسم رقم طبي

نشر ف بأن فوضح فيما يلي تقريراً عن حالته :

تاريخ وساعة الدخول تاريخ وساعة الخروج

وبعد الكشف والفحوصات والمتابعة وجد انه:

السنه كهر محمد كهره كى ربه نهائى عسأوا، **١** صاف نه الكثرى ونا هو باست
١٢ كسج دج رجت نجا نس صم نكر بالبراج الاليسم والهجه
واللر لاس وليم وولر صلاجه وريجه كصفا بالبرز العلوى
لالسج وحتاج كى استكان الوجود صاف الليفه سكر كاس
و١٠ طاع وكر لاج نس كصم كسج كسج الال

.....

تخبراً في

الوقت: التاريخ: ٢٠٢٩/٩/١٨

الطبيب المعالج
د كهر محمد كهر

يتمد ،،

جمهورية الجزائر الديمقراطية
بطاقة تعريف الشخصية



دنيا
عمر محمد عمر
١١ شى عبدالرحمن غير
الجزء - الجزء

١٩٨٥/٠١/١١

٢٨٥٠٦١١٢١٠٠٢٠٩

KC3436581

٢٠٢٣/٠٨

٢٨٥٠٦١١٢١٠٠٢٠٩

اخصائية تحليل طبيه

متروجة

معلمة

أشقى

محمد نور الدين محمد السيد

البطاقة سارية حتى ٢٠٣٠/٠٨/٠٩



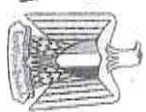

جوسناف
رئيس
فريقالخط
9-17 مبادرة رئيس الجمهورية
لدعم صحة المرأة المصريةالهيئة العامة
للحساسية
والأمراض

09/16/2026

MDT FORM

Name:	Donia Omar Mohamed .	MRN:	437
Age:	41 Y	ID:	28506112100209
Menopausal Sta	premenopausal	Phone:*	01093680205
NRS SCORE:		Marital Status:	married with one daughter
BMI:		Family History:	+ve FH (her aunt , breast cancer)
Gender		Reason Of MDT:	
CO Morbidity:	no	progressive	
Surgical History:*	RT BCS	ECOG Performance Status	☐ 0 ☒ 1 ☐ 2 ☐ 3 ☐ 4

Clinical Data:

BX:
ER: PR: HER2: KI67:

History:

2019 PREMENOPASUAL RT BREAST CANCER >>>>RT BCS 6/2019
>>>>T2N0M0 IDC GIII ER 4/8 PR 5/8 HER2+3 KI6720% RECEIVED
4AC+12 TAXOL +17 HERCEPTIN LAST ONE AT 2/2021
TAMOXIFEN+ZOLADEX TILL 12/2023
then >>> HFL BIOPSY MET ADENOCARCINOMA >> ER 4/8 PR -VE
HER2+3 received TAXOL x9 +3 HERCEPTIN
NEW CT CAP DP 29/4 HFL PD
received xeloda x 3-4 months months >> was unviable so shifted to
navelbine , tykerb
MDT AT 8/2024 NAVELBINE+TYKERB on navelbine 120 mg D1,D8 tykeb
from Mersal (As NGO refused tykerb patient recieved full course)
MRI >> SOL >> recieved WCI 30/10 (9/2025)
continued on tykerb , navelbine
new MRI brain 5/2026 > marked RD of intraxial SOLs.
CT CAP 30/08/2026 reviewed vs previous:
Chest: R lower post. pleural nodularity, max ~19x13 mm ? stationary.
.....Liver: S6 focal lesion with interval ? size, ~15x15 mm ? progressed to
~23x27 mm (30x20 mm in body of report), with marginal/central
enhancement.

Sonomammography:

Biomarker/Molecular

Mets Workup:

Recommendations:

MDT Outcome & Plan

For shifting to Xeloda/Tykerb with close monitoring of response.

Clinical Staging:

Pathological Staging:

Right Side				Left Side			
Q1	Q2	Q3	Q4	Q1	Q2	Q3	Q4



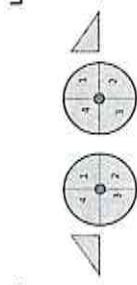

T N M

SIGNATURE

MEDICAL ONCOLOGY	SURGERY	RADIOLOGY	PATHOLOGY
د/نبيل لاشين	د/احمد عيسى		

about:blank

Patient's Name: Dunia Omar Mohammed
Date: 2026-08-30
Referred by: Prof.Dr. no doctor
Hospital: Goustave Roussey International Egypt

MULTISLICE CONTRAST ENHANCED C.T. EXAMINATION OF THE CHEST,
ABDOMEN AND PELVIS REVEALED:

I-CHEST:

- Known case of breast cancer.
- Left breast porta cath, its tip noted in SVC.
- Few left axillary lymph nodes largest 9 mm .
- Still noted Right lower posterior pleural nodularity ,largest measures about (19x13mm) in AP and transverse diameter.
- No pulmonary nodules, masses or cavitary lesions.
- No consolidation or collapse.
- No hilar or mediastinal masses or lymph node enlargement.
- Normal plain CT appearance of the heart and great vessels.

II- ABDOMEN AND PELVIS:

- Mild enlarged liver showing homogenous parenchymal attenuation. Progressive course according to the right lobe segment VI lesion measuring 30× 20 mm show marginal and central enhancement. That was 15x 15 mm
- No lesion detected in the left lobe.
- No dilated biliary radicles.
- Both kidneys are normal in site, average sized and showing smooth regular cortical outline and preserved parenchymal thickness and function. No stones or back pressure changes.
- Normal C.T. appearance of the spleen, pancreas, suprarenal glands, aorta and IVC.
- The urinary bladder shows no evidence of gross masses or diverticulae or stones.
- Normal appearance of the pelvic organs with no pelvic masses or collections.
- No abdominal or pelvic lymphadenopathy.
- No ascites.
- IUD is seen in place

Opinion:

- ❖ Known case of breast cancer.
regarding last study :
- ❖ progressive course : increase size of hepatic focal lesion from (15x15mm) to (23x27mm).
- ❖ Stationary course regarding pleural nodularity in right side .